



Universiteit
Leiden
The Netherlands

Molecular imaging of pancreatic and rectal cancer: on a path towards optimized detection and response prediction

Vuijk, F.A.

Citation

Vuijk, F. A. (2024, January 10). *Molecular imaging of pancreatic and rectal cancer: on a path towards optimized detection and response prediction*. Retrieved from <https://hdl.handle.net/1887/3677368>

Version: Publisher's Version

License: [Licence agreement concerning inclusion of doctoral thesis in the Institutional Repository of the University of Leiden](#)

Downloaded from: <https://hdl.handle.net/1887/3677368>

Note: To cite this publication please use the final published version (if applicable).

Molecular targets for diagnostic and intraoperative imaging of pancreatic ductal adenocarcinoma after neoadjuvant FOLFIRINOX treatment

F.A. Vuijk, L.D.A.N. de Muynck, L.C. Franken, O.R. Busch, J.W. Wilmink, M.G. Besselink, B.A. Bonsing, S.S. Bhairosingh, P.J.K. Kuppen, J.S.D. Mieog, C.F.M. Sier, A.L. Vahrmeijer, J. Verheij, A. Fariña-Sarasqueta and R.J. Swijnenburg.

Scientific Reports (2020)



ABSTRACT

Neoadjuvant systemic treatment is increasingly being integrated in the standard treatment of pancreatic ductal adenocarcinoma (PDAC) patients to improve oncological outcomes. Current available imaging techniques remain unreliable in assessing response to therapies, as they cannot distinguish between (vital) tumor tissue and therapy induced fibrosis (TIF). Consequently, resections with tumor positive margins and subsequent early post-operative recurrences occur and patients eligible for potential radical resection could be missed. To optimize patient selection and monitor results of neoadjuvant treatment, PDAC-specific diagnostic and intraoperative molecular imaging methods are required. This study aims to evaluate molecular imaging targets for PDAC after neoadjuvant FOLFIRINOX treatment. Expression of integrin $\alpha_v\beta_6$, carcinoembryonic antigen cell adhesion molecule 5 (CEACAM5), mesothelin, prostate-specific membrane antigen (PSMA), urokinase-type plasminogen activator receptor, fibroblast activating receptor, integrin α_5 subunit and epidermal growth factor receptor was evaluated using immunohistochemistry. Immunoreactivity was determined using the semiquantitative H-score. Resection specimens from patients after neoadjuvant FOLFIRINOX treatment containing PDAC (n=32), tumor associated pancreatitis (TAP) and TIF (n=15), normal pancreas parenchyma (NPP) (n=32) and tumor positive (n=24) and negative (n=56) lymph nodes were included. Integrin $\alpha_v\beta_6$, CEACAM5, mesothelin and PSMA stainings showed significantly higher expression in PDAC compared to TAP and NPP. No expression of $\alpha_v\beta_6$, CEACAM5 and mesothelin was observed in TIF. Integrin $\alpha_v\beta_6$ and CEACAM5 allow for accurate metastatic lymph node detection. Targeting integrin $\alpha_v\beta_6$, CEA, mesothelin and PSMA has the potential to distinguish vital PDAC from fibrotic tissue after neoadjuvant FOLFIRINOX treatment. Integrin $\alpha_v\beta_6$ and CEACAM5 detect primary tumors and tumor positive lymph nodes.

INTRODUCTION

Pancreatic ductal adenocarcinoma (PDAC) is a devastating malignancy with a five year survival rate of merely 7-9%¹. This rate reflects the disease's asymptomatic progression, resulting in advanced-stage disease at the time of diagnosis for the vast majority of patients. Surgical resection combined with systemic treatment offers the only chance for cure. Unfortunately, only 15-25% of patients qualifies for resection^{2,3}. Despite careful patient selection and stratification by means of computed tomography (CT), magnetic resonance imaging, and endoscopic retrograde cholangiopancreatography, resection with positive tumor margins (R1) occurs in a substantial proportion of patients (up to 75%)^{2,4,5}. Moreover, early recurrences (within six months) after pancreatic resection are reported in 28% of patients, likely due to microscopic tumor deposits at the time of surgery⁵. The clinical relevance of a microscopically radical (R0) resection is further underlined by the two-fold increase in survival time after R0 compared to R1 resection⁵⁻⁸.

To improve patient survival and facilitate improved R0 resection rates, neoadjuvant chemotherapy is being implemented increasingly with results being evaluated in several clinical trials, including the Dutch PREOPANC-1 (NTR3709) and PREOPANC-2 trials (NTR7292). However, current imaging modalities struggle to distinguish between vital tumor cells and tumor associated pancreatitis (TAP), therapy induced fibrosis (TIF) and necrosis. As a consequence, 7-13% of pancreatic resections are currently performed for benign conditions⁹, and a large number of patients (up to 92%) is deemed unresectable after neoadjuvant FOLFIRINOX treatment based on conventional imaging have a R0 resection¹⁰.

With increasing use of potent neoadjuvant therapy, it is of great importance to accurately monitor tumor response to therapy and evaluate surgical resectability after neoadjuvant therapy in order to avoid futile surgical procedures. Both near-infrared fluorescence (NIRF) and positron emission tomography – computed tomography (PET-CT) imaging show promise in providing molecularly targeted imaging solutions to this problem. NIRF imaging is a relatively novel technique that can be used during surgery to discriminate malignant from benign tissue in real time¹¹, whereas tumor-specific PET-CT may contribute to improved surgical planning, stratification and diagnosis as well as therapy response monitoring after neoadjuvant treatment. Both modalities exploit tumor-specific tracers (either labeled with a fluorescent protein or radioisotope), targeting biomarkers abundantly present on tumor tissue and absent on (or minimally expressed by) benign or inflamed tissue.

Previous research has shown that [¹⁸F]FDG-PET/CT is able to influence clinical decision making, but unfortunately with a low specificity of 76% for the detection of PDAC¹².

To enable more specific tumor targeting, our previous immunohistochemical (IHC) studies found both integrin $\alpha_v\beta_6$ and carcinoembryonic antigen cell adhesion molecule 5 (CEACAM5) to be suitable targets to identify PDAC, distinguishing tumor tissue from TAP or normal pancreatic parenchyma, and also allowing sensitive and specific metastatic lymph node detection^{13,14}. Interestingly, after neoadjuvant chemotherapy, $\alpha_v\beta_6$ expression remained unchanged in vital tumor cells, whereas CEACAM5 expression was reduced¹⁴. From previous research, we know that not only tumor cells are of influence in cancer progression, the formation of metastases, and the varying response seen after neoadjuvant treatment. Cells of the tumor microenvironment (e.g. cancer-associated fibroblasts and immune cells) are of importance too, and could be considered for both imaging and therapeutic purposes^{15,16}. In addition to CEACAM5 and integrin $\alpha_v\beta_6$, the overexpression of mesothelin¹⁷⁻²³, prostate-specific membrane antigen (PSMA)²⁴⁻²⁸, urokinase-type plasminogen activator receptor (uPAR)^{13,29-31}, fibroblast activation protein alpha (FAP)³²⁻³⁴, integrin subunit α_5 (ITGA5)³⁵ and epidermal growth factor receptor (EGFR) has been described in PDAC tissue, suggesting their candidacy as imaging targets for PDAC.

This study aims to evaluate the immunohistochemical expression of potential molecular imaging targets integrin $\alpha_v\beta_6$, CEACAM5, mesothelin, PSMA, uPAR, FAP, ITGA5 and EGFR for the identification of vital residual PDAC and metastatic lymph nodes after neoadjuvant FOLFIRINOX treatment^{13,14,17-37}.

METHODS

Patient and Material selection

Patients admitted to the Amsterdam UMC (location AMC) diagnosed with PDAC and treated with neoadjuvant FOLFIRINOX treatment (consisting of folinic acid, 5'-fluorouracil, irinotecan, and oxaliplatin) were retrospectively included. After surgical resection, representative formalin-fixed paraffin-embedded (FFPE) tissue blocks containing tumor, normal pancreatic parenchyma, and TAP, as well as tumor positive and negative lymph nodes, were selected and obtained from the Department of Pathology (Amsterdam UMC, location AMC). Clinicopathologic characteristics were obtained from medical records. The need for ethical approval and individual consent was waived by the Institutional Medical Ethics Committee, and this study conducted in accordance with the Declaration of Helsinki.

Immunohistochemistry

FFPE tissue sections at four μm thickness were sliced and stained for integrin $\alpha_v\beta_6$, CEACAM5, mesothelin, PSMA, uPAR, FAP, ITGA5 and EGFR. After deparaffinization in

xylene and rehydration in a stepwise series of alcohol solutions, endogenous peroxidase activity was blocked with 0.3% hydrogen peroxide in water for 20 minutes. Antigen retrieval was performed as described in Supplementary Table 1. Following antigen retrieval, slides stained for FAP were incubated for 10 minutes with Protein Block (Dako, Glostrup, Denmark). All slides were incubated overnight at room temperature with primary antibodies (Supplementary Table 1). Slides were washed in phosphate-buffered saline (PBS) and incubated for 30 minutes at room temperature with an HRP-labelled secondary antibody (anti-mouse, anti-rabbit (Envision, Dako, Glostrup, Denmark) or anti-donkey (Invitrogen, Carlsbad, USA)). After being rinsed with PBS, immunoreactions were visualized using DAB substrate buffer (Dako, Glostrup, Denmark) for ten minutes and counterstained using Mayer's hematoxylin for 30 seconds. After dehydration at 37°C, the slides were mounted with PERTEX® (Leica Microsystems, Wetzlar, Germany).

Evaluation of immunoreactivity

Evaluation of immunoreactivity was performed by two independent pathologists in tandem (A.F.S. and J.V.) and was conducted using the semi-quantitative H-score^{38,39}. Consensus was reached for all patients. This score takes into account both staining intensity and percentage of cells stained and is used by multiplying the staining intensity (0, 1, 2, or 3) by the percentage of cells expressing the target at this intensity (0-100%), resulting in a score ranging from 0 to 300. As a result, higher H-scores indicate more intense staining in a higher percentage of cells.

To define the contrast that a molecular target provides in distinguishing PDAC from normal pancreatic parenchyma or TAP, the Tumor to Normal Ratio (TNR) was established. The TNR was calculated by dividing the Tumor H-score by the Normal H-score (average H-score of normal pancreatic parenchyma and TAP). The H-score for Normal was defined as 1 when no expression was seen in TAP or normal pancreatic parenchyma.

The lymph node detection potential was evaluated by calculating sensitivity, specificity, positive predictive value (PPV), and negative predictive value (NPV) of selected biomarkers to correctly identify tumor positive lymph nodes. Sensitivity was calculated by dividing the true positive lymph nodes (TPLN) by the sum of TPLN and the false-negative lymph nodes (FNLN). Specificity was calculated by dividing the true negative lymph nodes (TNLN) by the sum of the TNLN and false-positive lymph nodes (FPLN). PPV was calculated by dividing the TPLN by the sum of TPLN and FPLN. NPV was calculated by dividing the TNLN by the sum of the TNLN and FNLN.

Statistical analysis

Statistical analysis was performed using SPSS version 25 (IBM SPSS, Inc., Chicago, USA) and GraphPad Prism 8 (GraphPad Software, Inc., San Diego, USA). Continuous descriptive

data respecting a Gaussian distribution were displayed as mean (standard deviation), or median (interquartile range) when non-parametric. Categorical data were displayed as frequencies and percentages. H-scores were compared using the Kruskal Wallis one way ANOVA test with post hoc Bonferroni correction for multiple testing. Results were considered significant when $p < 0.05$.

RESULTS

Patient characteristics

FFPE tissue from resection specimens of 32 patients treated with neoadjuvant FOLFIRINOX was included. Tissue containing primary tumor and normal pancreatic parenchyma from 32 patients, tumor associated TAP from 16 of these patients, and 24 tumor-positive and 56 tumor-negative lymph nodes were included. Primary tumor and normal pancreatic parenchyma tissue were stained for all eight biomarkers. Tissue containing TAP and lymph nodes were stained only for the four best performing biomarkers ($\alpha_v\beta_6$, CEACAM5, mesothelin and PSMA), as described in the section below. Patient characteristics are summarized in **Table 1**.

TABLE 1. Patient characteristics

		N = 32
Age	Mean (SD)	64.3 (8.8)
Sex	Male	17 (53%)
	Female	15 (47%)
Cycles of neoadjuvant FOLFIRINOX	Median (IQR)	4.5 (2)
ypT	1	4 (13%)
	2	8 (25%)
	3	17 (53%)
	4	3 (9%)
ypN	0	12 (37%)
	1	20 (63%)
ypM	0	31 (97%)
	1	1 (3%)
Differentiation	Good	5 (16%)
	Moderate	16 (50%)
	Poor	8 (25%)
	Missing	3 (16%)
Tumor diameter (mm)	Median (IQR)	30 (23.3)
Total lymph nodes	Median (IQR)	16 (8.8)
Tumor positive lymph nodes	Median (IQR)	1.5 (3)

Abbreviations: SD, standard deviation; IRQ, interquartile range; ypT, pathological tumor stage after neoadjuvant therapy; ypN, pathological nodal stage after neoadjuvant therapy; ypM, pathological metastatic stage after neoadjuvant therapy.

Biomarker expression in primary tumor tissue

All biomarkers, except for ITGA5 and FAP (both mean H-score of 0), were expressed by either tumor- or stromal cells with a median and interquartile range (IQR) tumor H-score of 270 (IQR 50) for $\alpha_v\beta_6$, 135 (IQR 168) for CEACAM5, 240 (IQR 67) for mesothelin, 60 (IQR 115) for PSMA, and 30 (IQR 50) for uPAR. Integrin $\alpha_v\beta_6$, CEACAM5, and mesothelin demonstrated membrane-bound tumor cell expression. PSMA was expressed on the endothelium of tumor-associated neovasculature. EGFR showed equal expression in both tumor and normal pancreatic parenchyma. uPAR was expressed very weakly on a low percentage of stromal cells (fibroblasts), but showed high expression by pancreatic islets of Langerhans. Based on these results, uPAR, FAP, ITGA5, and EGFR were excluded from further analyses. Expression patterns of integrin $\alpha_v\beta_6$, CEACAM5, mesothelin and PSMA are depicted in **Figure 1**. Expression patterns of the excluded biomarkers uPAR, FAP, ITGA5 and EGFR are depicted in **Supplementary Figure 1**. Results from the immunohistochemical stainings are summarized in **Table 2**.

Tumor-to-Normal Ratio (TNR)

Integrin $\alpha_v\beta_6$, CEACAM5, mesothelin, and PSMA all exhibited significantly higher H-scores on PDAC tissue compared to normal pancreatic parenchyma and TAP ($P < 0.001$), as depicted in **Figure 1 and 2**. Further analysis of H-scores resulted in a TNR of 4.1 for integrin $\alpha_v\beta_6$, 28.5 for CEACAM5, 25.5 for mesothelin and 99.4 for PSMA.

Biomarker expression in (therapy induced) fibrosis

Integrin $\alpha_v\beta_6$, CEACAM5 and mesothelin showed no expression on (therapy induced) fibrotic tissue. PSMA was expressed by neoangiogenic endothelium in close proximity to cancer cells, however not by the cancer cells themselves. After neoadjuvant therapy, capillaries are still present and express PSMA. It is, however, impossible to determine whether these are neoangiogenic capillaries in a former tumor bed, or 'normal' capillaries that were never associated with cancer growth.

Lymph node detection potential

Examples of IHC stainings of tumor positive lymph nodes are depicted in **Figure 3**. IHC staining identified 24 true positive (TP) and 56 true negative (TN) lymph nodes when staining for integrin $\alpha_v\beta_6$, 20 TP and 60 TN lymph nodes for CEACAM5, 16 TP and 63 TN lymph nodes for mesothelin and 15 TP and 24 TN lymph nodes for PSMA. This resulted in a sensitivity and specificity of 100% and 100% for integrin $\alpha_v\beta_6$, 83% and 100% for CEACAM5, 67% and 100% for mesothelin and 65% and 32% for PSMA, respectively, as summarized in **Table 3**. PSMA staining was only expressed by lymph nodes germinal centers, not by metastatic tumor ducts. An overview of IHC analysis results is provided in **Table 3**.

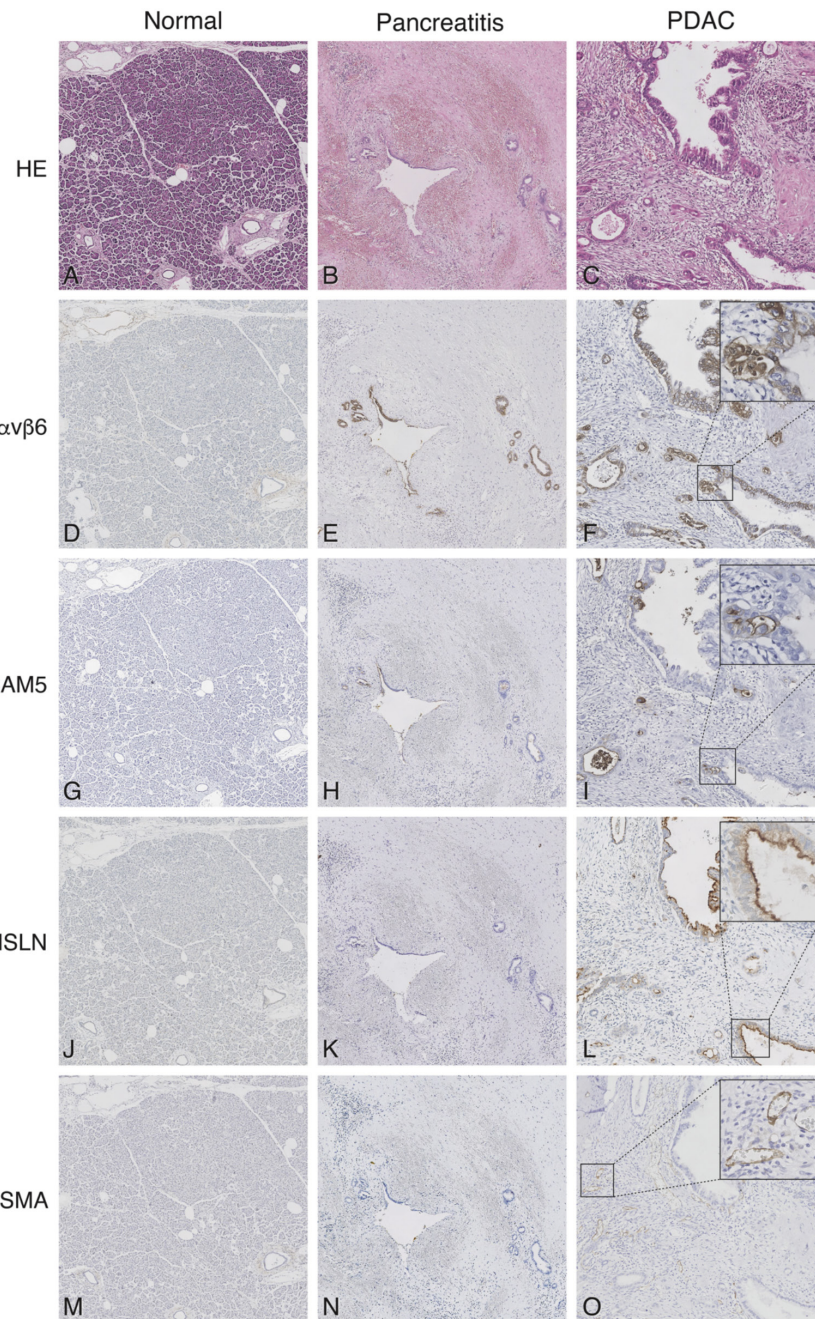

FIGURE 1. Overview of immunohistochemical staining

Representative images of HE (A-C), integrin $\alpha_v\beta_6$ (D-F), CEACAM5 (G-I), mesothelin (J-L) and PSMA (M-O) expression on normal pancreatic parenchyma, tumor induced pancreatitis and PDAC. All images are at 5x magnification, zoom images in C, F, I, L and O at 40x magnification. Abbreviations: HE, hematoxylin eosin; $\alpha_v\beta_6$, integrin $\alpha_v\beta_6$; CEACAM5, carcinoembryonic antigen cell adhesion molecule 5; MSLN, mesothelin; PSMA, prostate-specific membrane antigen.

TABLE 2. Overview of investigated molecular targets

Target	Previous research	TNR	Sensitivity lymph node metastases	Specificity lymph node metastases	Other structures expressing target
$\alpha_v\beta_6$	13,14,47,50	4.1	100	100	Duodenum, normal pancreatic parenchyma
CEACAM5	13,14,36,51,52	28.5	83	100	
Mesothelin	17–23	25.5	67	100	Mesothelium
PSMA	24–28	99.4	65	32	Duodenum, germ centers in lymph nodes
EGFR	13,37,53	N/A	N/A	N/A	Duodenum, normal pancreatic parenchyma
uPAR	13,29–31	N/A	N/A	N/A	Pancreatic islets, neuroendocrine cells, duodenum
FAP	32–34	N/A	N/A	N/A	Nerve, muscle, lymphocytes
ITGA5	35	N/A	N/A	N/A	Endothelium, duodenum, islet-progenitor acinar cells

Abbreviations: TNR, Tumor to Normal ratio (as described in methods); $\alpha_v\beta_6$, integrin $\alpha_v\beta_6$; CEACAM5, carcinoembryonic antigen cell adhesion molecule 5; PSMA, prostate-specific membrane antigen; EGFR, epidermal growth factor receptor; uPAR, urokinase-type plasminogen activator receptor; FAP, fibroblast activating protein; ITGA5, integrin α

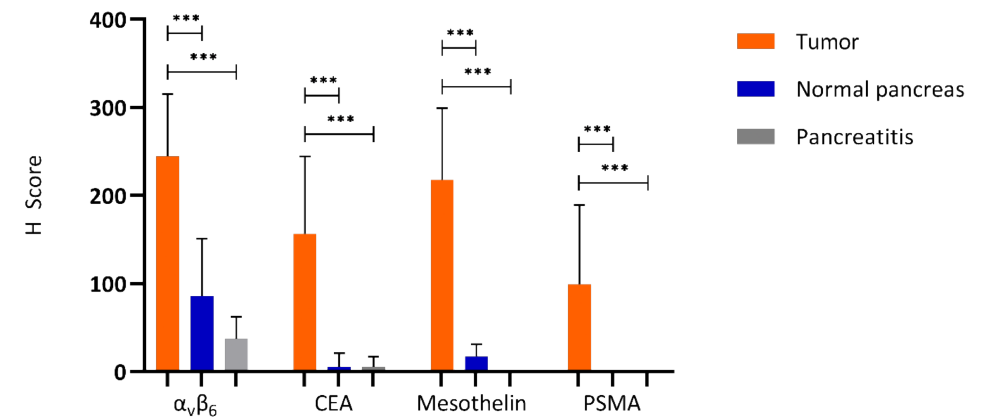

FIGURE 2. H-scores of selected molecular targets

Representative diagrams of H-scores of integrin $\alpha_v\beta_6$, CEACAM5, mesothelin and PSMA on tumor (PDAC), normal and tumor induced pancreatitis. H-scores were determined as described in Material and Methods. Abbreviations: CEACAM5, carcinoembryonic antigen cell adhesion molecule 5; PSMA, prostate-specific membrane antigen.

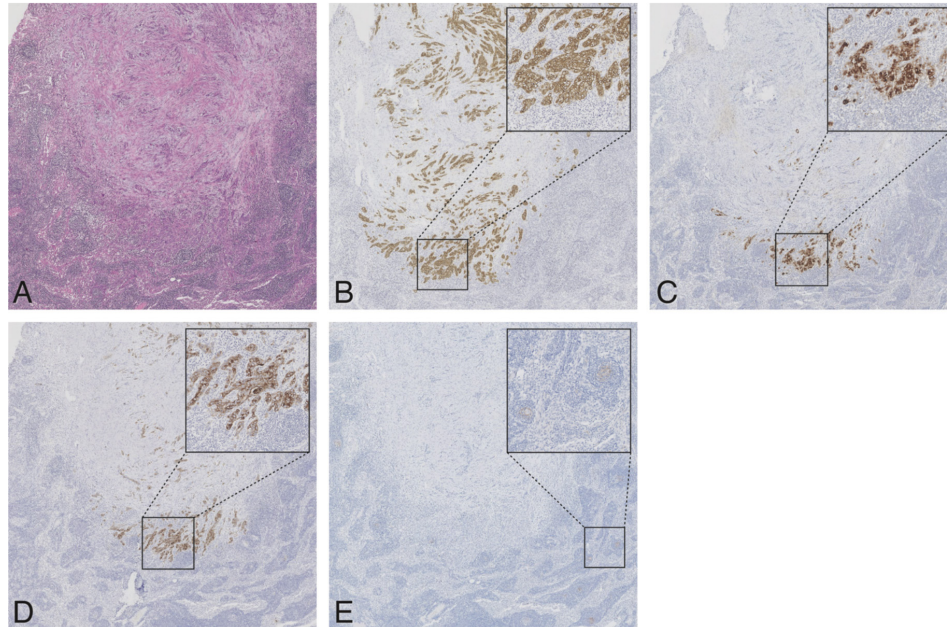

FIGURE 3. Overview of immunohistochemical stainings on a tumor positive lymph node
 Representative images of a metastatic lymph node stained for HE (A), integrin $\alpha_v\beta_6$ (B), CEACAM5 (C), mesothelin (D) and PSMA (E). All images are at 2x magnification, zoom images at 10x magnification. Abbreviations: CEACAM5, carcinoembryonic antigen cell adhesion molecule 5; PSMA, prostate-specific membrane antigen.

TABLE 3. Overview of lymph node detection potential of $\alpha_v\beta_6$, CEACAM5, mesothelin, and PSMA

	Sensitivity	Specificity	PPV	NPV
$\alpha_v\beta_6$	100	100	100	100
CEACAM5	83	100	100	94
Mesothelin	67	100	100	89
PSMA	65	32	33	75

Abbreviations: PPV, positive predictive value; NPV, negative predictive value; CEACAM5, carcinoembryonic antigen cell adhesion molecule 5; PSMA, prostate-specific membrane antigen.

DISCUSSION

Our results show significantly higher expression of integrin $\alpha_v\beta_6$, CEACAM5, mesothelin, and PSMA in PDAC tissue after neoadjuvant therapy as compared to both TAP and normal pancreatic parenchyma. No expression of integrin $\alpha_v\beta_6$, CEACAM5 and mesothelin was observed in fibrotic tissue, indicating these are potentially suitable targets for vital cancer cell identification after neoadjuvant therapy. In contrast to integrin $\alpha_v\beta_6$ and CEACAM5, which are also highly sensitive and specific in detecting metastatic lymph

nodes, mesothelin and PSMA seem less suitable for this second application.

In line with our previous results, a significant difference in expression of integrin $\alpha_v\beta_6$ was seen between PDAC tissue and both TAP and normal pancreatic parenchyma. However, in comparison to the other evaluated markers, a low Tumor to Normal Ratio was found due to moderate expression of $\alpha_v\beta_6$ on normal pancreatic ducts¹⁴. Moreover, we have previously described integrin $\alpha_v\beta_6$ expression after neoadjuvant therapy in PDAC as being twice as high in comparison to normal pancreatic parenchyma and four times higher in PDAC compared to TAP¹⁴. Results from the present study are similar, demonstrating integrin $\alpha_v\beta_6$ expression in PDAC to be almost three times higher compared to normal pancreatic parenchyma and 7.5 times higher compared to TAP. Before neoadjuvant treatment, CEACAM5 expression was absent in both normal and inflamed pancreatic parenchyma. Interestingly, our previous study described absence of CEACAM5 expression in 2/6 PDAC samples after neoadjuvant treatment¹⁴. Lack of CEACAM5 expression was seen in only 1/6 patient in this study. Two possible reasons for the reduced expression observed by Tummers *et al.* are tumor heterogeneity, in which CEACAM5 expression is selectively diminished by therapy in a subset of tumor cells, or a selective effect of therapy on the cell genome resulting in clonal evolution^{14,40–42}.

Although absolute PSMA expression was lower compared to other molecular targets, specificity for staining tumor associated vessels as well as the contrast seen between normal pancreatic parenchyma and TAP was high (TNR = 99.4). Considering the high sensitivity of both PET and fluorescence imaging (PET 10^{-11} to 10^{-12} M, NIRF 10^{-9} to 10^{-12} M)⁴³, the lower absolute expression might not pose a problem. However, considering the nature of targeting, i.e. neoangiogenic endothelial cells, the lack of expression in metastatic lymph nodes would be a limiting factor for PSMA-based targeting. A possible explanation for the absence of PSMA expression in lymph node metastases might lie in the biology of this receptor or lower density of neoangiogenic vessels. PSMA is a type II transmembrane protein upregulated in the neoangiogenesis pathway of solid tumors. Previous clinical and preclinical evidence suggest this pathway is highly activated in primary tumors, however metastatic lymph node development might rely on other pathways. This is demonstrated by the failure of antiangiogenic therapies to completely diminish (lymph node) metastases^{44,45}. Previous research shows sprouting angiogenesis is mostly involved in primary tumor angiogenesis, whereas mechanisms such as vessel co-option and intussusception have been implicated in the growth of various cancer metastases, and are possibly also more relevant in lymph node metastases development⁴⁶.

As reported by most studies investigating epithelial targets, the exact influence of patchy growth patterns on tracer accumulation and imaging results is uncertain. Although first results from tumor-specific pancreatic carcinoma PET-CT research look promising⁴⁷,

future clinical trials will have to provide more insight as to whether heterogenic tracer distribution throughout a larger tumor volume will provide sufficient imaging contrast. The high expression of integrin $\alpha_v\beta_6$, CAECAM5, mesothelin, and PSMA, might suggest a functional role of these proteins in the development of PDAC, through for example the β -catenin/wnt signaling pathway, as recently described by Argentiero *et al.*⁴⁸. In line with that, it could be speculated that by suppression of chemokine production by signalling of the previously mentioned proteins, T-cell infiltration can be halted and tumor progression is supported.

Depending on the purpose of imaging, optimal target selection can vary. Integrin $\alpha_v\beta_6$ and CEA might provide the most versatile imaging targets, offering both primary tumor detection as well as sensitive and specific lymph node imaging. Mesothelin and PSMA, however, are equally suitable for primary detection but lack accuracy in detecting metastatic lymph nodes. Results from previous work from our group demonstrate the feasibility of CEA-targeted imaging in pancreatic cancer patients. Results show tumor specific tracer accumulation and identified previously unseen tumor nodules³⁶. The present study shows that FAP, ITGA5 and EGFR are unsuitable targets for molecular imaging of PDAC as FAP and ITGA5 expression was minimal and EGFR was equally expressed by PDAC and normal pancreatic parenchyma. However, a recent study using a FAP targeted PET radioligand, [⁶⁸Ga]-FAPI, was able to detect 51/51 PDAC lesions (mean SUVmax of ~ 10)³², EGFR targeting cetuximab-IRDye800 was able to detect 7/7 pancreatic lesions using NIRF imaging³⁷, and a recent IHC study described strong ITGA5 expression in the tumor stroma of 66% out of 137 primary PDAC samples (without neoadjuvant treatment)³⁵. These results put the limited translational value of IHC studies in predicting clinical imaging results into perspective, and demonstrate that more than just receptor expression is involved in reaching successful tracer uptake in tumor tissue. Future animal studies will have to provide more information on the success of targeting these biomarkers for imaging.

Possible limitations of this study include a relatively small sample size, semi-quantitative analysis of IHC results and the lack of knowledge regarding biomarker expression in these patients before neoadjuvant therapy. Direct comparison before and after therapy was unfortunately not possible, as no pre-operative tissue was available. Nonetheless, due to previous work within our group and the fact that only targets with known overexpression were investigated in a substantial number of patients, we feel confident that expression levels in these tumors represent the general population and provide clinically relevant information.

In conclusion, integrin $\alpha_v\beta_6$, CEACAM5, mesothelin, and PSMA are potential suitable targets for both pre-operative as well as intraoperative molecular imaging before and

after neoadjuvant FOLFIRINOX treatment, as will have to be confirmed by future clinical imaging studies. Using PET-CT, NIRF, or other molecular imaging modalities, both integrin $\alpha_v\beta_6$ and CEACAM5 show most promise as molecular targets for the imaging of PDAC and metastatic lymph nodes, as is currently being further investigated in the PANSCAN trial and other clinical studies⁴⁹.

REFERENCES

1. Latenstein AEJ, van der Geest LGM, Bonsing BA, et al. Nationwide trends in incidence, treatment and survival of pancreatic ductal adenocarcinoma. *Eur J Cancer Oxf Engl 1990*. 2020;125:83–93.
2. Barugola G, Partelli S, Marcucci S, et al. Resectable pancreatic cancer: who really benefits from resection? *Ann Surg Oncol*. 2009;16:3316–3322.
3. Stathis A, Moore MJ. Advanced pancreatic carcinoma: current treatment and future challenges. *Nat Rev Clin Oncol*. 2010;7:163–172.
4. Verbeke CS. Resection margins in pancreatic cancer. *Surg Clin North Am*. 2013;93:647–662.
5. Tummers WS, Groen JV, Sibinga Mulder BG, et al. Impact of resection margin status on recurrence and survival in pancreatic cancer surgery. *Br J Surg*. . Epub ahead of print March 18, 2019. DOI: 10.1002/bjs.11115.
6. Neoptolemos JP, Palmer DH, Ghaneh P, et al. Comparison of adjuvant gemcitabine and capecitabine with gemcitabine monotherapy in patients with resected pancreatic cancer (ESPAC-4): a multicentre, open-label, randomised, phase 3 trial. *Lancet Lond Engl*. 2017;389:1011–1024.
7. Yeo CJ, Cameron JL, Lillemoie KD, et al. Pancreaticoduodenectomy for cancer of the head of the pancreas. 201 patients. *Ann Surg*. 1995;221:721–733.
8. Ghaneh P, Kleeff J, Halloran CM, et al. The Impact of Positive Resection Margins on Survival and Recurrence Following Resection and Adjuvant Chemotherapy for Pancreatic Ductal Adenocarcinoma. *Ann Surg*. 2019;269:520–529.
9. Gerritsen A, Molenaar IQ, Bollen TL, et al. Preoperative characteristics of patients with presumed pancreatic cancer but ultimately benign disease: a multicenter series of 344 pancreatoduodenectomies. *Ann Surg Oncol*. 2014;21:3999–4006.
10. Ferrone CR, Marchegiani G, Hong TS, et al. Radiological and surgical implications of neoadjuvant treatment with FOLFIRINOX for locally advanced and borderline resectable pancreatic cancer. *Ann Surg*. 2015;261:12–17.
11. Vahrmeijer AL, Hutteman M, van der Vorst JR, et al. Image-guided cancer surgery using near-infrared fluorescence. *Nat Rev Clin Oncol*. 2013;10:507–518.
12. Ghaneh P, Hanson R, Titman A, et al. PET-PANC: multicentre prospective diagnostic accuracy and health economic analysis study of the impact of combined modality 18fluorine-2-fluoro-2-deoxy-d-glucose positron emission tomography with computed tomography scanning in the diagnosis and management of pancreatic cancer. *Health Technol Assess Winch Engl*. 2018;22:1–114.
13. de Geus SWL, Boogerdt LSF, Swijnenburg R-J, et al. Selecting Tumor-Specific Molecular Targets in Pancreatic Adenocarcinoma: Paving the Way for Image-Guided Pancreatic Surgery. *Mol Imaging Biol MIB Off Publ Acad Mol Imaging*. 2016;18:807–819.
14. Tummers WS, Farina-Sarasqueta A, Boonstra MC, et al. Selection of optimal molecular targets for tumor-specific imaging in pancreatic ductal adenocarcinoma. *Oncotarget*. . Epub ahead of print 26 2017. DOI: 10.18632/oncotarget.18232.
15. Porcelli L, Iacobazzi RM, Di Fonte R, et al. CAFs and TGF- β Signaling Activation by Mast Cells Contribute to Resistance to Gemcitabine/Nabpaclitaxel in Pancreatic Cancer. *Cancers*.;11 . Epub ahead of print March 7, 2019. DOI: 10.3390/cancers11030330.
16. Ryzhov SV, Pickup MW, Chytil A, et al. Role of TGF- β signaling in generation of CD39+CD73+ myeloid cells in tumors. *J Immunol Baltim Md 1950*. 2014;193:3155–3164.
17. Argani P, Iacobuzio-Donahue C, Ryu B, et al. Mesothelin is overexpressed in the vast majority of ductal adenocarcinomas of the pancreas: identification of a new pancreatic cancer marker by serial analysis of gene expression (SAGE). *Clin Cancer Res Off J Am Assoc Cancer Res*. 2001;7:3862–3868.
18. Einama T, Kamachi H, Nishihara H, et al. Co-expression of mesothelin and CA125 correlates with unfavorable patient outcome in pancreatic ductal adenocarcinoma. *Pancreas*. 2011;40:1276–1282.
19. Hassan R, Laszik ZG, Lerner M, et al. Mesothelin is overexpressed in pancreaticobiliary adenocarcinomas but not in normal pancreas and chronic pancreatitis. *Am J Clin Pathol*. 2005;124:838–845.
20. Ordóñez NG. Application of mesothelin immunostaining in tumor diagnosis. *Am J Surg Pathol*. 2003;27:1418–1428.
21. Frank R, Li S, Ahmad NA, et al. Mesothelin expression in pancreatic mucinous cysts. *Am J Clin Pathol*. 2014;142:313–319.
22. Lin F, Chen ZE, Wang HL. Utility of immunohistochemistry in the pancreatobiliary tract. *Arch Pathol Lab Med*. 2015;139:24–38.
23. Lamberts LE, Menke-van der Houven van Oordt CW, ter Weele EJ, et al. ImmunoPET with Anti-Mesothelin Antibody in Patients with Pancreatic and Ovarian Cancer before Anti-Mesothelin Antibody-Drug Conjugate Treatment. *Clin Cancer Res Off J Am Assoc Cancer Res*. 2016;22:1642–1652.
24. Ren H, Zhang H, Wang X, et al. Prostate-specific membrane antigen as a marker of pancreatic cancer cells. *Med Oncol Northwood Lond Engl*. 2014;31:857.
25. Chang SS, Reuter VE, Heston WD, et al. Five different anti-prostate-specific membrane antigen (PSMA) antibodies confirm PSMA expression in tumor-associated neovasculature. *Cancer Res*. 1999;59:3192–3198.
26. Mhawech-Fauceglia P, Zhang S, Terracciano L, et al. Prostate-specific membrane antigen (PSMA) protein expression in normal and neoplastic tissues and its sensitivity and specificity in prostate adenocarcinoma: an immunohistochemical study using multiple tumour tissue microarray technique. *Histopathology*. 2007;50:472–483.
27. Milowsky MI, Nanus DM, Kostakoglu L, et al. Vascular targeted therapy with anti-prostate-specific membrane antigen monoclonal antibody J591 in advanced solid tumors. *J Clin Oncol Off J Am Soc Clin Oncol*. 2007;25:540–547.
28. Sahbai S, Rieping P, Pfannenbergs C, et al. Pancreatic Ductal Adenocarcinoma With High Radiotracer Uptake in 68Ga-Prostate-Specific Membrane Antigen PET/CT. *Clin Nucl Med*. 2017;42:717–718.
29. de Geus SW, Baart VM, Boonstra MC, et al. Prognostic Impact of Urokinase Plasminogen Activator Receptor Expression in Pancreatic Cancer: Malignant Versus Stromal Cells. *Biomark Insights*.;12 . Epub ahead of print June 22, 2017. DOI: 10.1177/1177271917715443.
30. Boonstra MC, Verspaget HW, Ganesh S, et al. Clinical applications of the urokinase receptor (uPAR) for cancer patients. *Curr Pharm Des*. 2011;17:1890–1910.
31. Hildenbrand R, Niedergethmann M, Marx A, et al. Amplification of the Urokinase-Type Plasminogen Activator Receptor (uPAR) Gene in Ductal Pancreatic Carcinomas Identifies a Clinically High-Risk Group.

- Am J Pathol.* 2009;174:2246–2253.
32. Kratochwil C, Flechsig P, Lindner T, et al. 68Ga-FAPI PET/CT: Tracer Uptake in 28 Different Kinds of Cancer. *J Nucl Med.* 2019;60:801–805.
 33. Shi M, Yu D-H, Chen Y, et al. Expression of fibroblast activation protein in human pancreatic adenocarcinoma and its clinicopathological significance. *World J Gastroenterol WJG.* 2012;18:840–846.
 34. Giesel FL, Kratochwil C, Lindner T, et al. 68Ga-FAPI PET/CT: Biodistribution and Preliminary Dosimetry Estimate of 2 DOTA-Containing FAP-Targeting Agents in Patients with Various Cancers. *J Nucl Med.* 2019;60:386–392.
 35. Kuninty PR, Bansal R, De Geus SWL, et al. ITGA5 inhibition in pancreatic stellate cells attenuates desmoplasia and potentiates efficacy of chemotherapy in pancreatic cancer. *Sci Adv.* 2019;5:eaax2770.
 36. Hoogstins CES, Boogerd LSF, Sibinga Mulder BG, et al. Image-Guided Surgery in Patients with Pancreatic Cancer: First Results of a Clinical Trial Using SGM-101, a Novel Carcinoembryonic Antigen-Targeting, Near-Infrared Fluorescent Agent. *Ann Surg Oncol.* 2018;25:3350–3357.
 37. Tummers WS, Miller SE, Teraphongphom NT, et al. Intraoperative Pancreatic Cancer Detection using Tumor-Specific Multimodality Molecular Imaging. *Ann Surg Oncol.* 2018;25:1880–1888.
 38. Hirsch FR, Varella-Garcia M, Bunn PA, et al. Epidermal growth factor receptor in non-small-cell lung carcinomas: correlation between gene copy number and protein expression and impact on prognosis. *J Clin Oncol Off J Am Soc Clin Oncol.* 2003;21:3798–3807.
 39. John T, Liu G, Tsao M-S. Overview of molecular testing in non-small-cell lung cancer: mutational analysis, gene copy number, protein expression and other biomarkers of EGFR for the prediction of response to tyrosine kinase inhibitors. *Oncogene.* 2009;28 Suppl 1:S14–23.
 40. Sahoo S, Lester SC. Pathology of breast carcinomas after neoadjuvant chemotherapy: an overview with recommendations on specimen processing and reporting. *Arch Pathol Lab Med.* 2009;133:633–642.
 41. Letai A. Cell Death and Cancer Therapy: Don't Forget to Kill the Cancer Cell! *Clin Cancer Res Off J Am Assoc Cancer Res.* 2015;21:5015–5020.
 42. Merlo LMF, Pepper JW, Reid BJ, et al. Cancer as an evolutionary and ecological process. *Nat Rev Cancer.* 2006;6:924–935.
 43. James ML, Gambhir SS. A molecular imaging primer: modalities, imaging agents, and applications. *Physiol Rev.* 2012;92:897–965.
 44. Jeong H-S, Jones D, Liao S, et al. Investigation of the Lack of Angiogenesis in the Formation of Lymph Node Metastases. *JNCI J Natl Cancer Inst.*;107 . Epub ahead of print June 10, 2015. DOI: 10.1093/jnci/djv155.
 45. Padera TP, Kuo AH, Hoshida T, et al. Differential response of primary tumor versus lymphatic metastasis to VEGFR-2 and VEGFR-3 kinase inhibitors cediranib and vandetanib. *Mol Cancer Ther.* 2008;7:2272–2279.
 46. Carmeliet P, Jain RK. Molecular mechanisms and clinical applications of angiogenesis. *Nature.* 2011;473:298–307.
 47. Kimura RH, Wang L, Shen B, et al. Evaluation of integrin $\alpha\beta 6$ cystine knot PET tracers to detect cancer and idiopathic pulmonary fibrosis. *Nat Commun.* 2019;10:4673.
 48. Argentiero A, De Summa S, Di Fonte R, et al. Gene Expression Comparison between the Lymph Node-Positive and -Negative Reveals a Peculiar Immune Microenvironment Signature and a Theranostic Role for WNT Targeting in Pancreatic Ductal Adenocarcinoma: A Pilot Study. *Cancers.*;11 . Epub ahead of print July 4, 2019. DOI: 10.3390/cancers11070942.
 49. Tummers WS, Willmann JK, Bonsing BA, et al. Advances in Diagnostic and Intraoperative Molecular Imaging of Pancreatic Cancer. *Pancreas.* 2018;47:675–689.
 50. Tummers WS, Kimura RH, Abou-Elkacem L, et al. Development and Preclinical Validation of a Cysteine Knottin Peptide Targeting Integrin $\alpha\beta 6$ for Near-infrared Fluorescent-guided Surgery in Pancreatic Cancer. *Clin Cancer Res.* 2018;24:1667–1676.
 51. Boonstra MC, Tolner B, Schaafsma BE, et al. Preclinical evaluation of a novel CEA-targeting near-infrared fluorescent tracer delineating colorectal and pancreatic tumors. *Int J Cancer.* 2015;137:1910–1920.
 52. Metildi CA, Kaushal S, Luiken GA, et al. Advantages of fluorescence-guided laparoscopic surgery of pancreatic cancer labeled with fluorescent anti-carcinoembryonic antigen antibodies in an orthotopic mouse model. *J Am Coll Surg.* 2014;219:132–141.
 53. Handra-Luca A, Hammel P, Sauvagnet A, et al. EGFR expression in pancreatic adenocarcinoma. Relationship to tumour morphology and cell adhesion proteins. *J Clin Pathol.* 2014;67:295–300.

SUPPLEMENTARY

SUPPLEMENTARY TABLE 1. Monoclonal Antibody Selection and Immunohistochemical Protocol.

Antibody	Clone number	Host/isotype	Used concentration	Antigen retrieval	Vendor
$\alpha_5\beta_6$	6.2A1	Mouse	0.5 $\mu\text{g/ml}$	0.125% and 0.4% pepsin at 37°C	Biogen Idec MA Inc., Cambridge, USA.
CEACAM5	CI-P83-1	Mouse	0.2 $\mu\text{g/ml}$	Citrate buffer 95°C*	Santa Cruz Biotechnology, Inc., Dallas, USA
EGFR	E30	Mouse	2.86 $\mu\text{g/ml}$	0.4% pepsin and 1N HCl at 95°C	Dako, Glostrup, Denmark
uPAR	ATN-617	Mouse	1.2 $\mu\text{g/ml}$	Citrate buffer 95°C*	Kindly provided by prof. Andrew P. Mazar
FAP	AF3715	Donkey	2 $\mu\text{g/ml}$	Tris-EDTA buffer (pH 9.0) at 95°C	Invitrogen, Carlsbad, USA
ITGA5	HPA002642	Rabbit	0.2 $\mu\text{g/ml}$	Citrate buffer 95°C*	Atlas Antibodies, Bromma, Sweden
PSMA	3E6	Mouse	1.64 $\mu\text{g/L}$	Tris-EDTA buffer (pH 9.0) at 95°C	Dako, Glostrup, Denmark
Mesothelin	MN-1	Mouse	0.67 $\mu\text{g/ml}$	Tris-EDTA buffer (pH 9.0) at 95°C	Rockland Immunochemicals, Inc., Limerick, UK

Abbreviations: CEACAM5, carcinoembryonic antigen cell adhesion molecule 5; EGFR, epidermal growth factor receptor; uPAR, urokinase-type plasminogen activator receptor; FAP, fibroblast activating receptor; ITGA5, integrin α_5 ; PSMA, prostate-specific membrane antigen.

* In PT-Link module (Agilent, Santa Clara, USA).



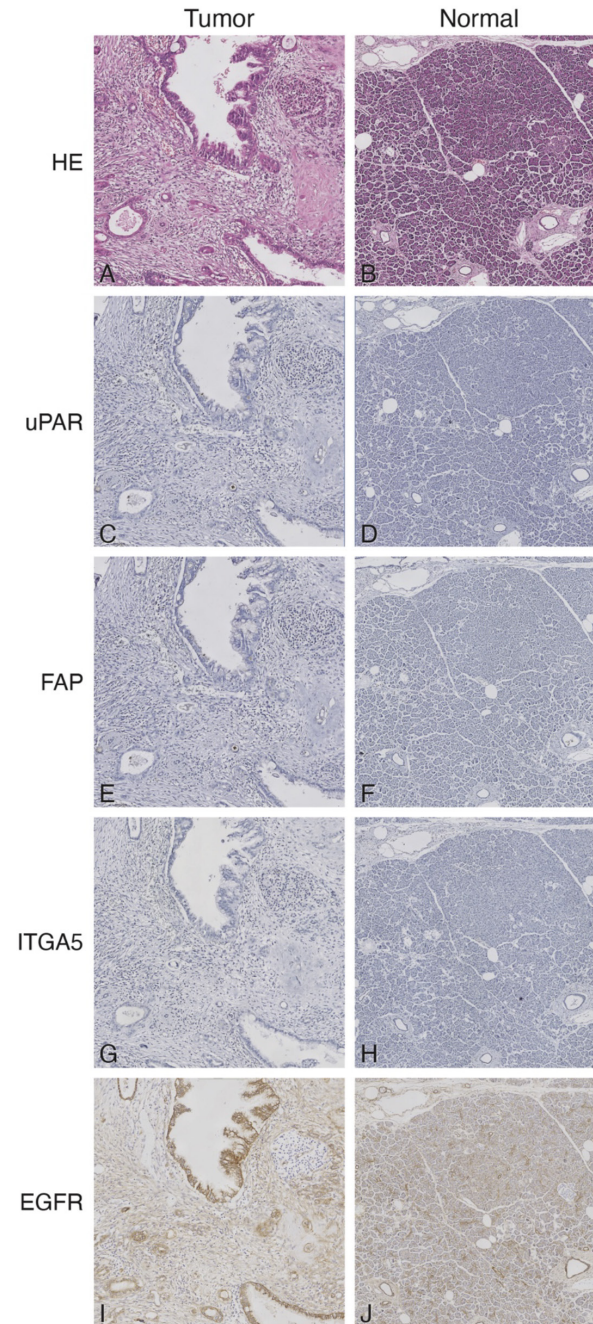

SUPPLEMENTAL FIGURE 1. Overview of immunohistochemical staining of EGFR, uPAR, FAP and ITGA5.

Representative images of HE, EGFR, uPAR, FAP and ITGA5 expression on normal pancreatic parenchyma and PDAC. All images are at 10x magnification. Abbreviations: HE, hematoxylin eosin; EGFR, epidermal growth factor receptor; uPAR, urokinase-type plasminogen activator receptor; FAP, fibroblast activating protein alpha; ITGA5, integrin subtype α_5 .