



Universiteit  
Leiden  
The Netherlands

## Case report: anterior midline decompression of a cervical epidural abscess: technical note and case series of seven patients

Zian, A.; Arts, M.P.; Gaag, N.A. van der

### Citation

Zian, A., Arts, M. P., & Gaag, N. A. van der. (2022). Case report: anterior midline decompression of a cervical epidural abscess: technical note and case series of seven patients. *Frontiers In Surgery*, 9. doi:10.3389/fsurg.2022.988565

Version: Publisher's Version

License: [Creative Commons CC BY 4.0 license](https://creativecommons.org/licenses/by/4.0/)

Downloaded from: <https://hdl.handle.net/1887/3570577>

**Note:** To cite this publication please use the final published version (if applicable).



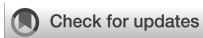

## OPEN ACCESS

## EDITED BY

Thanasis Paschalis,  
Cambridge University Hospitals NHS  
Foundation Trust, United Kingdom

## REVIEWED BY

Chandrasekaran Kaliaperumal,  
University of Edinburgh, United Kingdom  
Wanru Duan,  
Capital Medical University, China

## \*CORRESPONDENCE

Ahmed Zian  
a.zian@haaglandenmc.nl

## SPECIALTY SECTION

This article was submitted to Neurosurgery, a  
section of the journal Frontiers in Surgery

RECEIVED 07 July 2022

ACCEPTED 17 November 2022

PUBLISHED 26 December 2022

## CITATION

Zian A, Arts MP and van der Gaag NA (2022)  
Case report: Anterior midline decompression of  
a cervical epidural abscess: Technical note and  
case series of seven patients.  
Front. Surg. 9:988565.  
doi: 10.3389/fsurg.2022.988565

## COPYRIGHT

© 2022 Zian, Arts and van der Gaag. This is an  
open-access article distributed under the terms  
of the [Creative Commons Attribution License  
\(CC BY\)](https://creativecommons.org/licenses/by/4.0/). The use, distribution or reproduction in  
other forums is permitted, provided the original  
author(s) and the copyright owner(s) are  
credited and that the original publication in this  
journal is cited, in accordance with accepted  
academic practice. No use, distribution or  
reproduction is permitted which does not  
comply with these terms.

# Case report: Anterior midline decompression of a cervical epidural abscess: Technical note and case series of seven patients

Ahmed Zian<sup>1\*</sup>, Mark P. Arts<sup>1</sup> and Niels A. van der Gaag<sup>2</sup>

<sup>1</sup>Department of Neurosurgery, Haaglanden Medical Center, The Hague, Netherlands, <sup>2</sup>Department of Neurosurgery, Leiden University Medical Center (LUMC), Leiden, Netherlands

**Background:** A spinal epidural abscess (SEA) of the cervical spine is a relatively rare disease and is generally characterized by progressive neurological deterioration due to compression of the spinal cord. Up to 40% of cervical SEAs are located ventrally of the spinal cord. Urgent surgical intervention is warranted to decompress the spinal cord and collect material for cultures to guide antibiotic treatment. However, the optimal timing of the intervention is unclear, and the associated risk of spinal instability in the presence of an extensive infection is a significant clinical dilemma.

**Methods:** In this paper, we present a novel surgical technique to treat a cervical SEA by anterior decompression through a linear transvertebral midline approach. This technique has the advantage of effectively draining the ventrally located SEA and obtaining material for bacteria culture while maintaining spinal stability without additional instrumentation.

**Results:** This case study presents seven patients with cervical SEAs who were successfully treated with surgical decompression by this transvertebral linear midline technique and antibiotic treatment.

**Conclusion:** Anterior decompression through a linear transvertebral midline approach for a ventrally located cervical SEA is a safe and pragmatic surgical procedure to achieve spinal cord decompression and collect bacteria culture without destabilizing the cervical spine.

## KEYWORDS

anterior decompression, surgical treatment, spinal epidural abscess (SEA), spinal infection, epidural abscess, anterior approach, infection, cervical spinal cord compression

## Introduction

A spinal epidural abscess (SEA) is a rare disease with an estimated incidence of 2–25 cases per 100,000 hospital admissions, of which 19%–26% are located in the cervical spine (1, 2). Ventral localization of cervical SEAs is reported in 37.2% of cases, and dorsal and circumferential localization in 32.6% and 30.2%, respectively (3). A cervical SEA is associated with progressive neurological deterioration due to compression of the spinal cord, leading to an inadequate vascular blood supply with consequent ischemic changes. The majority of patients present with some kind of neurological impairment (4, 5). Most of the infections are related to hematogenous or lymphatic spread from remote sources such as dermal, dentogenic, or urinary tract infections or

endocarditis (2, 6, 7, 9, 10). Predisposing risk factors are diabetes mellitus, obesity, use of immunosuppressive medication, epidural anesthesia, and intravenous drug abuse (2, 11, 12). Regarding the causative organisms, a diverse range of micro-organisms have been described, although *Staphylococcus aureus* is the most prevalent (2).

An SEA should be treated with targeted systemic antibiotics based on bacterial culture with or without decompressive surgery, although the best strategy is not known (8, 13–16). In cases presenting with short-lasting neurological deterioration, i.e., within 24–36 h, and radiological findings of spinal cord compression, surgical decompression is the preferred initial treatment. With this strategy, it is possible to achieve the immediate reduction of spinal cord compression and to obtain material for culture tests to guide antibiotic treatment (10). Depending on the extent and localization of the SEA, various surgical approaches have been described to remove abscess tissue: anterior discectomy, corpectomy, micro-surgical aspiration by catheter drainage, and posterior approaches such as laminectomy or microscopic decompression (11, 13, 17, 18). In case of concomitant instability, spinal malalignment, or vertebral body collapse, there is a tendency for additional instrumentation, although literature is controversial as to whether this should be performed (22–24). The arguments in favor of instrumentation are biomechanical support to maintain spinal alignment and prevent kyphosis or vertebral collapse. An important argument against instrumentation refers to the risk of implant infection with associated nonunion and subsidence. Therefore, the oblique corpectomy technique without instrumentation has been described as an approach to drain ventral cervical SEAs (19, 20). In the present case series, we describe an alternative surgical technique for a ventrally located cervical SEA by a transvertebral midline decompression. The surgical procedure and outcome of seven patients is described.

## Methods

### Study design and study population

The design of the present study adopts a retrospective clinical case series. All patients with cervical SEAs who were treated with anterior decompression between 2013 and 2021 at the Haaglanden Medical Center and the Leiden University Medical Center were included in this case series. This study reviewed patients' medical records, surgical notes, and photo documentation taken during their hospital stay along with all clinical follow-up notes.

### Surgical technique

In the case of a non-septic patient, no prophylactic antibiotics were given perioperatively in order to minimize

the risk of a false-negative bacterial culture. In case of an already-initiated antibiotic treatment, this treatment was continued. In accordance with the classical anterior cervical discectomy procedure, the patients were placed in the supine position with the head in a neutral position and slightly extended. A horizontal skin incision was made at the affected cervical level, verified by a lateral radiographic examination. After exposure of the affected cervical segment(s), a vertical, linear midline trench was created up to the posterior longitudinal ligament with a large-diameter (5–7 mm), high-speed surgical drill. The trench could be easily extended over multiple vertebra and discs in the craniocaudal direction, based on extension as apparent on the preoperative MRI (Figure 1). The posterior longitudinal ligament is opened in the craniocaudal direction by a 1–2 mm Kerrison rongeur, and with extensive irrigation, abscess evacuation can be achieved without compromising the cervical integrity and stability. An intraoperative microscope was not used. No intervertebral cage or plate was implanted. At closure, a silicone vacuum drain was placed with the distal end placed under the inner layer of the deep fascia (prevertebral space) connected to a disposable drainage bag with an anti-backflow

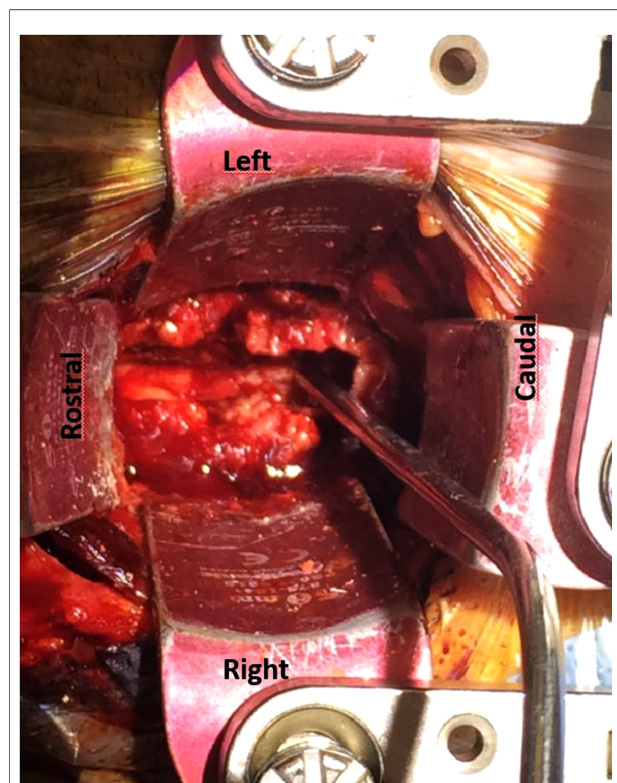

FIGURE 1

Operative image of case 4: an anterior view of the cervical spine with an anterior transvertebral decompression in the midline of vertebral bodies and intervertebral disc C4–C7. Through the trench the epidural space is reached with the dura mater as posterior border.

valve. An immobilizing rigid collar was not routinely applied. The drain was removed on postoperative day 1 or 2. Broad-spectrum systemic antibiotic treatment was started directly after the abscess evacuation to increase the likelihood of an accurate diagnosis of infection. Narrowing the broad-spectrum antibiotic and the duration of treatment was based on the sample culture of the abscess, in close consultation with the microbiologist or infectious disease specialist. A follow-up MRI scan was performed to assess the possible remaining spinal cord compression and to evaluate the effect of antibiotic treatment.

### Clinical and radiological follow-up

In our opinion, the postoperative radiological follow-up should exist of a cervical x-ray (lateral and anteroposterior view) with the patient in a sitting or standing position to assess the cervical spinal alignment with an axial load as soon as the patient is able to mobilize. In case the spinal stability is doubtful, a CT scan can be performed on the cervical spine. In order to evaluate the extent of the abscess evacuation, an MRI scan can be repeated 3 days after surgery, or earlier if indicated, in case of further postoperative neurological deterioration. In case of positive microbial tissue culture, adequate antibiotic therapy, and no further neurological deterioration, an MRI scan should be repeated after 6 weeks to evaluate the residue of the abscess followed by an adjustment of the antibiotic therapy or its discontinuation. In case of further neurological deterioration in an earlier phase, an MRI scan should be repeated earlier to evaluate the

progression of the abscess (Figure 2). Three months after surgery, a CT scan is recommended for the assessment of bone growth and fusion of the trench through the vertebral body. In case of a good recovery without signs of spinal instability, the patient can be discharged (Figure 3).

### Informed consent

As this was a retrospective study, no informed consent was retrieved.

## Results

Between January 2013 and January 2021, seven patients were identified with a cervical SEA and underwent surgical treatment in Haaglanden Medical Center and Leiden University Medical Centre. Five patients (71%) were male, and the age at surgery was in the range of 37–63 years (median 59 years). The duration between the initial symptoms and surgery was in the range of 1–21 days (median 11 days). At the time of hospital admission, all patients presented with fever, elevated serum C-reactive protein, and neurological deterioration, ranging between American Spinal Injury Association (ASIA) Impairment Scale A and C. In four patients, antibiotic treatment was administered for a different cause before the diagnosis of a cervical SEA was established. In five cases, the SEA was located only in the cervical spine, and two cases presented with an SEA in the thoracic and lumbar spine as well (Table 1).

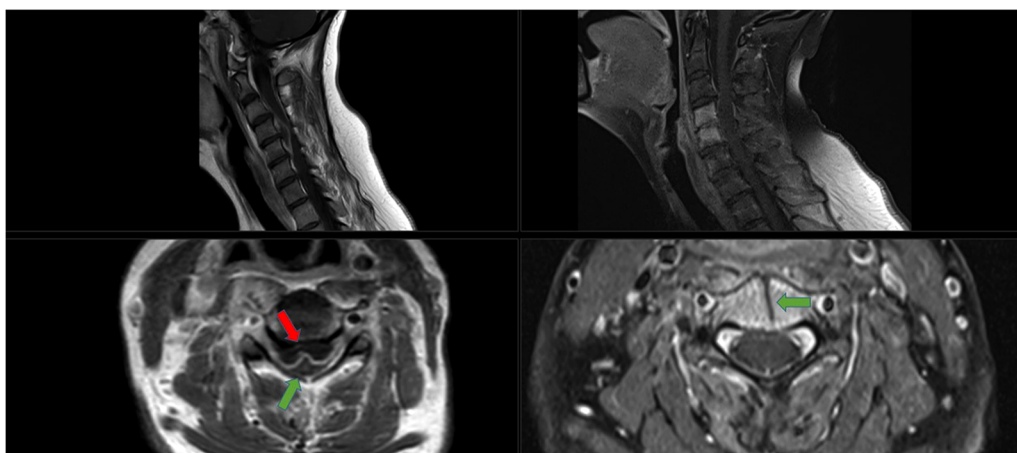

FIGURE 2

Radiological images of case 3. Left images: Pre-operative MRI of the cervical spine (T1-weighted images post-gadolinium infusion, slice thickness 4.0 mm). Upper image shows a sagittal view with a ventral cervical epidural abscess on C4–5 with compression of the spinal cord. Lower image shows the axial view, red arrow points to the abscess, green arrow the spinal cord. In between a hyper-intense contrast signal indicating the existence of an abscess capsule. Right images: Post-operative MRI of the cervical spine, 2 weeks post-operative and antibiotic treatment with cefuroxime (T1-weighted images post-gadolinium infusion, slice thickness 3.0 mm). Upper image: Sagittal view with a hyper-intense signal of the vertebral bodies of C4 and C5, but no abscess. Furthermore, the cervical spine is normal alignment; there is no sign of kyphosis or collapse of the vertebral bodies. Lower image: axial view with the green arrow pointing to the anterior transvertebral trench and the spinal cord after adequate decompression and antibiotic treatment.

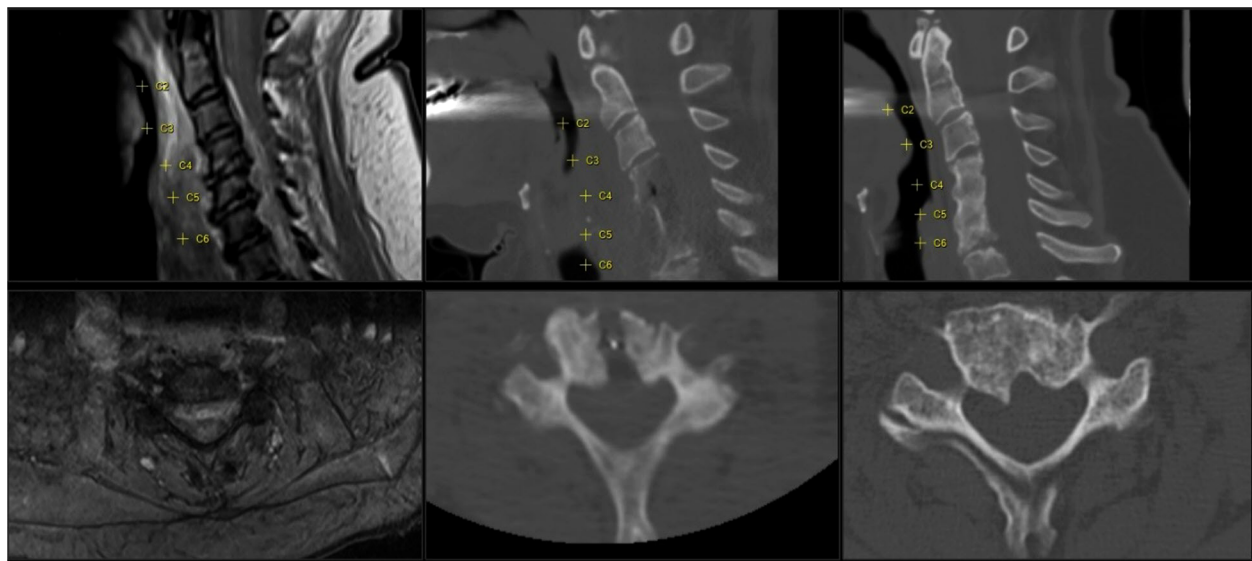

FIGURE 3

Imaging of case 2 with a cervical abscess extending from C2 to C7. Left images show the pre-operative MRI sagittal and axial view (T2 with gadolinium). Middle images show the postoperative CT (CT bone view, sagittal and axial view); the anterior transvertebral midline decompression is viewed from C4 to C6. Axial view shows corpus C5. Right images show a follow-up CT at 4 months (CT, bone view, sagittal and axial view); ossification of the gutter can be seen and vertebral fusion of C4–6.

TABLE 1 Demographic data, comorbidities, duration of symptoms in days, affected cervical levels and co-affected spinal regions.

Case (year of presentation)	Sex	Risk factors	Clinical presentation	Duration of symptoms in days prior to surgery	Pre-operative antibiotic management	Affected cervical levels	Other spinal segments affected
1 (2013)	Male	Septic, m. psoas abscess ( <i>Staphylococcus aureus</i> )	Septic shock, sedated and intubated	11	None	C3–4	None
2 (2014)	Female	Hypertension	Progressive proximal paraparesis	1	None	C2–7	L5–S1
3 (2015)	Male	Alcoholic hepatitis	Paresis UE grade 3–4	14	Cefuroxime/gentamycine	C4–5	C3–S1
4 (2015)	Male	Diabetes mellitus, old bullet injury leg, recent dental injury	Neck pain	14	None	C5–6	None
5 (2019)	Male	UTI ( <i>Escherichia coli</i> )	Neck pain, progressive weakness UE	21	Ceftriaxone/metronidazole after CT-guided puncture	C7–T1	None
6 (2020)	Female	Recent compartment syndrome arm needing fasciotomy, UTI ( <i>Klebsiella pneumoniae</i> ), bacteremia ( <i>S. aureus</i> )	Neck pain, fast motor function loss UE and LE	10	Cefuroxime	C2–5	None
7 (2021)	Male	Prostatitis ( <i>E. coli</i> )	Fall followed by right-sided hemiparesis grade 3	1	Cefuroxime	C4–6	None

Demographic data of 7 cases treated between 2013 and 2021 in The Hague, the Netherlands. Symptoms (UE, upper extremities; LE, lower extremities) and pre-operative duration are showed.

Six cases underwent an anterior decompression through a linear transvertebral midline approach without instrumentation (Table 2). In one case, additional instrumentation was implanted; a laminectomy with a posterior fixation in a secondary procedure was needed due to spondylitis with progressive kyphosis after the primary anterior transvertebral midline decompression. This was the only case that was treated with a stiff neck collar for additional anterior support after posterior fixation. In three cases, increased neurological deterioration was observed directly postoperatively, both an increase of one grade of the ASIA Impairment Scale. At the follow-up, a recovery of 1–2 scales was observed. There were no further complications

observed during the postoperative course. Microbial cultures revealed a positive identification of the causative agent in all cases (Table 2). Patients were treated with antibiotic therapy after surgery for at least 6 weeks intravenously; three cases received flucloxacillin, two cases received ceftriaxone, and two cases received cefuroxime. Four cases received prolonged antibiotic therapy orally, ranging between 1 and 9 months.

In one case, the follow-up was missing due to the patient being of foreign origin and returning to his home country. For the six other cases, the follow-up varied between 1 and 12 months (median 4 months). During the follow-up, six cases showed neurological improvement, while the condition of one patient remained unchanged.

TABLE 2 Overview of surgical and antibiotic management, peri-procedural neurological status.

Case	Surgical management	Pre-op neurological status (ASIA)	24 h post-op (ASIA)	Follow-up post-op (months)	Impairment at follow-up (ASIA)	Imaging at follow-up	Organism	Antibiotic treatment	Stiff collar immobilization
1	Anterior transvertebral midline decompression C3–4	Tetraparesis gr 3 (C)	B	3	D	MRI + CT	<i>S. aureus</i>	6 weeks flucloxacillin iv	–
2	Anterior transvertebral midline decompression C4–6	Proximal paraparesis gr 3 (D)	C	12	D	MRI + CT	<i>S. Aureus</i>	6 weeks flucloxacillin iv, 9 months orally	–
3	Anterior transvertebral midline decompression C4–5	UE paresis gr 3 (D)	D	8	E	MRI	<i>S. aureus</i>	6 weeks flucloxacillin + ceftriaxone, 4 months clindamycin	–
4	Anterior transvertebral midline decompression C4–7	UE paresis gr 3 (D)	D	N/A	N/A	N/A	<i>Rothia mucilaginosa</i>	6 weeks flucloxacillin iv	–
5	Primary anterior transvertebral midline decompression C7–T1, followed by a secondary laminectomy C4–Th1 with posterior spondylosis C3–T2	Posterior cord syndrome, maximal motor function (D)	C	12	D	CT (1, 6 and 12 months)	<i>E. coli</i>	6 weeks ceftriaxone, 4 months amoxicillin	For 6 months post-op
6	Anterior transvertebral midline decompression C4–5	Tetraplegia (A)	A	2	D	MRI	<i>S. aureus</i>	6 weeks cefuroxime	–
7	Anterior transvertebral midline decompression C4–6	Right-sided hemiparesis gr 2–3 (C)	D	1	D	MRI	<i>Escherichia coli</i>	6 weeks cefuroxime + 4 weeks cotrimoxazole	–

Treatment per patient. Neurological and treatment status: pre-operatively, 24 hours post-operatively, and at follow-up. Neurological status is described in ASIA (American Spinal Injury Association) Impairment Scale and a resume of the neurological examination expressed in the MRC-grade (Muscle Power Assessment) for the upper extremities (UE) and lower extremities (LE); A: no sensory/motor function below neurological level, B: sensory function, but no motor function below neurological level, C: less than grade 3 motor function below neurological level, D: grade 3 or more below neurological level, E: neurologically intact.

## Discussion

A cervical SEA implies a severe disease that is associated with extensive treatment and a potentially detrimental outcome. In this series, we present seven cases with a cervical SEA, effectively treated with an anterior and linear decompression in the midline in order to evacuate a ventrally located cervical SEA. Additional instrumentation was required for only 1 case due to accompanying spondylitis and progressive kyphosis. At the latest follow-up, 6 (86%) cases reached a clinically stable or improved neurological situation, and no further deterioration or signs of spinal instability were observed.

In case of a ventrally located SEA, multiple approaches are described, such as anterior discectomy with or without fusion, corpectomies, micro-surgical aspiration by catheter drainage, and posterior approaches followed by antibiotic treatment. In our opinion, posterior approaches for ventral abscesses are not preferred while an anterior approach results in the direct exposure of the target area. Furthermore, an anterior, linear midline decompression provides access to the abscess and maintains spinal integrity and stability without necessary implants. Although the use of titanium cages in infected tissue is assumed to be safe, discectomies and corpectomies can be avoided as our less-invasive approach can lead to the same result without the additional risk of implant-related failure or infection (23). Existing studies on the treatment of cervical SEAs from a surgical point of view are summarized in Table 3. Most surgical cases are treated rapidly after clinical presentation, preferably in an early stage, to prevent further neurological deterioration. The oblique corpectomy, according to Bernard George, is an equivalent approach to

our technique but with an anterolateral rather than midline entry (19). Kunert et al. present the results of four cases with an oblique approach with a comparable outcome to our series (20). In comparison with the oblique approach, the midline approach seems to be anatomically more pragmatic as the vertebral midline itself is an easy landmark. In addition, a linear midline approach leads to two symmetrical columns of the vertebral body and a symmetrical distribution of the axial load. Lastly, the midline approach prevents potential injury to the radices as neuro-anatomically only the dura mater must be respected as the posterior border.

The current mainstay treatment of a cervical SEA generally consists of antibiotic treatment; surgical decompression is reserved in case of neurological deterioration due to spinal cord compression. However, a study by Alton et al. presents an outcome in favor of early surgical decompression in comparison to an initial medical treatment only (4). Compared with patients treated medically or with delayed surgery after failed therapy, patients undergoing early surgery within 24 hours showed a significant improvement in their motor scores (MS) and no decline in MS, according to the ASIA (0–100 points). This was based on the MS assessment after completion of the 6–12 weeks of postoperative antibiotic treatment. The mean MS difference was  $2.3 \pm 4.4$  points for the medical group,  $-15.9 \pm 24.9$  points for the delayed surgery group, and  $11.9 \pm 19.5$  points for the early surgery group. These results concur with our point of view that early surgery can stabilize further neurological deterioration. Furthermore, we consider an atraumatic evacuation more feasible in an early stage of the disease when an abscess is more likely to be fluid of consistency.

TABLE 3 Overview of literature with reports of surgical treatment of cases with ventral cervical SEA.

Author	Cases	Surgical	Immediate decompression	Ventral abscess	ACDF	Corpectomy	Combined	Other	Neurological stable/improvement (%)	Complications (%)
Rosell, 1998 (18)	1	1	–	1	–	–	–	Endoscopic	100	–
Muzii, 2006 (17)	8	8	8	8	8	–	–	–	100	–
Shousha, 2021 (21)	30	30	30	2	2	2	–	–	90	10
Ghobrial, 2015 (5)	40	40	40	12	4	4	26	–	>40	6
Alton, 2015 (4)	62	62	38	13	14	10	5	–	100	–
Kunert, 2016 (20)	4	4	4	4	–	–	–	OC	75	–
Shweikeh, 2017 (13)	16	16	–	8	5	1	2	–	–	25

Seven articles consisting of retrospective reviews and case reports. Results are selected based on surgical approaches for ventral cervical SEA. SEA, spinal epidural abscess; OC, oblique corpectomy.

In the process of our clinical work, the choice of antibiotic is determined by the microbiologist and/or an infectious disease specialist. For every patient, a customized antibiotic treatment is determined based on the infectious information available. In case of an infection of unknown origin, a broad-spectrum regimen is started consisting of ceftriaxone and metronidazole, according to the Dutch national guideline of the National Workgroup of Antibiotic Treatment (SWAB) on the treatment of epidural abscesses of the central nervous system (25). In our case series, two cases showed an *Escherichia coli* infection, which needed different antibiotic treatment from the cases with a *Staphylococcus aureus* infection. This was based on culture results and finally on antibiotic susceptibility testing.

In our series, we observed one case who needed a secondary surgery for additional posterior fixation to treat progressive cervical kyphosis due to spondylitis. No other complications were observed, and all cases showed successful radiological results at follow-up. With respect to neurological outcome, two cases in our series stabilized: the patient with a widespread spinal infection that also involved the thoracic and lumbar region and the patient who required the secondary surgery. All other cases improved by one or several ASIA grades, and one case even recovered from ASIA A preoperatively to ASIA D postoperatively in 2 months. Nevertheless, a full recovery to ASIA E was rare, which underlines the severity of the disease. These results agree with those of other studies, which also report a stabilization of functional deterioration and even some recovery. In three cases, a decrease of one ASIA scale was observed at the first postoperative follow-up; this could be explained by temporary deterioration due to epidural rinsing and the possible manipulation of vulnerable infected neuronal tissue. Regarding the complication risk of postoperative irreversible neurological deterioration or death, earlier studies described a complication risk of 6%–25% (Table 3). In our case series of seven cases, six cases were assessed at follow-up and showed no further deterioration or improved. One case was lost at follow-up. Of these six cases, all survived at the follow-up ranging between 1 and 12 months. With these results of the anterior midline decompression of a cervical epidural abscess, we would like to introduce this as a recommended approach for the evacuation of a cervical ventral epidural abscess.

## Conclusion

Anterior decompression through a linear transvertebral midline approach for a ventrally located cervical SEA is a safe

and pragmatic surgical procedure to achieve spinal cord decompression and collect bacteria culture without destabilizing the cervical spine. Together with subsequent antibiotic treatment based on the causative agent, this surgical approach leads to an adequate and curative treatment of this fulminant and disabling spinal infection. An adequately timed radiological follow-up by x-ray, CT, and MRI contributes to safe postoperative management.

## Data availability statement

The original contributions presented in the study are included in the article/Supplementary Material, further inquiries can be directed to the corresponding author.

## Ethics statement

Ethical review and approval were not required for the study on human participants in accordance with the local legislation and institutional requirements. Written informed consent for participation was not required for this study in accordance with the national legislation and the institutional requirements.

## Author contributions

All authors made a major contribution to the conception or completion of the manuscript. All authors contributed to the article and approved the submitted version.

## Conflict of interest

The authors declare that the research was conducted in the absence of any commercial or financial relationships that could be construed as a potential conflict of interest.

## Publisher's note

All claims expressed in this article are solely those of the authors and do not necessarily represent those of their affiliated organizations, or those of the publisher, the editors and the reviewers. Any product that may be evaluated in this article, or claim that may be made by its manufacturer, is not guaranteed or endorsed by the publisher.



## References

- Baker AS, Ojemann RG, Swartz MN, Richardson Jr EP. Spinal epidural abscess. *N Engl J Med.* (1975) 293(10):463–8. doi: 10.1056/NEJM197509042931001
- Reihsaus E, Waldbaur H, Seeling W. Spinal epidural abscess: a meta-analysis of 915 patients. *Neurosurg Rev.* (2000) 23(4):175–204; discussion 205. doi: 10.1007/PL00011954
- Turner A, Zhao L, Gauthier P, Chen S, Roffey DM, Wai EK. Management of cervical spine epidural abscess: a systematic review. *Ther Adv Infect Dis.* (2019) 6:1–17. doi: 10.1177/2049936119863940
- Alton TB, Patel AR, Bransford RJ, Bellabarba C, Lee MJ, Chapman JR. Is there a difference in neurologic outcome in medical versus early operative management of cervical epidural abscesses? *Spine J.* (2015) 15(1):10–7. doi: 10.1016/j.spinee.2014.06.010
- Ghobrial GM, Viereck MJ, Margiotta PJ, Beygi S, Maulucci CM, Heller JE, et al. Surgical management in 40 consecutive patients with cervical spinal epidural abscesses. *Spine.* (2015) 40(17):E949–53. doi: 10.1097/brs.0000000000000942
- Soehle M, Wallenfang T. Spinal epidural abscesses: clinical manifestations, prognostic factors, and outcomes. *Neurosurgery.* (2002) 51(1):79–85; discussion 86–7. doi: 10.1097/00006123-200207000-00013
- Akalan N, Özgen T. Infection as a cause of spinal cord compression: a review of 36 spinal epidural abscess cases. *Acta Neurochir.* (2000) 142(1):17–23. doi: 10.1007/s007010050002
- Rigamonti D, Liem L, Sampath P, Knoller N, Namaguchi Y, Schreibman DL, et al. Spinal epidural abscess: contemporary trends in etiology, evaluation, and management. *Surg Neurol.* (1999) 52(2):189–96; discussion 197. doi: 10.1016/S0090-3019(99)00055-5
- Walters HL, Measley R. Two cases of *Pseudomonas aeruginosa* epidural abscesses and cervical osteomyelitis after dental extractions. *Spine.* (2008) 33(9):E293–6. doi: 10.1097/BRS.0b013e31816c9120
- Darouiche RO. Current concepts: spinal epidural abscess. *N Engl J Med.* (2006) 355(19):2012–20. doi: 10.1056/NEJMra055111
- Stricsek G, Iorio J, Mosley Y, Prasad S, Heller J, Jallo J, et al. Etiology and surgical management of cervical spinal epidural abscess (SEA): a systematic review. *Glob Spine J.* (2018) 8(4 Suppl): 59S–67S. doi: 10.1177/2192568218772048
- Feldenzer JA, McKeever PE, Schaberg DR, Campbell JA, Hoff JT. The pathogenesis of spinal epidural abscess: microangiographic studies in an experimental model. *J Neurosurg.* (1988) 69(1):110–4. doi: 10.3171/jns.1988.69.1.0110
- Shweikeh F, Hussain M, Sangtani A, Issa H, Bashir A, Johnson JP, et al. Cervical spine epidural abscess: a single center analytical comparison to the literature. *Spinal Cord Ser Cases.* (2017) 3:17036. doi: 10.1038/scsancd.2017.36
- Siddiq F, Chowfin A, Tight R, Sahnoun AE, Smego Jr RA. Medical vs surgical management of spinal epidural abscess. *Arch Intern Med.* (2004) 164(22):2409–12. doi: 10.1001/archinte.164.22.2409
- Sengul G, Akar A, Alper F, Uslu H. Nonsurgically treated cervical brucellar epidural abscess causing spinal cord compression. *J Clin Neurosci.* (2008) 15(12):1411–4. doi: 10.1016/j.jocn.2007.05.023
- Patel AR, Alton TB, Bransford RJ, Lee MJ, Bellabarba CB, Chapman JR. Spinal epidural abscesses: risk factors, medical versus surgical management, a retrospective review of 128 cases. *Spine J.* (2014) 14(2):326–30. doi: 10.1016/j.spinee.2013.10.046
- Muzii VF, Mariottini A, Zalaffi A, Carangelo BR, Palma L. Cervical spine epidural abscess: experience with microsurgical treatment in eight cases. *J Neurosurg Spine.* (2006) 5(5):392–7. doi: 10.3171/spi.2006.5.5.392
- Roselli R, Iacoangeli M, Pompucci A, Trignani R, Restuccia D, Di Lazzaro V, et al. Anterior cervical epidural abscess treated by endoscopy-assisted minimally invasive microsurgery via posterior approach. *Minim Invasive Neurosurg.* (1998) 41(3):161–5. doi: 10.1055/s-2008-1052034
- George B, Zerah M, Lot G, Hurth M. Oblique transcorporeal approach to anteriorly located lesions in the cervical spinal canal – technical note. *Acta Neurochir.* (1993) 121(3-4):187–90. doi: 10.1007/BF01809273
- Kunert P, Prokopenko M, Nowak A, Czernicki T, Marchel A. Oblique corpectomy for treatment of cervical spine epidural abscesses: report on four cases. *Neurol Neurochir Pol.* (2016) 50(6):491–6. doi: 10.1016/j.pjnns.2016.08.001
- Shousha M, Boehm H. Surgical treatment of cervical spondylodiscitis: a review of 30 consecutive patients. *Spine.* (2012) 37(1):E30–6. doi: 10.1097/BRS.0b013e31821bfdb2
- Sharfman ZT, Gelfand Y, Shah P, Holtzman AJ, Mendelis JR, Kinon MD, et al. Spinal epidural abscess: a review of presentation, management, and medicolegal implications. *Asian Spine J.* (2020) 14(5):742–59. doi: 10.31616/asj.2019.0369
- Bydon M, De La Garza-Ramos R, Macki M, Naumann M, Sciubba DM, Wolinsky JP, et al. Spinal instrumentation in patients with primary spinal infections does not lead to greater recurrent infection rates: an analysis of 118 cases. *World Neurosurg.* (2014) 82(6):e807–14. doi: 10.1016/j.wneu.2014.06.014
- Hsieh PC, Wienecke RJ, O'Shaughnessy BA, Koski TR, Ondra SL. Surgical strategies for vertebral osteomyelitis and epidural abscess. *Neurosurg Focus.* (2004) 17(6):E4. doi: 10.3171/foc.2004.17.6.4
- Dutch Working Party on Antibiotic Policy (SWAB). SWAB guidelines on antibacterial therapy of patients with bacterial central nervous system infections (2012). Available at: <https://adult.nl.antibiotica.app/sites/default/files/2020-10/SWAB%20Concept%20RL%20CZS%20juni12def.pdf>.