



Universiteit
Leiden
The Netherlands

MR imaging of uveal melanoma and orbit

Guerreiro Gonçalves Ferreira, T.A.

Citation

Guerreiro Gonçalves Ferreira, T. A. (2023, June 27). *MR imaging of uveal melanoma and orbit*. Retrieved from <https://hdl.handle.net/1887/3626956>

Version: Publisher's Version

License: [Licence agreement concerning inclusion of doctoral thesis in the Institutional Repository of the University of Leiden](#)

Downloaded from: <https://hdl.handle.net/1887/3626956>

Note: To cite this publication please use the final published version (if applicable).

2

Uveal melanoma



2.1

MRI of uveal melanoma

Teresa A Ferreira, Lorna G Fonk, Myriam G Jaarsma-Coes, Guido GR van Haren,
Marina Marinkovic, Jan-Willem M Beenakker

Cancers 2019; 11(3):377

ABSTRACT

Uveal Melanoma (UM) is the most common primary malignant ocular tumor. The high soft tissue contrast and spatial resolution, and the possibility of generating 3D volumetric and functional images, make Magnetic Resonance Imaging (MRI) a valuable diagnostic imaging technique in UM. Current clinical MR protocols, however, are not optimized for UM and therefore lack the quality for accurate assessments. We therefore developed a dedicated protocol at a 3 Tesla MRI, using an eye-coil, consisting of multi-slice 2D sequences, different isotropic sequences and diffusion and perfusion weighted images. This protocol was evaluated in 9 uveal melanoma patients. The multi-slice 2D sequences had the highest in-plane resolution, being the most suited for lesion characterization and local extension evaluation. The isotropic 3D Turbo-Spin Echo (TSE) sequences were the most suitable for accurate geometric measurements of the tumor and are therefore important for therapy planning. Diffusion and perfusion weighted images aid in differentiating benign from malignant lesions and provide quantitative measures on tumor hemodynamics and cellularity, which have been reported to be effective on predicting and assessing treatment outcome. Overall, this dedicated MR protocol provides high quality imaging of UM, which can be used to improve its diagnosis, treatment planning and follow-up.

INTRODUCTION

Uveal melanoma (UM) is the most common primary intraocular malignancy in adults, although with an incidence of about 6 cases per million person-years [1,2]. UM arises in 85% of cases from the choroid, the remainder originating from the ciliary body or iris.

In the past enucleation was the main treatment, but in the last decade(s) various eye- and vision-saving treatments have become available, having the purpose to achieve local tumor control, conserving the eye and useful vision. This is of significant benefit to the quality of life for many patients. These eye preserving therapies include various forms of radiotherapy, such as episcleral brachytherapy, proton beam radiotherapy and stereotactic radiotherapy [3,4].

The ideal imaging technique for the evaluation of UM needs to be capable to accurately delineate the limits of the tumor, to do accurate measurements and to evaluate the presence of extrascleral extension, since these are the main determinants for the choice of the type of treatment, and in case of radiotherapy for the radiotherapy planning. Additionally, noninvasive markers that can predict treatment response and prognosis are needed [5,6], in order to adjust the frequency and type of screening according to whether the patient is at high or low risk of developing disseminated disease, and because even if a biopsy is performed, it can be not representative, due UM being heterogeneous in terms of chromosomal aberrations [7,8]. Finally, it should be able to early assess tumor response to radiotherapy.

UM has traditionally been evaluated with ultrasound, funduscopy and fluorescein angiogram (FA). Imaging the eye with MRI is a challenge due to eye motion and to the magnetic susceptibility effects at the air-bone interface. However, recent developments on MRI, make it a promising diagnostic imaging modality in ophthalmology, due to its excellent soft tissue contrast and spatial resolution, as well as its possibility to generate functional images such as diffusion weighted imaging (DWI) and perfusion weighted imaging (PWI)[5,6,9]. UM is therefore more and more being evaluated with MRI[5,6,9-11]. The purpose of our study was to optimize the MR imaging technique of the globe and in particular of uveal melanomas.

MATERIAL AND METHODS

This single-center prospective study was carried out according with the Code of Ethics of the World Medical Association (Declaration of Helsinki) for experiments involving humans and in accordance with recommendations of the local Ethic Committee. Informed Consent was obtained from all individual participants. A multiparametric ocular MRI protocol – Study Protocol - was prospectively evaluated at a 3T MRI (wide bore Ingenia 3T, Philips Healthcare, Best, The Netherlands) on nine consecutive patients with the diagnosis of UM. All patients were examined by an ocular oncologist, and the final diagnosis was made on the basis of fundoscopic, ultrasonographic and fluorescein angiographic imaging. Seven of the subjects

were male, they had a median age of 62 years old (range 31-81) and 89% of the lesions were located in the right eye. Table 1 shows the data regarding patients' sex, age, eye involved, American Joint Committee on Cancer (AJCC) tumor class [12], treatment and histology results in case of enucleation.

Table 1. Patients' data regarding sex, eye involved, treatment, histology in case of enucleation and classification according to the AJCC.

Patients	Gender	Eye	Treatment	Histology	Classification (AJCC)
1	Female	OD	PBT		T3b
2	Male	OD	Enucleation	Melanoma	T2b
3	Male	OD	Brachytherapy		T1a
4	Male	OD	Brachytherapy		T1a
5	Male	OS	Brachytherapy		T2a
6	Female	OD	Enucleation	Melanoma	T4b
7	Male	OD	Brachytherapy		T3a
8	Male	OD	Enucleation	Melanoma	T4a
9	Male	OD	Enucleation	Melanoma	T3a

OD – oculus dexter

OS – oculus sinister

PBT – proton beam therapy

AJCC - American Joint Committee on Cancer

General MRI setup

A 4.7 cm surface receive coil (Philips Healthcare, Best, The Netherlands), in combination with the body-coil for transmit, was used to image the eye, in order to maximize the signal-to-noise (SNR) of the MR-images [13]. A pair of goggles, made from a thermoplastic material (Orfit industries, Wijnegem, Belgium), was constructed and covered with Velcro® (Alfatex N.V., Deinze, Belgium), the latter permitting the attachment of the local receive coil to the goggles (Figure 1). Since the sensitivity of the coil decays as a function of the distance to the coil, image quality will depend strongly on the positioning of the coil and this system allows a good, easy and reproducible positioning of the eye coil [14]. Although a surface coil results in a higher SNR compared to the head coil, the absence of tight support of the head makes the scans much more vulnerable to motion. After preliminary experiments using different fixation methods, including cushions, sandbags and strapping the subject to the MRI table, a radiotherapy head support (MaxSupport™ wide shaped, red variant, 117000 HSSETW, Medeo, Schöftland, Switzerland), supported by sandbags proved to be the optimal balance between stability, patient comfort and ease of use. To mitigate eye-motion related artefacts in ocular MRI different methods have been proposed, such as cued blinking approaches [15,16]. These methods, however, rely on modifications to the MR-scanner and/or MR-sequences,

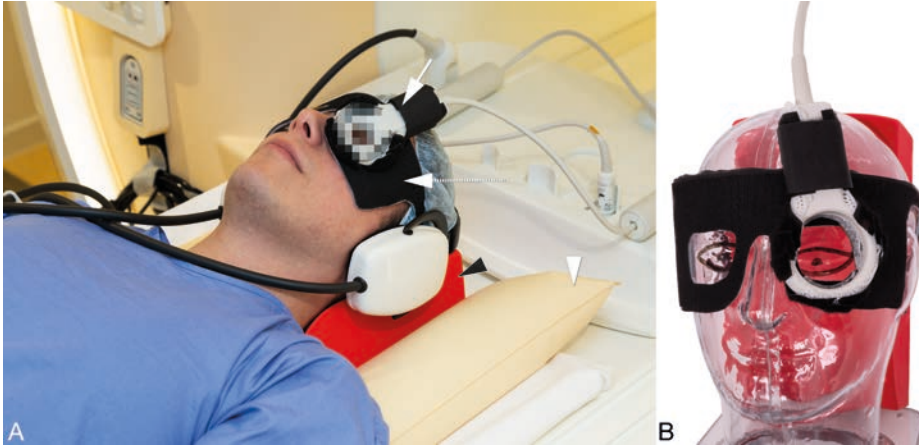

Figure 1. A-B. Clinical setup for ocular MRI.

A - The patients' head is supported by a radiotherapy head support (black arrowhead) which is stabilized by two sandbags (arrowhead). To aid an easy mounting of the eye coil (arrow) a pair of goggles (dashed arrow) is used on which the coil can be attached with Velcro.

B - Positioning of the eye coil and of the pair of goggles exemplified on a phantom to better show their relationship with respect to the eye.

which are difficult to use in clinical practice. We therefore decided to make no modifications to the conventional setup and only ask patients to close their eyes and to try to minimize their eye movement.

MRI sequences

The purpose of our study was to design a MRI protocol optimized for the evaluation of uveal melanomas. The requirements for imaging in UM include: 1) origin of the lesion. 2) dome, mushroom or lentiform shape. 3) local extension, in particular sclera, extrascleral or the ciliary body invasion. 4) solid or necrotic structure. 5) signal intensity on T1 and T2 weighted imaging sequences (WI). 6) contrast enhancement. 7) DWI characteristics. 8) PWI with evaluation of the Time-Intensity Curve (TIC). 9) dimensions – tumor prominence and largest basal tumor diameter (LBD). The tumor prominence is the tumor thickness and the sclera thickness was included in our series since in brachytherapy a radioactive source is sutured to the episcleral surface overlying the tumor. 10) presence of retinal detachment.

Multiple MR sequences for imaging the eye had been developed previously by imaging eyes of healthy volunteers to find the optimal balance between SNR, field-of-view (FOV), minimal artefacts and scan-time. These sequences had subsequently been evaluated on four UM patients to optimize the scans in terms of tumor contrast. A multiparametric ocular MRI protocol - Study Protocol, consisting both of anatomical and functional sequences, was then developed and subsequent prospectively evaluated in nine consecutive patients with the diagnosis of UM. This Study Protocol is described below and summarized in Table 2 and Figures 2 and 3.

Table 2. Scans' parameters of the anatomical and functional sequences from the Study Protocol and of the 3D TSE T1 SPIR, the latter not part of the Study Protocol, but lately added to the Clinical Protocol. Both the multi-slice (MS) 2 mm and the diffusion-weighted imaging sequences are planned perpendicular to the tumor, using the 3D scans as a reference. During the DCE scan, the contrast agent is administered and afterwards the contrast enhanced (Gd) scans are acquired.

Purpose	Scan name	voxel size (mm ³)	FOV (mm ³)	Oversampling (mm)	Echo train length	TE(ms)/TR(ms)/ Flip or ref. angle (deg)	Fat supr.	Avg. (mm:ss)	Scan time (mm:ss)	Additional parameters
3D measurements	MS TSE 1 mm T1	0.9x0.9x1.0	80x80x40	70 mm	8	8.0/718/180	-	1	02:35	
	MS TSE 1 mm T1 SPIR	0.9x0.9x1.0	80x80x40	60 mm	6	8/636/180	SPIR	1	02:27	
	MS TSE 1 mm T2	0.9x0.9x1.0	80x80x40	20 mm	17	90/4436/120	-	2	02:04	
	3D TSE T1	1.0x1.0x1.0	80x80x40	40 mm	14	9.4/350/180	-	1	03:23	
	3D TSE T1 SPIR	1.0x1.1x1.0	80x80x40	45 mm	14	9.4/350/180	SPIR	1	03:23	
	3D TSE T2 SPIR	0.8x0.8x0.8	50x81x40	4 REST slabs	117	293/2500/35	SPIR	2	03:35	
	3D TFE T1	0.8x0.8x0.8	80x80x40	4 REST slabs	100	2.5/5/10	-	1	03:21	T _{inv} : 1000 ms
	MS TSE 1 mm T1 SPIR Gd	0.9x0.9x1.0	80x80x40	60 mm	6	8/636/180	SPIR	1	02:27	
	3D TSE T1 SPIR Gd	1.0x1.1x1.0	80x80x40	45 mm	14	9.4/350/180	SPIR	1	03:23	
	3D TFE T1 PROSET Gd	0.8x0.8x0.8	80x80x40	4 REST slabs	100	4.8/8.4/10	Proset 1331	1	03:22	
	MS TSE 2 mm T1	0.5x0.5x2.0	100x100x24	-	6	8/718/180	-	1	01:16	
	MS TSE 2 mm T1 SPIR Gd	0.5x0.5x2.0	100x100x24	-	6	80/764/180	SPIR	1	01:16	
Functional scans	MS TSE 2 mm T2	0.4x0.4x2.0	100x100x24	-	17	90/1331/120	-	2	01:25	
	DWI (TSE)	1.25x1.4x2.4	100x100x24	24 mm	single shot	64/5759/50	SPIR	5	03:21	B=0,400,800 s/mm ²
	DCE	1.25x1.5x1.5	80x80x32			2.3/4.5/5	Proset 11	1	04:20	2 sec/dynamic

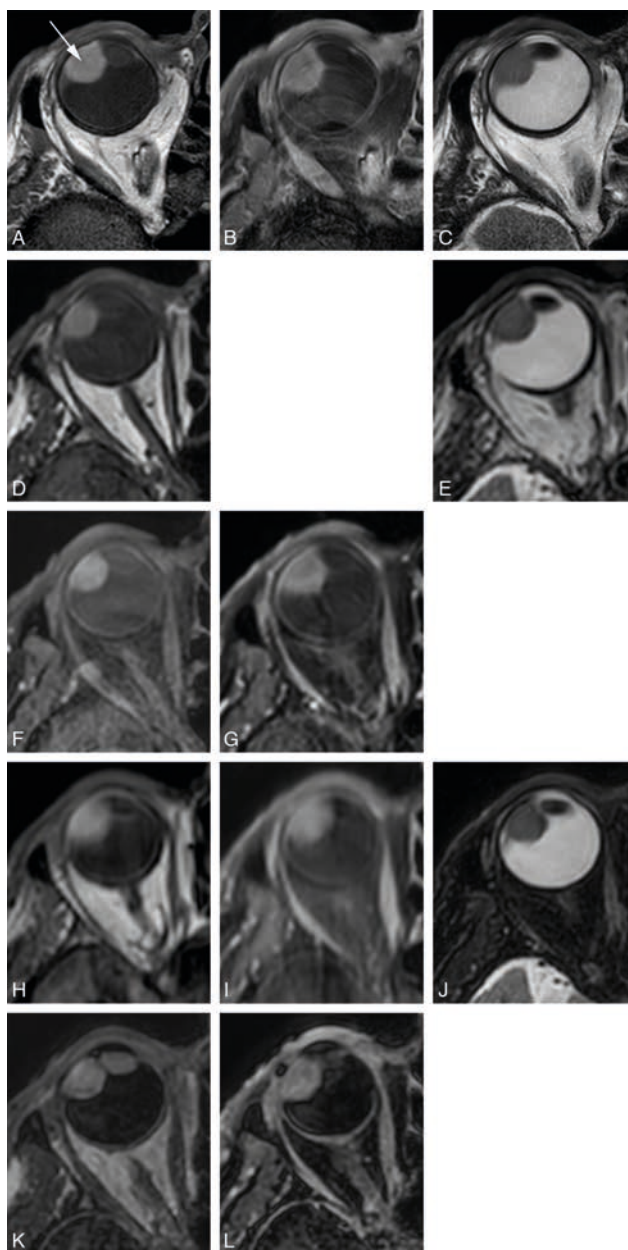

Figure 2.

A–L. Study protocol: Multiple anatomical axial MRI sequences in a patient with an uveal melanoma of the right eye (arrow).

A - MS 2 mm T1. B - MS 2 mm enhanced T1 with fat signal suppression. C - MS 2 mm T2.

D - MS 1 mm T1. E - MS 1 mm T2.

F - MS 1 mm T1 with fat signal suppression. G - MS 1 mm enhanced T1 with fat signal suppression.

H - 3D TSE 1 mm T1. I - 3D TSE 1 mm enhanced T1 with fat signal suppression. J - 3D TSE 0.8 mm T2 with fat signal suppression.

K - 3D TFE 0.8 mm T1. L - 3D TFE PROSET 0.8 mm enhanced T1 with fat signal suppression.

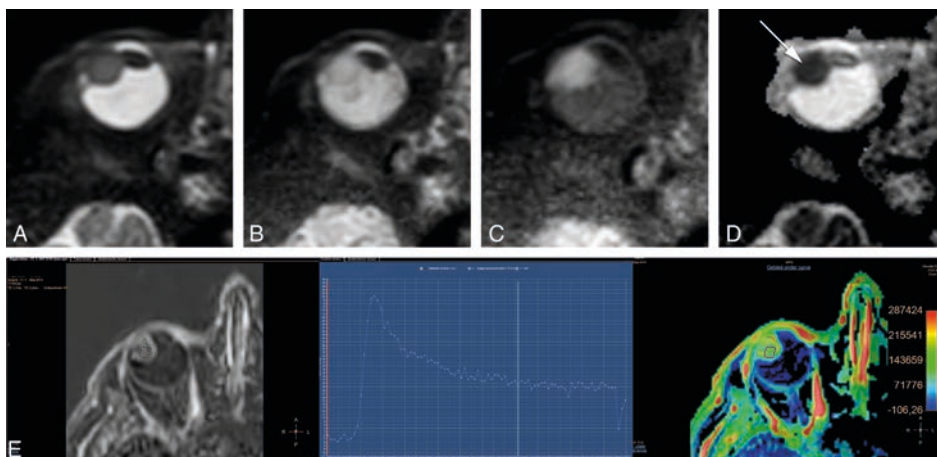

Figure 3.

A–E. Study protocol: Functional axial MRI sequences in the same patient as in Figure 2.

A–D - TSE DWI, with b values of 0 s/mm² (A), 400 s/mm² (B), 800 s/mm² (C) and Apparent Diffusion Coefficient (ADC) (D). Restricted diffusion in the uveal melanoma (arrow).

E - Dynamic Contrast-Enhanced (DCE) with a good quality, no movement artefacts, showing a wash-out TIC pattern.

Anatomical MR-sequences

The anatomical sequences of our Study Protocol are shown in Figure 2 and described in Table 2. We evaluated two different types of anatomical sequences. On one hand, MS multi-slice (MS) sequences with a slice thickness of 2 mm and a high in-plane resolution of approximately 0.5 mm were performed, which are mainly important for the evaluation of tumor origin and extension. These MS 2 mm sequences, due to their relatively thick slices, prevent multiplanar reconstructions being considered 2D sequences. On the other hand, isotropic sequences were performed, with an isotropic resolution of approximately 1 mm and therefore allowing multiplanar reconstructions, needed for accurate measurements. To assess the optimal sequence to acquire a 3D MR-image of the eye three different isotropic sequences were tested, namely MS sequences with 1 mm slices, 3D turbo spin-echo (TSE) sequences and 3D turbo field-echo (TFE) sequences. While on a 3D-sequence the complete volume is acquired simultaneously, on a MS-sequence multiple adjacent thin 2D slices are acquired. Furthermore, for the 3D sequences both gradient-echo and spin-echo techniques can be used. The gradient-echo sequences allow for a slightly higher resolution per imaging time than spin-echo sequences, but spin-echo sequences are less affected by the magnetic field inhomogeneities caused by the tissue-air interfaces around the globe. Both the MS 2 mm 2D and the isotropic sequences included T1-WI and T2-WI sequences, with or without fat suppression, and T1-WI sequences after contrast medium administration with fat suppression. Although, ideally all different combinations would have been evaluated, only a representative subset, listed in Table 2 and Figure 2, was acquired, to limit the total scan time to less than 45 minutes.

Preliminary evaluations in healthy subjects showed a different susceptibility to fold-over artefacts for the different scans, resulting on different field-of-views (FOV) for the different scans. To ease the planning, however, a single FOV, $80 \times 80 \times 40 \text{ mm}^3$, was set for most of the 3D scans and additional oversampling was added to prevent fold-over.

As the isotropic 3D sequences allow for retrospective reformatting in all directions they were acquired on the axial plane non-angulated. In contrast, the MS 2 mm 2D sequences were acquired perpendicular to the main axis of the tumor, to allow for an optimal discrimination between the tumor, retina-choroid and sclera.

Given that the posterior aspect of the globe is surrounded by orbital fat, attention had to be given to the water-fat-shift (WFS), since, depending on the direction of the WFS, the displaced fat might overlay the sclera/tumor or might lead to overestimating sclera thickness. Especially for the MS 2 mm 2D sequences, special care had to be given to the WFS during planning, since this scan has a relatively high WFS of 2.3 pixels whose direction depends on the, patient specific, angulation of the slice.

Functional MR-sequences

The functional sequences of our Study Protocol, shown in Figure 3 and described in Table 2, included DWI and PWI.

The tumor microstructure was assessed through DWI. Our preliminary evaluation on the first group of four UM patients showed that a diffusion weighting of $b=1000 \text{ s/mm}^2$, commonly used for neuro-imaging, resulted in a too strong attenuation of the signal from the tumor. We therefore evaluated two different levels of diffusion weighting, 400 s/mm^2 and 800 s/mm^2 . The DWI acquisition was acquired in the same orientation as the MS 2 mm 2D sequences, although at a lower resolution, using a non-Echo Planar Imaging (EPI) Turbo Spin Echo (TSE) readout, since the EPI readout is too sensitive to B_0 -inhomogeneities, prevalent in the orbit. To assess the tumor perfusion, a Dynamic Contrast-Enhanced (DCE) scan was included in the protocol, in which multiple images are acquired sequentially before, during and after intravenous administration of 0.1 mmol/kg gadoterate meglumine (gd-DOTA, DOTAREM, Guerbet, Roissy CdG Cedex, France). To achieve an increased temporal resolution key-hole imaging is often implemented [17], in which only the central part of k-space, which encodes for most of the contrast of the image, is acquired for all dynamics, and the peripheral k-space is only acquired in the first or last dynamic and subsequently used as a reference for all dynamics. Although the resulting increase in temporal resolution is certainly beneficial to assess inflow of the contrast agent, the sharing of k-space data makes the images very susceptible to eye-motion, since a drift in gaze direction between the reference acquisition and the other acquisitions, will result in significant motion artefacts in all images. We therefore employed the TWIST (Time-resolved angiography With Stochastic Trajectories) methodology [18], in which the acquisition of the peripheral k-space is split between adjacent

dynamics. As a result, the time difference between the central and peripheral k-space data is substantially reduced, resulting in a significant reduction of eye motion-related artefacts.

Evaluation

Images were evaluated by a Neuro and Head and Neck Radiologist with more than 20 years of experience and by an Ophthalmic MRI Specialist with 7 years of experience. Image quality, contrast and 3D geometrical accuracy were evaluated. The final decision was achieved by consensus.

RESULTS

Despite the challenges of susceptibility artefacts and eye motion when imaging the eye with MRI, multiparametric MRI of the eye is feasible, good quality images can be obtained and MRI can be used for the evaluation of UM. The clinical diagnosis of UM was confirmed by histology on all of the four enucleated cases. Table 3 shows the results of the evaluation of the several anatomical sequences of the Study Protocol. The in-plane image quality was evaluated for general image quality, contrast, identification of the sclera and of the tumor limits and differentiating the tumor from retinal detachment. Furthermore, the 3D sequences were evaluated regarding geometrical accuracy and identification of the sclera.

The MS 2 mm 2D sequences were the sequences with the highest in-plane resolution in our series (Figure 4). They are therefore most suited to evaluate details such as, normal eye anatomy, differentiating the layers of the globe wall and for a better delineation of the tumor boundaries. Regarding UM, this is needed for the evaluation of the layer of origin of the tumor, important for the differential diagnosis, and for the evaluation of UM extension, in particular scleral invasion, extrascleral extension or invasion of the ciliary body. Moreover, the MS 2 mm 2D sequences were the most suitable for evaluating the borders and shape of the tumor. Even quite flat UM with a prominence of 1-2 mm could be characterized (Figure 4 D-F). UM arising in small structures such as ciliary body and iris could be visualized well, as long as the sequences were planned perpendicular to the main axis of the tumor (Figure 4 G-I). Multiplanar reconstructions are needed for evaluating the tumor in different planes, to assess tumor geometry, for accurate measurements[9] and also play a role on the assessment of sclera/extrascleral extension. Multiplanar reconstructions are not feasible with the MS 2 mm 2D sequences as the relatively thick slices prevent perpendicular reconstructions. Multiplanar reconstructions were possible with all isotropic sequences, but in general we noticed a better quality of the multiplanar reconstructions from the 3D sequences when compared to the MS 1 mm sequences (Figure 5). The geometrical accuracy from the 3D sequences was very good, while the geometrical accuracy from the MS 1 mm sequences ranged sufficient to good (Table 3). Due to the relatively large acquisition time differences between subsequent

Table 3. Comparison of the anatomical sequences.

	Isotropic sequences									2D sequences perpendicular to the tumor – MS 2 mm		
	T2-weighted			T1-weighted before contrast			T1-weighted after contrast					
	MS TSE	3D TSE SPIR	MS TSE	MS TSE SPIR	3D TSE	3D TFE	MS TSE SPIR	3D TSE SPIR	3D TFE PROSET	MS T2	MS T1	MS T1 SPIR Gd
In-plane image quality												
General image quality	++	+	+	+	+-	+-	+	+-	+	+	+	++
Contrast	+	++	+-	+	+-	+	++	+	++	++	+	++
Outer limit of sclera	++	+	+	+	+	-	+	+	-	++	++	+
Outer limits of tumor	+-	+-	+	+	+-	-	++	+	-	+	+	+
Differentiate tumor vs RD							++	++	+			++
3D analysis												
Geometrical accuracy												
Good of complete eye	75%	78%	44%	44%	77%	100%	50%	88%	100%			
Small local artefacts	25%	22%	33%	55%	11%	0%	25%	13%	0%			
Not usable	0%	0%	22%	0%	11%	0%	25%	0%	0%			
Outer limit of sclera	++	+	+-	+-	+	-	+-	+	-			

++ very good

+ good

+- sufficient

- insufficient

RD – retinal detachment

slices in MS sequences, eye motion results in significant deformations, preventing accurate measurements (Figure 5B). 3D sequences are less sensitive to eye movement and therefore the reconstructions were of good quality, although small ghosting artefacts could be seen due to eye-motion (Figures 5D,F).

Comparison between 3D spin-echo (SE) and 3D gradient-echo (GE) sequences showed that the wall of the eye, in particular the outer limit of the sclera, is best identified on the SE sequences, while on the GE sequences, the outer limit of the sclera cannot be identified clearly. Contrast resolution on the other hand, was higher on the GE sequences, allowing better characterization of the tumor structure, in particular of tumor heterogeneity due to necrosis (Figure 6).

In our protocol the post-contrast T1-weighted scans were acquired with fat suppression, allowing for a better visualization of potential extra-scleral extension of the tumor. For pre-contrast T1 and T2 scans both fat-suppressed and unsuppressed scans were performed and have advantages. On one hand, in general pre-contrast T1 without fat suppression and T2 with fat suppression make infiltration of fat more conspicuous, but in case of UM that will also depend on its melanotic content and therefore on its signal intensity on T1 and T2. On

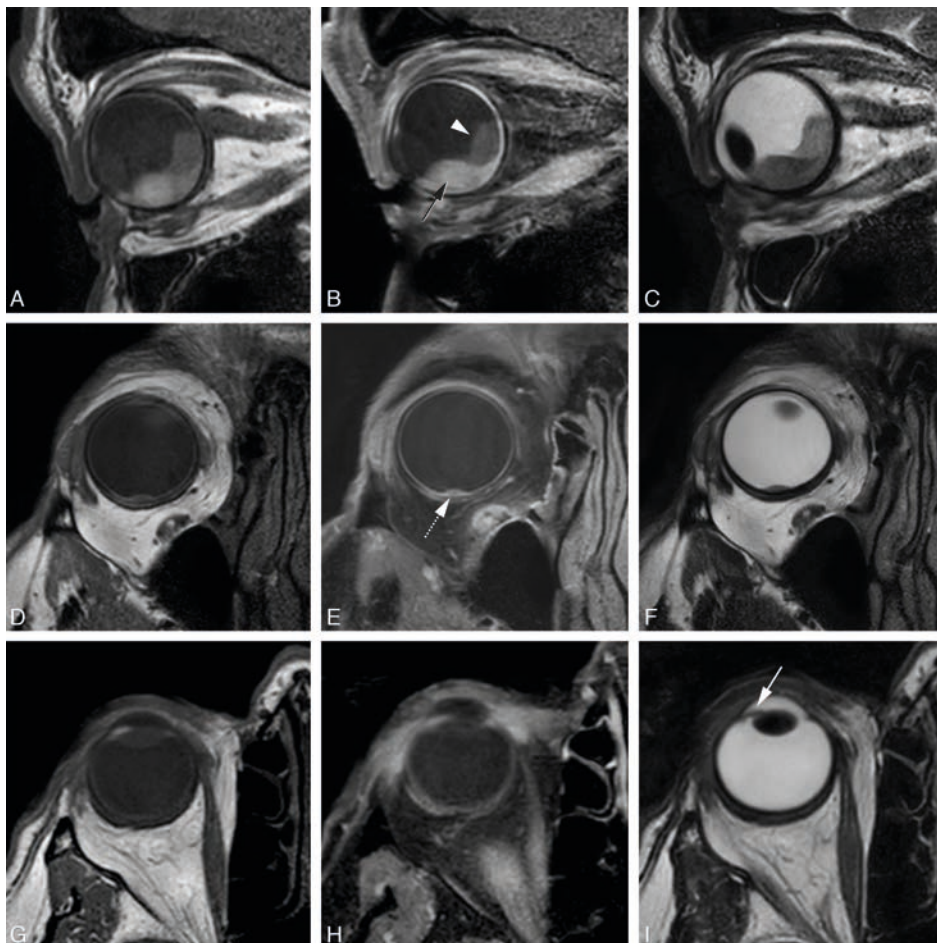

Figure 4.

A-I. MS 2 mm sequences in three different patients.

A-C - MS 2 mm sagittal T1 (A), enhanced sagittal T1 with fat signal suppression (B) and sagittal T2 (C), in a patient with a large choroidal melanoma of the right eye (black arrow), with retinal detachment (arrowhead) associated.

D-F - MS 2 mm axial oblique T1 (D), enhanced axial oblique T1 with fat signal suppression (E) and axial oblique T2 (F), in a patient with a small choroidal melanoma of the right eye (dashed arrow).

G-I - MS 2 mm axial T1 (G), enhanced axial T1 with fat signal suppression (H) and axial T2 (I), in a patient with a small iris melanoma of the right eye (arrow).

Notice that the MS 2 mm sequences have a high spatial resolution and therefore good for the evaluation of very small melanomas (D-F & G-I), even located at the iris.

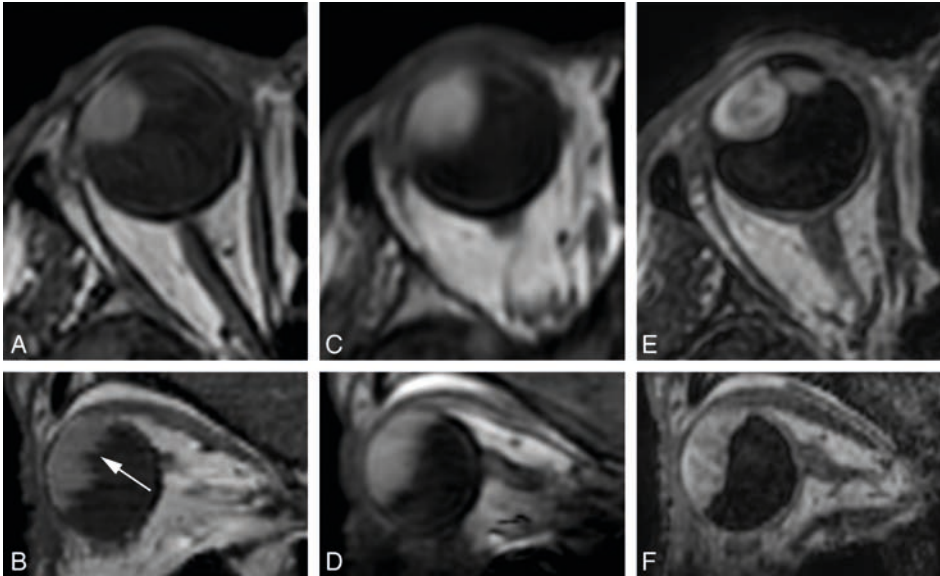

Figure 5.

A-F. MS 1 mm *versus* 3D sequences in a patient with an uveal melanoma of the right eye.

A-B - MS 1 mm axial T1 (A) and sagittal reconstruction (B).

C-D - 3D TSE 1 mm axial T1 (C) and sagittal reconstruction (D).

E-F - 3D TFE 0.8 mm axial T1 (E) and sagittal reconstruction (F).

Notice the stripes and wall deformation on the 3D reconstructions from the MS 1 mm sequence (B) (arrow), a frequent problem encountered when there is eye motion. This effect is not present in the 3D reconstructions from the 3D TSE or 3D TFE sequences, although some mild blurring is visible in the 3D TSE reconstruction.

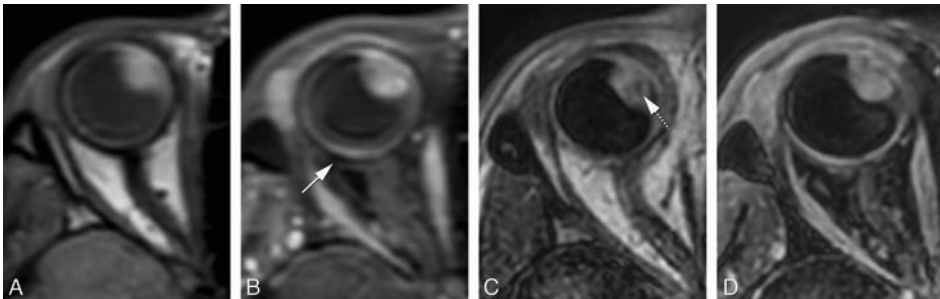

Figure 6.

A-D. 3D SE *versus* 3D GE sequences in two different patients.

A-D - 3D TSE 1 mm axial T1 (A), 3D TSE 1 mm enhanced axial T1 with fat signal suppression (B), 3D TFE 0.8 mm axial T1 (C) and 3D TFE 0.8 mm enhanced axial T1 with fat signal suppression (D), in a patient with a large uveal melanoma of the right eye. On one hand, on the SE sequences the outer limit of the sclera is better visualized (arrow), while on the GE sequences the outer limit of the sclera is more difficult to identify. On the other hand, the contrast resolution is better on the GE sequences, where a small area of necrosis is seen within the tumor (dashed arrow).

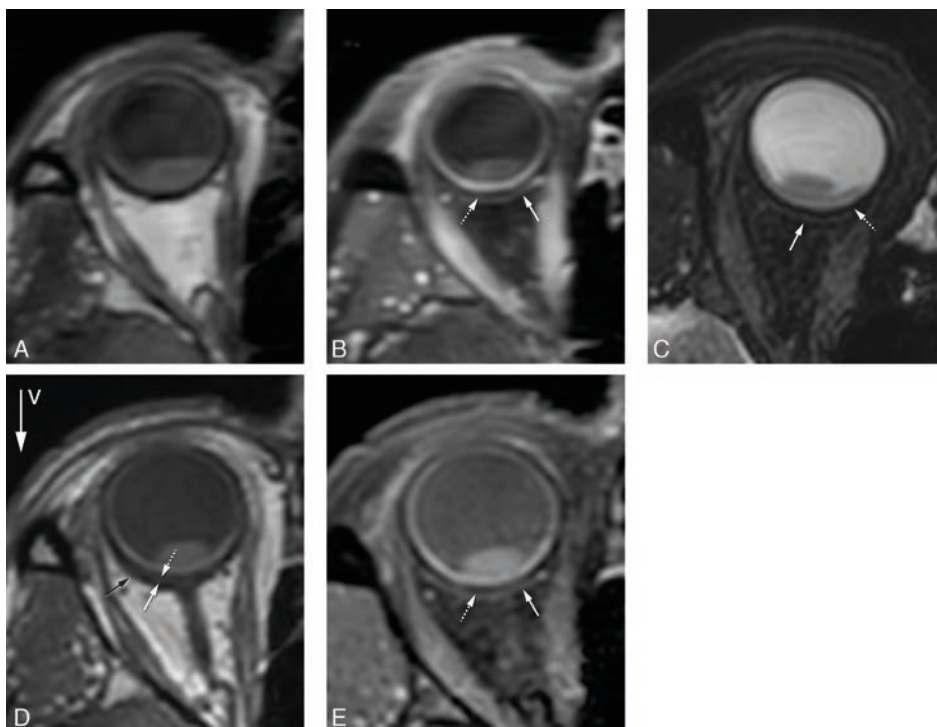

Figure 7.

A-E – Water fat shift artefact and “extra layer” outside sclera. 3D TSE 1 mm T1 (A), 3D TSE 1mm enhanced T1 with fat signal suppression (B), 3D TSE 0.8 mm T2 with fat signal suppression (C), MS 1 mm T1 (D) and MS 1 mm enhanced T1 with fat signal suppression (E) in the same patient. The water fat shift artefact is prominent on the MS sequence (D) (black arrow), seen as a signal void crescent area at the sclera-orbital fat interface, occurring in the frequency-encoding direction and therefore behind the sclera. It is important to be acquainted with this artefact not to misinterpret it as sclera which would overestimate the sclera thickness. The water fat shift artefact is negligible on the 3D TSE sequence (A) and it is not present on the sequences with fat suppression (B, C, E). Notice, especially on the sequences with fat signal suppression (B, C, E), but also visible on the MS 1 mm T1 (D), the presence of a thin layer slight hyperintense on T1 and T2 (arrows), perhaps corresponding to the Tenon’s space or to a slight layer of fluid outside the globe, allowing a good identification of the outer limit of the sclera (dashed arrows).

the other hand, a pre-contrast T1 with fat suppression allows for a better comparison with the post-contrast T1, also with fat suppression.

The chemical shift artefact at the sclera-fat interface, originating from the wrong spatial encoding of fat protons in the frequency encoding direction, is seen on the sequences without fat suppression, being removed with fat suppression (Figure 7). In our protocol, the water fat shift artefact was more prominent on the MS sequences, compared to the 3D TSE sequences. We noticed, especially on the sequences with fat signal suppression, but also on the MS 1 and 2 mm T1 and T2 sequences, the presence of a thin layer, located just adjacent to the globe, slight hyperintense on T1 and T2, allowing a good identification of the outer limit of the sclera (Figure 7), which was very helpful in measurements of tumor dimensions. This layer likely corresponds to the Tenon’s space or to a slight layer of fluid outside the globe, and can

also be seen on ultrasound A-scan as a small dip in reflectivity between the tumor and the extraocular structures.

Identifying enhancement of the lesion is crucial in order to differentiate UM from hematoma for instance. Because of its melanin content, UM are frequently spontaneously hyperintense on T1, making it difficult to be sure it is enhancing just from the visual evaluation of the post contrast series. For that the perfusion sequence is diagnostic and we did pre-contrast sequences also with fat suppression for an easier comparison.

Although it has been reported that the non EPI TSE DWI is limited by poor SNR relative to the acquisition time[6], we found mostly a good quality, with restriction diffusion easy to appreciate even in small uveal melanomas (Figure 8). We noticed moreover that the DWI sequence with a b value of 400 s/mm² was not as good as the one with a b value of 800 s/mm² and of no additional value.

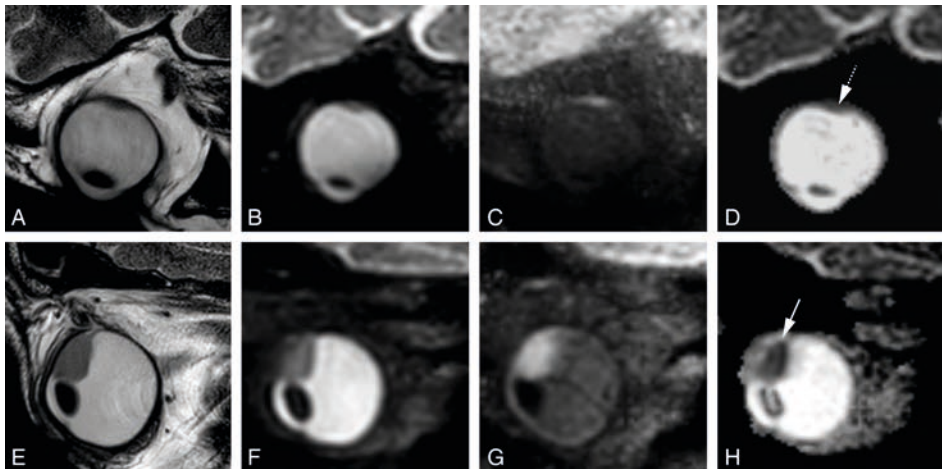

Figure 8.

A-H – TSE DWI in two different patients.

A-D - MS 2 mm sagittal oblique T2 (A), TSE DWI sagittal obliques with b values of 0 s/mm² (B), 800 s/mm² (C) and ADC (D). Restricted diffusion easy to appreciate in a small uveal melanoma (dashed arrow).

E-H - MS 2 mm sagittal oblique T2 (E), TSE DWI sagittal obliques with b values of 0 s/mm² (F), 800 s/mm² (G) and ADC (H). Clear restricted diffusion in the tumor (arrow).

The evaluation of the PWI showed mostly a good quality and a wash-out time-intensity curve (TIC) pattern. Eye motion and associated misregistration artefacts could compromise the evaluation of smaller tumors, but the comparison of the positioning of the region of interest (ROI) at the source images with the timepoint at the TIC curve made it possible to recognize these misregistration artefacts (Figure 9).

The presence of retinal detachment was easy to appreciate and to differentiate from the UM due to lack of enhancement, its typical configuration and attachment at the optic nerve, and the absence of restriction diffusion (unless hemorrhagic) (Figure 10).

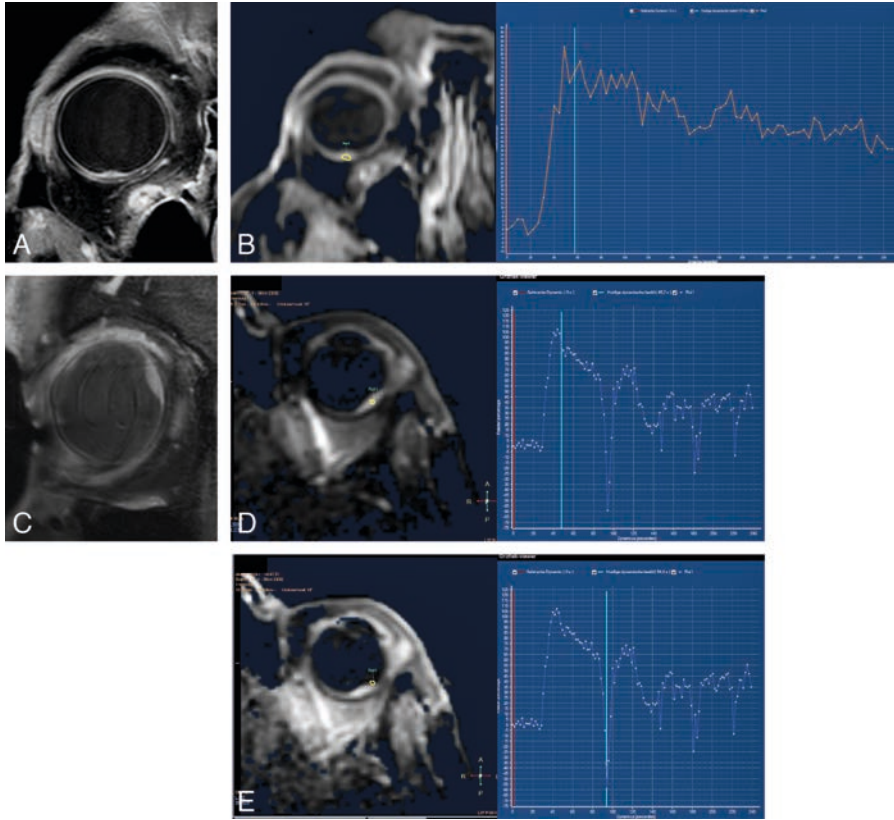

Figure 9.

A-E. DCE in two different patients.

A,B – Good DCE in a small tumor, with few movement artefacts and a wash-out TIC pattern.

C-E – DCE in a small uveal melanoma. Although with movement artefacts, these are possible to recognize by comparing the positioning of the ROI at the source images with the timepoint at the curve and noticing that the outliers in the curve match with ROI's that due to eye movement are located outside the tumor. Also with a wash-out TIC pattern. Notice the intra-ocular lens.

After evaluation of the extensive Study Protocol, a shorter Clinical Protocol was designed and evaluated in three UM patients. This clinical protocol consisted of MS 2 mm 2D sequences and a TSE DWI (b values of 0 and 800 s/mm²) and ADC, acquired perpendicular to the main axis of the tumor. It also included isotropic 3D TSE sequences and a DCE sequence, acquired on the axial plane non-angulated (Figure 11). The total scan time is 27 minutes. Notice that the MS pre-contrast T1 1 mm with fat signal saturation sequence was removed from the final protocol. Therefore to continue having the same pre-contrast, as the post-contrast T1 sequence, which is with fat signal saturation, a 3D TSE T1 with fat signal saturation was added to the Clinical Protocol (Table 2).

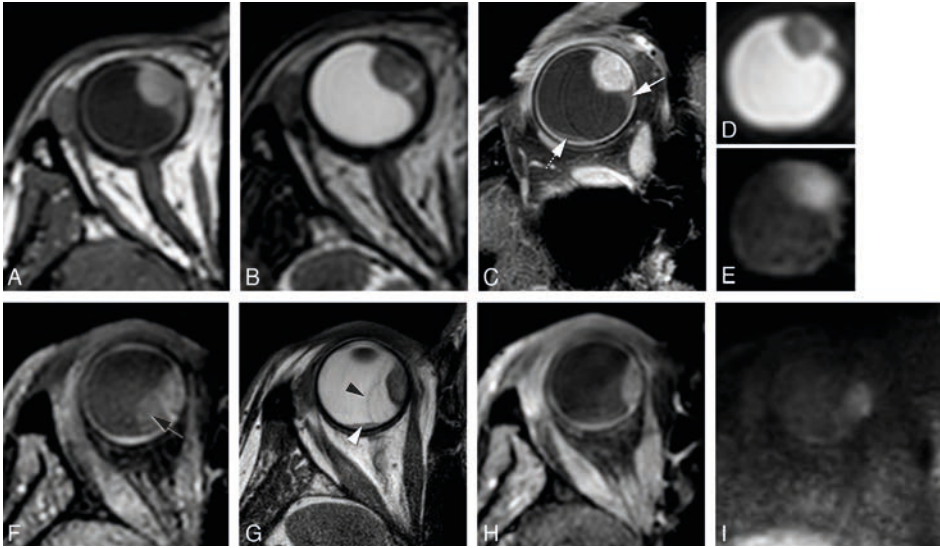

Figure 10.

A-I. Retinal detachment in two different patients.

A-E – MS 1 mm axial T1 (A), MS 1 mm axial T2 (B), MS 2 mm enhanced axial oblique T1 with fat signal suppression (C), DWI with b values of 0 s/mm² (D) and 800 s/mm² (E). Small homogeneous retinal detachment (arrow) located adjacent to the tumor, but also posterior and temporal (dashed arrow). It is distinguished from the tumor due to no enhancement, no diffusion restriction and a lentiform shape.

F-I – MS 1 mm axial T1 (F), MS 2 mm axial T2 (G), MS 1 mm enhanced axial T1 with fat signal suppression (H) and DWI with b value of 800 s/mm² (I). Large heterogeneous retinal detachment. One bigger component which is better seen on T1 without contrast (black arrow), while on T2 only the retina being seen (black arrowhead) and the content being similar to the vitreous. One smaller component better seen on T2 (arrowhead), and due to being hemorrhagic hyperintense on T1 and with slight diffusion restriction.

DISCUSSION

MR imaging of UM can be important for the diagnosis, choice of treatment, radiotherapy planning, potentially can predict treatment response and prognosis, and it should be able to early assess tumor response to radiotherapy. It is important to have a dedicated MRI protocol for the evaluation of uveal melanomas.

General technical requirements for ocular MRI

Ocular imaging requires high spatial resolution, high contrast and an adequate signal to noise ratio. Image quality will depend on the coil and MRI sequences used and on the presence of eye motion artefacts, the latter also related with scan time.

Although a head coil can be used, optimal evaluation of the globe and therefore of UM is achieved by use of a surface coil due to the higher resolution and SNR obtained. Surface coils are less suitable for evaluating the deeper aspect of the orbit and the remainder of the visual pathway. However, visualizing the deeper orbit is not required routinely in the context of

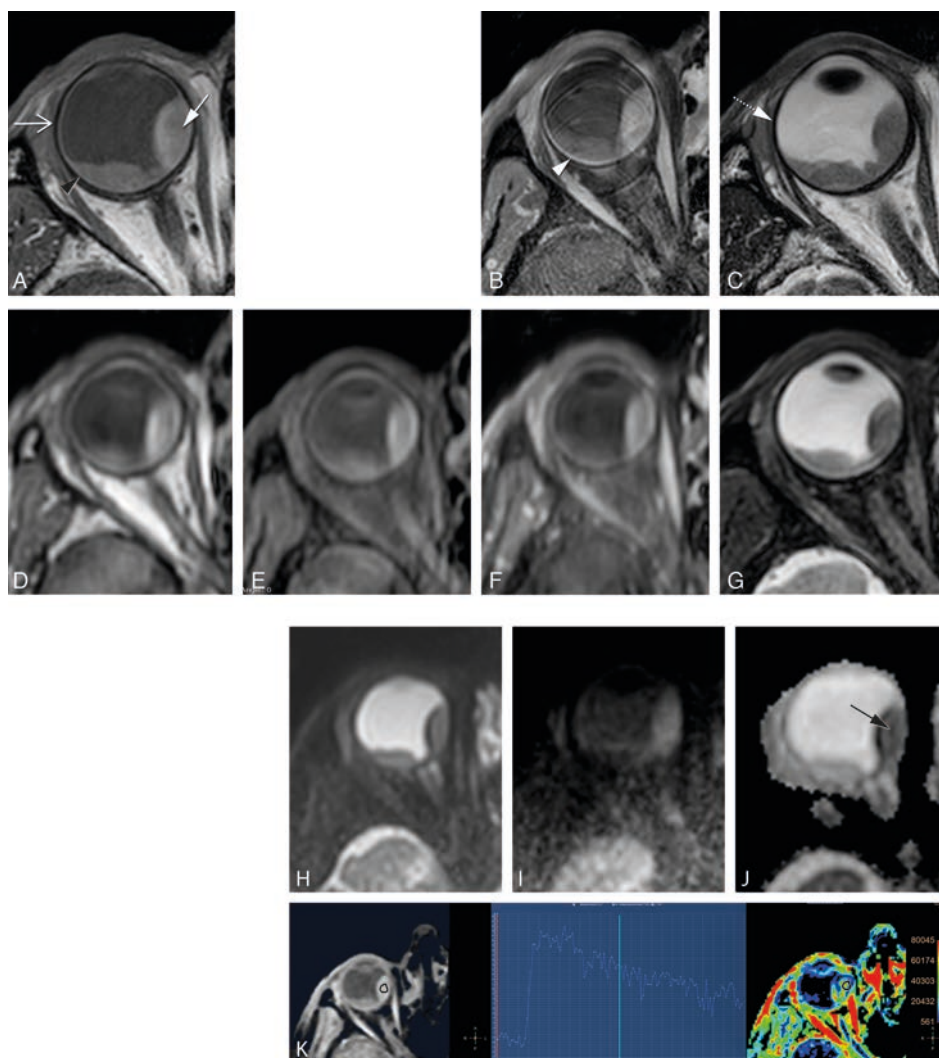

Figure 11.

A-K. Clinical protocol with anatomical and functional sequences in a patient with an uveal melanoma of the right eye (arrow).

A - MS 2 mm T1. B - MS 2 mm enhanced T1 with fat signal suppression. C - MS 2 mm T2.

D - 3D TSE 1 mm T1. E - 3D TSE 1 mm T1 with fat signal suppression. F - 3D TSE 1 mm enhanced T1 with fat signal suppression. G - 3D TSE 0.8 mm T2 with fat signal suppression.

H-J - TSE DWI, with b values of 0 (H), 800 (I) and ADC (J). Restricted diffusion in the uveal melanoma (black arrow).

L - DCE with a good quality, few motion artefacts, showing a wash-out TIC pattern.

Notice that on T2 WI the globe wall appears as a hypointense line (dashed arrow) and the different layers cannot be separated. On T1 the outer hypointense line corresponds to the sclera (open arrow), while the inner hyperintense layer corresponds to both the choroid and retina (black arrowhead). After contrast only the choroid and retina enhance (arrowhead). Anteriorly the ciliary body and iris can also be identified. The aqueous humor and vitreous body have a signal intensity similar to water. On the contrary, the lens is hypointense on T2 and slightly hyperintense on T1.

UM, since even extrascleral extension is usually limited to the tissues in close vicinity to the globe and can be evaluated with a surface coil. In the current setup a single coil is used to receive the MR-signal. The use of a multi-element receive coil would allow for a significant reduction on imaging time as the current images have sufficient SNR for acceleration through parallel imaging techniques such as GRAPPA (GeneRalized Autocalibrating Partially Parallel Acquisition) or SENSE (SENSitivity Encoding) [19,20]. However, at present such a multi-element coil is not available for clinical 3T MRI.

The eye has frequent voluntary and involuntary movements, both seriously degrading the MR images. Several methods have been described to minimize eye motion during the ocular MR examination, including performing the MRI under retrobulbar anesthesia [21,22]. In our study, patients were only instructed to keep their eyes closed during scanning and images devoid or with few artefacts could be obtained. The longer the sequence the bigger the chance of eye motion artefacts and so imaging time should be kept to the minimum needed to ensure quality. In our study, with the exception of the dynamic sequence, sequences lasted a maximum of 3 minutes and 35 seconds.

Another challenge of imaging the eye includes the location of the eye close to the air-tissue and bone-tissue interfaces and thus dealing with severe magnetic field inhomogeneity inducing distortion and signal dropouts. These magnetic susceptibility effects are amplified when using gradient echo as opposed to spin echo sequences. We also noticed that, in particular the GE sequences are not good for the differentiation of the various layers of the globe wall and to identify the outer limit of the sclera and therefore they were removed from the Clinical Protocol.

Anatomical MR imaging of uveal melanoma

The MRI protocol to evaluate an UM should include conventional sequences such as T1 and T2-WI sequences with and without a fat suppression and T1-WI sequences with a fat suppression technique after contrast medium administration. These are important for lesion characterization at diagnosis and in pre-treatment evaluation. To interpret these images the radiologist needs to be acquainted with the characteristics of UM on MRI. Moreover, he/she should be familiar with the normal aspect of the various eye structures on MRI (Figure 11). UM is usually hyperintense on T1, hypointense on T2 and it enhances. It is an uveal based lesion, either with a lentiform, a dome or a mushroom-shape. The chemical shift artefact at the sclera-fat interface, is due to the different resonance frequency of protons in fat and water and results in a spatial displacement of the fat signal in the frequency-encoding direction, while the water signal from the sclera remains correctly placed. It is as though the fat image was cut out, moved a few pixels, and pasted on the background image. On image it appears as a signal void crescent area just adjacent and merging with the sclera. The location of this artefact depends on the frequency-encoding direction, usually chosen to be outside and not inside the globe because that would interfere with the evaluation of the UM. The radiologist needs to

be acquainted with the chemical shift artefact at the sclera-orbital fat not to misinterpret it as sclera, which could result in an overestimation of the sclera thickness. The size of the water fat shift depends on multiple scan parameters, including frequency encoding gradient strength, resolution and magnetic field strength interface and it should be reduced to a minimum. In our sequences, we noticed that the water fat shift artefact is usually more prominent on the MS than on the 3D sequences.

Tumor measurements are crucial for choosing adequate treatment, in particular to decide between enucleation and an eye preserving therapy. Moreover, tumor measurements are important for the planning of the brachytherapy [3], as the plaque size used and the duration of treatment depend strongly on the size of the tumor. UM has been traditionally evaluated with ultrasound, but US tends to overestimate the tumor size [3,9]. The two important measurements that need to be taken are the tumor prominence and the largest basal tumor diameter. For accurate measurements the spatial resolution of the sequences should be high enough to clearly identify the limits of the tumor, but also the outer limit of sclera, as the sclera thickness is also included when assessing the tumor prominence. The tumor prominence and the LBD need to be measured perpendicular and parallel to the main axis of the tumor respectively. The measurement in one or two standardized planes can lead to considerable error in measuring the true tumor height, being the maximum error resulting from measurement in one plane as high as 1.41 times the true size [3]. To avoid this problem 3D sequences with subsequent reconstructions should be performed. Also three-dimensional data on the tumor geometry can be used for a more precise planning of the radiotherapy. In our study several isotropic sequences were evaluated, all permitting multiplanar reconstructions. 3D reconstructions from the MS 1mm sequences were frequently of suboptimal quality, showing stripes and wall deformation in case of motion. On the contrary, the 3D reconstructions of both the 3D TSE and 3D TFE sequences were mostly of good quality and less vulnerable to geometric distortions resulting from eye motion. Measurements should be preferably made on the 3D TSE enhanced T1 with fat signal suppression, since with this sequence good multiplanar reconstructions were possible, tumor is good differentiated from retinal detachment, the outer limit of the sclera is well identified and no water fat shift artifact is present. In case of no retinal detachment the 3D TSE T2 with fat signal suppression could also be used.

The evaluation of the extension of an UM, in particular whether extrascleral extension is present, is also crucial for treatment planning, since the presence of larger extrascleral extension generally implies enucleation. Extrascleral extension is present in 7% of the cases [10]. MRI is a valuable method for the assessment of scleral invasion and extrascleral extension, and is superior to US. In our study the sequences best suited for that purpose were the MS 2 mm 2D sequences, which are acquired perpendicular to the tumor, because they were where the tumor limits and the different layers of the globe were best identified.

Retinal detachment is seen in 65,5% patients[10] and is regarded as a sign of progression of disease. The tumor needs to be differentiated from retinal detachment. This is especially important in a bid not to overestimate the maximal basal diameter. Retinal detachment was better recognized after contrast because retinal detachment does not enhance and tumors do enhance. Others clues for this differentiation were that retinal detachment has a lentiform shape and a typical V shape with the vertex at the optic nerve [23].

Functional MR imaging of uveal melanoma

The MRI protocol to evaluate an UM should include functional images, such as diffusion weighted imaging (DWI) and perfusion weighted-imaging (PWI), which seem to be useful, although few studies have been published in UM [5,6,24,25].

DWI helps in distinguishing benign from malignant lesions, which is important in the differential diagnosis of UM [26]. It also helps in the differentiation between UM and retinal detachment, with UM showing diffusion restriction and with retinal detachment, except when hemorrhagic, with no diffusion restriction. Moreover, DWI seems effective on the pretreatment prediction of treatment outcome, with low ADC being correlated with good response and high ADC with poor response [5]. Finally, in UM treated with proton-beam therapy, ADC variations precede volume changes and early change in ADC value 1 month after therapy significantly correlated with tumor regression [5]. Although generally EPI techniques are used for DWI, the TSE technique is preferable for the orbit as it is less susceptible for the present magnetic field inhomogeneities [27]. Our images showed that this non-EPI technique results in good SNR, good contrast and almost no distortion. We achieved images where, even for tumors as small as 2 mm, restricted diffusion could be appreciated. We found no added value of the DWI images with a b value of 400 s/mm² and therefore it was removed from our Clinical protocol.

PWI provides data in the wash-in and wash-out contrast kinetics within a lesion. In DCE-MRI the qualitative evaluation of the time intensity curve (TIC) pattern seems to be a complementary investigation in distinguishing benign from malignant lesions. In the study from *Yuan et al* [24], a persistent TIC pattern (type I curve) suggests a benign lesion, a wash-out TIC pattern (type III curve) mostly suggests malignancy, and a plateau TIC pattern (type II curve) occurs both in benign and malignant lesions [24,27]. Additionally, PWI seems to give prognostic information, in the study from *Kamrava et al*, with a significant correlation between the k^{trans} and percent of monosomy 3 >33% [6]. Finally, PWI seems to be useful in the follow-up of UM treated with episcleral brachytherapy [28]. Most PWI in the orbit and globe used a dynamic contrast enhanced technique (DCE) in which serial T1-weighted images are acquired before, during and after contrast administration. In our study we also used a DCE technique. The challenge of studying the perfusion of a globe lesion is mainly related to eye motion with its associated misregistration artefacts, but in our study the DCE images were mostly diagnostic. The presence of eye motion is easy to check by looking at the source

images from the perfusion sequence. Eye motion could compromise the evaluation of small UM, where the ROI drawn in the tumor in order to obtain a time-intensity curve would, due to eye motion, fall outside the tumor and in the TIC appear as an outlier. The comparison of the positioning of the ROI at the source images with the timepoint at the TIC curve makes it possible to recognize these misregistration artefacts, obviating this problem.

Clinical MRI protocol for UM

The final Clinical Protocol developed includes MS 2 mm 2D sequences for lesion characterization and local extension evaluation. Isotropic 3D TSE sequences are also performed for accurate geometric measurements of the tumor, being therefore suitable for therapy planning. A TSE DWI sequence, with b values of 0 and 800 s/mm², can be used to confirm the malignancy of the lesion and is furthermore proposed to provide an earlier biomarker for therapy response. Finally, the contrast enhanced scans allow for proper differentiation between tumor and retinal detachment, while the DCE sequence is used to assess the tumor hemodynamics.

CONCLUSIONS

By combining a dedicated MRI protocol with a local receive eye-coil, high resolution MR-images of UM can be obtained. This multiparametric MR should ideally include 2D sequences for the diagnosis and determination of tumor extension, and 3D sequences for therapy planning. Furthermore, DWI and PWI sequences could be included to aid differential diagnosis, potentially giving prognostic information and important for the follow up after radiotherapy.

REFERENCES

1. Weis E, Salopek TG, McKinnon JG, Larocque MP, Temple-Oberle C, Cheng T, McWhae J, Sloboda R, Shea-Budgell M. Management of uveal melanoma: a consensus-based provincial clinical practice guideline. *Curr Oncol*. 2016 Feb;23(1):e57–64.
2. Dieckmann K, Georg D, Zehetmayer M, Bogner J, Georgopoulos M, Pötter R. LINAC based stereotactic radiotherapy of uveal melanoma: 4 years clinical experience. *Radiother Oncol*. 2003 May;67(2): 199–206.
3. Schueller P, Dogan A, Panke JE, Micke O, Willich N. Does the imaging method have an influence on the measured tumor height in ruthenium plaque therapy of uveal melanoma? *Strahlenther Onkol*. 2005 May;181(5):320–325.
4. Afshar AR, Damato BE. Uveal melanoma: evidence for efficacy of therapy. *Int Ophthalmol Clin*. 2015 Winter;55(1):23–43.
5. Foti PV, Longo A, Reibaldi M, Russo A, Privitera G, Spatola C, Raffaele L, Salamone V, Farina R, Palmucci S, Musumeci A, Caltabiano R, Ragusa M, Mariotti C, Avitabile T, Milone P, Ettorre GC. Uveal melanoma: quantitative evaluation of diffusion-weighted MR imaging in the response assessment after proton-beam therapy, long-term follow-up. *Radiol Med*. 2017 Feb;122(2):131–139.
6. Kamrava M, Sepahdari AR, Leu K, Wang P-C, Roberts K, Demanes DJ, McCannel T, Elligson BM. Quantitative multiparametric MRI in uveal melanoma: increased tumor permeability may predict monosomy 3. *Neuroradiology*. 2015 Aug;57(8):833–840.
7. Dopierala J, Damato BE, Lake SL, Taktak AF, Coupland SE. Genetic heterogeneity in uveal melanoma assessed by multiplex ligation-dependent probe amplification. *Invest Ophthalmol Vis Sci*. 2010 Oct;51(10):4898–4905.
8. Schoenfield L, Pettay J, Tubbs RR, Singh AD. Variation of monosomy 3 status within uveal melanoma. *Arch Pathol Lab Med*. 2009 Aug;133(8):1219–1222.
9. Beenakker J-WM, Ferreira TA, Soemarwoto KP, Genders SW, Teeuwisse WM, Webb AG, Luyten GPM. Clinical evaluation of ultra-high-field MRI for three-dimensional visualisation of tumour size in uveal melanoma patients, with direct relevance to treatment planning. *MAGMA*. 2016 Jun;29(3): 571–577.
10. Lemke AJ, Hosten N, Wiegel T, Prinz RD, Richter M, Bechrakis NE, Foerster PI, Felix R. Intraocular metastases: differential diagnosis from uveal melanomas with high-resolution MRI using a surface coil. *Eur Radiol*. 2001;11(12):2593–2601.
11. Jaarsma-Coes MG, Ferreira TAG, van Haren GR, Marinkovic M, Beenakker J-WM. MRI enables accurate diagnosis and follow-up in uveal melanoma patients after vitrectomy. *Melanoma Res*. 2019 Dec;29(6):655–659.
12. Mellen PL, Morton SJ, Shields CL. American joint committee on cancer staging of uveal melanoma. *Oman J Ophthalmol*. 2013 May;6(2):116–118.
13. de Graaf P, Göricke S, Rodjan F, Galluzzi P, Maeder P, Castelijns JA, Brisse HJ, European Retinoblastoma Imaging Collaboration (ERIC). Guidelines for imaging retinoblastoma: imaging principles and MRI standardization. *Pediatr Radiol*. 2012 Jan;42(1):2–14.
14. Vokurka EA, Watson NA, Watson Y, Thacker NA, Jackson A. Improved high resolution MR imaging for surface coils using automated intensity non-uniformity correction: feasibility study in the orbit. *J Magn Reson Imaging*. 2001 Nov;14(5):540–546.

15. Berkowitz BA, McDonald C, Ito Y, Tofts PS, Latif Z, Gross J. Measuring the human retinal oxygenation response to a hyperoxic challenge using MRI: Eliminating blinking artifacts and demonstrating proof of concept. *Magn Reson Med*. 2001 Aug;46(2):412–416.
16. Beenakker J-WM, van Rijn GA, Luyten GPM, Webb AG. High-resolution MRI of uveal melanoma using a microcoil phased array at 7T. *NMR Biomed*. 2013 Dec;26(12):1864–1869.
17. van Vaals JJ, Brummer ME, Dixon WT, Tuithof HH, Engels H, Nelson RC, Gerety BM, Chezmar JL, den Boer JA. “Keyhole” method for accelerating imaging of contrast agent uptake. *J Magn Reson Imaging*. 1993 Jul-Aug;3(4):671–675.
18. Tudorica LA, Oh KY, Roy N, Kettler MD, Chen Y, Hemmingson SL, Afzal A, Grinstead JW, Laub G, Li X, Huang W. A feasible high spatiotemporal resolution breast DCE-MRI protocol for clinical settings. *Magn Reson Imaging*. 2012 Nov;30(9):1257–1267.
19. Griswold MA, Jakob PM, Heidemann RM, Nittka M, Jellus V, Wang J, Kiefer B, Haase A. Generalized autocalibrating partially parallel acquisitions (GRAPPA). *Magn Reson Med*. 2002 Jun;47(6):1202–1210.
20. Pruessmann KP, Weiger M, Scheidegger MB, Boesiger P. SENSE: sensitivity encoding for fast MRI. *Magn Reson Med*. 1999 Nov;42(5):952–962.
21. Lemke, A.-J.; Alai-Omid, M.; Hengst, S. A.; Kazi, I.; Felix, R. Eye imaging with a 3.0-T MRI using a surface coil – a study on volunteers and initial patients with uveal melanoma. *Eur Radiol*. 2006 May; 16(5):1084–1089.
22. Malhotra A, Minja FJ, Crum A, Burrowes D. Ocular anatomy and cross-sectional imaging of the eye. *Semin Ultrasound CT MR*. 2011 Feb;32(1):2–13.
23. Lemke AJ, Hosten N, Bornfeld N, Bechrakis NE, Schüller A, Richter M, Stroszczyński C, Felix R. Uveal melanoma: correlation of histopathologic and radiologic findings by using thin-section MR imaging with a surface coil. *Radiology* 1999 Mar;210(3):775–783.
24. Yuan Y, Kuai XP, Chen XS, Tao XF. Assessment of dynamic contrast-enhanced magnetic resonance imaging in the differentiation of malignant from benign orbital masses. *Eur J Radiol*. 2013 Sep;82(9):1506–1511.
25. Jiang X, Asbach P, Willerding G, Dulce M, Xu K, Taupitz M, Hamm B, Erb-Eigner K. Dynamic contrast-enhanced MRI of ocular melanoma. *Melanoma Res*. 2015 Apr;25(2):149–156.
26. Sepahdari AR, Politi LS, Aakalu VK, Kim HJ, Razek AAKA. Diffusion-weighted imaging of orbital masses: multi-institutional data support a 2-ADC threshold model to categorize lesions as benign, malignant, or indeterminate. *Am J Neuroradiol*. 2014 Jan;35(1):170–175.
27. Ferreira TA, Saraiva P, Genders SW, van Buchem M, Luyten GPM, Beenakker J-W. CT and MR imaging of orbital inflammation. *Neuroradiology*. 2018 Dec;60(12):1253–1266.
28. Buerk BM, Pulido JS, Chiong I, Folberg R, Edward DP, Duffy MT, Thulborn KR. Vascular perfusion of choroidal melanoma by 3.0 tesla magnetic resonance imaging. *Trans Am Ophthalmol Soc*. 2004;102:209–15; discussion 215–7.