



Universiteit
Leiden
The Netherlands

Hair cortisol concentrations in chronic central serous chorioretinopathy

Haalen, F.M. van; vanDijk, E.H.C.; Savas, M.; Brinks, J.; Dekkers, O.M.; Dijkman, G.; ... ;
Pereira, A.M.

Citation

Haalen, F. M. van, VanDijk, E. H. C., Savas, M., Brinks, J., Dekkers, O. M., Dijkman, G., ...
Pereira, A. M. (2019). Hair cortisol concentrations in chronic central serous
chorioretinopathy. *Acta Ophthalmologica*, 98(4), 390-395. doi:10.1111/aos.14269



Version: Publisher's Version

License: [Creative Commons CC BY 4.0 license](https://creativecommons.org/licenses/by/4.0/)

Downloaded from: <https://hdl.handle.net/1887/3280128>

Note: To cite this publication please use the final published version (if applicable).

Hair cortisol concentrations in chronic central serous chorioretinopathy

Femke M. van Haalen,¹  Elon H. C. van Dijk,² Mesut Savas,³ Joost Brinks,² Olaf M. Dekkers,^{1,4} Greet Dijkman,² Elisabeth F. C. van Rossum,³ Nienke R. Biermasz,¹ Camiel J. F. Boon^{2,5}  and Alberto M. Pereira¹

¹Department of Medicine, Division of Endocrinology, and Center for Endocrine Tumors, Leiden University Medical Center, Leiden, the Netherlands

²Department of Ophthalmology, Leiden University Medical Center, Leiden, the Netherlands

³Department of Internal Medicine, Division of Endocrinology, Erasmus MC, University Medical Center Rotterdam, Rotterdam, the Netherlands

⁴Department of Medicine, Division of Epidemiology, Leiden University Medical Center, Leiden, the Netherlands

⁵Department of Ophthalmology, Amsterdam University Medical Centers, Academic Medical Center, University of Amsterdam, Amsterdam, the Netherlands

ABSTRACT.

Purpose: Central serous chorioretinopathy (CSC), a distinct form of macular degeneration, has been associated with glucocorticoid use and possibly also with an increased endogenous activity of the hypothalamic-pituitary-adrenal (HPA) axis. To estimate long-term glucocorticoid exposure, measurement of hair cortisol concentrations (HCC) has emerged. This cross-sectional study aimed to investigate HCC, as a reflection of chronic endogenous steroid exposure, in a cohort of patients with chronic CSC (cCSC).

Methods: Hair cortisol concentrations (HCC) were determined in 48 patients with cCSC and 230 population-based controls (Lifelines cohort study), not using exogenous corticosteroids.

Results: Increased HCC (defined as >10.49 pg/mg) were present in 2 (4%) patients with cCSC and 13 (6%) controls. Mean HCC values were not different between patients and controls, and no difference in HCC was found between patients with active cCSC disease and patients with inactive disease. No correlation between HCC and urinary free cortisol (UFC) levels in patients with cCSC was found.

Conclusions: This study shows that HCC in patients with cCSC are not elevated compared to population-based controls, and no association between HCC and cCSC severity was found. This finding questions the previous suggestion that cCSC is associated with increased HPA axis activity. In line, HCC do not seem useful in monitoring cCSC disease activity.

Key words: central serous chorioretinopathy – cortisol – hair cortisol – hypercortisolism – hypothalamic-pituitary-adrenal axis

Acta Ophthalmol. 2020; 98: 390–395

© 2019 Acta Ophthalmologica Scandinavica Foundation. Published by John Wiley & Sons Ltd

doi: 10.1111/aos.14269

Introduction

Central serous chorioretinopathy (CSC) is a specific chorioretinal

disease, in which choroidal hyperpermeability and retinal pigment epithelium damage occurs, leading to serous

subretinal fluid accumulation (Liew et al. 2013; Nicholson et al. 2013; Prunte & Flammer 1996). When persistent and left untreated, irreversible loss of vision occurs, resulting in a decreased quality of life (Breukink et al. 2017; Loo et al. 2002). Although the pathogenesis of CSC is currently unclear, biochemical stress in the form of both exogenous steroids and endogenous hypercortisolism has been reported in association with CSC (Carvalho-Recchia et al. 2002; Liew et al. 2013; van Dijk et al. 2016). Recently, we have reported an increased activity of the hypothalamic-pituitary-adrenal (HPA) axis based on increased 24-hr urinary free cortisol (UFC) excretion, albeit still within the normal cortisol range, and without disruption of circadian rhythm (van Haalen et al. 2018b). Although some of our cases of Cushing's syndrome have presented with CSC (van Dijk et al. 2016), in this consecutive series we did not diagnose a single new case of Cushing's syndrome during screening of a large cohort of chronic CSC (cCSC) patients (van Haalen et al. 2018b).

The activity of the HPA axis as a proxy of endogenous exposure to stress can be evaluated with a number of tests, all reflecting different aspects and periods of endogenous cortisol exposure: 24-hr UFC levels reflect cortisol

exposure during 1 day, whereas plasma and salivary cortisol levels provide information on the extent of cortisol present at a certain moment in time and its diurnal variation. To estimate long-term glucocorticoid exposure, measuring cortisol concentrations in scalp hair (hair cortisol concentrations (HCC)) has emerged over the past years. Scalp hair grows approximately 1 cm a month at a relatively stable rate and steroid hormones are shown to retain in hair (Gao et al. 2016; Noppe et al. 2015), making hair useful for the estimation of glucocorticoid exposure over a period of months (Wester & van Rossum 2015). Cushing's syndrome, obesity, cardiovascular disease, metabolic syndrome and psychopathology have previously been associated with increased HCC (Manenschijn et al. 2012; Wester et al. 2014; Wester & van Rossum 2015), and in patients with other ophthalmological diseases such as progressive keratoconus, elevated hair cortisol levels have been reported (Lenk et al. 2017). Recently, a small pilot study including 11 patients showed increased HCC in patients with active CSC (Lenk et al. 2018).

In the present study, we evaluated HCC in a large cohort of patients with cCSC. In order to further investigate the suspected relationship between cCSC and cortisol as a measure for HPA axis activity, patients' data were compared to the HCC of adult controls from the general population.

Materials and methods

Study design

Cross-sectional study in patients with cCSC. The key objective was to assess HCC as a measure for the long-term endogenous cortisol exposure in these patients. For this purpose, HCC of patients with cCSC were compared to HCC of a population-based control group. In addition, a clinical evaluation of the patients took place on the outpatient clinic of the Division of Endocrinology of the Leiden University Medical Center. The relation between HCC and UFC was evaluated in patients with cCSC. Written informed consent was obtained from all participants, and approval of the institutional review board and the ethics committee was obtained (NL50816.058.14).

Research was conducted following the tenets of the Declaration of Helsinki.

Study population

Patients

Of the adult patients with cCSC who were followed at our tertiary referral centre, 86 consecutive patients were invited to participate. The diagnosis of cCSC had been confirmed according to current standards (i.e. funduscopy, digital colour fundus photography (Topcon Corp., Tokyo, Japan), fundus autofluorescence (Spectralis Heidelberg retinal angiography (HRA) + optical coherence tomography (OCT); Heidelberg Engineering, Heidelberg, Germany), spectral-domain OCT (Spectralis HRA + OCT), fluorescein angiography (Spectralis HRA + OCT) and indocyanine green angiography (Spectralis HRA + OCT)) (Darwich et al. 2015; Gemenetzi et al. 2010; Liew et al. 2013; Nicholson et al. 2013; Wang et al. 2008; Yannuzzi 2010). For inclusion, the following characteristics had to be present on multimodal imaging within the past 2 years: serous subretinal fluid on OCT and either ≥ 1 area of irregular retinal pigment epithelium window defects or multifocal diffuse leakage on fluorescein angiography. Patients were divided into subgroups of either active or non-active cCSC at the moment of HCC evaluation, in which active disease was defined by subretinal fluid presence. Patients diagnosed with acute CSC were excluded, defined by a smoke stack pattern of a focal leakage spot on fluorescein angiography (Darwich et al. 2015; Gemenetzi et al. 2010; Liew et al. 2013; Nicholson et al. 2013; Wang et al. 2008; Yannuzzi 2010), as well as patients with evidence for another retinal diagnosis.

All patients with cCSC participated in the study on endocrine phenotyping of the HPA axis as mentioned above ($n = 86$) (van Haalen et al. 2018b), as well as in a psychological questionnaire survey ($n = 86$, data presented elsewhere) (van Haalen et al. 2018a). For the present study, exclusion criteria were excessive alcohol intake (>21 units/week), the use of corticosteroids (both systemic and local) or sleep medication prior to the development or during the time-course of cCSC and either night shift work or travelling from another time zone in the 6 weeks

prior to evaluation. Endocrine evaluation of the patients consisted of a detailed medical history, a complete physical examination, specifically aimed to detect subtle signs of Cushing's disease, and blood, urine and saliva analysis (data presented elsewhere) (van Haalen et al. 2018b). The collection of scalp hair succeeded in 48 patients. In the other 38 patients, hair collection failed due to the absence of at least 1 cm of hair ($n = 33$), or due to the absence of patients' permission to cut hair ($n = 5$). After reassessment of the retinal imaging by two independent ophthalmologists, two of the patients with cCSC were considered to have less typical findings on imaging and were excluded in a sensitivity analysis.

Population-based controls

Control data were derived from Lifelines, a multidisciplinary prospective population-based cohort study examining in a three-generation design the health and health-related behaviours of 167 729 persons living in the North of the Netherlands (www.lifelines.nl). It employs a broad range of investigative procedures in assessing the biomedical, socio-demographic, behavioural, physical and psychological factors, which contribute to the health and disease of the general population, with a special focus on multimorbidity and complex genetics (Scholtens et al. 2015).

For the present study, data on HCC collected for a previously described study were used (Wester et al. 2017a). For this preceding research, approved by the Medical Ethics Review Committee of the University Medical Center Groningen, 295 adult participants of Lifelines were included in November and December of 2013. Written informed consent was provided by all participants. The participants came for a study site visit including measurements of vital parameters and anthropometry, a fasting venepuncture and scalp hair collection, of which the results were presented by Wester et al. (2017a). Hair cortisol concentrations (HCC) were successfully determined in 266 participant samples. From this cohort, participants using systemic ($n = 3$) or local glucocorticoids ($n = 33$) were excluded for the present analysis.

Hair processing and analysis

During the study visits, a sample of scalp hair of approximately 100–150 hairs from the posterior vertex was cut, as close to the scalp as possible. The hairs were taped to a paper and stored at room temperature in the dark in envelopes until further processing. Hair samples, both from the patients with cCSC and from the controls, were processed and analysed as was described previously (Noppe et al. 2015). In controls, approximately 20 mg of the proximal 3 cm (if present) of each hair sample was weighed and cut into 1 cm segments; an average of the 3 HCC was used for analysis. In patients, only the most proximal cm of hair was used for the measurement of HCC. The samples were washed for 2 min in 2 ml of liquid chromatography – mass spectrometry (LC-MS) grade isopropanolol and left to dry. The hairs were extracted for 18 hr at 25° centigrade in 1.4 ml LC-MS grade methanol and 100 µl of internal standard. Solid-phase extraction was used to purify the extracted samples, and quantification of cortisol was performed by liquid chromatography – tandem mass spectrometry (LC-MS/MS) using a Xevo TQ-S system (Waters, Milford, MA, USA). Increased HCC were defined as >10.49 pg/mg, as described by Wester et al. (2017a).

Statistical analysis

SPSS Statistics version 23 was used for statistical analysis (IBM Corp., Armonk, NY, USA). Data were presented as mean and standard deviation (SD), unless mentioned otherwise. Hair cortisol concentrations were logarithmically transformed to achieve a normal distribution. Data were analysed using independent sample *t*-tests. Analyses were stratified according to gender. The groups were compared using a linear regression model, correcting for potential confounders such as duration of cCSC disease and age, since hair cortisol levels were shown to increase with age (Wester et al. 2017a). A *p* value below 0.05 was considered statistically significant. A post hoc sensitivity analysis excluding the two less typical patients with cCSC was performed. Moreover, a sensitivity analysis excluding outliers (*n* = 2 control, no patients) was completed, using an outlier test (Rosner’s

Extreme Studentized Deviate test) to determine significant outliers. The correlation between HCC and UFC levels was assessed using Pearson’s correlation.

Results

Baseline characteristics

Forty-eight patients with cCSC (41 males [85%]) and 230 population-based controls (63 males [27%]) were included (Table 1). The gender distribution in patients with cCSC was in line with the currently available literature (Daruich et al. 2015; Liew et al. 2013). At the time of evaluation, the mean duration of cCSC disease since diagnosis had been established by an ophthalmologist was 3.9 years (range 0.2–33.0). Active cCSC (i.e. presence of subretinal fluid) was present in 31 patients (65% of the patients). With a mean age of 49.2 years (range 33–72), patients with cCSC were 7 years older than controls (mean age 42.2 years, range 18–85, *p* < 0.01). No cases of Cushing’s syndrome according to conventional tests were present (van Haalen et al. 2018b).

Hair cortisol concentrations (HCC)

Hair cortisol concentrations ranged from 0.6 to 20.8 pg/mg in patients with cCSC and from 0.7 to 79.8 pg/mg in controls. Increased HCC, i.e. >10.49 pg/mg, was present in two patients with cCSC (4%) and 13 controls (6%).

Mean HCC in male patients with cCSC were 3.9 (SD 3.7) compared to 4.6 (4.7) in male controls, *p* = 0.32. In females, mean HCC were 4.3 (4.3) in patients with cCSC and 3.5 (7.1) in controls, *p* = 0.60 (Fig. 1). Also, after correction for age, no significant differences in HCC between the patients with cCSC and controls were found

(*p* = 0.14 males, *p* = 0.08 females). Likewise, correction for duration of cCSC disease did not change the results (males *p* = 0.72, females *p* = 0.89).

Patients with active cCSC had mean HCC of 3.8 (2.9), and in patients with inactive disease mean HCC of 4.2 (5.0) were found, *p* = 0.86 (Fig. 2).

In 47 of the 48 patients with cCSC (98%), UFC levels were measured. Urinary free cortisol (UFC) ranged from 19 to 274 nmol/24 hr (mean 84.0 (44.2)). Figure 3 shows the absence of a correlation between HCC and UFC levels in patients with cCSC (*R*² = 0.07, *p* = 0.63).

The exclusion of two atypical patients with cCSC did not affect any of the described results. Also, the exclusion of the significant outliers in HCC did not change the aforementioned results (data not shown).

Discussion

This study revealed that HCC in patients with cCSC were not different when compared to population-based controls. In addition, no differences in HCC were found between patients with active cCSC disease and patients with inactive disease. Hence, our study demonstrates that HCC are not useful in monitoring cCSC disease activity. No correlation between HCC and UFC was found in patients with cCSC either.

To our knowledge, this is the first study evaluating HCC in a relatively large cohort of patients with cCSC. The only study published to date involved a pilot study investigating HCC in a very small group of 11 patients with either active acute or chronic CSC, which showed, in contrast to our study, increased HCC in these patients (Lenk et al. 2018). The pilot study showed mean age-adjusted HCC of 20.1 pg/mg in patients with CSC and 11.1 pg/mg in healthy

Table 1. Clinical characteristics of participants.

	cCSC patients <i>n</i> = 48	Controls <i>n</i> = 230	<i>p</i> value
Age, yrs (mean, SD)	49.2 (9.5)	42.2 (11.6)	<0.01
Sex, male/female	41/7	63/167	<0.01
Duration of cCSC disease, yrs (median, range)	0.9 (0.2–33.0)	-	-

Data are presented as mean (SD), median (range) or as numbers. cCSC = chronic central serous chorioretinopathy, yrs = years.

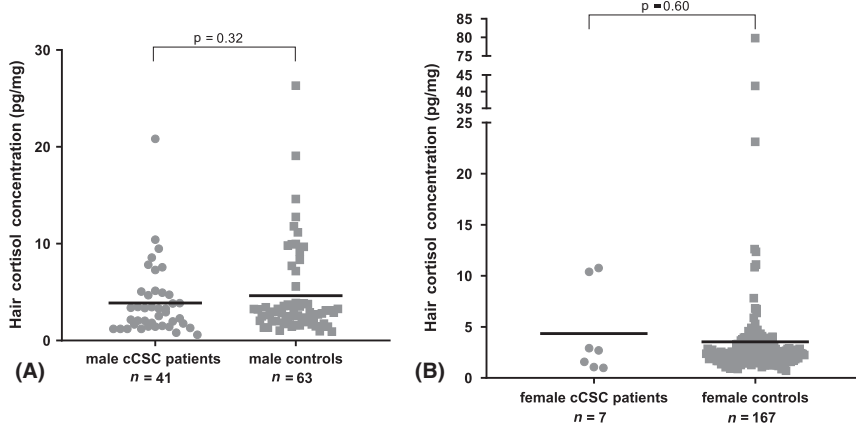

Fig. 1. Hair cortisol concentrations (HCC) in cCSC patients and population-based controls stratified by sex. A, Males. B, Females. Data presented as individual values and mean. cCSC = chronic central serous chorioretinopathy, HCC = hair cortisol concentrations.

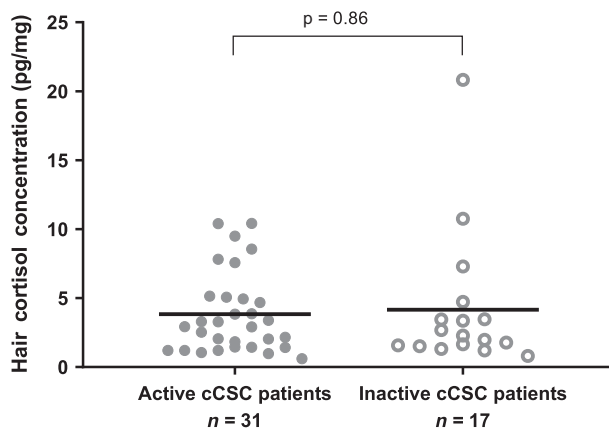

Fig. 2. Hair cortisol concentrations (HCC) in cCSC patients with active disease and cCSC patients with inactive disease. Data presented as individual values and mean. cCSC = chronic central serous chorioretinopathy, HCC = hair cortisol concentrations.

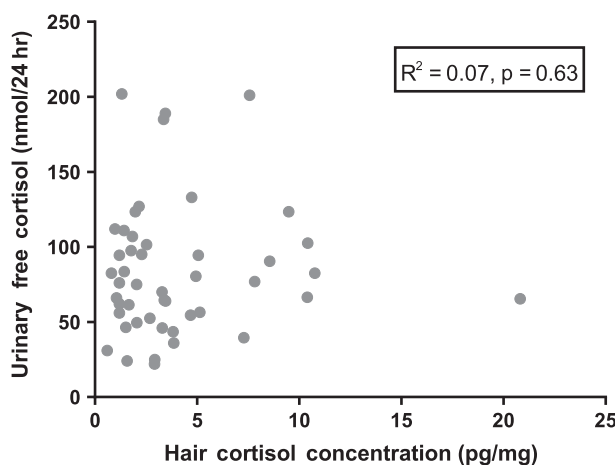

Fig. 3. Correlation between HCC and UFC in patients with cCSC. Data presented as individual values. N = 47 cCSC patients. cCSC = chronic central serous chorioretinopathy, HCC = hair cortisol concentrations, UFC = urinary free cortisol.

controls, compared to our 3.9 pg/mg in male patients with cCSC and 4.6 pg/mg in controls. However, the size of the

pilot study makes the results susceptible to sampling and selection bias, and the heterogeneity of the patients stands

in the way of generalizability. Our study included 48 consecutive patients with only chronic CSC, making the results valid and generalizable to this patients category. Moreover, the pilot study used an immunoassay for the determination of HCC, whereas LC-MS/MS measurements were used in the present study. Immunoassays are shown to differ in steroid cross-reactivity depending on the assay used and are described to measure substantially higher HCC with a greater variation than the more accurate LC-MS/MS-based methods (Russell et al. 2015). The absence of a correlation between HCC and UFC in our patient with cCSC population is in line with a previously published evaluation of HCC in combination with UFC in healthy controls (van Ockenburg et al. 2016). However, in patients with Cushing's syndrome and corresponding pathological cortisol excess, strong correlations between HCC and UFC have been reported (Hodes et al. 2017; Wester et al. 2017b).

The proposed relationship between cortisol, both endogenous and exogenous, and CSC has been widely described (Carvalho-Recchia et al. 2002; Liew et al. 2013; van Dijk et al. 2016). The pathophysiology, however, remains to be elucidated, although several underlying mechanisms have been hypothesized. Platelet aggregation is increased by endogenous hypercortisolism, leading to increased blood viscosity and microthrombi (Caccavale et al. 2011). Hyperpermeability and choroidal fragility have also been associated with hypercortisolism (Gill 1990), and an increased expression of adrenergic receptors has been correlated with corticosteroids (Barnes 2006). Previous animal studies have suggested that mineralocorticoids play a pathophysiological role (Darwich et al. 2015; Zhao et al. 2012), by activating the mineralocorticoid receptor in choroidal endothelial cells, leading to choroidal vasodilation (Darwich et al. 2015). Moreover, the possible pathogenetic effect of activating the mineralocorticoid receptor may be modulated by several genetic receptor variants (van Dijk et al. 2017). With regard to the biological evaluation of patients using the clinically available screening tests for cortisol, we recently reported significantly higher 24-hr UFC levels in patients with cCSC,

albeit within the normal reference range, with preservation of normal diurnal rhythmicity (van Haalen et al. 2018b). In the light of clinical cortisol testing with HCC as a measure for long-term cortisol exposure, the current analysis does not show increased HCC in patients with cCSC. We propose that either the HCC technique is not sensitive enough to detect minor and perhaps short-term elevations in cortisol concentrations within a normal range, keeping in mind that a wide individual variation in normal cortisol levels and glucocorticoid sensitivity. Altered glucocorticoid sensitivity due to glucocorticoid receptor gene polymorphisms has been shown to modify manifestations of several diseases (Boyle et al. 2008; Spijker & van Rossum 2012; Szappanos et al. 2009; Zotter et al. 2017). Or perhaps these minor increases in cortisol concentrations on a tissue level leading to cCSC specific alterations in choroid and retina are not reflected by increased cortisol concentrations in hair. On the other hand, based on our findings, one could also postulate that the long-term exposure to cortisol is not increased in cCSC. Perhaps a short peak or a prolonged temporary elevation in cortisol levels is sufficient to induce pathological alterations in the choroid and/or retina and may have anticipated the current chronic status. We cannot rule out that accidentally non-reported exogenous corticosteroid use may have lowered the HCC in the control group. However, since this was extensively interrogated, we believe the potential effect of non-reported corticosteroids to be limited. An alternative explanation for the absence of increased HCC in patients with cCSC is that the relationship between cortisol and cCSC is not as straightforward as suggested so far.

Our study also has limitations. The cross-sectional character does not allow drawing conclusions on any (absence of a) causal relationship. In controls, the proximal 3 cm of each hair sample was cut into 1 cm segments, and an average of the 3 HCC values was used for the current analysis. Since our patient population consisted mainly of men with most of them having short hair, HCC were only measured in the proximal 1 cm of hair. However, since Noppe et al. (2015) described that the HCC decline gradually from proximal to more distal hair

segments, this would imply higher HCC in controls when only the most proximal cm of hair had been used, resulting in an even smaller difference between female patients with cCSC and controls. Last, with our choice to stratify the study groups for analysis, potential residual confounding was introduced. Yet, because stratification on only gender (i.e. two strata) was applied, we consider the effect of this stratification negligible.

In conclusion, HCC as a clinical measure for long-term cortisol exposure in patients with cCSC are not elevated when compared to population-based controls. In addition, no difference in HCC was found between different cCSC disease stages. Therefore, the results of this study argue against the use of HCC in monitoring cCSC disease activity. Further research unravelling the role of cortisol and the stress axis in the pathophysiology of cCSC is required.

References

- Barnes PJ (2006): Corticosteroid effects on cell signalling. *Eur Respir J* **27**: 413–426.
- Boyle B, Koranyi K, Patocs A, Liko I, Szappanos A, Bertalan R, Racz K & Balazs C (2008): Polymorphisms of the glucocorticoid receptor gene in Graves ophthalmopathy. *Br J Ophthalmol* **92**: 131–134.
- Breukink MB, Dingemans AJ, den Hollander AI, et al. (2017): Chronic central serous chorioretinopathy: long-term follow-up and vision-related quality of life. *Clin Ophthalmol* **11**: 39–46.
- Caccavale A, Romanazzi F, Imparato M, Negri A, Morano A & Ferentini F (2011): Central serous chorioretinopathy: a pathogenetic model. *Clin Ophthalmol* **5**: 239–243.
- Carvalho-Recchia CA, Yannuzzi LA, Negrao S, Spaide RF, Freund KB, Rodriguez-Coleman H, Lenharo M & Iida T (2002): Corticosteroids and central serous chorioretinopathy. *Ophthalmology* **109**: 1834–1837.
- Daruich A, Matet A, Dirani A, Bousquet E, Zhao M, Farman N, Jaisser F & Behar-Cohen F (2015): Central serous chorioretinopathy: recent findings and new pathophysiology hypothesis. *Prog Retin Eye Res* **48**: 82–118.
- van Dijk EH, Dijkman G, Biermasz NR, van Haalen FM, Pereira AM & Boon CJ (2016): Chronic central serous chorioretinopathy as a presenting symptom of Cushing syndrome. *Eur J Ophthalmol* **26**: 442–448.
- van Dijk EH, Schellevis RL, van Bergen MG, et al. (2017): Association of a Haplotype in the NR3C2 Gene, Encoding the Mineralocorticoid Receptor, With Chronic Central Serous Chorioretinopathy. *JAMA Ophthalmol* **135**: 446–451.
- Gao W, Kirschbaum C, Grass J & Stalder T (2016): LC-MS based analysis of endogenous steroid hormones in human hair. *J Steroid Biochem Mol Biol* **162**: 92–99.
- Gemenetzi M, De Salvo G & Lotery AJ (2010): Central serous chorioretinopathy: an update on pathogenesis and treatment. *Eye (Lond)* **24**: 1743–1756.
- Gill GN (1990): The adrenal gland. In: West JB (ed.). *Best and Taylor's physiological basis of medical practice*, 12 ed., Baltimore: Williams and Wilkins.
- van Haalen FM, van Dijk EHC, Andela CD, Dijkman G, Biermasz NR, Pereira AM & Boon CJF (2018a): Maladaptive personality traits, psychological morbidity and coping strategies in chronic central serous chorioretinopathy. *Acta Ophthalmol* **97**: e572–e579.
- van Haalen FM, van Dijk EHC, Dekkers OM, Bizino MB, Dijkman G, Biermasz NR, Boon CJF & Pereira AM (2018b): Cushing's Syndrome and Hypothalamic-Pituitary-Adrenal Axis Hyperactivity in Chronic Central Serous Chorioretinopathy. *Front Endocrinol (Lausanne)* **9**: 39.
- Hodes A, Lodish MB, Tirosh A, et al. (2017): Hair cortisol in the evaluation of Cushing syndrome. *Endocrine* **56**: 164–174.
- Lenk J, Spoerl E, Stalder T, Schmiedgen S, Herber R, Pillunat LE & Raiskup F (2017): Increased hair cortisol concentrations in patients with progressive keratoconus. *J Refract Surg* **33**: 383–388.
- Lenk J, Sandner D, Schindler L, Pillunat LE & Matthe E (2018): Hair cortisol concentration in patients with active central serous chorioretinopathy is elevated - a pilot study. *Acta Ophthalmol* **97**: e568–e571.
- Liew G, Quin G, Gillies M & Fraser-Bell S (2013): Central serous chorioretinopathy: a review of epidemiology and pathophysiology. *Clin Experiment Ophthalmol* **41**: 201–214.
- Loo RH, Scott IU, Flynn HW Jr, Gass JD, Murray TG, Lewis ML, Rosenfeld PJ & Smiddy WE (2002): Factors associated with reduced visual acuity during long-term follow-up of patients with idiopathic central serous chorioretinopathy. *Retina* **22**: 19–24.
- Manenschijn L, Koper JW, van den Akker EL, de Heide LJ, Geerdink EA, de Jong FH, Feelders RA & van Rossum EF (2012): A novel tool in the diagnosis and follow-up of (cyclic) Cushing's syndrome: measurement of long-term cortisol in scalp hair. *J Clin Endocrinol Metab* **97**: E1836–E1843.
- Nicholson B, Noble J, Forooghian F & Meyerle C (2013): Central serous chorioretinopathy: update on pathophysiology and treatment. *Surv Ophthalmol* **58**: 103–126.
- Noppe G, de Rijke YB, Dorst K, van den Akker EL & van Rossum EF (2015): LC-MS/MS-based method for long-term steroid profiling in human scalp hair. *Clin Endocrinol (Oxf)* **83**: 162–166.

- van Ockenburg SL, Schenk HM, van der Veen A, van Rossum EF, Kema IP & Rosmalen JG (2016): The relationship between 63 days of 24-h urinary free cortisol and hair cortisol levels in 10 healthy individuals. *Psychoneuroendocrinology* **73**: 142–147.
- Prunte C & Flammer J (1996): Choroidal capillary and venous congestion in central serous chorioretinopathy. *Am J Ophthalmol* **121**: 26–34.
- Russell E, Kirschbaum C, Laudenslager ML, Stalder T, de Rijke Y, van Rossum EF, Van Uum S & Koren G (2015): Toward standardization of hair cortisol measurement: results of the first international interlaboratory round robin. *Ther Drug Monit* **37**: 71–75.
- Scholten S, Smidt N, Swertz MA, et al. (2015): Cohort profile: lifeLines, a three-generation cohort study and biobank. *Int J Epidemiol* **44**: 1172–1180.
- Spijker AT & van Rossum EF (2012): Glucocorticoid sensitivity in mood disorders. *Neuroendocrinology* **95**: 179–186.
- Szappanos A, Patocs A, Toke J, et al. (2009): BclI polymorphism of the glucocorticoid receptor gene is associated with decreased bone mineral density in patients with endogenous hypercortisolism. *Clin Endocrinol (Oxf)* **71**: 636–643.
- Wang M, Munch IC, Hasler PW, Prunte C & Larsen M (2008): Central serous chorioretinopathy. *Acta Ophthalmol* **86**: 126–145.
- Wester VL & van Rossum EF (2015): Clinical applications of cortisol measurements in hair. *Eur J Endocrinol* **173**: M1–M10.
- Wester VL, Staufenbiel SM, Veldhorst MA et al. (2014): Long-term cortisol levels measured in scalp hair of obese patients. *Obesity (Silver Spring)* **22**: 1956–1958.
- Wester VL, Noppe G, Savas M, van den Akker ELT, de Rijke YB & van Rossum EFC (2017a): Hair analysis reveals subtle HPA axis suppression associated with use of local corticosteroids: the Lifelines cohort study. *Psychoneuroendocrinology* **80**: 1–6.
- Wester VL, Reincke M, Koper JW, et al. (2017b): Scalp hair cortisol for diagnosis of Cushing's syndrome. *Eur J Endocrinol* **176**: 695–703.
- Yannuzzi LA (2010): Central serous chorioretinopathy: a personal perspective. *Am J Ophthalmol* **149**: 361–363.
- Zhao M, Celerier I, Bousquet E, et al. (2012): Mineralocorticoid receptor is involved in rat and human ocular chorioretinopathy. *J Clin Invest* **122**: 2672–2679.
- Zotter Z, Nagy Z, Patocs A, Csuka D, Veszeli N, Kohalmi KV & Farkas H (2017): Glucocorticoid receptor gene polymorphisms in hereditary angioedema with C1-inhibitor deficiency. *Orphanet J Rare Dis* **12**: 5.

Received on March 19th, 2019.
Accepted on September 14th, 2019.

Correspondence:
Femke M. van Haalen
Leiden University Medical Center
Albinusdreef 2
2333 ZA Leiden, the Netherlands

Tel: +31 71 5297974
Fax: +31 71 52668686
Email: f.m.van_haalen@lumc.nl

The authors would like to thank I.C.M. Pelsma and M.B. Bizino for their help conducting this research.

This research was supported by the following foundations: c, BlindenPenning and Landelijke Stichting voor Blinden en Slechtzienden, which contributed through UitZicht, as well as Rotterdamse Stichting Blindenbelangen, Stichting Blindenhulp, ZonMw VENI Grant (CB) and Gisela Thier Fellowship of Leiden University (CB). ER is supported by a VIDI grant from the Netherlands Organization of Scientific Research ZonMW. The Lifelines Biobank initiative has been made possible by subsidy from the Dutch Ministry of Health, Welfare and Sport, the Dutch Ministry of Economic Affairs, the University Medical Center Groningen (UMCG the Netherlands), University Groningen and the Northern Provinces of the Netherlands. The funding organizations had no role in the design or conduct of this research. They provided unrestricted grants.

All authors listed have made substantial, direct and intellectual contribution to the work and approved it for publication. FH, ED and MS collected the data. FH wrote the paper and designed the figures. AP, CB, NB, OD, ER, MS, JB and GD have made substantial contributions to the concept and design of the work and interpretation of data. All evaluated the paper.