



Universiteit
Leiden
The Netherlands

The management of neuroendocrine tumors of the lung in MEN1: results from the Dutch MEN1 study group

Broek, M.F.M. van den; Laat, J.M. de; Leeuwaarde, R.S. van; Ven, A.C. van de; Herder, W.W. de; Dekkers, O.M.; ... ; Valk, G.D.

Citation

Broek, M. F. M. van den, Laat, J. M. de, Leeuwaarde, R. S. van, Ven, A. C. van de, Herder, W. W. de, Dekkers, O. M., ... Valk, G. D. (2021). The management of neuroendocrine tumors of the lung in MEN1: results from the Dutch MEN1 study group. *Journal Of Clinical Endocrinology And Metabolism*, 106(2), E1014-E1027. doi:10.1210/clinem/dgaa800

Version: Accepted Manuscript

License: [Leiden University Non-exclusive license](#)

Downloaded from: <https://hdl.handle.net/1887/3237889>

Note: To cite this publication please use the final published version (if applicable).

The management of neuroendocrine tumors of the lung in MEN1: results from the Dutch MEN1 Study Group

Medard F.M. van den Broek¹, Joanne M. de Laat^{1,2}, Rachel S. van Leeuwaarde¹, Annenienke C. van de Ven³, Wouter W. de Herder⁴, Olaf M. Dekkers⁵, Madeleine L. Drent⁶, Michiel N. Kerstens⁷, Peter H. Bisschop⁸, Bas Havekes⁹, Wenzel M. Hackeng¹⁰, Lodewijk A.A. Brosens¹⁰, Menno R. Vriens¹¹, Wieneke A. Buikhuisen¹², Gerlof D. Valk¹

¹Department of Endocrine Oncology, University Medical Center Utrecht, Utrecht, The Netherlands

²Department of Internal Medicine, University Medical Center Utrecht, Utrecht, The Netherlands

³Department of Endocrinology, Radboud University Medical Center, Nijmegen, The Netherlands

⁴Department of Internal Medicine, Erasmus Medical Center, Rotterdam, The Netherlands

⁵Departments of Endocrinology and Metabolism and Clinical Epidemiology, Leiden University Medical Center, Leiden, The Netherlands

⁶Department of Internal Medicine, Section of Endocrinology, Amsterdam UMC, location VU University Medical Center, Amsterdam, The Netherlands

⁷Department of Endocrinology, University of Groningen, Groningen, The Netherlands

⁸Department of Endocrinology and Metabolism, Amsterdam UMC, location Academic Medical Center, Amsterdam, The Netherlands

⁹Department of Internal Medicine, Division of Endocrinology, Maastricht University Medical Center, Maastricht, The Netherlands

¹⁰Department of Pathology, University Medical Center Utrecht, Utrecht, The Netherlands

¹¹Department of Endocrine Surgical Oncology, University Medical Center Utrecht, Utrecht, The Netherlands

¹²Department of Thoracic Oncology, The Netherlands Cancer Institute, Amsterdam, The Netherlands

Corresponding author: Gerlof D. Valk, g.d.valk@umcutrecht.nl

Reprint requests: Gerlof D. Valk, Huispostnummer Q.05.4.300, Postbus 85500, 3508 GA Utrecht, the Netherlands. Email g.d.valk@umcutrecht.nl

Funding statement: This research did not receive any specific grant or fellowship.

Disclosure statement: The authors have nothing to disclose.

Accepted Manuscript

Abstract

INTRODUCTION: Multiple Endocrine Neoplasia type 1 (MEN1)-related neuroendocrine tumors (NETs) of the lung are mostly indolent with a good prognosis. Nevertheless, cases of aggressive lung NET do occur, and therefore the management of individual patients is challenging.

AIM: To assess tumor growth and survival of patients with MEN1-related lung NETs at long-term follow-up.

METHODS: The population based Dutch MEN1 Study Group (DMSG) database (n = 446) was used to identify lung NETs by histopathological and radiological examinations. Tumor diameter was assessed. Linear mixed models and the Kaplan-Meier method were used for analyzing tumor growth and survival. Molecular analyses were performed on a lung NET showing particularly aggressive behavior.

RESULTS: In 102 patients (22.9% of the total MEN1 cohort), 164 lesions suspect of lung NETs were identified and followed for a median of 6.6 years. Tumor diameter increased 6.0% per year. The overall 15-yr survival was 78.0% (95% confidence interval (CI): 64.6% - 94.2%) without lung NET-related death. No prognostic factors for tumor growth or survival could be identified. A somatic c.3127A>G (p.Met1043Val) *PIK3CA* driver mutation was found in a case of rapid growing lung NET after six years of indolent disease, presumably explaining the sudden change in course.

CONCLUSION: MEN1-related lung NETs are slow-growing and have a good prognosis. No accurate risk factors for tumor growth could be identified. Lung NET screening should therefore be based on well-informed shared decision-making, balancing between the low absolute risk of an aggressive tumor in individuals and the potential harms of frequent thoracic imaging.

Keywords: Multiple Endocrine Neoplasia type 1; lung NET; tumor growth; survival; surveillance

Introduction

Multiple Endocrine Neoplasia type 1 (MEN1) is a rare autosomal dominant disorder caused by loss-of-function of the *MEN1* gene, a tumor suppressor gene encoding the protein menin.¹ Patients with MEN1 are predisposed to the development of various endocrine tumors at a young age, with primary hyperparathyroidism due to parathyroid adenomas, neuroendocrine tumors (NETs) of the pancreas and duodenum, and pituitary adenomas being the most common, so called major, manifestations. MEN1 patients are also at risk of adrenal tumors, lung NETs, thymic NETs, gastric NETs and. Non-endocrine tumors such as angiofibromas, lipomas, leiomyomas, meningiomas and probably breast cancer are also recognized as manifestations of the syndrome.²⁻⁵

Lung NETs are reported in 4.7% to 31.3% of MEN1 patients, depending on whether the diagnosis was histopathologically proven or based on a combination of histopathological and radiological examinations, respectively.⁶⁻¹⁰ Clinical practice guidelines advise (bi)annual screening for lung and thymic NET by thoracic computed tomography (CT) scan or magnetic resonance imaging (MRI) scan, although the frequency of imaging is debated.^{11,12}

Outcomes of previous studies suggest that MEN1-related lung NETs are associated with a relatively indolent course and a good prognosis. Growth analysis by our group showed a 17% tumor diameter growth per year (doubling time 4.5 years) with a median patient follow-up of 3.3 years. Tumor doubling time appeared to be shorter in males compared with females (2.5 vs 5.5 years).⁷ Similar results were reported from other MEN1 cohorts, further confirming a benign natural course of disease.^{8,9}

However, despite the indolent course of lung NETs in growth analyses, aggressive and fatal cases of lung NET do occur. Aggressive lung tumors, including large cell neuroendocrine carcinomas (LCNEC) and small cell neuroendocrine carcinomas (SCLC) with lethal consequences were described in seven MEN1 patients in a recent French study of the Groupe d'étude des Tumeurs Endocrines (GTE). However, given the large cohort-size of 1023 MEN1 patients, the long-term follow-up of median 48.7 years, high frequency of smokers and lack of molecular analyses, a causal relationship with MEN1 syndrome was unclear.¹⁰

The aggressive tumor behavior in some patients raises questions whether lung NETs truly remain indolent over the course of longer follow-up, and which factors associate with aggressive tumor

biology. In this respect, of potential interest are additional somatic mutations that can drive accelerated tumor growth and smoking status, because high-grade NETs were more frequently diagnosed among smokers in the above-mentioned French GTE study.

The aims of this study were to assess growth patterns and survival of MEN1-related lung NETs during longer term follow-up and to identify risk factors for tumor growth and survival. Moreover, we tried to elucidate the unexpected aggressive course of a lung NET in an individual patient with sudden accelerated growth and aggressive biological behavior at the molecular level.

Methods

Study design and patient selection

Patients were selected from the Dutch national MEN1 database of the DutchMEN1 Study Group (DMSG). This longitudinal database – which includes > 90% of the Dutch MEN1 population – includes all MEN1 patients \geq 16 years of age at the end of 2017 under treatment at one of the Dutch university medical centers (UMCs) between 1990 and 2017. MEN1 diagnosis was established following current international guidelines.¹¹ Using a predefined protocol, clinical and demographic data were collected from 1990 to 2017 by standardized medical record review. Detailed information on the DMSG database methods have been described previously.¹³ The study protocol was approved by the medical ethical committees of all UMCs.

As previously described, patients with lung NETs or lung lesions suspect of lung NETs were identified based upon histopathological and radiological findings.⁷ All pulmonary lesions on CT or MRI scan were reviewed to select potential lung NETs. Nodules were suspected of being a lung NET based on the report from a senior radiologist and confirmation in follow-up scans. In case of doubt, individual cases were discussed (MB, JL, GV). Potential lung metastases from other NETs were excluded on histological and/or radiological grounds. Contralateral lung NETs and ipsilateral recurrence of lung NETs after surgery were considered separate lung NETs for the growth analysis.

Outcome

The primary outcomes were the growth rate of lung NETs (measured in % increase of largest tumor diameter) and all-cause mortality. The potential influence of gender, smoking status, age at lung NET diagnosis and baseline tumor size on growth rate and survival was evaluated. Previously reported genotype-phenotype associations in other cohorts were also assessed: genotype was dichotomized

according to the type of mutation (missense vs nonsense/frameshift), interacting domain (JunD, CHES1) and a combination of exon and type of mutation (nonsense and frameshift mutations in exons 2,9,10).^{14–17} Furthermore, we studied the effect of tumor classification and stage – based on the Classification of Malignant Tumours (TNM) and World Health Organization (WHO) 4th edition 2015 – and the effect of lung surgery on survival.^{18,19} Histopathological tumor characteristics (size, mitotic index, lymph node status), type of surgery and follow-up status of histopathologically proven lung NETs were reported.

Statistical analysis

Tumor growth was studied using multilevel linear mixed-models analysis, accounting for clustering of observations within distinctive lung tumors (e.g. left and right-sided tumor) within patients. Follow-up time (years) started at time of lung NET diagnosis. Due to violation of model assumptions (i.e. abnormal distribution of residuals), logarithmic transformed lung NET diameter was used as dependent variable. Because current management recommendations advice surgical resection of lung NETs ≥ 20 mm upon discovery, tumors with baseline size ≥ 20 mm in diameter were excluded from growth analysis.²⁰ Possible effect modification was assessed for gender, genotype, smoking status, age at lung NET diagnosis and baseline tumor size.

Survival analysis was performed using Kaplan-Meier plots. The time from diagnosis of lung NET until death, lost to follow-up or the end of follow-up was included for analysis. The effect of gender, genotype, smoking status, baseline tumor size, surgery, WHO classification and lymph node involvement on survival was determined with log-rank tests.

Continuous variables are presented as mean value and standard deviation (SD) or median and interquartile range (IQR) when appropriate. Categorical variables are described as percentages. Comparisons between groups were performed using the Chi-square test for categorical variables and Student's *t* test (normal distribution) or Mann-Whitney *U* test (not normal distribution) for continuous data. Statistical significance was set at $P < 0.05$.

Investigations of the tumor showing accelerated growth

One patient with an accelerated tumor growth and aggressive tumor behavior is described in more detail. Several genetic analyses were performed: next generation sequencing (NGS) was performed using Ion Ampliseq (Ion Torrent) with a custom-made panel used for analysis of lung tumors (genes specified in the Supplementary Material).²¹ Whole genome sequencing (WGS) on fresh-frozen tissue was performed at the Hartwig Medical Foundation according to all international standards (reference genome version GRCh37).²² Copy number variations (CNV) analysis was based on single nucleotide polymorphism (SNP) data using the Infinium CytoSNP-850K BeadChip version 1.2 array and DNA methylation data generated by the Illumina MethylationEPIC array platform, which was analyzed with R package "Conumee".²³ By using a purity ploidy estimator on the WGS data, the copy number profile of the tumor was assessed in more detail.²⁴ Additionally, RNA was isolated and processed to investigate possible receptor tyrosine kinase mesenchymal-epithelial transition factor (*cMET*) exon 14 skipping. The possibility of a translocation in the *REarranged Translocation* proto-oncogene (*RET* gene) was explored using fluorescence *in situ* hybridization (FISH). Furthermore, the presence of alternative lengthening of telomeres was studied by FISH, and loss of alpha-thalassemia/mental retardation syndrome X-linked protein (ATRX) and death domain-associated protein (DAXX) expression was immunohistochemically determined as previously described.²⁵ Likewise, menin immunohistochemistry was performed using recombinant anti-menin antibody GeneTex EPR3986.

Results

Longitudinal cohort study

A total of 446 patients (247 female, 55.4%) were included in the DMSG database by the end of 2017. The median age at MEN1 diagnosis was 37 years (range 4 - 82 years). The diagnosis of MEN1 was confirmed by a pathogenic *MEN1* mutation in 355 cases (79.6%) and 38 patients (8.5%) were obligate carrier of the familial occurring pathogenic *MEN1* mutation because they had at least one major MEN1-associated tumor in combination with a first degree relative with confirmed *MEN1* mutation. A total of 53 patients (11.9%) were diagnosed on clinical grounds (two out of the three major MEN1-associated tumors). In 51 of those patients, genetic analysis showed no pathogenic *MEN1* mutation (11.4%). A *CDKN1B* mutation was found in three of those patients. In the two remaining patients diagnosed on clinical grounds, no genetic analysis was performed.

Periodic screening for lung NETs by means of interval thoracic CT scan was performed in 352 patients (78.9%). Patients who underwent CT examination did not differ from the rest of the MEN1 cohort in terms of gender, smoking status and genotype. Pulmonary nodules were detected in 177 patients (50.3% of patients who were under periodic screening). A lung NET was excluded in 75 patients based on pathology results (n = 5), radiological evidence of metastatic origin of the lesion (n = 15), radiological evidence of another (benign) origin of the lesion (n = 19) or lack of confirmation on follow-up imaging (n = 36). See Figure 1 for the full flowchart. A total of 164 lesions suspect of lung NET in 102 patients (22.9% of the entire cohort) were therefore included in the analysis.

Histopathological and clinical characteristics

Lung NETs were diagnosed based on the combination of radiological and histopathological findings in 29 patients (6.5% of the entire cohort, 28.4% of patients included in the analysis) and highly suspected of lung NET solely on radiological evidence in 73 patients (71.6% of patients included in the analysis). Lung NETs were diagnosed at a median age of 43 years (IQR 38 – 57 years). Patients with lung NETs were more frequently female (n = 61, 59.8%), reflecting the overall gender distribution within the cohort. There was no significant difference in smoking status (29.0% vs 37.3%, respectively) or genotype between patients with lung NETs and the other MEN1 patients. The prevalence of lesions suspect of lung NET was comparable between patients with a confirmed pathogenic *MEN1* mutation (25.4%) and familial cases who were obligate carrier (23.7%). In contrast, a lesion suspect of lung NET was found in only three out of 53 (5.7%) clinically diagnosed MEN1 patients (two out of three major MEN1-associated tumors) without *MEN1* mutation. In this patient group, one lesion was found in one out of three patients with a *CDKNB1* mutation, one lesion in one out of 48 (4.8%) patients in whom genetic analysis showed neither a *MEN1* nor a *CDKN1B* mutation, and one lesion in one of the two patients in whom genetic analysis was not performed.

Median follow-up time from lung NET diagnosis until end of follow-up (death, lost to follow-up or end of study) was 6.6 years (IQR 3.4 – 9.1 years, range: 0.5 – 38.0 years). The clinical and histopathological characteristics of all patients with pathological diagnosis of lung NET are shown in Table 1. Tumor size was < 15 mm without accelerating growth in only four patients who underwent surgery. Histopathological examination showed a typical carcinoid in 20 patients and an atypical carcinoid in eight patients. The mitotic index was > 5 in only two cases. In addition, there was one

case with high-grade neuroendocrine neoplasm (patient 20), which was difficult to classify as either atypical carcinoid or LCNEC (see further).

A total of 50 patients were diagnosed with one (lesion suspect of) lung NET, 43 patients with two, eight patients with three and one patient with four (lesions suspect of) lung NETs, respectively. The baseline tumor size at diagnosis – defined as the largest nodule diameter at the first abnormal CT scan – was < 10 mm in 125 lesions and \geq 10 mm in 27 lesions. The tumor size was not described in twelve lung NET lesions. A total of 75 lesions were identified in the left lung, compared with 89 located in the right lung.

Growth analysis

Nineteen patients were excluded from growth analysis due to lack of sequential data. Additionally, five lung lesions were excluded because of a baseline tumor size \geq 20 mm. Three tumors \geq 20 mm were surgically removed. Pathology reports confirmed a lung NET in all cases. The two remaining tumors were not removed due to synchronic metastatic disease ($n = 1$) and apparent shrinkage in a partial cystic tumor, withholding immediate surgery ($n = 1$). Recurrence after surgery has occurred in one patient. Two patients with a baseline tumor of \geq 20mm had a concurrent smaller (< 20 mm) lesion suspect of lung NET that was included in the analysis. Therefore, a total of 114 lesions suspect of lung NET in 80 patients were included in tumor growth analysis. The median baseline tumor diameter was 5 mm (IQR: 3.0 mm – 6.3 mm, range 1 mm – 17 mm).

The increase of tumor diameter was 6.0% per year, equivalent to a doubling time of 11.8 years. The individual tumor growth is illustrated in Figure 2. Genotype, gender, smoking status, the age at diagnosis of lung NET and baseline tumor size did not significantly affect tumor growth (Table 2). Operated lung NETs were associated with a significantly higher growth rate than other lesions ($P < 0.0005$).

Survival analysis (see Figure 3)

Twelve patients diagnosed with one or multiple lesions suspect of lung NET died during follow-up (11.8%), their cause of death was not related with the lung NET. The overall 15-year survival after diagnosis of lung NET was 78.0% (95% confidence interval (CI): 64.6% - 94.2%) (overall 10-yr survival was 87.8% (95% CI: 80.1% – 96.3%). The survival of operated patients was not significantly

different from non-operated patients ($P = 0.18$). Moreover, gender, smoking status, genotype, baseline tumor size, tumor classification and lymph node involvement did not significantly influence survival (data not shown).

Description of the case with an exceptional tumor course

A 31-yr old male MEN1 patient (patient 20) was initially diagnosed with lung NET based on thoracic imaging, showing three small intrapulmonary nodules (5 mm) suspicious for NETs. The first six years of follow-up, the nodules showed a gradual growth over the years up to a tumor diameter of 11 mm (corresponding with a doubling time of 5.1 years). However, one nodule located in the left upper lobe started to expand rapidly from 11 to 16 mm within 12 months with new irregular tumor margins. Functional imaging (Gallium-68 DOTATATE) showed no somatostatin receptor uptake by the tumor, but a number of mediastinal lymph nodes (station 2L, 5, 6) showed pathological uptake. Lobectomy with lymph node dissection followed soon after. Histological examination revealed a high-grade neuroendocrine neoplasm, which was difficult to classify as either atypical carcinoid or LCNEC. There was extensive vaso-invasive growth, an intralobular satellite lesion and tumor positive mediastinal and hilar lymph nodes. The tumor was resected with free margins. An endobronchial ultrasound (EBUS) performed postoperatively showed six tumor positive lymph nodes in mediastinal stations 2L and 4L. Therefore, the patient received adjuvant radiotherapy (60 Gy in 30 sessions). Follow-up CT thorax and liver showed no local recurrence for nine months post-surgery. After 12 months, new extensive liver metastases were found, which were histopathologically confirmed showing an atypical carcinoid with a Ki67 of 15%.

To further elucidate whether this high-grade neuroendocrine neoplasm should be classified as either atypical carcinoid or LCNEC, extensive analyses were performed on the resected lung NET tissue. Histological analysis showed a tumor with a nested growth pattern composed of rather monotonous cells with round to oval nuclei and clumped chromatin (see Supplemental Material, Figure S1A).²¹ Mitotic figures were frequently seen (>10 per HPF) and the Ki67 labelling index was 75%. By immunohistochemistry, the tumor was strongly positive for chromogranin A, synaptophysin and transcription termination factor 1 (TTF1) and was negative for somatostatin receptor type 2a (SSTR2a). P53 immunohistochemistry revealed a wild-type expression pattern. There was no loss or

ATRX or DAXX. Menin immunohistochemistry (see Supplemental Material, Figure S1B) showed loss of expression in the tumor cells.²¹

At initial assessment, NGS did not reveal any mutations. In addition, RT-PCR did not show *cMET* exon 14 skipping. FISH did not reveal a translocation of the RET gene or alternative lengthening of telomeres. SNP array was performed to further investigate somatic second hit inactivation of *MEN1* and to confirm immunohistochemical menin loss, but this did not reveal loss of the *MEN1* locus. Finally, whole genome sequencing was performed which indeed revealed a somatic inactivating c.333dupT (p.Val112fs) *MEN1* mutation of unknown clinical relevance, suggesting that this mutation – additional to the known germline frameshift c.249_252del (p.Ile85fs) mutation of the patient – was responsible for the loss of a functional *MEN1* gene in the tumor. Based on histological, immunohistochemical and molecular findings, in particular the somatic second hit inactivation of the *MEN1* gene, and lack of mutations associated with LCNEC, it was concluded that this tumor was best classified as a high-grade atypical carcinoid related to the *MEN1* syndrome.

Interestingly, WGS also showed a likely pathogenic c.3127A>G (p.Met1043Val) mutation in the phosphatidylinositol-4,5-bisphosphate 3-kinase catalytic subunit alpha (*PIK3CA*) gene, associated with the PI3K-AKT-mTOR pathway. In retrospect, this mutation was also found in the NGS output with a allele frequency <1%. Further analysis of the WGS data showed that the c.333dupT (p.Val112fs) *MEN1* mutation was unlikely to have a subclonal origin, whereas the c.3127A>G (p.Met1043Val) *PIK3CA* mutation was probably subclonal (see Supplementary Material, Figure S2).²¹ The variation in allele frequencies of the *PIK3CA* mutation between different the tumor samples supports this conclusion. Although it was not possible to indisputably determine the order of events, it seems plausible to assume that the *PIK3CA* mutation occurred after the somatic *MEN1* mutation, leading to accelerating tumor growth.

Discussion

In the present analyses with a longer follow-up compared with most previous studies, the indolent behavior of *MEN1*-related lung NETs is confirmed. Approximately one in five *MEN1* patients (22.9%) were diagnosed with lesions highly suspect of lung NET(s). The high overall 15-yr survival and absence of lung NET-related mortality in the present study emphasizes the relatively benign characteristics of *MEN1*-related lung NETs. Overall, tumor growth was even lower than previously reported (6.0% per year in the current study vs 17.0% per year in our previous study). The lung

lesions seemed to remain stable over longer periods of time and growth even slowed down in some lesions, explaining the differences in outcomes of the present study when compared with our earlier results in partly the same patient cohort.⁷ Further investigations of the case with a remarkable sudden growth and aggressive tumor biology revealed a somatic *PIK3CA* driver mutation, which probably led to subclonal expansion and could explain the sudden deviant course of disease.

Comparison with literature

The prevalence of histopathologically proven lung NETs in our cohort (6.5%) is comparable to earlier findings in our (4.9%) and other cohorts (4.7 – 6.6%)^{6,8-10}. The higher prevalence of lesions radiologically suspect of lung NET in this study (22.9%) compared with the results from our previous study (13.3%) can be explained by the larger proportion of patients under regular thoracic surveillance. Similar frequencies of lung nodules found on CT scans have been described in German and Tasman cohorts (29.3% and 26.0%, respectively).^{9,26} The extremely low prevalence of lung NETs in the subgroup of patients without *MEN1* or *CDKN1B* mutation (2.1%) illustrates the differences in phenotype and clinical course between mutation-positive and mutation-negative patients, as described previously.²⁷

Growth analysis showed an overall indolent course (tumor doubling time \pm 12 years). Most lesions suspect of lung NET did not demonstrate significant progression and growth even decreased in some lesions at long-term follow-up. Through this mechanism, the longer follow-up time in this study could explain the lower overall growth rate compared with our earlier findings in 2014. Unfortunately, molecular mechanisms regulating the growth of lung NETs have not yet been revealed. Furthermore, operated lung NETs seemed to grow significantly faster than non-operated lung NETs in this study. Obviously, these results should be interpreted with caution because larger tumor size and growth rate often are indication for surgery. This indication bias could explain the different growth rates between these two groups rather than a difference in the type of pathology. Moreover, the fact that the mitotic index was low in most of the fast-growing and/or larger lesions necessitating surgery underlines the benign course of *MEN1*-related lung NETs in general. In contrast to our previous results, we were unable to confirm gender-related differences in tumor growth in the current study. Further research in other cohorts is needed to determine the true role of gender in growth of lung NETs.

Other studies on growth rate of pulmonary nodules in MEN1 patients showed conflicting results. In a study of 75 MEN1 patients by Bartsch *et al.* pulmonary nodules showed (slight) progression in only four MEN1 patients (18% of patients with pulmonary nodules). None grew larger than 10 mm (median follow-up 67 months).⁹ In contrast, results from the Tasman cohort including 50 MEN1 patients suggested a much more aggressive course of pulmonary nodules by demonstrating tumor progression in 54% of patients with lung nodules. However, in this study, tumors were identified using ¹⁸F-FDG PET/CT-scans, and tumor growth was mainly seen in FDG-avid lesions. Moreover, pulmonary metastases from other malignancies were not excluded. The more aggressive growth could therefore be a reflection of the use of different selection criteria.²⁶ Moreover, as the Tasman MEN1 population all share a common found mutation ((NM_130799.2:c.446-3 C > G heterozygous), the differences in genetic background could also have contributed to the dissimilar course of disease between the two cohorts.

The excellent prognosis of lung NETs found in our study is comparable to findings in other cohorts.^{6,8-10} In the largest cohort of histopathologically proven lung NETs to date (n = 51), overall survival was also not significantly decreased in patients with a lung NET. However, mainly poorly differentiated and aggressive lung tumors were the cause of death in seven patients. The presence of atypical carcinoid and lymph node involvement tended to be associated with higher mortality in the GTE cohort, while operated patients lived significantly longer. Furthermore, synchronous metastases were associated with shorter survival.¹⁰ We could not reproduce these associations in our cohort, which might be explained by differences in cohort setting (population based or not), cohort size, lung NET definition and/or selection criteria for surgery.

Extensive molecular analysis of the only high-grade neuroendocrine tumor in this cohort revealed that somatic mutation of *PIK3CA* may have caused aggressive course of the lung NET in patient 20. *PIK3CA* encodes the catalytic subunit of phosphatidylinositol 3-kinase (*PI3K*), an intracellular central mediator of cell survival signals. *PIK3CA* mutations are associated with numerous cancer types and is most frequently found in endometrial (24-46%), breast (20-32%) and bladder cancer (20-27%).²⁸ *PIK3CA* mutations are also described in squamous lung cancers (5-10%), in which they possibly lead to resistance to anti-epidermal growth factor receptor (EGFR) therapy.²⁹ To our knowledge, the frequency and impact of *PIK3CA* mutations in lung NETs has not been described to date.

Strengths

Because patients were selected from the national MEN1 database including > 90% of the Dutch MEN1 population, it is safe to assume that our study results are generalizable to the entire MEN1 population, at least in the Netherlands. Furthermore, the standardized longitudinal data collection reduced the risk of information bias. Thirdly, the additional follow-up time and larger cohort size enabled us to study the natural course of MEN1-related lung NETs more accurately compared with our earlier study and previous studies in other MEN1 cohorts. Moreover, the reliability of the results has been further increased by the larger proportion of patients undergoing regular thoracic imaging (58.2% in our previous report vs 78.9% in our current cohort).

Limitations

However, some limitations must be kept in mind when interpreting these results. First of all, the retrospective design of this study could have affected growth analyses. These analyses were dependent on data from imaging studies performed during routine patient care. Although imaging protocols and radiology reports for lung NETs have not been standardized for this clinical study, all participating UMCs have a team dedicated to NETs and employed dedicated thoracic radiologists. Most patients had all their follow-up scans in the same center, thereby reducing variation. Moreover, to avoid overestimation of accuracy of the outcomes, we took the aspect of longitudinal observations clustered within patients into account in the mixed models analysis.

This study included cases radiologically suspect of lung NET without pathological confirmation. This may have introduced a risk of overestimating the prevalence of lung NET by including lesions that were not truly lung NET, because the interpretation of abnormalities on imaging studies is partly subjective. Combining the interpretation of a senior radiologist, the high number of follow-up scans (including functional imaging studies) and any biopsy results largely mitigated these risks.

One might argue that the lesions found on the CT scans are diffuse idiopathic pulmonary neuroendocrine cell hyperplasia (DIPNECH). However, about half of the patients with DIPNECH have complaints of cough and dyspnea, often combined with signs of inflammation, bronchial obstruction and mosaic attenuation on radiological imaging.^{30,31} These entities were not seen in our patient cohort. Furthermore, to our knowledge, the combination of DIPNECH and MEN1 is limited to only one

patient in literature to date.³⁰ Based on these considerations, we are confident that it is very unlikely that a diagnosis of DIPNECH has been missed.

Tumor growth was expressed as the change in the largest diameter of the lesions. It is important to realize that such lesions are in fact three-dimensional objects, with an estimated volume of: $\frac{4}{3} * \pi * (\text{radius})^3$ in case of spherical shaped lesions. Meaning that doubling of the largest diameter of a spherical lesions is associated with a proportional eightfold increase in the volume of the lesion. The increasing availability of volumetric analysis in radiology allows for better estimating the true tumor volume change over time – and thereby biological behavior – of lung nodules in the future.

Despite the increasing use of nuclear imaging in MEN1 patients, its exact role in the surveillance and follow-up is yet to be determined.^{32–35} Although lung NETs are sporadically mentioned in some studies on nuclear imaging in MEN1 patients, none has focused on its diagnostic value in lung lesions in MEN1 patients specifically. Unfortunately, the setting and retrospective nature of our study prevented us to investigate these matters.

Clinical implications

Results from this study confirm the benign nature of MEN1-related lung NETs, reflected by low tumor growth, excellent survival and lack of lung NET-related mortality. At long-term follow-up, tumor growth remained limited over time. From this perspective, these findings suggest justification of less frequent thoracic screening than currently advised (every 1 – 2 years).¹¹ This seems to be especially true for patients with a clinically diagnosed MEN1 patients without a pathogenic *MEN1* mutation, given the very low prevalence of lung NET in this group. The results in the subgroup of clinically diagnosed MEN1 patients are in accordance with the recent evidence that clinically diagnosed MEN1 patients rarely develop a third MEN1-related manifestation.^{27,36} However, as illustrated by one high-grade neuroendocrine tumor (atypical carcinoid), periodic screening remains essential to detect unanticipated accelerated tumor growth in time. Unfortunately, there are still no accurate clinical predictors for growth. A lower thoracic screening frequency appears to be safe at the group level, but might result in too late recognition of aggressively behaving tumors in some individual cases. Nevertheless, the number needed to screen for timely identification of individual aggressive cases is high. Therefore, a personalized screening program should be discussed with individual patients,

balancing between the absolute risk individual patients are willing to take and the intensity of screening and exposure to ionizing radiation.

Additionally, although uncommon in MEN1 patients, thymus NET generally show a very aggressive course of disease and must be considered when discussing thoracic imaging in MEN1 patients.⁷ In our cohort, a pathologically proven thymus NET was found in 14 MEN1 patients (3.1%). Thoracic imaging led to the diagnosis in all but one, illustrating the possible additional yield of thoracic surveillance. This must be kept in mind when reviewing the frequency of thoracic imaging with MEN1 patients.

Surgical resection is considered the first treatment of choice in MEN1-related lung NETs.¹¹ Tumor size and location have been suggested to be important factors when timing surgery.²⁰ The low growth rate and lack of beneficial effect of surgery on prognosis in this study support a watch-and-wait policy for small lung NETs. However, in case of accelerated tumor growth during follow-up, surgery should be performed without delay.

Conclusion

Overall, MEN1-related lung NETs are slow-growing and have an excellent prognosis. However, unanticipated accelerated tumor growth does occur sporadically. Because no accurate risk factors for tumor growth can be described, periodic screening programs should be based on well-informed decision-making with the individual patient, balancing between the low absolute risk of an aggressive tumor in individuals and the potential harms of frequent thoracic imaging.

Data availability

Restrictions apply to some or all the availability of data generated or analyzed during this study to preserve patient confidentiality or because they were used under license. The corresponding author will on request detail the restrictions and any conditions under which access to some data may be provided.

Accepted Manuscript

References

1. Chandrasekharappa SC, Guru SC, Manickam P, et al. Positional cloning of the gene for multiple endocrine neoplasia-type 1. *Science (80-)*. 1997;276(5311):404-406. doi:10.1126/science.276.5311.404
2. Pieterman CRC, Vriens MR, Dreijerink KMA, et al. Care for patients with multiple endocrine neoplasia type 1: The current evidence base. *Fam Cancer*. 2011;10(1):157-171. doi:10.1007/s10689-010-9398-6 LK
3. Romei C, Pardi E, Cetani F, Elisei R. Genetic and clinical features of multiple endocrine neoplasia types 1 and 2. *J Oncol*. 2012;2012:705036. doi:10.1155/2012/705036
4. Dreijerink KMA, Goudet P, Burgess JR, Valk GD. Breast-cancer predisposition in multiple endocrine neoplasia type 1. *N Engl J Med*. 2014;371(6):583-584. doi:10.1056/NEJMc1406028
5. van Leeuwen RS, de Laat JM, Pieterman CRC, Dreijerink K, Vriens MR, Valk GD. The future: medical advances in MEN1 therapeutic approaches and management strategies. *Endocr Relat Cancer*. 2017;24(10):T179-T193. doi:10.1530/ERC-17-0225
6. Sachithanandan N, Harle RA, Burgess JR. Bronchopulmonary carcinoid in multiple endocrine neoplasia type 1. *Cancer*. 2005;103(3):509-515. doi:10.1002/cncr.20825
7. De Laat JM, Pieterman CR, Van Den Broek MF, et al. Natural course and survival of neuroendocrine tumors of thymus and lung in MEN1 patients. *J Clin Endocrinol Metab*. 2014;99(9):3325-3333. doi:10.1210/jc.2014-1560
8. Singh Ospina N, Thompson GB, C. Nichols F, D. Cassivi S, Young WF. Thymic and Bronchial Carcinoid Tumors in Multiple Endocrine Neoplasia Type 1: The Mayo Clinic Experience from 1977 to 2013. *Horm Cancer*. 2015;6(5-6):247-253. doi:10.1007/s12672-015-0228-z
9. Bartsch DK, Albers MB, Lopez CL, et al. Bronchopulmonary Neuroendocrine Neoplasms and Their Precursor Lesions in Multiple Endocrine Neoplasia Type 1. *Neuroendocrinology*. 2016;103(3-4):240-247. doi:10.1159/000435921
10. Lecomte P, Binquet C, Le Bras M, et al. Histologically Proven Bronchial Neuroendocrine Tumors in MEN1: A GTE 51-Case Cohort Study. *World J Surg*. 2018;42(1):143-152. doi:10.1007/s00268-017-4135-z
11. Thakker R V, Newey PJ, Walls G V, et al. Clinical practice guidelines for multiple endocrine neoplasia type 1 (MEN1). *J Clin Endocrinol Metab*. 2012;97(9):2990-3011.

- doi:10.1210/jc.2012-1230
12. Singh Ospina N, Maraka S, Montori V, Thompson GB, Young WF. When and how should patients with multiple endocrine neoplasia type 1 be screened for thymic and bronchial carcinoid tumours? *Clin Endocrinol (Oxf)*. 2016;84(1):13-16. doi:10.1111/cen.12972
 13. van Beek D-J, van Leeuwen RS, Pieterman CRC, et al. 'Quality in, quality out', a stepwise approach to evidence-based medicine for rare diseases promoted by multiple endocrine neoplasia type 1. *Endocr Connect*. 2018;7(11):R260-R274. doi:10.1530/ec-18-0359
 14. Bartsch DK, Langer P, Wild A, et al. Pancreaticoduodenal endocrine tumors in multiple endocrine neoplasia type 1: Surgery or surveillance? *Surgery*. 2000;128(6):958-966. doi:10.1067/msy.2000.109727
 15. Thevenon J, Bourredjem A, Faivre L, et al. Higher risk of death among men1 patients with mutations in the jund interacting domain: A groupe d'étude des tumeurs endocrines (GTE) cohort study. *Hum Mol Genet*. 2013;22(10):1940-1948. doi:10.1093/hmg/ddt039
 16. Bartsch DK, Slater EP, Albers M, et al. Higher risk of aggressive pancreatic neuroendocrine tumors in MEN1 patients with men1 mutations affecting the CHES1 interacting MENIN domain. *J Clin Endocrinol Metab*. 2014;99(11):E2387-E2391. doi:10.1210/jc.2013-4432
 17. Pieterman CRC, De Laat JM, Twisk JWR, et al. Long-term natural course of small nonfunctional pancreatic neuroendocrine tumors in MEN1-results from the Dutch MEN1 study group. *J Clin Endocrinol Metab*. 2017;102(10):3795-3805. doi:10.1210/jc.2017-00372
 18. Goldstraw P, Chansky K, Crowley J, et al. The IASLC lung cancer staging project: Proposals for revision of the TNM stage groupings in the forthcoming (eighth) edition of the TNM Classification for lung cancer. *J Thorac Oncol*. 2016;11(1):39-51. doi:10.1016/j.jtho.2015.09.009
 19. Beasley M, Brambilla E, Chirieac L, et al. Carcinoid tumor. In: Travis W, Brambilla E, Burke A, Marx A, Nicholson A, eds. *WHO Classification of Tumours of the Lung, Pleura, Thymus and Heart*. 4th ed. IARC Press; 2015:73-77.
 20. Sadowski SM, Cadiot G, Dansin E, Goudet P, Triponez F. The future: surgical advances in MEN1 therapeutic approaches and management strategies. *Endocr Relat Cancer*. 2017;24(10):T243-T260. doi:10.1530/ERC-17-0285
 21. van den Broek M, de Laat J, van Leeuwen R, et al. Supplementary material of "The

- management of neuroendocrine tumors of the lung in MEN1: results from the Dutch MEN1 Study Group." *Dataverse NL Repos 2020*.:https://doi.org/10.34894/PX4ECW.
doi:https://doi.org/10.34894/PX4ECW
22. Hartwig Medical Foundation. Accessed April 28, 2020.
<https://www.hartwigmedicalfoundation.nl/en/>
 23. Hovestadt V, Zapatka M. conumee: Enhanced copy-number variation analysis using Illumina DNA methylation arrays. R package version 1.9.0.
[Http://bioconductor.org/packages/conumee/](http://bioconductor.org/packages/conumee/).
 24. Hartwig Medical Foundation. PURPLE (purity ploidy estimator). Accessed April 28, 2020.
<https://github.com/hartwigmedical/hmftools/tree/master/purity-ploidy-estimator#10-somatic-enrichment>
 25. Hackeng WM, Schelhaas W, Morsink FHM, et al. Alternative Lengthening of Telomeres and Differential Expression of Endocrine Transcription Factors Distinguish Metastatic and Non-metastatic Insulinomas. *Endocr Pathol.* 2020;31(2):108-118. doi:10.1007/s12022-020-09611-8
 26. So A, Pointon O, Hodgson R, Burgess J. An assessment of 18F-FDG PET/CT for thoracic screening and risk stratification of pulmonary nodules in multiple endocrine neoplasia type 1. *Clin Endocrinol (Oxf).* 2018;88(5):683-691. doi:10.1111/cen.13573
 27. de Laat JM, van der Luijt RB, Pieterman CRC, et al. MEN1 redefined, a clinical comparison of mutation-positive and mutation-negative patients. *BMC Med.* 2016;14(1):1-9.
doi:10.1186/s12916-016-0708-1
 28. Arafeh R, Samuels Y. PIK3CA in cancer: The past 30 years. *Semin Cancer Biol.* 2019;59(1):36-49. doi:10.1016/j.semcancer.2019.02.002
 29. Sequist L V., Waltman BA, Dias-Santagata D, et al. Genotypic and histological evolution of lung cancers acquiring resistance to EGFR inhibitors. *Sci Transl Med.* 2011;3(75):75ra26-75ra26. doi:10.1126/scitranslmed.3002003
 30. Davies SJ, Gosney JR, Hansell DM, et al. Diffuse idiopathic pulmonary neuroendocrine cell hyperplasia: An under-recognised spectrum of disease. *Thorax.* 2007;62(3):248-252.
doi:10.1136/thx.2006.063065
 31. Koliakos E, Thomopoulos T, Abbassi Z, Duc C, Christodoulou M. Diffuse idiopathic pulmonary neuroendocrine cell hyperplasia: A case report and review of the literature. *Am J Case Rep.*

- 2017;18:975-979. doi:10.12659/AJCR.904468
32. Froeling V, Elgeti F, Maurer MH, et al. Impact of Ga-68 DOTATOC PET/CT on the diagnosis and treatment of patients with multiple endocrine neoplasia. *Ann Nucl Med*. 2012;26(9):738-743. doi:10.1007/s12149-012-0634-z
33. Sadowski SM, Millo C, Cottle-Delisle C, et al. Results of 68Gallium-DOTATATE PET/CT Scanning in Patients with Multiple Endocrine Neoplasia Type 1. *J Am Coll Surg*. 2015;221(2):509-517. doi:10.1016/j.jamcollsurg.2015.04.005
34. Lastoria S, Marciello F, Faggiano A, et al. Role of 68Ga-DOTATATE PET/CT in patients with multiple endocrine neoplasia type 1 (MEN1). *Endocrine*. 2016;52(3):488-494. doi:10.1007/s12020-015-0702-y
35. Albers MB, Librizzi D, Lopez CL, et al. Limited Value of Ga-68-DOTATOC-PET-CT in Routine Screening of Patients with Multiple Endocrine Neoplasia Type 1. *World J Surg*. 2017;41(6):1521-1527. doi:10.1007/s00268-017-3907-9
36. Pieterman CRC, Hyde SM, Wu S-Y, et al. Understanding the clinical course of genotype-negative MEN1 patients can inform management strategies. *Surg (United States)*. 2020;Jul 20:S0039-6060(20)30292-0. doi:10.1016/j.surg.2020.04.067

Accepted Manuscript

Figure 1. Flowchart

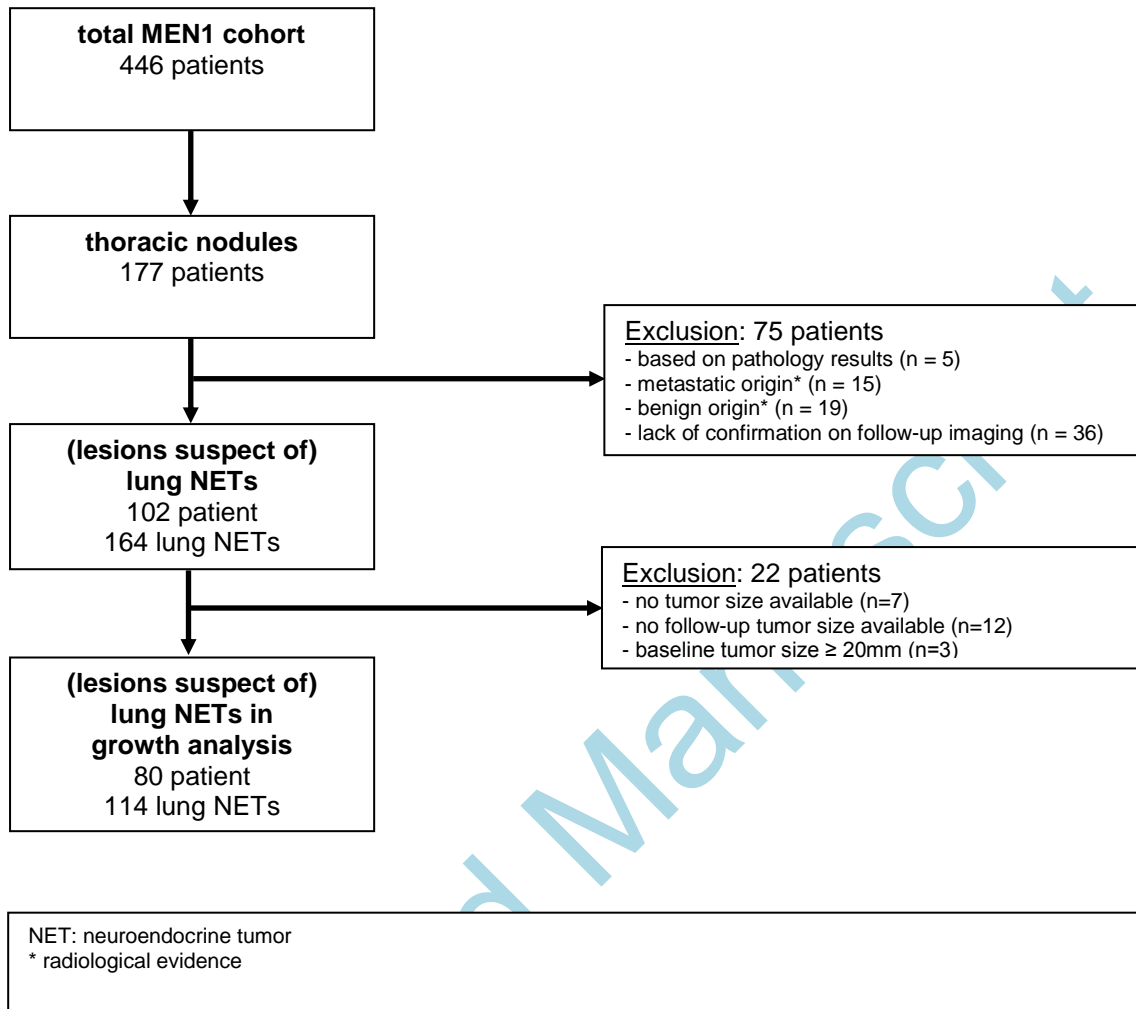

Table 1. Clinical, genetic and histopathological characteristics of patients with pathological diagnosis of lung NET

Patient	Sex	Genetic mutation	Smoking	Age at diagnosis (yr)	Type of surgery	Lymphadenectomy (positive/total number of lymph nodes)	Tumor size on PA (mm)	Mitotic index (per 10 hpf)	WHO classification	TNM classification	Length of follow-up (yr)	Follow-up status
1	F	Frameshift exon 2: c.249_252del (p.Ile85fs)	FS	44	Wedge resection lower left lobe	N	7	1	Typical carcinoid	pT1cN0M0	9.2	nodule ≥10mm IL
2	M	Frameshift exon 10: c.1561dup (p.Arg521fs)	FS	62	Wedge resection lower left lobe	Y (0/ND)	23	0	Typical carcinoid	pT1N0cM0	13.2	no lung lesions
3	F	Frameshift exon 10: c.1430dupG (p.Glu478fs)	NS	42	Wedge resection upper left lobe	N	5	ND	Typical carcinoid	pT1c(m)N0M0	14.0	nodule <10 mm IL, nodule ≥10mm CL ^d
4	F	Frameshift exon 2: c.249_252del (p.Ile85fs)	NS	42	Wedge resection upper left lobe	N	14	0	Typical carcinoid	pT1N0M0	8.8	nodules <10mm IL and CL
5	M	Deletion exon 1 to 3: c.-110-?_669+?del(p.?)	CS	45	Lobectomy upper right lobe	Y (0/11)	18	1	Typical carcinoid	pT1N0cM0	5.5	nodules ≥10mm IL and CL Died ^e
6	M	Frameshift exon 10: c.1561dup (p.Arg521fs)	FS	62	Lobectomy left upper lobe	Y (0/11)	30	<1	Typical carcinoid	pT1N0cM0	5.0	no lung lesions Died ^f
7	M	Frameshift exon 10: c.1561dup (p.Arg521fs)	CS	38	Wedge resection right middle lobe	N	7	<2	Typical carcinoid	pT1cN0M0	5.6	no lung lesions ^g Died ^g
8	F	Missense exon 4: c.683T→C (p.Leu228Pro)	NS	54	Lobectomy upper right lobe	Y (1/>6)	15	5	Atypical carcinoid	pT1N1cM0	23.3	nodule <10 mm CL
9	M	Nonsense exon 6: c.819T→G (p.Y273X) or c.819T→A(p.Tyr273X)	NS	41	Wedge resection in upper and lower left lobe	N	ND	<5	Atypical carcinoid	pT1cN0pM1	12.8	nodule <10mm CL
10	F	Frameshift exon 3: c.653_660del (p.Ala218fs)	FS	24	Segmentectomy lower left lobe	N	13	ND	Typical carcinoid	pT1cN0M0	36.2	nodules ≥10mm CL ⁱ
11	F	Nonsense exon 8: c.1074C→G (p.Tyr358X)	NS	23	Bilobectomy of middle and lower right lobes	Y (0/6)	25	2	Atypical carcinoid	pT1N0cM0	11.3	no lung lesions
12	M	In-frame deletion exon 2: c.358_360del	ND	37	Lobectomy middle right	ND	ND	ND	Typical carcinoid	ND	36.2	nodule <10mm IL,

		(p.Lys120del) ^a			lobe							nodule ≥10mm CL Died ^h
13	F	Splice mutation intron 4: c.799-9G→A(p.?)	NS	38	Lobectomy upper left lobe	Y (1/3)	20	ND	Typical carcinoid	pT1N1cM0	8.2	nodules <10mm IL and CL
14	F	Nonsense exon 2: c.377G→A (p.Trp126X)	FS	54	Lobectomy upper right lobe	Y (0/2)	12	<2	Typical carcinoid	pT1N0cM0	7.3	nodule <10mm IL
15	F	Nonsense exon 10: c.1594C→T (p.Arg532X)	NS	41	Lobectomy middle right lobe	N	10	0	Typical carcinoid	pT1cN0M0	10.7	nodules <10mm IL and CL
16	F	In-frame deletion exon 2: c.358_360del (p.Lys120del)	FS	44	Segmentectomy lower left lobe	Y (0/3)	35	2	Atypical carcinoid	pT2N0cM0	7.5	no lung lesions
17	F	Nonsense exon 8: c.1192C>T (p.Gln398X)	NS	46	Wedge resection left upper lobe	N	10	2	Atypical carcinoid	pT1cN0M0	0.1	ND
18	M	Frameshift exon 10: c.1430dupG (p.Glu478fs)	FS	43	Wedge resection lower left lobe	N	5	1	Typical carcinoid	pT1cN0M0	6.0	no lung lesions
19	F	Frameshift exon 2: c.249_252del (p.Ile85fs)	NS	43	Wedge resection middle right lobe	Y (1/1)	6	ND	Typical carcinoid	pT1N1cM0	6.8	nodule ≥10mm IL, nodule <10mm CL
20	M	Frameshift exon 2: c.249_252del (p.Ile85fs)	FS	38	Lobectomy upper left lobe	Y (15/16)	15	10	Atypical carcinoid ^c	pT3N2cM0	0.7	Liver metastases ^k
21	M	Frameshift exon 2: c.249_252del (p.Ile85fs)	ND	66	Lobectomy upper left lobe	Y (1/6)	15	6	Atypical carcinoid	pT1N1cM0	5.8	nodules <10mm IL and CL
22	M	In-frame deletion exon 2: c.358_360del (p.Lys120del) ^a	NS	56	Lobectomy lower right lobe	Y (2/7)	37	4	Atypical carcinoid	pT4N2cM0	4.3	nodule <10mm CL
23	F	In-frame deletion exon 2: c.358_360del (p.Lys120del) ^a	NS	57	Lobectomy right middle lobe	Y (2/?)	19	ND	Typical carcinoid	pT3N2cM0	2.9	ND
24	F	Deletion whole gene: c.-110-?_1848+?del (p.?)	NS	64	Wedge resection lower left lobe	N	9	2	Atypical carcinoid	pT1cN0M0	0.8	ND
25	F	Missense exon 10: c.1489C>T (p.Pro497Ser) ^b	NS	27	Partial resection left upper lobe	ND	ND	ND	Typical carcinoid	ND	38.0	nodule <10mm IL
26	F	Frameshift exon 10: c.1561dup (p.Arg521fs)	FS	54	Lobectomy lower right lobe	Y (1/12)	12	0	Typical carcinoid	pT3N1cM0	6.0	no lung lesions
27	F	Nonsense exon 2: c.270T>G (p.Tyr90*)	NS	44	Lobectomy upper left lobe	Y (4/4)	14	<1	Typical carcinoid	pT3N2M0	2.2	nodules <10mm IL and CL

28	F	Frameshift exon 10: c.1677_1684dup8 (p.Lys562fs) ^a	NS	57	CT guided biopsy upper left lobe	ND	ND	ND	Typical carcinoid	cT1N0M0	5.0	no lung lesions ¹
29	F	In-frame deletion exon 2: c.358_360del (p.Lys120del) ^a	NS	43	Wedge resection lower left lobe	ND	10	<2	Typical carcinoid	pT1cN0M0	6.3	nodule <10 mm IL, nodule ≥10mm CL ^m

CL, contralateral lung; CS, current smoker; F, female; FS, former smoker; hpf, high-power field; IL, ipsilateral lung; (m), multiple tumors; M, male; N, no; ND, not determined; NS, never smoked; RTx, radiotherapy; Y, yes; yr, year.

Patients 1 - 16 have already been reported in our earlier study on neuroendocrine tumors of thymus and lung (De Laat JM, Pieterman CR, Van Den Broek MF, et al. Natural course and survival of neuroendocrine tumors of thymus and lung in MEN1 patients. *J Clin Endocrinol Metab.* 2014;99(9):3325-3333)

a: based on genetic analysis of family members

b: variant of uncertain significance

c: high-grade tumor difficult to classify as either atypical carcinoid or LCNEC. Based on histological, immunohistochemical and molecular findings, it was concluded that this tumor was best classified as a high-grade atypical carcinoid (see results section).

d: the contralateral nodule was removed by a lobectomy of the middle right lobe. Histopathological examination revealed a typical carcinoid (diameter 34mm) with a mitotic index <1 and ipsilateral positive hilar lymph nodes (TNM classification: pT2N1Mx).

e-h: cause of death: e: adenocarcinoma of unknown origin; f: prostate carcinoma; g: metastatic thymic NET; h: complicated surgery (not MEN1-related)

i: patient received additional radiotherapy (unknown dose)

j: the contralateral nodules were removed by a lobectomy of the middle right lobe and segment resection of the right upper lobe. Histopathological examination showed a typical carcinoid (largest lesion: diameter 14mm) with a mitotic index <1 (TNM classification: pT1N0M1). Follow-up imaging afterwards revealed a nodule <10mm in the right lung.

k: patient received additional radiotherapy (60 Gy). After 12 months, new liver metastases were found which were histopathologically proven showing an atypical carcinoid with a Ki67 of 16%.

l: patient received radiotherapy on the lesion in the upper left lobe (55 Gy) and on another – not biopsied - lesion in the lower left lobe (60 Gy).

m: the contralateral nodule was removed by a wedge resection of the lower right lobe. Histopathological examination revealed a typical carcinoid (diameter 10mm) with a mitotic index <1. Two lymph nodes were removed without tumor localization (TNM classification: pT1N0Mx)

Figure 2. Individual growth of lesions suspect of lung NET



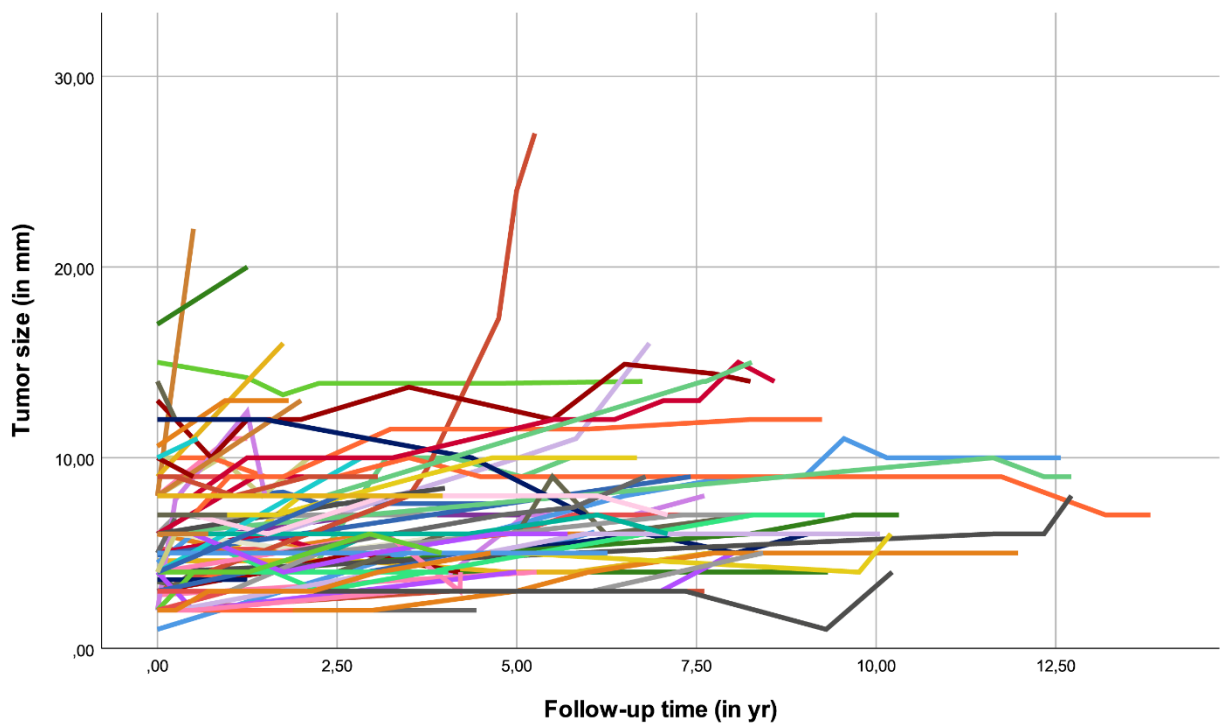

Diameter size (in mm) of lesions suspect of lung NET over time (in years).
Each color represents a lesion suspect of lung NET

Accepted Manuscript

Figure 3. 15-year lung NET survival



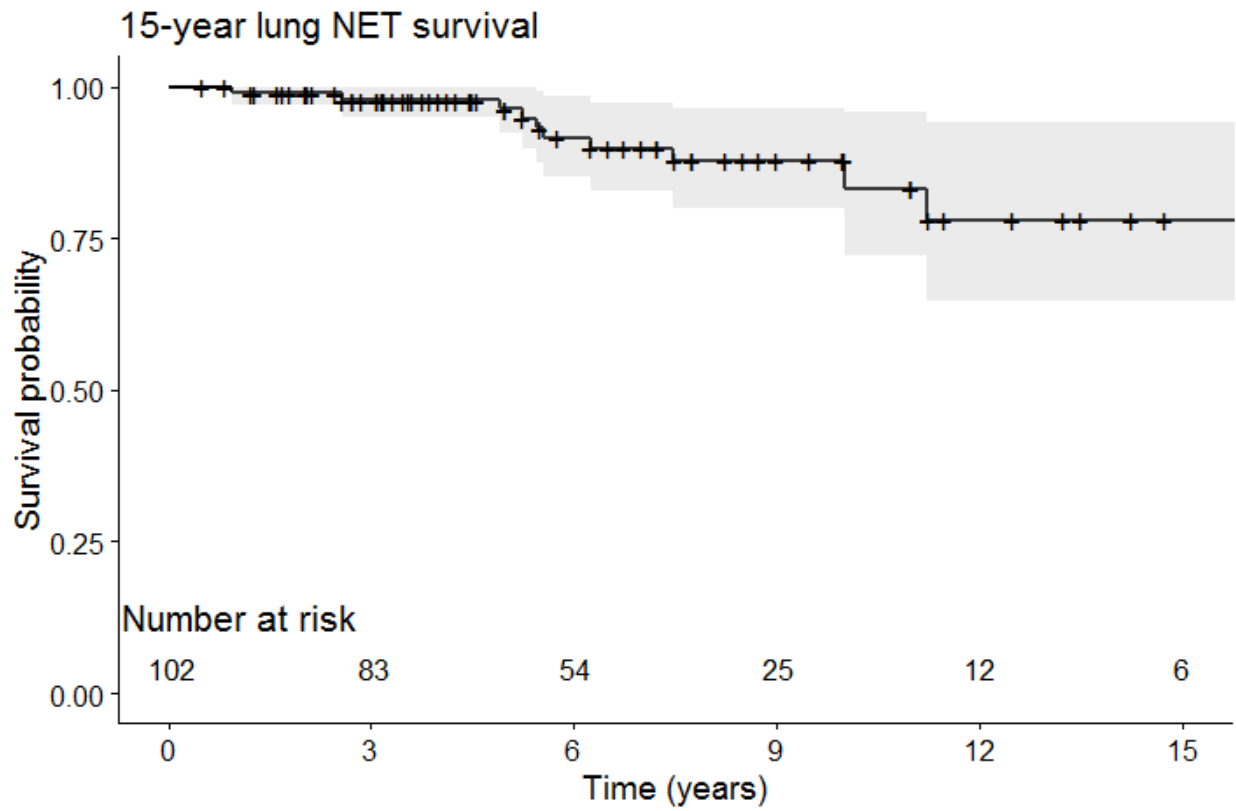

+ censored
grey area: 95% confidence interval

Accepted

Table 2. Potential determinants of tumor growth

	Tumor growth^a
	Statistical significance & regression coefficient ^a
Overall tumor growth (β, 95% CI)	1.060 (1.038 to 1.083)
Effect modifiers (P-value for interaction)	
Gender	P = 0.437
- Male $n=34$ (β , 95% CI)	1.071 (1.036 to 1.108)
- Female $n=46$ (β , 95% CI)	1.053 (0.975 to 1.138)
Age at lung NET diagnosis	P = 0.356
- Reference value for age=0	1.096 (1.019 to 1.178)
- Change per year (β , 95% CI)	0.999 (0.997 to 1.001)
Smoking status ^b	P = 0.199
- Never smoked $n=39$ (β , 95% CI)	1.065 (0.985 to 1.152)
- Former or current smoker $n=19$ (β , 95% CI)	1.036 (0.999 to 1.074)
Genotype:	P = 0.120
- Nonsense/frameshift exon 2,9,10 mutations $n=28$ (β , 95% CI)	1.036 (0.999 to 1.074)
- Other mutations ^c $n=50$ (β , 95% CI)	1.074 (0.990 to 1.164)
Genotype:	P = 0.408
- JunD interacting domain mutations ^d $n=25$ (β , 95% CI)	1.071 (1.033 to 1.109)
- Other mutations ^d $n=45$ (β , 95% CI)	1.050 (0.968 to 1.140)
Genotype:	P = 0.106
- CHES1 interacting domain mutations ^e $n=20$ (β , 95% CI)	1.031 (0.996 to 1.066)
- Other mutations ^e $n=50$ (β , 95% CI)	1.068 (0.988 to 1.156)
Genotype:	P = 0.447
- Missense mutations ^f $n=15$ (β , 95% CI)	1.054 (1.026 to 1.082)
- Nonsense/frameshift mutations ^f $n=40$ (β , 95% CI)	1.076 (0.992 to 1.167)
Baseline tumor size	P = 0.147
- Diameter < median $n=55$ (β , 95% CI)	1.057 (1.033 to 1.081)
- Diameter \geq median $n=59$ (β , 95% CI)	1.071 (1.028 to 1.116)

β stands for the regression coefficient from the linear mixed models analysis, denoting growth as change in tumor size (factor).
CI: confidence interval.

a: Tumor growth was assessed using multilevel linear mixed models analysis, accounting for clustering of observations within lung tumors within patients. Logarithmic transformed lung NET diameter was used as dependent variable, follow-up time was used as main fixed effect. Potential determinants of tumor growth were treated as additional fixed (interacting) covariates.

b: Data on smoking status were available in 58 out of 80 patients included in the growth analysis (72.5%).

c: All other mutations included. Patients without genetic analysis or with a *CDKN1B* mutation were treated as missings ($n=2$).

d: only patients with pathogenic germline nonsense, frameshift, missense mutations and in-frame deletions included. JunD interacting domain: codons 1–40, 139–242, and 323–428.

e: only patients with pathogenic germline nonsense, frameshift, missense mutations and in-frame deletions included. CHES1 interacting domain: codons 428–610.

f: only patients with pathogenic germline nonsense, frameshift, and missense mutations included.