



Universiteit
Leiden
The Netherlands

New approaches to imaging and treatment of ocular melanoma

Brouwer, N.J.

Citation

Brouwer, N. J. (2022, April 13). *New approaches to imaging and treatment of ocular melanoma*. Retrieved from <https://hdl.handle.net/1887/3283451>

Version: Publisher's Version

License: [Licence agreement concerning inclusion of doctoral thesis in the Institutional Repository of the University of Leiden](#)

Downloaded from: <https://hdl.handle.net/1887/3283451>

Note: To cite this publication please use the final published version (if applicable).



3.2

PD-L1 /PD-1 Expression and Tumor-Infiltrating Lymphocytes in Conjunctival Melanoma

Jinfeng Cao^{1,2*}, Niels J. Brouwer^{1*}, Kate E. Richards¹, Marina Marinkovic¹, Sjoerd G. van Duinen³, Daan Hurkmans¹, Els M. E. Verdegaal⁵, Ekaterina S. Jordanova^{3,4#}, Martine J. Jager^{1#}

*These authors contributed equally to this work

#These authors shared senior authorship

Oncotarget 2017; 8(33):54722–54734.

1. Department of Ophthalmology, Leiden University Medical Center, Leiden, The Netherlands
2. Department of Ophthalmology, The Second Hospital of Jilin University, Changchun, China
3. Center for Gynaecological Oncology Amsterdam (CGOA), Department of Obstetrics and Gynaecology, VU University Medical Center, Amsterdam, The Netherlands
4. Department of Pathology, Leiden University Medical Center, Leiden, The Netherlands
5. Department of Medical Oncology, Leiden University Medical Center, Leiden, The Netherlands

ABSTRACT

Conjunctival melanoma (CM) is an infrequent but potentially lethal malignancy, with limited therapeutic options for metastases. Recent inhibitors of the interaction of programmed cell death protein 1 (PD-1) and its ligand PD-L1 are associated with good clinical responses in many malignancies. To investigate the therapeutic potential of targeting the PD-1/PD-L1 axis in CM, we analyzed the expression of PD-1 and PD-L1 and the density of various types of tumor-infiltrating lymphocytes (TILs) in primary CM (n = 27), using immunofluorescence staining. Results were compared with clinical parameters and outcome. Flow cytometry was exploited to determine the PD-L1 and PD-1 protein expression in conjunctival and cutaneous melanoma cell lines. PD-L1 expression was identified on tumor cells in five (19%) primary CM and on stromal cells (mainly CD68+CD163+ M2 macrophages) in 16 (59%) cases. PD-L1 expression on tumor cells was associated with the presence of distant metastases and a worse melanoma-related survival. PD-1 expression was seen in 17 (63%) cases, all of which were T2 stage tumors. Small tumors had a higher density of TILs than large tumors. The density of TILs was not correlated with survival, tumoral/stromal PD-L1 or PD-1 expression. In vitro results showed that most CM and cutaneous melanoma cell lines do not constitutively express PD-L1. However, expression could be upregulated after interferon gamma stimulation. Our findings suggest that blocking the PD-1/PD-L1 axis should be evaluated as a treatment for CM.

INTRODUCTION

Conjunctival melanoma (CM) is a rare ocular malignancy, accounting for 5% of all ocular melanoma.¹ CM is a subtype of mucosal melanoma, which is possibly associated with ultraviolet light exposure.² The incidence in Caucasians has risen in the last few decades to 0.8/million.³ CM arises from melanocytes in the conjunctiva, often presenting as a brownish lesion on the eye. Most frequently, CM develops in primary acquired melanosis (PAM) (up to 74%), and less frequently in a nevus (7%) or de novo (19%).⁴ Treatment of primary CM generally consists of wide local excision followed by adjuvant treatment with either cryotherapy, brachytherapy, or topical chemotherapy.⁵ Radical surgical procedures like exenteration are reserved for the most advanced stages.⁵ The local recurrence rate is high, and may reach 60% in patients after 5 years, with a 5-year melanoma-related death rate of 14%.⁶ Treatment options for metastasis of conjunctival melanoma are currently limited.

Recently, immunotherapies aiming at immune checkpoint pathways, such as cytotoxic T lymphocyte antigen 4 (CTLA-4) and programmed death 1 (PD-1), have been successfully exploited in the treatment of metastases of different malignancies and have led to long-lasting clinical responses.⁷ Both CTLA-4 and PD-1 are upregulated on the surface of activated T cells and can bind to their respective ligands: CTLA-4 binds to B7 on antigen-presenting cells (APCs), and subsequently prevents the delivery of co-stimulatory signals and therefore the activation of T cells. PD-1 on T cells binds to the programmed death ligand 1 (PD-L1), a major PD-1 ligand which is present on the cell surface of tumor cells and macrophages, and functionally impairs the activated T cell, thereby preventing it from mounting an effective immune response against tumor antigens. Monoclonal antibodies that inhibit the interaction between PD-1 and PD-L1 block this inhibitory function and have led to improved survival in patients with metastases of cutaneous melanoma, colorectal cancer and non-small cell lung cancer.⁸⁻¹⁰

CM in many ways resembles cutaneous melanoma, suggesting that patients with CM metastases might also benefit from treatment with anti-PD-1/PD-L1 agents. PD-L1 expression determined by immunohistochemistry (IHC) on tumor cells is thought to be a potential biomarker predicting the sensitivity of anti-PD-1/PD-L1 treatment.¹¹⁻¹³ Whether blocking the PD-1/PD-L1 axis will be an effective therapy for CM may therefore depend on the PD-1/PD-L1 expression status of CM. To further elucidate the role of the PD-1/PD-L1 axis in CM, and its potential interrelationship with the tumor microenvironment, we studied PD-1/PD-L1 expression and the presence of tumor-infiltrating lymphocytes (TILs) in a cohort of primary CM, and compared expression and (co) localization of these factors to clinical and histological characteristics.

RESULTS

Patient characteristics

We studied primary CM from 27 patients who had been treated at the LUMC between 1996 and 2014 (Table 1). Fifteen (56%) patients were female, and 14 (52%) were over 60 years old. The epibulbar localization ($n = 20$) is comprised of limbal ($n = 16$) and bulbar conjunctiva ($n = 4$). The non-epibulbar localization ($n = 7$) includes tarsal, forniceal and caruncular conjunctiva. The clinical TNM stage was T1 in 20 (74%) and T2 in 7 (26%) cases. Two (7%) of the patients underwent surgical excision alone as primary treatment, three (11%) excision with cryotherapy, one (4%) excision and mitomycin C, 16 (59%) excision and subsequent brachytherapy, one (4%) external beam radiation, and four (15%) were treated by exenteration. The median follow-up time was 46 months (range 3–247 months). Eleven (41%) cases developed local recurrences. At the end of the follow-up period, four patients had died from CM metastases, two from unknown diseases without any signs of metastases, and 21 patients were alive.

Expression of PD-L1 /PD-1 and TILs in CM

We determined PD-L1 expression on sections of 27 CM that were co-stained with HMB45/MART-1 antibody. The combination allowed us to distinguish between PD-L1 expressing tumor cells versus non-tumor cells. The PD-L1 positive non-tumor cells were mainly comprised of macrophages, similar to what has been described previously.¹⁴

Using a cut-off value of 5%, tumoral and stromal PD-L1 membranous expression was identified in five (19%) and 16 (59%) CM sections, respectively, as illustrated in Figure 1 and Table 1. One tumor showed 30% tumoral PD-L1 expression, while the other four cases had between 5–10% of the tumor cells expressing PD-L1. Published cut-off points used to define PD-L1 positivity vary from 1% to 50%.¹³ As only one sample had sporadic PD-L1 positive tumor cells (1% to 5%) in our cohort, we decided to use 5% as cut-off point for comparisons. PD-L1 expression in stroma was seen more often in patients over 60 ($p = 0.03$), while positive PD-L1 staining in tumor areas was associated with the development of distant metastases ($p = 0.01$). Kaplan-Meier analysis and log rank testing similarly showed that PD-L1 positive staining in the tumor was associated with a worse melanoma-related survival ($p = 0.045$; Figure 4). Furthermore, to better understand the nature of PD-L1 positive cells in stroma, we stained sections from seven CM that contained PD-L1 positive stromal cells with anti-PD-L1, CD68 and CD163 antibodies. We observed that PD-L1 positive stromal cells were mainly CD68+CD163+ cells (Figure 2).

Table 1: Clinicopathological characteristics and correlation with PD-L1 and PD1 expression

Characteristic	Tumoral PDL1				Stromal PDL1				Stromal PD1			
	All cases		Negative		Positive		Negative		Positive		Negative	
	Cases (%)	Cases (%)	Cases (%)	Cases (%)	Cases (%)	Cases (%)	Cases (%)	Cases (%)	Cases (%)	Cases (%)	Cases (%)	p value
Overall	27 (100)	22 (81)	5 (19)	11 (41)	16 (59)	10 (37)	17 (63)					
Sex												
Male	12 (44)	10 (45)	2 (40)	4 (36)	8 (50)	0.70*	8 (47)	1.00*				
Female	15 (56)	12 (55)	3 (60)	7 (64)	8 (50)		9 (53)					
Age at diagnosis												
Age ≤60 year	13 (48)	12 (55)	1 (20)	8 (73)	5 (31)	0.03**	5 (50)	1.00*				
Age >60 year	14 (52)	10 (45)	4 (80)	3 (27)	11 (69)		9 (53)					
Tumor size, thickness	N=23	N=20	N=3	N=10	N=13		N=14					
Median	1.0 [0.1-16.0]	0.9 [0.2-5.0]	6.0 [0.1-16.0]	0.8 [0.2-5.0]	1.4 [0.1-16.0]	0.65 ^{sc}	1.2 [0.1-16.0]	0.56 ^{sc}				
Tumor size, LBD	N=24	N=19	N=5	N=10	N=14		N=15					
Median	9.5 [2.0-30.0]	10.0 [2.0-30.0]	6.0 [5.0-20.0]	9.5 [2.0-12.0]	10.0 [2.0-30.0]	0.44 ^{sc}	10.0 [2.0-30.0]	0.48 ^{sc}				
Location												
Epibulbar	20 (74)	17 (77)	3 (60)	9 (82)	11 (69)	0.66*	10 (59)	0.03*				
Non-epibulbar	7 (26)	5 (23)	2 (40)	2 (18)	5 (31)		7 (41)					
cTNM**												
T1	20 (74)	17 (77)	3 (60)	10 (82)	11 (69)	0.66*	10 (59)	0.03*				
T2	7 (26)	5 (23)	2 (40)	2 (18)	5 (31)		7 (41)					

Table 1. Continued

Characteristic	Tumoral PDL1				Stromal PDL1				Stromal PDI			
	All cases		Negative		Positive		Negative		Positive		Negative	
	Cases (%)	Cases (%)	Cases (%)	Cases (%)	Cases (%)	p value	Cases (%)	Cases (%)	Cases (%)	p value	Cases (%)	p value
Local recurrence												
No	16 (59)	13 (59)	3 (60)			1.00*	6 (55)	10 (63)		0.71*	8 (80)	8 (47)
Yes	11 (41)	9 (41)	2 (40)				5 (45)	6 (38)			2 (20)	9 (53)
Distant metastasis												
No	23 (85)	21 (95)	2 (40)			0.01*	11 (100)	12 (75)		0.12*	10 (100)	13 (76)
Yes	4 (15)	1 (5)	3 (60)				0 (0)	4 (25)			0 (0)	4 (24)

LBD = largest basal diameter; cTNM = clinical TNM stage, based on the first occurring conjunctival melanoma. P value calculation: * = Fischer exact test; ** = Pearson's chi-square; [‡] = Mann Whitney U test. *Italic P values are ≤ 0.05.*

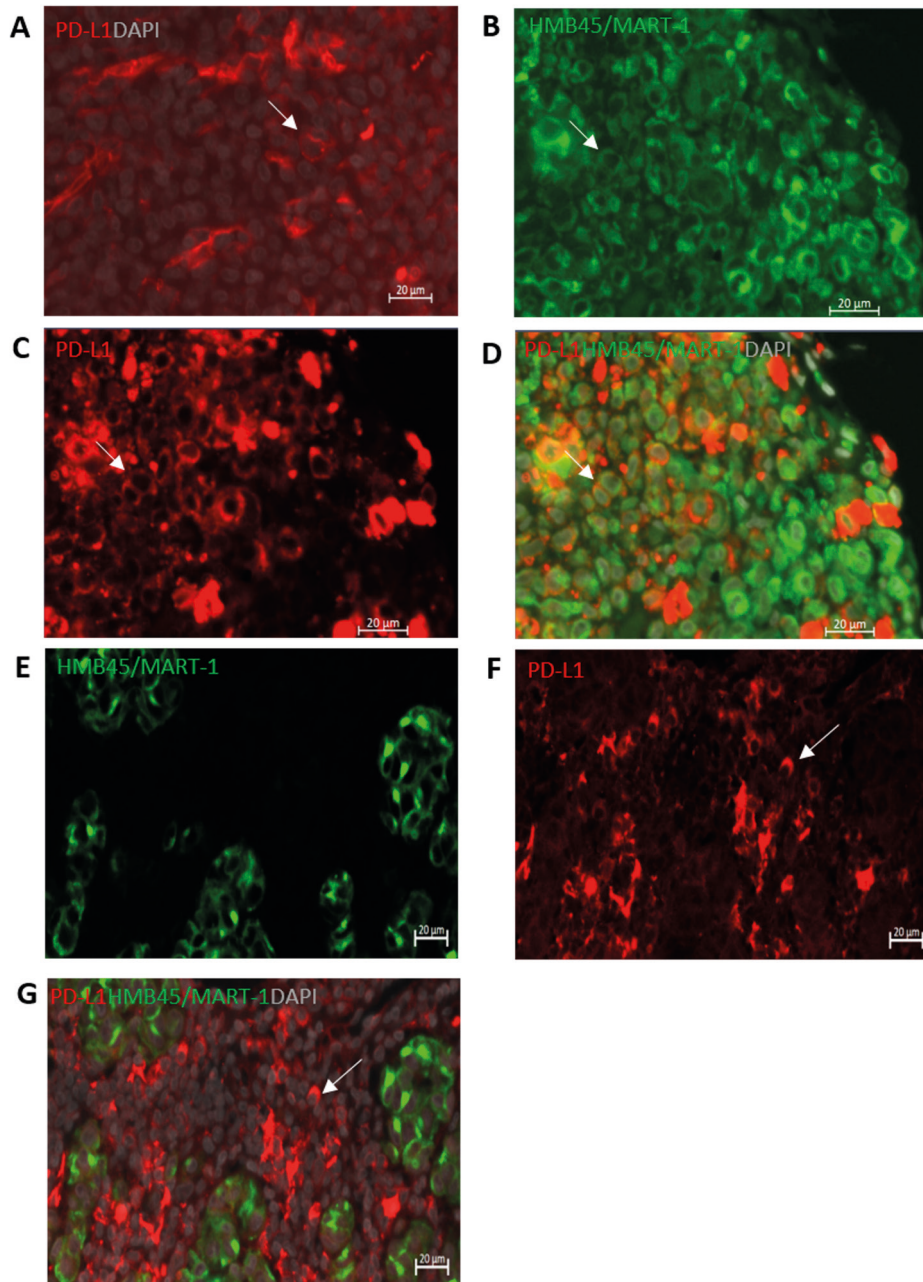

Figure 1: PD-L1 expression in primary CM as determined by IF analysis. (A) Positive membranous PD-L1 (red) staining in the positive control, human tonsil tissue. (B–D) Representative images of HMB45/MART-1 (B, green, cytoplasmic/membranous), PD-L1 (C, red, membranous) and double staining (D) with DAPI (grey), show that PD-L1 is expressed on CM cells. (E–G) PD-L1 is expressed on HMB45/Mart-1 negative stromal cells. Scale bar is 20μm. White arrows indicate the positive cells.

PD-1 expression was localized on the membrane of T cells (Figure 3), and was seen in 17 (63%) CM samples. All tumors at T2 stage were PD-1 positive ($p = 0.03$). Absence of PD-1 tended to correlate with less local recurrence ($p = 0.12$). A prior study on cutaneous melanoma showed that those melanomas often harbor intrinsically PD-1-positive tumor cell subpopulations;¹⁵ however, we did not find positive PD-1 staining on the tumor cells themselves.

In order to see whether specific types of infiltrating leukocytes contributed to PD-L1 and PD-1 expression on tumor cells, we determined the presence of different subsets of T cells and myeloid cells in the same CM, by performing immunofluorescence (IF) staining according to previously described techniques:¹⁶ we measured the numbers of CD3, CD3+CD8+, CD3+CD8-, CD3+CD8-Foxp3+ and CD3+CD8-Foxp3- T cells, and CD68 (macrophages) and CD68+CD163+ (M2 macrophages) within tumor areas of 26 primary CM sections. Figure 5 shows an example of a tumor with a high number of infiltrating lymphocytes. In general, all tumors presented a wide variety of different types of TILs (Table 2). T2 tumors showed less infiltration with CD3+CD8- and CD3+CD8-Foxp3- positive cells than non-T2 tumors ($p = 0.048$ and 0.02 , respectively, Table 2). Although the CD3+CD8-Foxp3+ regulatory T cells may function as suppressors of effector T cells, Spearman rank analysis showed significantly positive associations between the density of CD3+CD8-Foxp3+ and of CD3, CD3+CD8+, CD3+CD8- as well as of CD3+CD8-Foxp3- T cells (Supplementary table 1). The different subsets of T cells frequently co-infiltrate CM. As tumor thickness is a known prognostic risk factor for CM,¹⁷ we correlated the density of TILs with tumor thickness, and observed that thicker tumors had less CD3+CD8+ T cells ($p = 0.03$) and tumor-infiltrating M2 macrophages ($p = 0.02$; Table 3). Tumors with larger basal diameters contained fewer infiltrating CD3 ($p = 0.01$), CD3+CD8+ ($p = 0.02$), CD3+CD8- ($p = 0.01$), CD3+CD8-Foxp3- ($p = 0.02$) and CD3+CD8-Foxp3+ ($p = 0.03$) T cells within their tumor areas than tumors with smaller basal diameters (Table 3). The density of all types of TILs mentioned above was not correlated with tumoral/stromal PD-L1 expression ($p > 0.05$) or with melanoma-related survival. IF staining of CD68 and CD68+CD163+ showed that the majority of macrophages belong to the M2 phenotype, suggesting a potential tumor-favorable environment created by macrophages in CM. As high cytotoxic T lymphocyte (CTL)/regulatory T cell (Treg) and high M1 (CD68+CD163-)/M2 macrophage ratios have been found to be associated with improved survival in breast cancer and cutaneous melanoma, respectively,^{14,18} we evaluated these ratios in our study. No significant difference in survival or association with clinical parameters was observed ($p > 0.05$). However, higher CTL/Treg ratio tended to correlate with local recurrence ($p = 0.13$). Correlation coefficients are shown in Table 3 and Supplementary Table 1.

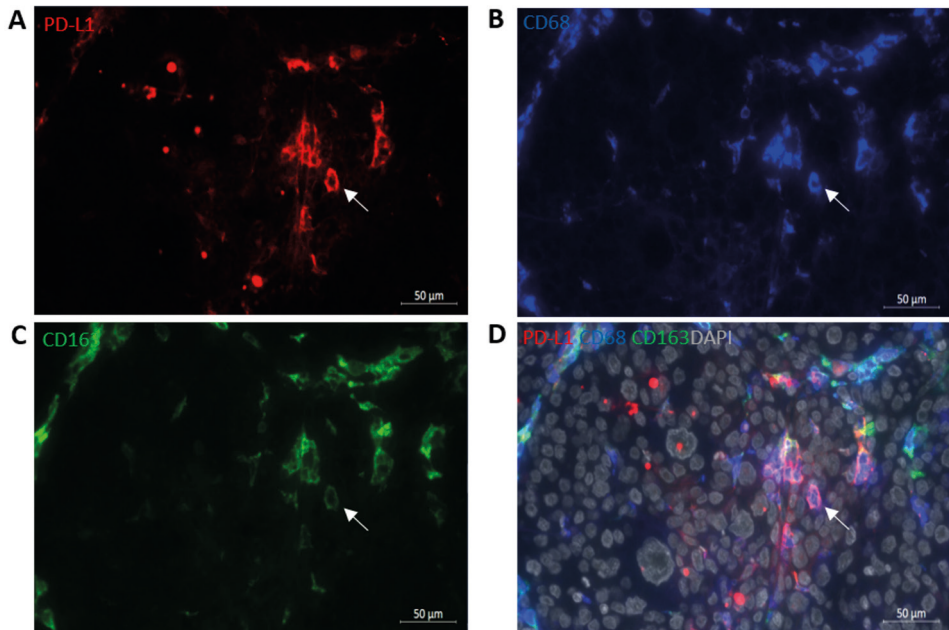

Figure 2. PD-L1 positive stromal cells are primarily CD68+CD163+ macrophages. (A) PD-L1 (red, membranous), (B) CD68 (blue, cytoplasmic/membranous), (C) CD163 (green, cytoplasm/membrane) and merged image (D) with DAPI (grey) show that PD-L1 positive stromal cells are also CD68+CD163+ positive cells. White arrow indicates the positive staining. Scale bar is 50 μm.

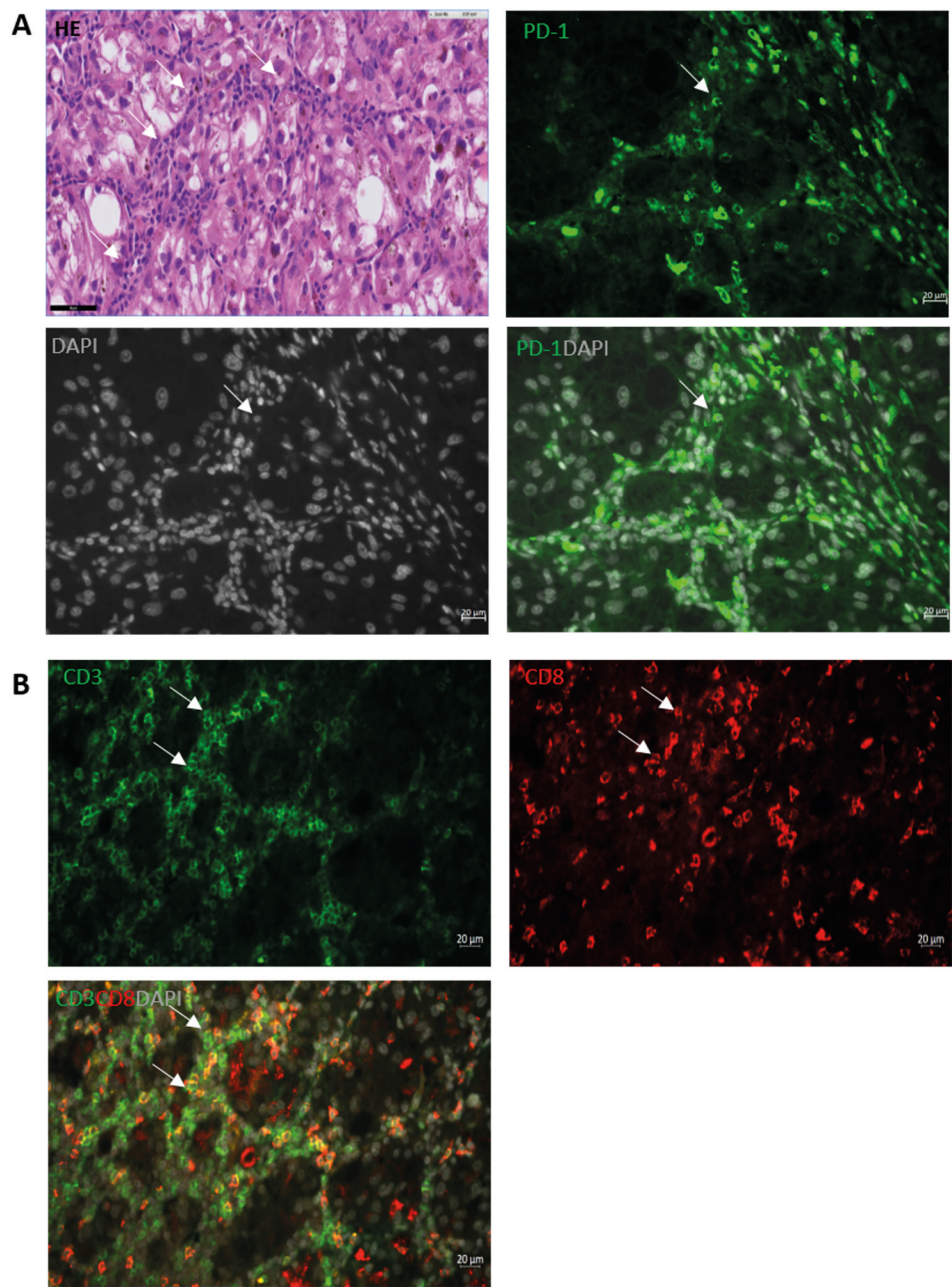

Figure 3. PD-1 expression in CM. Representative immunohistological staining shows that: (A) PD-1 (green, membrane) is expressed on stromal cells surrounding the primary tumor areas (white arrows); (B) staining of CD3 (green) and CD8 (red) demonstrates these stromal cells are T cells (white arrows). Scale bar of IF is 20 µm, and of HE is 50 µm.

Table 2. Baseline clinicopathological characteristics and correlation with tumor-infiltrating lymphocytes.

Categorical variables	Cases (%)	CD3		CD3+CD8+		CD3+CD8- Foxp3-		CD3+CD8- Foxp3+		CD68+		CD68+CD163+	
		Median [range]	P	Median [range]	P	Median [range]	P	Median [range]	P	Median [range]	P	Median [range]	P
Overall	26 (100)	151 [71-637]		68 [26-335]		70 [26-314]		44 [13-202]		59 [19-248]		39 [8-220]	
Sex													
Male	11 (42)	130 [71-637]	0.33	65 [26-335]	0.51	65 [26-302]	0.33	39 [13-202]	0.22	39 [19-248]	0.10	30 [8-220]	0.54
Female	15 (58)	159 [85-617]		80 [43-303]		83 [30-314]		53 [13-190]		63 [22-189]		41 [11-161]	
Age at diagnosis, yr													
≤60	12 (46)	137 [85-299]	0.86	66 [28-170]	0.86	73 [26-173]	0.98	48 [15-100]	1.00	40 [19-76]	0.08	29 [8-59]	0.09
>60	14 (54)	158 [71-637]		74 [26-335]		69 [30-314]		42 [13-202]		63 [19-248]		43 [18-220]	
Location													
Epibulbar	19 (73)	171 [71-637]	0.08	82 [26-335]	0.15	83 [26-314]	0.048	53 [15-202]	0.02	63 [19-248]	0.12	41 [8-220]	0.23
Non-epibulbar	7 (27)	121 [110-144]		58 [50-80]		63 [30-76]		35 [13-51]		47 [19-63]		22 [11-59]	
cTNM													
T1	19 (73)	171 [71-637]	0.08	82 [26-335]	0.15	83 [26-314]	0.048	53 [15-202]	0.02	63 [19-248]	0.12	41 [8-220]	0.23
T2	7 (27)	121 [110-144]		58 [50-80]		63 [30-76]		35 [13-51]		47 [19-63]		22 [11-59]	
Local recurrence													
No	15 (58)	125 [71-617]	0.61	58 [26-303]	0.28	68 [30-314]	0.88	42 [13-189]	0.88	57 [19-189]	1.00	41 [8-161]	1.00
Yes	11 (42)	161 [85-637]		74 [43-335]		79 [26-302]		45 [13-202]		63 [22-248]		38 [11-220]	
Distant metastasis													
No	22 (85)	151 [71-637]	0.86	66 [26-335]	0.76	70 [26-314]	0.52	46 [15-202]	0.20	63 [19-248]	0.17	43 [8-220]	0.28
Yes	4 (15)	142 [110-207]		77 [62-82]		70 [30-133]		27 [13-92]		40 [27-47]		26 [19-39]	

cTNM = clinical TNM stage, based on the first occurring conjunctival melanoma. P values were calculated by Mann-Whitney U test. P ≤ 0.05 are in italics.

Table 3. Correlation between different types of infiltrating immune cells and tumor size

	Tumor thickness		Tumor LBD	
	r	p	r	p
CD3	-0.40	0.06	-0.56	<i>0.01</i>
CD3 ⁺ CD8 ⁺	-0.45	<i>0.03</i>	-0.50	<i>0.02</i>
CD3 ⁺ CD8 ⁻	-0.36	0.09	-0.54	<i>0.01</i>
CD3 ⁺ CD8 ⁺ Foxp3 ⁻	-0.39	0.07	-0.50	<i>0.02</i>
CD3 ⁺ CD8 ⁺ Foxp3 ⁺	-0.32	0.19	-0.46	<i>0.03</i>
CD68	-0.38	0.07	-0.26	0.24
CD68 ⁺ CD163 ⁺	-0.49	<i>0.02</i>	-0.23	0.30
Tumor thickness	—	—	0.65	<i>0.001</i>

r = two-tailed Spearman correlation coefficient, with 26 observations. LBD = largest basal diameter. *P* ≤ 0.05 are in italics.

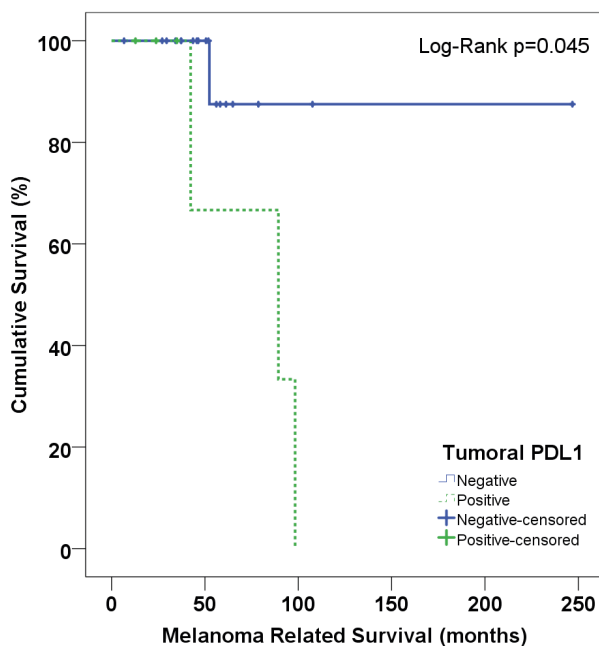

Figure 4: Survival analysis according to PD-L1 status in CM. Kaplan-Meier plot shows disease-specific survival of patients with PD-L1-positive tumors (green, dotted) and negative tumors (blue, continuous) (cut-off at 5%). P-value has been calculated using the log-rank test.

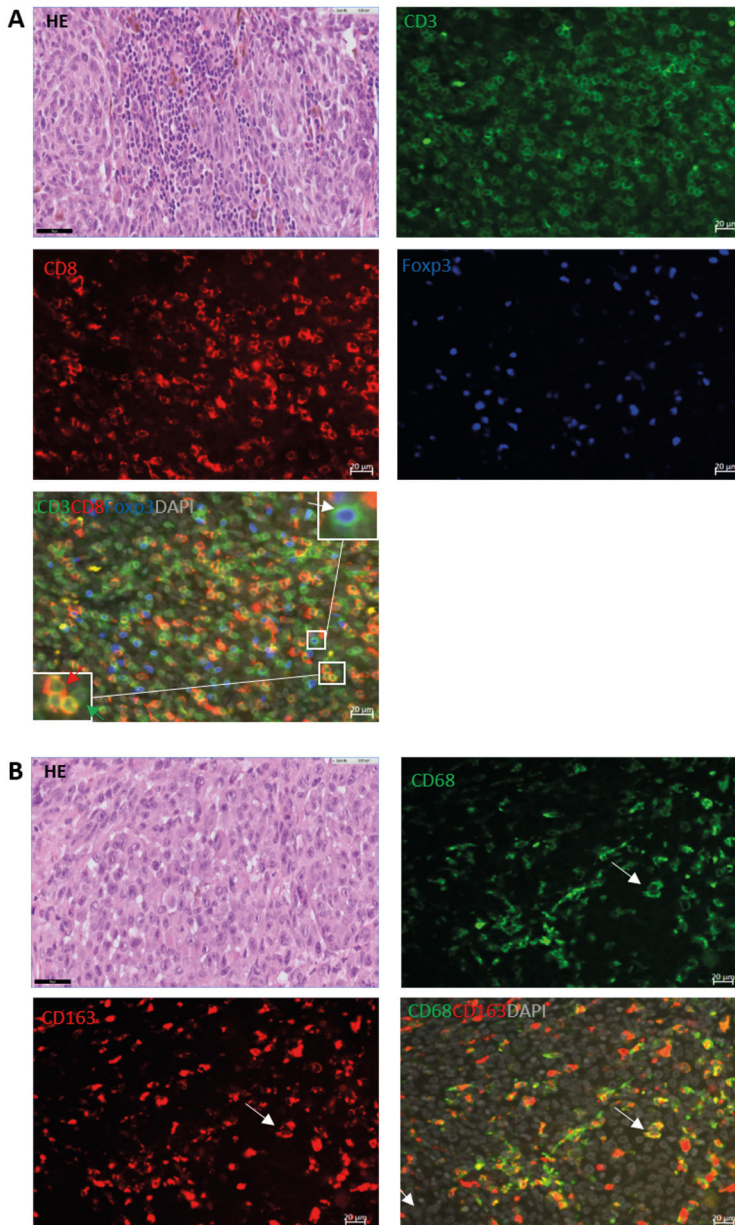

Figure 5: T cell and macrophage subset analysis in the tumor area of CM. (A) HE, CD3 (green, membrane), CD8 (red, membrane), Foxp3 (blue, nucleus) and the merged image; the combination of nuclear blue Foxp3 and surface green CD3 staining (white arrow) indicates the presence of CD3+CD8-Foxp3+ T cells. The green arrow indicates a CD3+CD8-Foxp3- T cell, and the red arrow points at CD3+CD8+ T cells. (B) HE, CD68 (green, cytoplasm/membrane), CD163 (red, cytoplasm/membrane) and merged image shows double-positive M2 macrophages cells. Scale bar of IF is 20 μm, and of HE is 50 μm.

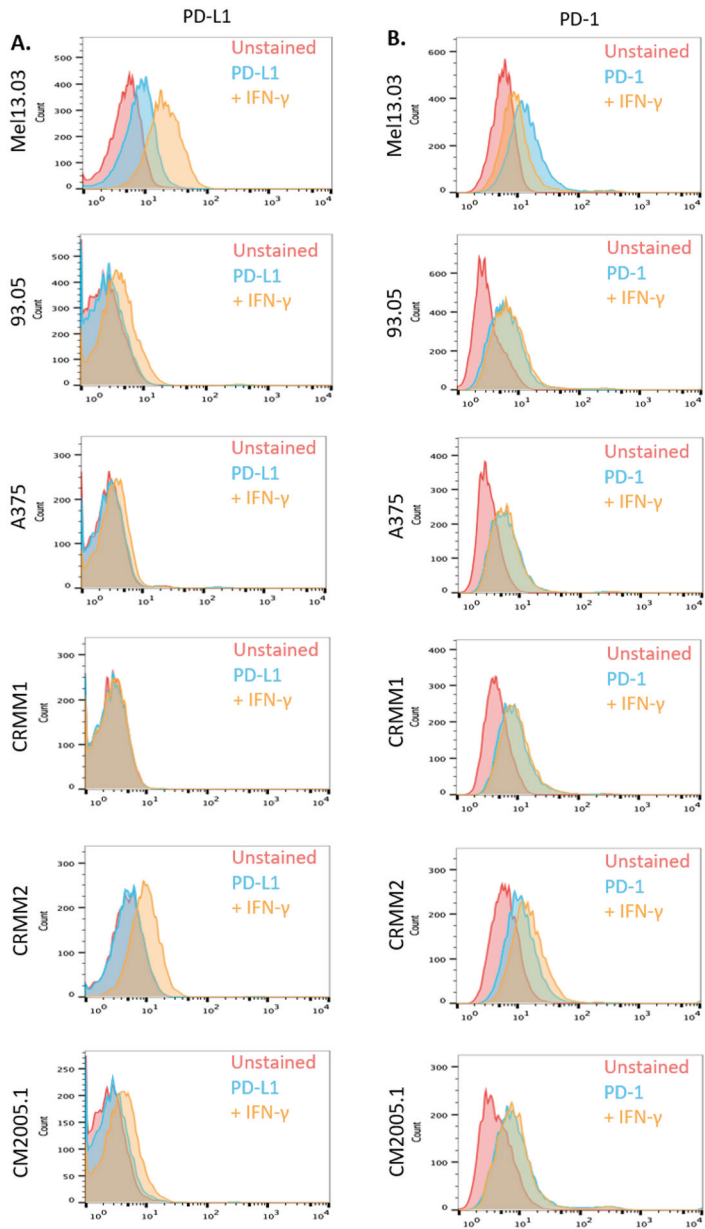

Figure 6. Cutaneous (MEL13.03, MEL93.05 and A375) and conjunctival melanoma (CRMM1, CRMM2 and CM2005.1) cell lines express various levels of PD-L1 and PD-1. MEL13.03 is the positive control cell line for both PD-L1 and PD-1. Representative histograms show (A) PD-L1 and PD-1 (B) expression in cell lines with or without IFN- γ (100 IU/ml) exposure for 48 h. Pink, blue and brown shaded histograms represent unstained, PD-L1 (PD-1) staining, and the effect of IFN- γ stimulation on PD-L1 and PD-1, respectively.

Human CM cell lines express various levels of PD-L1

Infiltration lymphocytes may be a source of interferon gamma (IFN- γ), which has been reported to enhance PD-L1 and PD-1 expression.^{19,20} To examine how PD-L1 and PD-1 are expressed on the cell surface of CM cell lines, and to determine whether expression is sensitive to environmental cytokines, we performed flow cytometry on three human cutaneous melanoma and three CM cell lines. The cutaneous melanoma cell line MEL13.03 served as PD-L1 and PD-1 positive control. Figure 6 shows that compared to MEL13.03, the other five cell lines were PD-L1 negative, while only one other cell line, CRMM2, expressed PD-1. Next, to mimic the immune environment in vivo, we stimulated these cells with IFN- γ . As a control, we determined the upregulation of IFN- γ pathway by analyzing HLA Class I expression, using an anti-HLA class I antibody (Supplementary Figure 1). HLA Class I expression of all cell lines was upregulated upon IFN- γ stimulation. After 48 h incubation with IFN- γ , PD-L1 expression was upregulated at different levels on two of the three cutaneous melanoma cell lines (MEL13.03, MEL93.05) and on two of the three CM cell lines tested (CRMM2 and CM2005.1), while PD-1 was only slightly increased on one cell line (CRMM2) (Figure 6).

DISCUSSION

Immunotherapies that work through inhibiting the PD-L1/PD-1 axis have been successful in inducing clinical responses in patients with different malignancies, including cutaneous melanoma, non-small cell lung cancer, and bladder cancer.²¹⁻²³ However, there are no data yet on the expression of immune checkpoint molecules in CM, a rare malignancy. As far as we know, one ongoing clinical trial testing the efficacy and safety of Ipilimumab in metastatic melanoma patients is currently recruiting CM patients (NCT01355120). Very recently, a CM patient with a breast metastasis was successfully treated with Nivolumab, a monoclonal antibody directly against PD-1.²⁴ However, the PD-L1 expression of the primary or metastatic tumor of the patient was not described. Although the accuracy and reproducibility of PD-L1 staining is disputable, and the clinical responses may occur in PD-L1 negative tumors and not all PD-L1 positive tumors respond,²³ immunostaining is the best attempt to predict the potential of immune-based therapies.²⁵ Since most CM are small and heterogenous, and some are pigmented, we decided to use the anti-PD-L1 SP142 clone as it has been shown to work in IF staining on paraffin-embedded sections.^{14,23} In addition, it has recently been approved by the FDA as a complementary diagnostic to help make treatment decisions for the use of Atezolizumab in patients with non-small cell lung cancer. We determined whether PD-L1 expression was located on tumor cells or cells of the tumor microenvironment by simultaneous staining with a melanoma marker.

PD-L1 expression is a potential biomarker for prognosis in different types of cancer.²⁶⁻²⁹ Expression of PD-L1 has been investigated in various malignancies with most researchers using either a 1% or

5% cut-off for positivity.³⁰ Cytoplasmic staining of PD-L1 has often been neglected because the significance of intracellular expression of PD-L1 remains unclear and does not seem functional.³¹ In the present study of a human CM cohort, we found that 19% of the tumors expressed PD-L1 (cut-off 5%), and that this expression was correlated with the presence of distant metastases and a worse melanoma-related survival. The incidence of tumor PD-L1 expression is lower than cutaneous melanoma, as reported previously.³² However, our finding should be interpreted with caution as our cohort has a limited size. More patients are needed for further analysis of the prognostic value of PD-L1 expression in CM in order to confirm our findings. Although one study shows positive PD-L1 expression in 13% (3/23) of mucosal malignant melanoma of head and neck,³³ another study³⁴ did not find any clinical response by application of PD-1 inhibitors in a group of patients with advanced recurrent mucosal melanoma of head and neck. However, the cohort is rather small (n = 5).

Not only expression of PD-L1 on tumor cells may be important, also PD-L1 expressed by myeloid cells in the tumor microenvironment may play an essential role in suppression of the host's immune response, even when the malignant cells lack PD-L1.^{14,35} Stromal PD-L1 expression can predict poor prognosis in adult T-cell leukemia or lymphoma and gastric carcinoma.^{9,29} Here, we observe that 59% of CM contained PD-L1 positive stromal cells, but expression did not correlate with survival. The PD-L1 positive stromal cells were mainly comprised of CD68+CD163+ M2 macrophages, similar to what has been described previously.¹⁴ In vitro experiment showed that all CM cell lines expressed low levels of membranous PD-L1, and a variable but clear increase of PD-L1 expression was seen in two out of three CM cell lines following IFN- γ stimulation. These findings suggest that in CM, initially PD-L1 negative or weakly positive tumors may display enhanced PD-L1 expression after exposure to IFN- γ produced by TILs.

Cancer exploits multiple mechanisms to avoid antitumor immune responses. Based on the “cancer immunogram” depicted by Blank, et al.,³⁶ the general immune status and immune cell infiltration needs to be addressed to facilitate the understanding of immune-based treatments. Unlike another type of ocular melanoma, uveal melanoma (UM), the immunology of CM has hardly been studied. Although the unique conjunctiva-associated lymphoid tissue (CALT) system in conjunctiva especially contains B lymphocytes,³⁷ we mainly focus on T lymphocytes because the PD-L1/PD-1 axis inactivates T-cell function. When we compare expression with the cell counts of TILs in UM, using the same antibodies and techniques as in our prior study on UM, we notice that CM contain higher densities of CD4 (CD3+CD8-), CD4 helper (CD3+CD8-Foxp3-) and Foxp3 (CD3+CD8-Foxp3+) cells than UM. However, the densities of CD8 (CD3+CD8+), CD68 and CD68CD163 cells were lower than those in UM. Compared to one study of cutaneous melanoma metastasis,³⁸ the density of CD3 and CD68CD163 was similar, with a higher density of CD4 and Foxp3, and lower density of CD8 cells. Some studies have shown that PD-L1 expression inversely correlates with TILs.^{32,39} We find no association between tumoral or stromal PD-L1 positivity and the density

of TILs. However, the density of TILs was inversely correlated with tumor size, with larger tumors containing fewer immune cells, suggesting that in the absence of infiltrating immune cells, including cytotoxic T cells, the tumor could grow unrestrained.

A major limitation of the present study is the small size of the cohort, coming from a single institute, due to the rarity of CM. We need more patients and tumor material, especially metastases, to carry out further studies and draw solid conclusions. In addition, we should be aware that CM samples are generally quite small, and that a representative section accounts for a small volume of tumor, and may not represent the PD-L1 expression of the whole tumor, as it is known that PD-L1 expression may be quite heterogeneous.³⁵

In general, we provide a comprehensive view of PD-L1 and PD-1 protein expression, and immune infiltration status in CM. These findings deepen our understanding of the immunology of CM. We believe that these results support the rationale of PD-L1/PD-1 checkpoint immunotherapy for patients with metastatic CM and recommend to include these patients in future immunotherapy clinical trials inhibiting the PD-L1/PD-1 pathway.

MATERIALS AND METHODS

Patient data

Twenty-seven patients with histologically-proven primary CM were included in this study. All patients were seen at the Leiden University Medical Center, The Netherlands, and diagnosed with CM between 1996 and 2014. The medical files were reviewed for clinical and histopathological data. Information regarding the localisation and size of the primary tumors was obtained from the patient files, histology reports, and pre-excision color photographs. All tumors were evaluated by an experienced ophthalmic pathologist. Tumor stage was determined according to the 7th edition of the AJCC TNM cancer staging manual.⁴⁰ Treatment was defined as the initial treatment applied immediately or directly after histologic confirmation of CM. Local recurrence was defined as recurrence of histologically-proven CM. Metastasis was proven by histology or imaging. Total follow up time was defined as the time from diagnosis to the last known moment of survival or death. The study adhered to the tenets of the declaration of Helsinki, and the institutional Medical Ethical Committee of LUMC did not object to this retrospective analysis.

Immunofluorescence staining

Formalin-fixed, paraffin-embedded blocks containing tumor material were cut in 4 μ m sections, and mounted on slides. After deparaffinization with Xylene, rehydration with alcohol (100%, 90%, 80%, 70%), and Tris-EDTA (pH 9.0) heat-based antigen retrieval, the tissues were incubated with primary antibodies at 4°C overnight. On the second day, after washing with phosphate-buffered

saline (PBS), the samples were incubated with AlexaFluor (Invitrogen, Breda, The Netherlands) secondary antibodies for 1 hour at room temperature, followed by washing steps. The slides were counterstained and mounted with VECTASHIELD mounting medium with DAPI (4',6-diamidino-2-phenylindole; H-1200; Vector Laboratories, USA). Tonsil tissues were used as positive control. Incubation with 1% bovine serum albumin (BSA)/PBS instead of primary antibodies served as negative control. One tumor contained only enough material for PD-L1 and PD-1 staining, and not for additional staining. The primary antibodies are listed below: HMB45/Mart-1 (mouse, clone HMB45 + DT101 + BC199, ab732, 1:200; Abcam, UK), anti-PD-L1 (rabbit, clone SP142, 1:100; Spring Bioscience, CA, USA), anti-PD1 (goat, AF1086, 1:100; R&D Systems, UK), CD3 (rabbit, ab828, 1:100; Abcam), anti-CD8 (mouse IgG2b, 4B11, 1:75; Novocastra, Valkenswaard, The Netherlands), anti-FoxP3 (mouse IgG1, clone 236A/E7, 1:100; Abcam), anti-CD68 (mouse IgG2a, ab49777, 1:75; Abcam) and anti-CD163 (mouse IgG1, clone 10D6, 1:100; Novocastra). The secondary antibodies are in Supplementary Table 2.

Imaging, scoring and analysis

The images of hematoxylin and eosin (HE) stained tumor sections were captured using Philips Image Management System 2.2. Images of IF staining were captured using either a Leica TCS SP8 X or Zeiss LSM 700 confocal laser scanning microscope. Depending on the tumor size, one to seven representative images at high power (250X) in different areas were randomly selected. Tumor areas were morphologically recognized by DAPI nuclear staining. Two investigators, without prior knowledge of clinicopathological data, scored membranous PD-L1 and PD1 expression. Expression of PD-L1 and PD-1 was designated as positive, when $\geq 5\%$ of the tumor/stromal cells were positive.^{32,41} For evaluation of the number of tumor-infiltrating lymphocytes within the tumor sites, tumor regions (mm²) were evaluated using Leica Application Suite X or Zeiss Zen 2.1 software. Positive cells were counted manually by two observers, as previously described.¹⁶ Results were presented as cell numbers/mm².

Cell lines

Three conjunctival melanoma cell lines (CRMM1, CRMM2 and CM2005.1)^{42,43} and three cutaneous melanoma cell lines (A375 (ATCC), and MEL93.05 and MEL13.03, established in the Department of Medical Oncology, LUMC, Leiden) were used in our experiments. To determine the expression of PD-L1 and PD-1 on the cell lines, cells were first seeded in 6-well plates. On the second day, media were refreshed or replaced with culture media containing 100 international units (IU)/ml of IFN- γ (ImmunoTools, Germany) and incubated for 48 h. Cells were subsequently prepared for fluorescence-activated cell sorting (FACS).

Flow cytometry

Cells were incubated with the previously determined optimal dilution of mouse monoclonal PD-L1 (17-5983, APC; Bioscience), PD-1 (329935, FITC; BioLegend) or HLA class I antibodies (W6/32, 311414, Alexa Fluor 647; BioLegend). Cells were collected (10000-20000 per live gate) using the FACSCalibur cytometer (Becton Dickinson), and results were analysed using FlowJo software (V10.0.7, FlowJo LLC).

Statistical analysis

Data were analysed with SPSS software version 23.0 (SPSS, Inc., Chigaco, IL, USA). Data were considered statistically significant if $p \leq 0.05$. Pearson's chi square and Fisher's exact test were applied for categorical data; Mann Whitney U test was used for numerical data. Spearman's rank correlation analysis (two-tailed) was performed to compare correlations between different TILs and tumor size. Survival analysis was performed using Kaplan-Meier with log rank tests.

Abbreviations

programmed cell death protein 1 (PD-1), programmed death-ligand 1 (PD-L1), conjunctival melanoma (CM), tumor-infiltrating lymphocytes (TIL), cytotoxic T lymphocyte antigen 4 (CTLA-4), antigen-presenting cells (APCs), immunohistochemistry (IHC), immunofluorescence (IF), cytotoxic T lymphocyte (CTL), regulatory T cell (Treg), Interferon-gamma (IFN- γ), conjunctiva-associated lymphoid tissue (CALT).

Authors' contributions

MJJ initiated the idea, supervised the study, obtained funding and critically revised the article. EJ was involved in setting up, conducting and analysing the experiments, and improving the manuscript. JC performed the experiments, analysed the data and wrote the manuscript. NB collected materials and clinical information, interpreted data, and wrote the manuscript. KER and DH collected material and clinical data, and KER performed the experiments and interpreted the data. EMV was involved in the experiment and critically reviewed the manuscript. MM and SD gave technical and material support.

ACKNOWLEDGEMENTS

We thank Nick Landman for performing flow cytometry, Mieke Versluis for cutting sections, and Brendy EWM van den Akker and Joop Wiegant for assistance using the confocal microscope. We thank Sjoerd van der Burg for critical comments.

Conflicts of interest

The authors declare no conflicts of interest.

Grant support

This work was supported partly by grants from the China Scholarship Council (JC), the Dutch Cancer Society funding (UL 2013-5757), Horizon 2020 CURE UM grant, The Leiden Ophthalmological Support Fund, The Uveal Melanoma Bontius Fund, and a LUMC MD/PhD programme grant (NJB).

REFERENCES

1. Isager P, Engholm G, Overgaard J, Storm H. Uveal and conjunctival malignant melanoma in denmark 1943-97: observed and relative survival of patients followed through 2002. *Ophthalmic Epidemiol.* 2006;13(2):85-96.
2. Triay E, Bergman L, Nilsson B, All-Ericsson C, Seregard S. Time trends in the incidence of conjunctival melanoma in Sweden. *Br J Ophthalmol.* 2009;93(11):1524-1528.
3. Tuomaala S, Eskelin S, Tarkkanen A, Kivela T. Population-based assessment of clinical characteristics predicting outcome of conjunctival melanoma in whites. *Invest Ophthalmol Vis Sci.* 2002;43(11):3399-3408.
4. Shields CL, Markowitz JS, Belinsky I, et al. Conjunctival melanoma: outcomes based on tumor origin in 382 consecutive cases. *Ophthalmology.* 2011;118(2):389-395 e381-382.
5. Wong JR, Nanji AA, Galor A, Karp CL. Management of conjunctival malignant melanoma: a review and update. *Expert Rev Ophthalmol.* 2014;9(3):185-204.
6. Missotten GS, Keijser S, De Keizer RJ, De Wolff-Rouendaal D. Conjunctival melanoma in the Netherlands: a nationwide study. *Invest Ophthalmol Vis Sci.* 2005;46(1):75-82.
7. Sharma P, Allison JP. The future of immune checkpoint therapy. *Science.* 2015;348(6230):56-61.
8. Weber JS, D'Angelo SP, Minor D, et al. Nivolumab versus chemotherapy in patients with advanced melanoma who progressed after anti-CTLA-4 treatment (CheckMate 037): a randomised, controlled, open-label, phase 3 trial. *Lancet Oncol.* 2015;16(4):375-384.
9. Miyoshi H, Kiyasu J, Kato T, et al. PD-L1 expression on neoplastic or stromal cells is respectively a poor or good prognostic factor for adult T-cell leukemia/lymphoma. *Blood.* 2016;128(10):1374-1381.
10. Li Y, Liang L, Dai W, et al. Prognostic impact of programmed cell death-1 (PD-1) and PD-ligand 1 (PD-L1) expression in cancer cells and tumor infiltrating lymphocytes in colorectal cancer. *Mol Cancer.* 2016;15(1):55.
11. Taube JM, Anders RA, Young GD, et al. Colocalization of inflammatory response with B7-h1 expression in human melanocytic lesions supports an adaptive resistance mechanism of immune escape. *Sci Transl Med.* 2012;4(127):127ra137.
12. Mahoney KM, Freeman GJ, McDermott DF. The Next Immune-Checkpoint Inhibitors: PD-1/PD-L1 Blockade in Melanoma. *Clin Ther.* 2015;37(4):764-782.
13. Patel SP, Kurzrock RD. PD-L1 Expression as a Predictive Biomarker in Cancer Immunotherapy. *Mol Cancer Ther.* 2015;14(4):847-856.
14. Heeren AM, Punt S, Bleeker MC, et al. Prognostic effect of different PD-L1 expression patterns in squamous cell carcinoma and adenocarcinoma of the cervix. *Mod Pathol.* 2016;29(7):753-763.
15. Kleffel S, Posch C, Barthel SR, et al. Melanoma Cell-Intrinsic PD-1 Receptor Functions Promote Tumor Growth. *Cell.* 2015;162(6):1242-1256.
16. Bronkhorst IH, Vu TH, Jordanova ES, et al. Different subsets of tumor-infiltrating lymphocytes correlate with macrophage influx and monosomy 3 in uveal melanoma. *Invest Ophthalmol Vis Sci.* 2012;53(9):5370-5378.
17. Tuomaala S, Toivonen P, Al-Jamal R, Kivela T. Prognostic significance of histopathology of primary conjunctival melanoma in Caucasians. *Curr Eye Res.* 2007;32(11):939-952.
18. Melief SM, Visconti VV, Visser M, et al. Long-term Survival and Clinical Benefit from Adoptive T-cell Transfer in Stage IV Melanoma Patients Is Determined by a Four-Parameter Tumor Immune Signature. *Cancer Immunol Res.* 2017;5(2):170-179.
19. Terawaki S, Chikuma S, Shibayama S, et al. IFN- α directly promotes programmed cell death-1 transcription and limits the duration of T cell-mediated immunity. *J Immunol.* 2011;186(5):2772-2779.
20. Abiko K, Matsumura N, Hamanishi J, et al. IFN- γ from lymphocytes induces PD-L1 expression and promotes progression of ovarian cancer. *Br J Cancer.* 2015;112(9):1501-1509.

21. Topalian SL, Hodi FS, Brahmer JR, et al. Safety, activity, and immune correlates of anti-PD-1 antibody in cancer. *N Engl J Med*. 2012;366(26):2443-2454.
22. Powles T, Eder JP, Fine GD, et al. MPDL3280A (anti-PD-L1) treatment leads to clinical activity in metastatic bladder cancer. *Nature*. 2014;515(7528):558-562.
23. Herbst RS, Soria JC, Kowanetz M, et al. Predictive correlates of response to the anti-PD-L1 antibody MPDL3280A in cancer patients. *Nature*. 2014;515(7528):563-567.
24. Ford J, Thuro BA, Thakar S, et al. Immune Checkpoint Inhibitors for Treatment of Metastatic Melanoma of the Orbit and Ocular Adnexa. *Ophthalm Plast Reconstr Surg*. 2016.
25. Bhajee F, Anders RA. PD-L1 Expression as a Predictive Biomarker: Is Absence of Proof the Same as Proof of Absence? *JAMA Oncol*. 2016;2(1):54-55.
26. Sabatier R, Finetti P, Mamessier E, et al. Prognostic and predictive value of PDL1 expression in breast cancer. *Oncotarget*. 2015;6(7):5449-5464.
27. Böger C, Behrens HM, Mathiak M, et al. PD-L1 is an independent prognostic predictor in gastric cancer of Western patients. *Oncotarget*. 2016;7(17):24269-24283.
28. Ottenhof SR, Djajadiningrat RS, de Jong J, et al. Expression of Programmed Death Ligand 1 in Penile Cancer is of Prognostic Value and Associated with HPV Status. *J Urol*. 2017;197(3 Pt 1):690-697.
29. Cho J, Lee J, Bang H, et al. Programmed cell death-ligand 1 expression predicts survival in patients with gastric carcinoma with microsatellite instability. *Oncotarget*. 2017;8(8):13320-13328.
30. Ilie M, Hofman V, Dietel M, Soria JC, Hofman P. Assessment of the PD-L1 status by immunohistochemistry: challenges and perspectives for therapeutic strategies in lung cancer patients. *Virchows Arch*. 2016;468(5):511-525.
31. Mahoney KM, Sun H, Liao X, et al. PD-L1 Antibodies to Its Cytoplasmic Domain Most Clearly Delineate Cell Membranes in Immunohistochemical Staining of Tumor Cells. *Cancer Immunol Res*. 2015;3(12):1308-1315.
32. Taube JM, Klein A, Brahmer JR, et al. Association of PD-1, PD-1 ligands, and other features of the tumor immune microenvironment with response to anti-PD-1 therapy. *Clin Cancer Res*. 2014;20(19):5064-5074.
33. Thierauf J, Veit JA, Affolter A, et al. Identification and clinical relevance of PD-L1 expression in primary mucosal malignant melanoma of the head and neck. *Melanoma Res*. 2015;25(6):503-509.
34. Thierauf J, Veit JA, Hess J, et al. Checkpoint inhibition for advanced mucosal melanoma. *Eur J Dermatol*. 2017;27(2):160-165.
35. McLaughlin J, Han G, Schalper KA, et al. Quantitative Assessment of the Heterogeneity of PD-L1 Expression in Non-Small-Cell Lung Cancer. *JAMA Oncol*. 2016;2(1):46-54.
36. Blank CU, Haanen JB, Ribas A, Schumacher TN. CANCER IMMUNOLOGY. The "cancer immunogram". *Science*. 2016;352(6286):658-660.
37. Knop N, Knop E. Conjunctiva-associated lymphoid tissue in the human eye. *Invest Ophthalmol Vis Sci*. 2000;41(6):1270-1279.
38. Erdag G, Schaefer JT, Smolkin ME, et al. Immunotype and immunohistologic characteristics of tumor-infiltrating immune cells are associated with clinical outcome in metastatic melanoma. *Cancer Res*. 2012;72(5):1070-1080.
39. Inman BA, Sebo TJ, Frigola X, et al. PD-L1 (B7-H1) expression by urothelial carcinoma of the bladder and BCG-induced granulomata: associations with localized stage progression. *Cancer*. 2007;109(8):1499-1505.
40. Edge SB BD, Compton CC. Malignant melanoma of the conjunctiva. In: Edge SB BD, Compton CC, ed. *AJCC Cancer Staging Manual*. 7 ed. New York: Springer; 2010:539-546.
41. D'Incecco A, Andreozzi M, Ludovini V, et al. PD-1 and PD-L1 expression in molecularly selected non-small-cell lung cancer patients. *Br J Cancer*. 2015;112(1):95-102.
42. Nareyek G, Wuestemeyer H, von der Haar D, Anastassiou G. Establishment of two cell lines derived from conjunctival melanomas. *Exp Eye Res*. 2005;81(3):361-362.

43. Keijser S, Maat W, Missotten GS, de Keizer RJ. A new cell line from a recurrent conjunctival melanoma. *Br J Ophthalmol.* 2007;91(11):1566-1567.

SUPPLEMENTARY MATERIAL



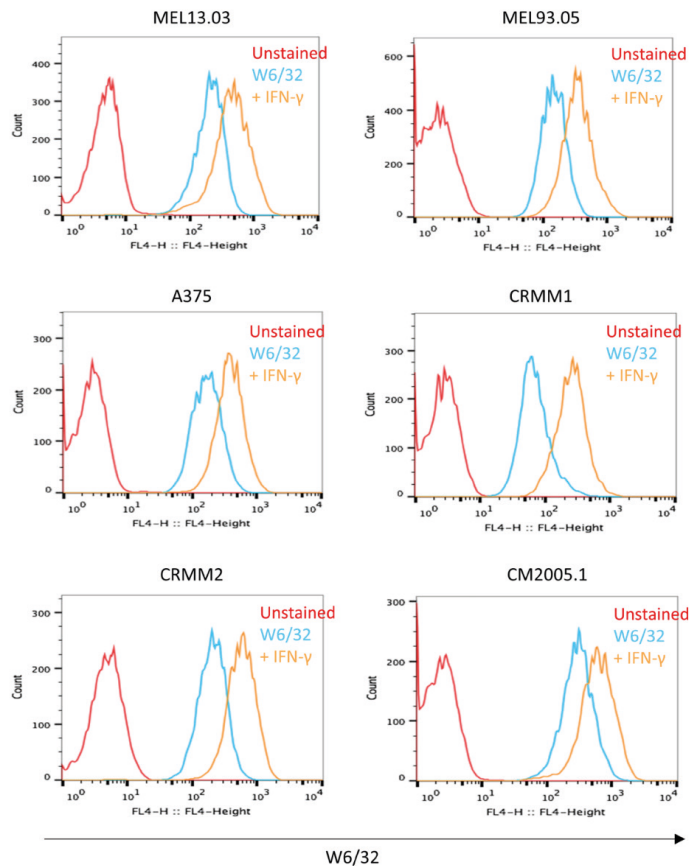

Supplementary Figure 1. The confirmation of IFN- γ effect on cutaneous (MEL13.03, MEL93.05 and A375) and conjunctival melanoma (CRMM1, CRMM2 and CM2005.1) cell lines using the anti-human HLA-A, B, C antibody (W6/32). The cells were treated with IFN- γ (100 IU/ml) for 48 h. Histograms with red, blue and brown line represent unstained, W6/32 expression, and the effect of IFN- γ stimulation on W6/32, respectively.

Supplementary Table 1. Correlation between different infiltrating immune cells (T cells and macrophages)

		CD3+CD8+	CD3+CD8-	CD3+CD8- Foxp3-	CD3+CD8- Foxp3+	CD68	CD68+CD163+
CD3	<i>r</i>	0.84	0.95	0.88	0.84	0.63	0.48
	<i>P</i>	<i><0.001</i>	<i><0.001</i>	<i><0.001</i>	<i><0.001</i>	<i>0.001</i>	<i>0.01</i>
CD3+CD8+	<i>r</i>		0.69	0.63	0.57	0.59	0.46
	<i>P</i>		<i><0.001</i>	<i>0.001</i>	<i>0.002</i>	<i>0.001</i>	<i>0.02</i>
CD3+CD8-	<i>r</i>			0.93	0.84	0.53	0.38
	<i>P</i>			<i><0.001</i>	<i><0.001</i>	<i>0.005</i>	0.053
CD3+CD8- Foxp3-	<i>r</i>				0.65	0.51	0.34
	<i>P</i>				<i><0.001</i>	<i>0.01</i>	0.09
CD3+CD8- Foxp3+	<i>r</i>					0.49	0.46
	<i>P</i>					<i>0.01</i>	<i>0.02</i>
CD68	<i>r</i>						0.87
	<i>P</i>						<i><0.001</i>

r = two-tailed Spearman correlation coefficient, with 26 observations. *P* ≤ 0.05 are in italics.

Supplementary Table 2. Secondary antibodies used in IF

Antibody	Specificity	Isotype	Company	Catalogue number	Dilutions
AlexaFluor 488	mouse	IgG	Life Technologies	A-11001	1:300
AlexaFluor 546	rabbit	IgG	Life Technologies	A-11010	1:300
AlexaFluor 488	goat	IgG	Life Technologies	A-11055	1:300
AlexaFluor 488	rabbit	IgG	Life Technologies	A-11034	1:300
AlexaFluor 546	mouse	IgG2b	Life Technologies	A-21143	1:300
AlexaFluor 647	mouse	IgG1	Life Technologies	A-21240	1:300
AlexaFluor 488	mouse	IgG2a	Life Technologies	A-21131	1:300
AlexaFluor 546	mouse	IgG1	Life Technologies	A-21123	1:300
AlexaFluor 647	mouse	IgG2a	Life Technologies	A-21241	1:300
AlexaFluor 488	mouse	IgG1	Life Technologies	A-21121	1:300