



**Universiteit
Leiden**
The Netherlands

Adjuvant Zoledronic Acid in High-Risk Giant Cell Tumor of Bone: A Multicenter Randomized Phase II Trial

Lipplaa, A.; Kroep, J.R.; Heijden, L. van der; Jutte, P.C.; Hogendoorn, P.C.W.; Dijkstra, S.; Gelderblom, H.

Citation

Lipplaa, A., Kroep, J. R., Heijden, L. van der, Jutte, P. C., Hogendoorn, P. C. W., Dijkstra, S., & Gelderblom, H. (2019). Adjuvant Zoledronic Acid in High-Risk Giant Cell Tumor of Bone: A Multicenter Randomized Phase II Trial. *The Oncologist*, 24(7).
doi:10.1634/theoncologist.2019-0280

Version: Not Applicable (or Unknown)
License: [Leiden University Non-exclusive license](#)
Downloaded from: <https://hdl.handle.net/1887/3276067>

Note: To cite this publication please use the final published version (if applicable).

Adjuvant Zoledronic Acid in High-Risk Giant Cell Tumor of Bone: A Multicenter Randomized Phase II Trial

ASTRID LIPPLAA,^a JUDITH R. KROEP,^a LIZZ VAN DER HEIJDEN,^b PAUL C. JUTTE,^d PANCRAS C.W. HOGENDOORN,^c SANDER DIJKSTRA,^b HANS GELDERBLOM^a

Departments of ^aMedical Oncology, ^bOrthopedic Surgery, and ^cPathology, Leiden University Medical Center, Leiden, The Netherlands;

^dDepartment of Orthopedic Surgery, University Medical Center Groningen, Groningen, The Netherlands

TRIAL INFORMATION

- **ClinicalTrials.gov Identifier:** NCT00889590
- **Sponsor:** Leiden University Medical Center
- **Principal Investigator:** Hans Gelderblom
- **IRB Approved:** Yes

LESSONS LEARNED

- Adjuvant treatment with zoledronic acid did not decrease the recurrence rate of giant cell tumor of bone (GCTB) in this study. The efficacy could not be determined because of the small sample size.
- GCTB recurrences, even in the denosumab era, are still an issue; therefore, a randomized study exploring the efficacy of zoledronic acid in the adjuvant setting in GCTB is still valid.

ABSTRACT

Background. Bisphosphonates are assumed to inhibit giant cell tumor of bone (GCTB)-associated osteoclast activity and have an apoptotic effect on the neoplastic mononuclear cell population. The primary objective of this study was to determine the 2-year recurrence rate of high-risk GCTB after adjuvant zoledronic acid versus standard care.

Methods. In this multicenter randomized open-label phase II trial, patients with high-risk GCTB were included (December 2008 to October 2013). Recruitment was stopped because of low accrual after the introduction of denosumab. In the intervention group, patients received adjuvant zoledronic acid (4 mg) intravenously at 1, 2, 3, 6, 9, and 12 months after surgery.

Results. Fourteen patients were included (intervention $n = 8$, controls $n = 6$). Median follow-up was long: 93.5 months (range, 48–111). Overall 2-year recurrence rate was 38% (3/8) in the intervention versus 17% (1/6) in the control group ($p = .58$). All recurrences were seen within the first 15 months after surgery.

Conclusion. Adjuvant treatment with zoledronic acid did not decrease the recurrence rate of GCTB in this study. The efficacy could not be determined because of the small sample size. Because recurrences, even in the denosumab era, are still an issue, a randomized study exploring the efficacy of zoledronic acid in the adjuvant setting in GCTB is still valid. *The Oncologist* 2019;24:889–e421

DISCUSSION

GCTB are rare, locally aggressive bone tumors with the capacity to metastasize. The mainstay of treatment is surgical resection, either en bloc resection or curettage with or without local adjuvants like phenol, liquid nitrogen, or polymethylmethacrylate (PMMA). The majority of recurrences after primary intralesional surgery are seen in so-called high-risk GCTB. This group includes tumors with extension into surrounding soft tissue, (intra-articular) pathologic fracture, recurrences, absence of local adjuvant therapy after primary curettage, and localization in the spine or sacrum. A systemic adjuvant treatment may be beneficial for this category of patients. Zoledronic acid has shown in different in vitro and animal studies to induce GCTB neoplastic stromal cell inhibition, apoptosis, and osteogenic differentiation. Further case reports and series support the beneficial use of zoledronic acid and other bisphosphonates as (neo) adjuvant or definitive treatment of GCTB.

We performed a multicenter randomized open-label phase II trial in patients with high-risk GCTB. The primary objective was to determine the 2-year recurrence rate of GCTB after adjuvant zoledronic acid versus standard care. The trial's low accrual and early closure were due to the clinical introduction of denosumab in the treatment of GCTB.

Correspondence: Astrid Lipplaa, M.D., Department of Medical Oncology, Leiden University Medical Center, Albinusdreef 2, Leiden, The Netherlands 2333ZA. Telephone: +31715263486; e-mail: a.lipplaa@lumc.nl Received March 24, 2019; accepted for publication April 6, 2019; published Online First on April 30, 2019. © AlphaMed Press; the data published online to support this summary are the property of the authors. <http://dx.doi.org/10.1634/theoncologist.2019-0280>

Table 1. Local recurrences after adjuvant systemic therapy with zoledronic acid compared with standard care, including known risk factors for recurrence

Local recurrences GCTB	Total (n = 14)	Intervention group (n = 8)	Control group (n = 6)
2-year recurrence rate, % (n)	29 (4/14)	38 (3/8)	17 (1/6)
Risk factors for recurrence			
Treatment, % (n)			
Curettage	25 (1/3)	0 (0/1)	50 (1/2)
Curettage with local adjuvants	33 (3/9)	50 (3/6)	0 (0/3)
En bloc resection	0 (0/2)	0 (0/1)	0 (0/1)
Pathological fracture	20 (1/5)	50 (1/2)	0 (0/3)
Recurrent GCTB	25 (2/8)	40 (2/5)	0 (0/3)
Soft tissue involvement	33 (2/6)	40 (2/5)	0 (0/1)
Follow-up, median (range), months	93.5 (48–111)	97.5 (60–111)	79 (48–97)
Time to recurrence, median (range), months	5.5 (4–15)	5 (4–15)	6
Relapse-free survival 5-years, %	71	62	83

Abbreviation: GCTB, giant cell tumor of bone.

Zoledronate did not decrease the recurrence rate of GCTB in this study. Although this was a randomized study, the (nonsignificant) higher number of recurrences in the zoledronate arm may be explained by more patients with a recurrent GCTB and soft tissue involvement, as well as more patients who had received suboptimal primary treatment with curettage instead of en bloc resection at primary surgery. All four patients who had a recurrence were treated with curettage, one without local adjuvants. Recurrence rates for the high-risk cases described here are comparable to average recurrence rates in our previously published report. All recurrences were seen within the first 2 years after surgery, which is comparable to the literature.

Two other prospective trials were performed on the effects of adjuvant treatment with bisphosphonates in GCTB. These small nonrandomized trials with different bisphosphonates

resulted in recurrence rates of 0%–15% after a follow-up of 25–58 months.

The position of zoledronic acid in the treatment of GCTB next to denosumab is undetermined. Its use in advanced GCTB has strongly increased over the past few years because of several larger clinical trials that demonstrated tumor growth inhibition and reduced surgical morbidity. Despite these positive outcomes, doubts are also raised regarding the risk of tumor recurrence after denosumab withdrawal. It is suggested that a complete pathological response cannot be achieved, because denosumab does not have an apoptotic effect on the neoplastic stromal cell population. Therefore, zoledronic acid might be a more suitable (neo)adjuvant treatment option. Larger randomized trials with zoledronic acid are needed to give us further insight to the optimal treatment strategy in advanced GCTB.

TRIAL INFORMATION

Disease	Giant cell tumor of bone
Stage of Disease/Treatment	Adjuvant
Prior Therapy	None
Type of Study - 1	Phase II
Type of Study - 2	Randomized
Primary Endpoint	2-year recurrence rate
Secondary Endpoint	Relapse-free survival

Additional Details of Endpoints or Study Design

This study was designed as a randomized, open-label, multicenter phase II trial. Patients were eligible if they had a high-risk GCTB treated with surgery. The primary objective was to determine the 2-year recurrence rate of high-risk GCTB after adjuvant zoledronic acid compared with standard care in the control arm. High-risk GCTB was defined as one or more of the following: localization in pelvis, spine, sacrum, or distal ulna; joint or soft tissue involvement; pathologic fracture; grade III; or absence of local adjuvant therapy or recurrent GCTB. Patients with metastases, malignant GCTB, or prior use of bisphosphonates were excluded.

Statistical methods: In case 90 patients were randomized in the study (45 in each arm), the study would have 95% power ($\alpha = .1$; $P0 = 45\%$, one-tailed test) to detect differences between the recurrence rate in the two arms of 30% and 85% power to detect a difference of 25%. Relapse-free survival curves were calculated by means of the using Kaplan-Meier technique.

The target number of patients was not reached because of low accrual after the introduction of denosumab in this patient group. Given the low accrual numbers, Fisher's exact test was used to assess differences between the treatment groups.

Investigator's Analysis

Active, but patient numbers too low for accurate comparison.

DRUG INFORMATION: ZOLEDRONIC ACID ARM**Drug 1**

Generic/Working Name	Zoledronic acid
Drug Type	Small molecule
Dose	4 milligrams (mg) per flat dose
Route	IV
Schedule of Administration	Monthly for 3 months followed by a 3-monthly schedule for up to 1 year after surgery. All subjects received daily supplements of 500 mg calcium and 400 IU of vitamin D, unless documented hypercalcemia (albumin-adjusted serum calcium >2.9 mmol/L [11.5 mg/dL] or ionized calcium >1.5 mmol/L) developed on study.

PATIENT CHARACTERISTICS: ZOLEDRONIC ACID ARM

Number of Patients, Male	4
Number of Patients, Female	4
Stage	High-risk GCTB
Age	Median (range): 34 (21–55) years
Performance Status: ECOG	0 — 3 1 — 5 2 — 3 — Unknown —

Other Complete baseline demographic and disease characteristics are presented in Table 1.

PATIENT CHARACTERISTICS: CONTROL ARM

Number of Patients, Male	4
Number of Patients, Female	2
Stage	High-risk GCTB
Age	Median (range): 45.5 (19–73) years
Performance Status: ECOG	0 — 2 1 — 4 2 — 3 — Unknown —

Other Complete baseline demographic and disease characteristics are presented in Table 1.

PRIMARY ASSESSMENT METHOD: CONTROL ARM

Title	2-year recurrence rate
Number of Patients Enrolled	7
Number of Patients Evaluable for Toxicity	6
Number of Patients Evaluated for Efficacy	6
Evaluation Method	Other (recurrence confirmed by imaging and histology)
Outcome Notes	Control Arm: Response Assessment: 2-year recurrence rate, 17% ($n = 1$); time to recurrence, median, 6 months.

PRIMARY ASSESSMENT METHOD: ZOLEDRONIC ACID ARM

Title	2-year recurrence rate
Number of Patients Enrolled	8
Number of Patients Evaluable for Toxicity	8
Number of Patients Evaluated for Efficacy	8
Evaluation Method	Other (recurrence confirmed by imaging and histology)
Outcome Notes	Zoledronic acid Arm: Response Assessment: 2-year recurrence rate, 38% ($n = 3$); time to recurrence, median (range), 5 months (4–15 months).

ADVERSE EVENTS**All Cycles**

Adverse event	NC/NA, %	Grade 1, %	Grade 2, %	Grade 3, %	Grade 4, %	Grade 5, %	All grades, %
Fever	87	13	0	0	0	0	13
Fatigue	75	0	25	0	0	0	25
Flu-like symptoms	87	13	0	0	0	0	13
Periodontal disease	87	0	0	13	0	0	13

Periodontal disease: 1 case of suspected osteonecrosis of the jaw, grade 3. This patient received 3 cycles of zoledronic acid followed by 25 cycles of denosumab treatment when a recurrence was diagnosed and developed osteonecrosis of the jaw subsequently.

Abbreviation: NC/NA, no change from baseline/no adverse event.

ASSESSMENT, ANALYSIS, AND DISCUSSION

Completion	Study terminated before completion
Terminated Reason	Competing agents
Investigator's Assessment	Active, but patient numbers too low for accurate comparison.

Giant cell tumors of bone (GCTBs) are rare, locally aggressive bone tumors with capacity to metastasize [1]. Their occurrence is most frequent in patients aged 30–40 years, in the metaphysis of long bones, but the tumors can also be found in other bones [2]. Histologically, GCTB consists of reactive osteoclast-like giant cells expressing receptor activator of nuclear factor kappa-B (RANK) with a CD33+CD14– phenotype [3], mononuclear osteoclast precursor cells, and neoplastic spindle-shaped cells expressing RANK-ligand [4]. RANK signaling promotes the generation of multinuclear osteoclast, which results in bone resorption among others by the production of the principal protease cathepsin K [5–7].

The mainstay of treatment is surgical resection, either en bloc resection or curettage with or without local adjuvants like phenol, liquid nitrogen, or polymethylmethacrylate (PMMA) [8–12]. The majority of recurrences after primary intralesional surgery are seen in so-called high-risk GCTB. This group includes tumors with extension into surrounding soft tissue, (intra-articular) pathologic fracture, recurrences, absence of local adjuvant therapy after primary curettage, and localization in the spine or sacrum [13, 14]. A systemic adjuvant treatment may be beneficial for this category of patients.

Zoledronic acid is a bisphosphonate widely used for prevention of bone-related complications in osseous metastatic cancer and tumor-related hypercalcemia [15, 16]. Zoledronic acid has shown in different in vitro and animal studies to induce GCTB stromal cell inhibition, apoptosis, and osteogenic differentiation [17–22]. Further case reports

[23–27] and retrospective series support the beneficial use of zoledronic acid and other bisphosphonates as (neo)adjuvant [28, 29] or definitive treatment [30] of GCTB.

We performed a multicenter randomized open-label phase II trial in patients with high-risk GCTB. The primary objective was to determine the 2-year recurrence rate of GCTB after adjuvant zoledronic acid versus standard care. The low accrual and early closure of the trial was due to the clinical introduction of denosumab in the treatment of GCTB. Adjuvant zoledronic acid was feasible, but it did not result in a decrease in 2-years recurrence rate in this study. For patient, tumor and treatment characteristics, see Table 2. For relapse free survival, see Figure 1.

One case of osteonecrosis of the jaw (ONJ) was seen among the eight patients treated in the intervention arm. This patient received three cycles of zoledronic acid, followed by 25 cycles of denosumab treatment when a recurrence was diagnosed, and developed ONJ subsequently. Therefore, the contributing factor of zoledronic acid is not clear. Other zoledronic acid-related adverse events were grades 1–2. See also the Adverse Events table.

Zoledronate did not decrease the recurrence rate of GCTB in this study. Although this was a randomized study, the (nonsignificant) higher number of recurrences in the zoledronate arm may be explained by more patients with a recurrent GCTB and soft tissue involvement and by more patients who had received suboptimal primary treatment with curettage instead of en bloc resection at primary

surgery. All four patients who had a recurrence were treated with curettage, in one case without the use of local adjuvants. Recurrence rates for the high-risk cases described here are comparable to average recurrence rates in our previously published report [13]. All recurrences were seen within the first 2 years after surgery, which is comparable to literature [8, 11, 13, 14, 31].

Two other prospective trials were performed on the effects of adjuvant treatment with bisphosphonates in GCTB [32, 33]. Yu et al. included 16 patients with both primary and recurrent, nonaxial GCTB in a single-arm prospective trial in which patients received 2 years of adjuvant bisphosphonate treatment (alendronate 10 mg per day for a period of 2 years) after intralesional curettage with PMMA. No recurrences were seen after a median follow-up of 25 months [32]. Gouin et al. performed a single-arm phase II trial among 24 patients with a primary GCTB treated with five adjuvant doses of zoledronic acid (4 mg every 3 weeks) after curettage with either PMMA or bone allograft. Recurrence rate was 15% with recurrences diagnosed 4, 24, and 58 months after surgery [33].

The benefit of adjuvant zoledronic acid, as well as optimal timing and duration of zoledronic acid treatment, is yet to be determined. The improved mineralization and marginalization [28, 34, 35] leading to easier curettage advocates the use of zoledronic acid in the neoadjuvant setting. In a recent comparative prospective study extended curettage was performed in 37 patients with GCTB with or without three preoperative zoledronic acid infusions (4 mg) at 3-week intervals. Recurrences were seen in 1 out of 18 patients in the zoledronic acid group and 4 out of 19 patients in the control group ($p = .47$). Curettage tissue showed a decrease in stromal cells and increased calcification in the zoledronic acid group [34].

Local adjuvant bisphosphonate therapies, such as local zoledronic acid injections or irrigation, and zoledronic acid-loaded bone cement have been tested in small series [36, 37].

Given the rationale of better bioavailability and fewer adverse effects because of lower systemic concentrations, this treatment might prove beneficial in preventing recurrences.

The position of zoledronic acid in the treatment of GCTB next to denosumab is undetermined. Denosumab is a monoclonal antibody that binds the receptor activator of RANK-ligand, needed to develop and activate osteoclasts. Its use in advanced GCTB has strongly increased over the past few years because of several larger clinical trials that demonstrated tumor growth inhibition and reduced surgical morbidity [38–42]. Despite these positive outcomes, doubts are also raised, first of all regarding the neoadjuvant use of denosumab. Performing a complete curettage becomes more challenging because of the new bone formation and cortical thickening in these lesions after treatment with denosumab [43]. Further concerns exist in relation to the risk of tumor recurrence after denosumab withdrawal [17, 40, 44]. It is suggested that a complete pathological response cannot be achieved, because denosumab does not have an apoptotic effect on the neoplastic stromal cell population [17, 44–46]. The same studies suggested stromal cell inhibition and apoptosis after treatment with zoledronic acid [17, 45]; therefore, zoledronic acid might be a more suitable (neo)adjuvant treatment option. A combination of denosumab and bisphosphonate for optimal growth inhibition and apoptosis of the neoplastic cells might be feasible, although safety is an issue here given the overlapping toxicity profile. Larger randomized trials with zoledronic acid and longer follow-up are needed to give us further insight to the optimal treatment strategy in advanced GCTB, which agents to choose, and the optimal treatment duration.

DISCLOSURES

Paul C. Jutte: Stryker (C/A). The authors indicated no financial relationships.

REFERENCES

- Athanasou N, Bansal M, Forsyth R et al. Giant cell tumour of bone. In: Fletcher CDM, Bridge JA, Hogendoorn P, Mertens F, eds. WHO Classification of Tumours in Soft Tissue and Bone. 4th ed. Lyon, France: International Agency for Research on Cancer (IARC), 2013.
- Liede A, Bach BA, Stryker S et al. Regional variation and challenges in estimating the incidence of giant cell tumor of bone. *J Bone Joint Surg Am* 2014;96:1999–2007.
- Forsyth RG, De Boeck G, Baelde JJ et al. CD33+ CD14- phenotype is characteristic of multinuclear osteoclast-like cells in giant cell tumor of bone. *J Bone Miner Res* 2009;24:70–77.
- Branstetter DG, Nelson SD, Manivel JC et al. Denosumab induces tumor reduction and bone formation in patients with giant-cell tumor of bone. *Clin Cancer Res* 2012;18:4415–4424.
- Atkins GJ, Kostakis P, Vincent C et al. RANK Expression as a cell surface marker of human osteoclast precursors in peripheral blood, bone marrow, and giant cell tumors of bone. *J Bone Miner Res* 2006;21:1339–1349.
- Lindeman JH, Hanemaaijer R, Mulder A et al. Cathepsin K is the principal protease in giant cell tumor of bone. *Am J Pathol* 2004;165:593–600.
- Maggiari F, Forsyth R, Hogendoorn PC et al. The immunophenotype of osteoclasts and macrophage polykaryons. *J Clin Pathol* 2011;64:701–705.
- Arbeitsgemeinschaft K, Becker WT, Dohle J et al. Local recurrence of giant cell tumor of bone after intralesional treatment with and without adjuvant therapy. *J Bone Joint Surg Am* 2008;90:1060–1067.
- Algawahmed H, Turcotte R, Farrokhhyar F et al. High-speed burring with and without the use of surgical adjuvants in the intralesional management of giant cell tumor of bone: A systematic review and meta-analysis. *Sarcoma* 2010;2010:586090.
- Balke M, Schremper L, Gebert C et al. Giant cell tumor of bone: Treatment and outcome of 214 cases. *J Cancer Res Clin Oncol* 2008;134:969–978.
- Kivioja AH, Blomqvist C, Hietaniemi K et al. Cement is recommended in intralesional surgery of giant cell tumors: A Scandinavian Sarcoma Group study of 294 patients followed for a median time of 5 years. *Acta Orthop* 2008;79:86–93.
- van der Heijden L, Dijkstra PD, van de Sande MA et al. The clinical approach toward giant cell tumor of bone. *The Oncologist* 2014;19:550–561.
- van der Heijden L, van de Sande MA, Dijkstra PD. Soft tissue extension increases the risk of local recurrence after curettage with adjuvants for giant-cell tumor of the long bones. *Acta Orthop* 2012;83:401–405.
- Klenke FM, Wenger DE, Inwards CY et al. Giant cell tumor of bone: risk factors for recurrence. *Clin Orthop Relat Res* 2011;469:591–599.
- Neville-Webbe HL, Coleman RE. Bisphosphonates and RANK ligand inhibitors for the treatment and prevention of metastatic bone disease. *Eur J Cancer* 2010;46:1211–1222.
- Mundy GR. Metastasis to bone: Causes, consequences and therapeutic opportunities. *Nat Rev Cancer* 2002;2:584–593.
- Lau CP, Huang L, Wong KC et al. Comparison of the anti-tumor effects of denosumab and zoledronic acid on the neoplastic stromal cells of

giant cell tumor of bone. *Connect Tissue Res* 2013;54:439–449.

18. Lau CP, Wong KC, Huang L et al. A mouse model of luciferase-transfected stromal cells of giant cell tumor of bone. *Connect Tissue Res* 2015;56:493–503.

19. Cheng YY, Huang L, Lee KM et al. Bisphosphonates induce apoptosis of stromal tumor cells in giant cell tumor of bone. *Calcif Tissue Int* 2004;75:71–77.

20. Yang T, Zheng XF, Li M et al. Stimulation of osteogenic differentiation in stromal cells of giant cell tumour of bone by zoledronic acid. *Asian Pac J Cancer Prev* 2013;14:5379–5383.

21. Chang SS, Suratwala SJ, Jung KM et al. Bisphosphonates may reduce recurrence in giant cell tumor by inducing apoptosis. *Clin Orthop Relat Res* 2004;103–109.

22. Balke M, Neumann A, Szuhai K et al. A short-term in vivo model for giant cell tumor of bone. *BMC Cancer* 2011;11:241.

23. Arpornchayanon O, Leerapun T. Effectiveness of intravenous bisphosphonate in treatment of giant cell tumor: A case report and review of the literature. *J Med Assoc Thai* 2008;91:1609–1612.

24. Chaudhary P, Khadim H, Gajra A et al. Bisphosphonate therapy is effective in the treatment of sacral giant cell tumor. *Onkologie* 2011;34:702–704.

25. Gille O, Oliveira Bde A, Guerin P et al. Regression of giant cell tumor of the cervical spine with bisphosphonate as single therapy. *Spine (Phila Pa 1976)* 2012;37:E396–E399.

26. Zhang W, Zhang Y, Li P et al. Administration of sodium ibandronate in the treatment of complicated giant cell tumor of the spine. *Spine (Phila Pa 1976)* 2011;36:E1166–E1172.

27. Fujimoto N, Nakagawa K, Seichi A et al. A new bisphosphonate treatment option for giant cell tumors. *Oncol Rep* 2001;8:643–647.

28. Tse LF, Wong KC, Kumta SM et al. Bisphosphonates reduce local recurrence in extremity giant cell tumor of bone: A case-control study. *Bone* 2008;42:68–73.

29. Xu W, Wang Y, Wang J et al. Long-term administration of bisphosphonate to reduce local recurrence of sacral giant cell tumor after nerve-sparing surgery. *J Neurosurg Spine* 2017;26:716–721.

30. Balke M, Campanacci L, Gebert C et al. Bisphosphonate treatment of aggressive primary, recurrent and metastatic giant cell tumour of bone. *BMC Cancer* 2010;10:462.

31. O'Donnell RJ, Springfield DS, Motwani HK et al. Recurrence of giant-cell tumors of the long bones after curettage and packing with cement. *J Bone Joint Surg Am* 1994;76:1827–1833.

32. Yu X, Xu M, Xu S et al. Clinical outcomes of giant cell tumor of bone treated with bone cement filling and internal fixation, and oral bisphosphonates. *Oncol Lett* 2013;5:447–451.

33. Gouin F, Rochwerger AR, Di Marco A et al. Adjuvant treatment with zoledronic acid after extensive curettage for giant cell tumours of bone. *Eur J Cancer* 2014;50:2425–2431.

34. Kundu ZS, Sen R, Dhiman A et al. Effect of intravenous zoledronic acid on histopathology and recurrence after extended curettage in giant cell tumors of bone: A comparative prospective study. *Indian J Orthop* 2018;52:45–50.

35. Cornelis F, Truchetet ME, Amoretti N et al. Bisphosphonate therapy for unresectable symptomatic benign bone tumors: A long-term prospective study of tolerance and efficacy. *Bone* 2014;58:11–16.

36. Chen KH, Wu PK, Chen CF. Zoledronic acid-loaded bone cement as a local adjuvant therapy for giant cell tumor of the sacrum after intralesional curettage. *Eur Spine J* 2015;24:2182–2188.

37. Nishisho T, Hanaoka N, Miyagi R et al. Local administration of zoledronic acid for giant cell tumor of bone. *Orthopedics* 2015;38:e25–e30.

38. Thomas D, Henshaw R, Skubitz K et al. Denosumab in patients with giant-cell tumour of bone: An open-label, phase 2 study. *Lancet Oncol* 2010;11:275–280.

39. Chawla S, Henshaw R, Seeger L et al. Safety and efficacy of denosumab for adults and skeletally mature adolescents with giant cell tumour of bone: Interim analysis of an open-label, parallel-group, phase 2 study. *Lancet Oncol* 2013;14:901–908.

40. Gaston CL, Grimer RJ, Parry M et al. Current status and unanswered questions on the use of denosumab in giant cell tumor of bone. *Clin Sarcoma Res* 2016;6:15.

41. Ueda T, Morioka H, Nishida Y et al. Objective tumor response to denosumab in patients with giant cell tumor of bone: A multicenter phase II trial. *Ann Oncol* 2015;26:2149–2154.

42. Rutkowski P, Ferrari S, Grimer RJ et al. Surgical downstaging in an open-label phase II trial of denosumab in patients with giant cell tumor of bone. *Ann Surg Oncol* 2015;22:2860–2868.

43. Errani C, Ruggieri P, Asenzio MA et al. Giant cell tumor of the extremity: A review of 349 cases from a single institution. *Cancer Treat Rev* 2010;36:1–7.

44. Mak IW, Evaniew N, Popovic S et al. A translational study of the neoplastic cells of giant cell tumor of bone following neoadjuvant denosumab. *J Bone Joint Surg Am* 2014;96:e127.

45. Shibuya I, Takami M, Miyamoto A et al. In vitro study of the effects of denosumab on giant cell tumor of bone: Comparison with zoledronic acid. *Pathol Oncol Res* 2019;25:409–419.

46. van der Heijden L, van de Sande MA, Hogendoorn PC et al. Neoadjuvant denosumab for extensive giant cell tumor in os ischium: A case report. *Acta Orthop* 2015;86:393–395.

FIGURE AND TABLE

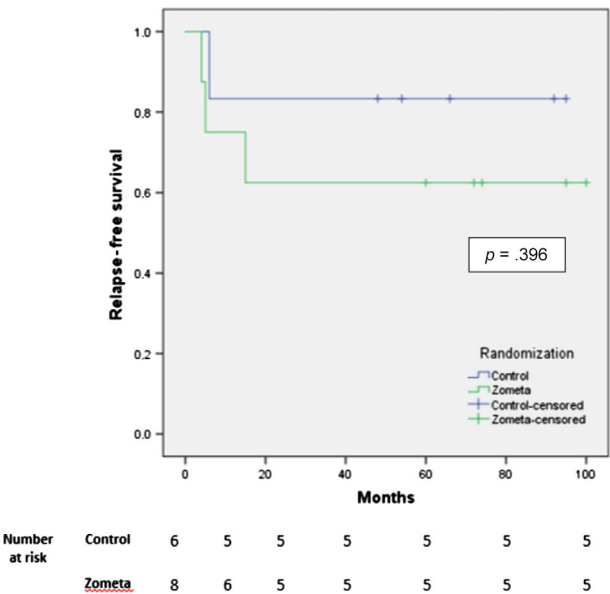

Figure 1. Relapse free survival, Kaplan Meier.

Table 2. Patient, tumor, and treatment characteristics

Characteristic	Total (n = 14), n	Intervention group (n = 8), n	Control group (n = 6), n
Female	6	4	2
Age, median (range), years	36 (19–73)	34 (21–55)	45.5 (19–73)
ECOG performance status 0	5	3	2
ECOG performance status 1	9	5	4
Soft tissue extension	8	5	3
Pathologic fracture	5	2	3
Recurrent GCTB	6	5	1
Localization			
Distal femur	5	3	2
Sacrum	2	1	1
Proximal femur	2	1	1
Fibula	2	1	1
Proximal tibia	1	1	—
Distal tibia	1	1	—
Proximal humerus	1	—	1
Spine	1	1	—
Histological atypia	1	1	—
Surgical treatment			
Curettage	3	1	2
Curettage with local adjuvants	9	6	3
En bloc resection	2	1	1
Local adjuvants with intralesional surgery			
Phenol and PMMA	8	5	3
PMMA	2	2	—
None	5	2	3

Abbreviations: —, none; ECOG, Eastern Cooperative Oncology Group; GCTB, giant cell tumor of bone; PMMA, polymethylmethacrylate.

[Click here to access other published clinical trials.](#)