



Universiteit  
Leiden  
The Netherlands

## Novel imaging strategies in venous thromboembolism

Dam, L.F. van

### Citation

Dam, L. F. van. (2022, January 27). *Novel imaging strategies in venous thromboembolism*. Retrieved from <https://hdl.handle.net/1887/3254464>

Version: Publisher's Version

License: [Licence agreement concerning inclusion of doctoral thesis in the Institutional Repository of the University of Leiden](#)

Downloaded from: <https://hdl.handle.net/1887/3254464>

**Note:** To cite this publication please use the final published version (if applicable).



12

# CHAPTER

## **Clinical and computed tomography characteristics of COVID-19 associated acute pulmonary embolism: A different phenotype of thrombotic disease?**

van Dam LF, Kroft LJM, van der Wal LI, Cannegieter SC,  
Eikenboom J, de Jonge E, Huisman MV, Klok FA

*Thromb Res. 2020 Sep;193:86-89*

## ABSTRACT

*Introduction:* COVID-19 infections are associated with a high prevalence of venous thromboembolism, particularly pulmonary embolism (PE). It is suggested that COVID-19 associated PE represents in situ immunothrombosis rather than venous thromboembolism, although the origin of thrombotic lesions in COVID-19 patients remains largely unknown.

*Methods:* In this study, we assessed the clinical and computed tomography (CT) characteristics of PE in 23 consecutive patients with COVID-19 pneumonia and compared these to those of 100 consecutive control patients diagnosed with acute PE before the COVID-19 outbreak. Specifically, RV/LV diameter ratio, pulmonary artery trunk diameter and total thrombus load (according to Qanadli) were measured and compared.

*Results:* We observed that all thrombotic lesions in COVID-19 patients were found to be in lung parenchyma affected by COVID-19. Also, the thrombus load was lower in COVID-19 patients (Qanadli score -8%, 95% confidence interval [95%CI] -16 to -0.36%) as was the prevalence of the most proximal PE in the main/lobar pulmonary artery (17% versus 47%; -30%, 95%CI -44% to -8.2). Moreover, the mean RV/LV ratio (mean difference -0.23, 95%CI -0.39 to -0.07) and the prevalence of RV/LV ratio >1.0 (prevalence difference -23%, 95%CI -41 to -0.86%) were lower in the COVID-19 patients.

*Conclusion:* Our findings therefore suggest that the phenotype of COVID-19 associated PE indeed differs from PE in patients without COVID-19, fuelling the discussion on its pathophysiology.

## INTRODUCTION

COVID-19 infections are associated with frequent activation of the coagulation system. This so-called COVID-19 coagulopathy has been shown to be predictive of poor outcome and excess mortality.<sup>1-6</sup> Moreover, COVID-19 illness is associated with high rates of venous thromboembolism, particularly acute pulmonary embolism (PE).<sup>7-14</sup> This high rate of venous thromboembolic complications is likely related to the COVID-19 coagulopathy, in combination with well-known strong thrombotic risk factors including inflammation, hypoxia and immobilisation, which all become more pronounced in critically ill patients. Based on autopsy studies, it has been proposed that the inflammatory process in the microcirculation of the lung may cause in situ immunothrombosis.<sup>15,16</sup> This suggests an alternative explanation to the conventional thromboembolic pathomechanism of PE.<sup>17</sup> To investigate this hypothesis, we set out to determine the clinical and computed tomography (CT) characteristics of acute PE in COVID-19 patients and compare these to the characteristics of acute PE in patients without COVID-19 pneumonia.

## METHODS

### *Patients and design*

We included all adult patients admitted to the Leiden University Medical Center (LUMC) with polymerase chain reaction (PCR) proven COVID-19 infection and computed tomography pulmonary angiography (CTPA) proven acute PE between March 19<sup>th</sup> and April 14<sup>th</sup>. Additionally, we studied a convenience control cohort, in whom all radiological parameters had been assessed as part of an ongoing observational study. This control group consisted of 100 consecutive adult patients with CTPA confirmed PE, diagnosed between July 2017 and October 2019 in the LUMC, before the COVID-19 outbreak. In both cases and controls, CTPA was ordered only upon clinically suspected PE. In patients not admitted to the intensive care unit (ICU) and with suspected acute PE, the YEARS algorithm was applied and CTPA was performed only if the D-dimer level was above the threshold.<sup>18</sup> In patients admitted to the ICU and with suspected acute PE, CTPA was directly ordered without prior clinical probability scoring and/or D-dimer testing. This study was approved by the Institutional Review Board of the LUMC for observational studies.

## *Aims of the study*

We aimed to determine the clinical and CT parameters of patients with COVID-19 associated PE, i.e. the reasons for clinical suspicion of PE, the location of the pulmonary emboli in the pulmonary artery tree in general and in relation to COVID-19 affected pulmonary segments, total thrombus load, right to left ventricular diameter ratio (RV/LV ratio) and pulmonary artery trunk diameter. We compared the CT characteristics of acute PE in COVID-19 patients to those assessed in the control cohort.

## *Image acquisition and analysis*

CTPA examinations were performed on a 320-multislice detector row CT scanner (Canon) after iodinated contrast administration. RV/LV ratio, pulmonary artery trunk diameter and total thrombus load for both COVID-19 cases and controls were evaluated by an expert thoracic radiologist (LK) with over 20 years of experience in CTPA reading. The maximum diameters of both the RV and LV were measured in the standard axial view in which the maximal distance between the ventricular endocardium and the interventricular septum perpendicular to the long axis of the heart were assessed. The pulmonary artery trunk was measured at its largest transverse diameter. The thrombus load was assessed by using the Qanadli CT pulmonary artery obstruction index, including 10 lung segments for each lung.<sup>19</sup> For each PE location, ground glass opacities or consolidations were reported as being present or not present for each affected lung segment. Also, the extent of COVID-19 lung lesions by ground-glass opacities and consolidations was visually assessed as percentage of affected lung volume.

Clinical and CT characteristics of PE are described as mean with standard deviation (SD) or median with interquartile range (IQR). We calculated absolute differences in these characteristics between COVID-19 patients and controls with corresponding 95% confidence interval (95%CI). All statistical analyses were performed in SPSS version 25 (IBM, Armonk, NY, USA).

## RESULTS

A total of 23 patients with proven COVID-19 pneumonia and symptomatic CTPA proven PE were included in the study. Their baseline characteristics are shown in **Table 1**. All received pharmacological thromboprophylaxis. The main reason for PE suspicion was lack of clinical improvement in ventilated patients (n=13, 57%), sudden unexpected respiratory deterioration (n=7, 30%), hemodynamic collapse (n=2, 8.7%) and persistent fever of unknown origin (n=1, 4.3%).

In the COVID-19 cohort, the most proximal PE was located in the main/lobar pulmonary artery in 4 (17%) patients, and the most proximal PE was in a segmental artery in 16 (70%) (**Figure 1**). In 3 patients (13%), the PE was limited to subsegmental arteries, and 1 patient had a single subsegmental PE (4.3%). The mean total Qanadli score was 23% (SD 18%). Overall, 426/460 (93%) of the anatomical lung segments in the 23 patients were affected by COVID-19 and the mean percentage of affected lung was 58% (SD 22%). A total of 178/460 (39%) pulmonary artery segments were affected by PE; all pulmonary artery segments with PE were in lung parenchyma with radiological signs of COVID-19 pneumonia. The mean RV/LV ratio was 0.97 (SD 0.15) and the mean pulmonary trunk diameter was 29mm (SD 4.6mm). Six patients had a RV/LV ratio >1.0 (26%).

The control cohort consisted of 100 patients (**Table 1**). The location of the most proximal PE in the COVID-19 patients was less often the main/lobar pulmonary artery than in the control patients (17% versus 47%; -30%, 95%CI -44 to -8.2%). The Qanadli score was lower in the COVID-19 patients (mean difference -8%, 95%CI -16 to -0.13) as was the mean RV/LV ratio (mean difference -0.23, 95%CI -0.39 to -0.07) and the prevalence of RV/LV ratio >1.0 (26% versus 49%; -23%, 95%CI -41 to -0.86%). The mean pulmonary trunk diameter was comparable between cases and controls.

## DISCUSSION

Our findings suggest that the PE phenotype in patients with COVID-19 is different from PE patients without COVID-19 pneumonia. Specifically, in COVID-19 patients, the thrombotic lesions were more distributed in the peripheral arteries of the lung, total clot burden was lower and the mean RV/LV ratio and prevalence of RV/LV ratio > 1 were lower.

Differences between patients with COVID-19 associated PE and the control patients related to thrombosis risk (e.g. sex or BMI) may explain our observations. The relatively small sample size did not allow performing multivariate analyses to adjust for these differences. Nevertheless, sex and BMI have been shown not to be associated with clot burden or distribution in previous studies so we feel this explanation is less likely.<sup>20</sup> It is however possible that prophylactic anticoagulation, which was prescribed in all COVID-19 patients, and a shorter diagnostic delay may have influenced the radiological parameters of the PE. An alternative explanation is that in situ immunothrombosis indeed plays a role in the pathophysiology of COVID-19 associated PE. Alveolar injury and the inflammatory storm caused by COVID-19 pneumonia as well as disruption of the thrombo-protective state of the pulmonary vascular endothelial cells contribute to profound small vessel thrombus formation.<sup>15,16,20</sup> Even so, since 93% of lung segments was affected by infection, a 'true' association between location of the thrombotic and COVID-19 lesions could not be established, simply because unaffected segments were hardly present. The markedly higher D-dimer levels in COVID-19 patients with PE nonetheless underline the extreme coagulopathy and pro-thrombotic state associated with COVID-19 infection. The absence of clinical signs of deep vein thrombosis (DVT) in the COVID-19 patients may also support the concept of in situ immunothrombosis, although the prevalence of clinical signs of DVT was equally low in the control group. Importantly, the fact that the majority of PEs was located in the segmental arteries and 17% even centrally in the pulmonary artery tree is strongly compatible with the conventional thromboembolic origin of PE. This was also seen in previous publications in which COVID-19 associated PE was located in the central/lobar pulmonary artery in 44-56% of the cases.<sup>22,23</sup> Our findings are in line with histologic findings in autopsy studies where multiple thrombi in small to mid-sized pulmonary arteries were observed supporting the concept of immunothrombosis.<sup>21,24</sup> The observation by others that the incidence of DVT in COVID-19 patients was high upon screening also suggests that the conventional thromboembolic origin of PE plays indeed a role in COVID-19 associated PE.<sup>9, 25</sup> Of note, increased prevalence of PE and not of DVT has been described before in pulmonary conditions such as COPD and pneumonia.<sup>26</sup>

The main limitations of our study include the relatively small sample size and the lack of screening ultrasonograms of the leg veins. Furthermore, selection bias may have occurred as the threshold for PE screening may have been lower in COVID-19 patients than in the control group resulting in less extensive PE in the COVID-19 patients. Another limitation may be that blinded CT assessment by the



radiologist was not possible as typical COVID-19 lesions can be seen in patients with COVID-19 infection.

Our data suggest that the phenotype of PE in COVID-19 patients may be different from the PE phenotype in patients without COVID-19 pneumonia. Since pulmonary emboli in COVID-19 associated PE patients are more located in the peripheral lung segments and are less extensive compared to PE in patients without COVID-19, COVID-19 associated PE more likely represents a combination of thromboembolic disease and in situ thrombosis. Further investigations, including laboratory studies, are needed to explore the true causal relation between COVID-19 pneumonia and PE or in situ immunothrombosis. Exact knowledge of the origin of PE in COVID-19 patients has important therapeutic consequences since the effect of (prophylactic) anticoagulation on in situ thrombosis is largely unknown.

**Table 1.** Characteristics of pulmonary embolism (PE) patients with and without COVID-19

	PE patients <i>with</i> COVID-19 (n = 23)	PE patients <i>without</i> COVID-19 (n = 100)
<i>Characteristics and venous thromboembolism (VTE) risk factors</i>		
Mean age (±SD) – years	63 (6.4)	62 (16)
Male sex – n (%)	16 (70)	53 (53)
Previous VTE – n (%)	1 (4)	17 (17)
Active malignancy – n (%)	1 (4)	27 (27)
Trauma/surgery during the past 4 weeks – n (%)	0 (0)	22 (22)
<i>Clinical presentation</i>		
Chest tightness – n (%)	0/4 (0)*	25 (25)
Pleural pain – n (%)	0/4 (0)*	55 (55)
Dyspnea – n (%)	3/4 (75)*	82 (82)
Hemoptysis – n (%)	0 (0)	6 (6.0)
Clinical signs of deep vein thrombosis	0 (0)	6 (6.0)
D-dimer results (ng/mL) – median (IQR)	7551 (3852-10,005)	2637 (3345-4998)
Hemodynamic unstable at diagnosis – n (%)	2 (8.7)	6 (6.0)
Reperfusion therapy – n (%)	1 (4.3)	5 (5.0)
>24 hours supplemental oxygen therapy– no (%)	23 (100)	25 (25)
Intensive care admission – no (%)	20 (87)	8 (8.0)
<i>Radiological presentation</i>		
Most proximal anatomic location		
Main/lobar	4 (17)	38 (38)
Segmental	16 (70)	41 (41)
Subsegmental	3 (13)	11 (11)
Qanadli score (%) – mean (SD)	23 (18)	31 (17)
Right ventricle diameter (mm) – mean (SD)	43 (8.0)	45 (9.9)
Left ventricle diameter (mm) – mean (SD)	44 (7.0)	41 (8.9)
RV/LV ratio – mean (SD)	0.97 (0.15)	1.2 (0.38)
Pulmonary artery trunk diameter (mm) – mean (%)	29 (4.6)	28 (4.7)

\*Only for non-sedated non-intubated patients.

**Figure 1:** CT-pulmonary angiography: A and B: 54-year-old male patient with COVID-19 pneumonia, axial CT images in 3 mm reconstructions at upper and lower lung levels showing typical COVID-19 lesions with bilateral patchy ground-glass opacities and consolidations in predominantly peripheral distribution. The pulmonary involvement of COVID-19 lesions was 50% of lung volume. C and D: 69-year-old female patient with COVID-19 pneumonia, axial CT images in 1 mm reconstructions. Soft tissue setting showing thrombus in the right lower lobe segmental pulmonary arteries (arrows, C). Lung setting showing extensive pulmonary interstitial- and subpleural consolidation in both lungs (D), predominantly in the dependent areas but not related with presence (right lung) or absence (left lung) of visible pulmonary thrombus



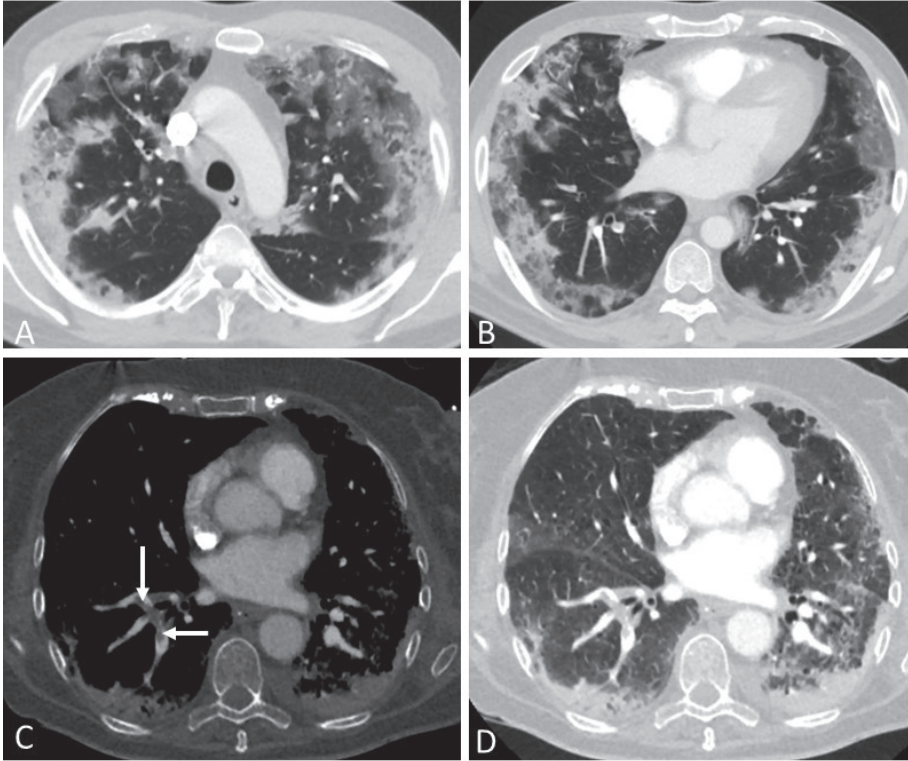

## REFERENCES

1. Chen T, Wu D, Chen H, Yan W, Yang D, Chen G, et al. Clinical characteristics of 113 deceased patients with coronavirus disease 2019: retrospective study. *Bmj*. 2020;368:m1091.
2. Guan WJ, Ni ZY, Hu Y, Liang WH, Ou CQ, He JX, et al. Clinical Characteristics of Coronavirus Disease 2019 in China. *The New England journal of medicine*. 2020.
3. Wang D, Hu B, Hu C, Zhu F, Liu X, Zhang J, et al. Clinical Characteristics of 138 Hospitalized Patients With 2019 Novel Coronavirus-Infected Pneumonia in Wuhan, China. *Jama*. 2020.
4. Zhou F, Yu T, Du R, Fan G, Liu Y, Liu Z, et al. Clinical course and risk factors for mortality of adult inpatients with COVID-19 in Wuhan, China: a retrospective cohort study. *Lancet*. 2020;395(10229):1054-62.
5. Connors JM, Levy JH. Thromboinflammation and the hypercoagulability of COVID-19. *Journal of thrombosis and haemostasis : JTH*. 2020.
6. Ranucci M, Ballotta A, Di Dedda U, Bayshnikova E, Dei Poli M, Resta M, et al. The procoagulant pattern of patients with COVID-19 acute respiratory distress syndrome. *Journal of thrombosis and haemostasis : JTH*. 2020.
7. Helms J ea. High risk of thrombosis in patients in severe SARS-CoV-2 infection: a multicenter prospective cohort study. *Intensive Care Medicine*. 2020;DOI: 10.1007/s00134-020-06062-x.
8. al. LCe. Venous and arterial thromboembolic complications in COVID-19 patients admitted to an academic hospital in Milan, Italy. *Thromb Res* 2020; <https://doi.org/10.1016/j.thromres.2020.04.024>.
9. Llitjos JF, Leclerc M, Chochois C, Monsallier JM, Ramakers M, Auvray M, et al. High incidence of venous thromboembolic events in anticoagulated severe COVID-19 patients. *Journal of thrombosis and haemostasis : JTH*. 2020.
10. Middeldorp, S.; Coppens, M.; van Haaps, T.F.; Foppen, M.; Vlaar, A.P.; Muller, M.C.; Bouman, C.C.; Beenen, L.F.; Kootte, R.S.; Heijmans, J.; Smits, L.P.; Bonta, P.I.; van Es, N. Incidence of Venous Thromboembolism in Hospitalized Patients with COVID-19. *Preprints* 2020, 2020040345 (doi: 10.20944/preprints202004.0345.v1).
11. Thomas W, et al. Thrombotic complications of patients admitted to intensive care with COVID-19 at a teaching hospital in the United Kingdom. *Thromb Res* 2020, <https://doi.org/10.1016/j.thromres.2020.04.028>.
12. Ciavarella A et al. Where do we stand with antithrombotic prophylaxis in patients with COVID-19? *Thromb Res* 2020, [doi.org/10.1016/j.thromres.2020.04.023](https://doi.org/10.1016/j.thromres.2020.04.023).
13. Klok FA, Kruip M, van der Meer NJM, Arbous MS, Gommers D, Kant KM, et al. Incidence of thrombotic complications in critically ill ICU patients with COVID-19. *Thromb Res*. 2020.

14. Al-Ani F, Lazo-Langner A. Thrombosis risk associated with COVID-19 infection. A scoping review. *Thrombosis Research*. 2020.
15. Fox SE, Akmatbekov A, Harbert JL, Li G, Brown JQ, Vander Heide RS. Pulmonary and Cardiac Pathology in Covid-19: The First Autopsy Series from New Orleans. 2020:2020.04.06.20050575.
16. Xu Z, Shi L, Wang Y, Zhang J, Huang L, Zhang C, et al. Pathological findings of COVID-19 associated with acute respiratory distress syndrome. *The Lancet Respiratory medicine*. 2020;8(4):420-2.
17. Huisman MV, Barco S, Cannegieter SC, Le Gal G, Konstantinides SV, Reitsma PH, et al. Pulmonary embolism. *Nature reviews Disease primers*. 2018;4:18028.
18. van der Hulle T, Cheung WY, Kooij S, Beenen LFM, van Bommel T, van Es J, et al. Simplified diagnostic management of suspected pulmonary embolism (the YEARS study): a prospective, multicentre, cohort study. *Lancet*. 2017;390(10091):289-97.
19. Qanadli SD, El Hajjam M, Vieillard-Baron A, Joseph T, Mesurole B, Oliva VL, et al. New CT index to quantify arterial obstruction in pulmonary embolism: comparison with angiographic index and echocardiography. *AJR American journal of roentgenology*. 2001;176(6):1415-20.
20. El-Menyar A, Nabir S, Ahmed N, Asim M, Jabbour G, Al-Thani H. Diagnostic implications of computed tomography pulmonary angiography in patients with pulmonary embolism. *Ann Thorac Med*. 2016;11(4):269-76.
21. Ackermann M, Verleden SE, Kuehnel M, Haverich A, Welte T, Laenger F, et al. Pulmonary Vascular Endothelialitis, Thrombosis, and Angiogenesis in Covid-19. *N Engl J Med*. 2020.
22. Poyiadji N, Cormier P, Patel PY, Haded MO, Bhargava P, Khanna K, et al. Acute Pulmonary Embolism and COVID-19. *Radiology*. 2020:201955.
23. Leonard-Lorant I, Delabranche X, Severac F, Helms J, Pauzet C, Collange O, et al. Acute Pulmonary Embolism in COVID-19 Patients on CT Angiography and Relationship to D-Dimer Levels. *Radiology*. 2020:201561.
24. Lax SF, Skok K, Zechner P, Kessler HH, Kaufmann N, Koelblinger C, et al. Pulmonary Arterial Thrombosis in COVID-19 With Fatal Outcome: Results From a Prospective, Single-Center, Clinicopathologic Case Series. *Ann Intern Med*. 2020.
25. Wichmann D, Sperhake JP, Lütgehetmann M, Steurer S, Edler C, Heinemann A, et al. Autopsy Findings and Venous Thromboembolism in Patients With COVID-19. *Ann Intern Med*. 2020.
26. van Langevelde K, Flinterman LE, van Hylckama Vlieg A, Rosendaal FR, Cannegieter SC. Broadening the factor V Leiden paradox: pulmonary embolism and deep-vein thrombosis as 2 sides of the spectrum. *Blood*. 2012;120(5):933-46.

