



Universiteit
Leiden
The Netherlands

The stressed brain - discovering the neural pathways to risk and resilience

Werff, S.J.A. van der

Citation

Werff, S. J. A. van der. (2017, January 10). *The stressed brain - discovering the neural pathways to risk and resilience*. Retrieved from <https://hdl.handle.net/1887/45136>

Version: Not Applicable (or Unknown)

License: [Licence agreement concerning inclusion of doctoral thesis in the Institutional Repository of the University of Leiden](#)

Downloaded from: <https://hdl.handle.net/1887/45136>

Note: To cite this publication please use the final published version (if applicable).

Cover Page



Universiteit Leiden



The handle <http://hdl.handle.net/1887/45136> holds various files of this Leiden University dissertation.

Author: Werff, S.J.A. van der

Title: The stressed brain - discovering the neural pathways to risk and resilience

Issue Date: 2017-01-10



Chapter 3

Smaller grey matter volumes in the anterior cingulate cortex and greater cerebellar volumes in patients with long-term remission of Cushing's disease: a case-control study

Cornelie D. Andela, Steven J.A. van der Werff, J. Nienke Pannekoek,
Susan M. van den Berg, Onno C. Meijer, Mark A. van Buchem,
Serge A.R.B. Rombouts, Roos C. van der Mast, Johannes A. Romijn,
Jitske Tiemensma, Nienke R. Biermasz, Nic J.A. van der Wee,
Alberto M. Pereira

European journal of endocrinology, 2013, 169, 811-819

Abstract

Background

Patients with long-term remission of Cushing's disease (CD) have persistent psychological and cognitive impairments. It is unknown whether, and to what extent, these impairments are accompanied by structural abnormalities in the brain. We aim to investigate structural changes in the brain in patients with predominantly long-term remission of CD and to examine whether these changes are associated with psychological and cognitive dysfunction and clinical severity.

Design

A cross-sectional, case–control study.

Methods

In 25 patients with predominantly long-term remission of CD and 25 matched healthy controls, grey matter volumes in the regions of interest (hippocampus, amygdala, and anterior cingulate cortex (ACC)) and in the whole brain were examined, using 3T magnetic resonance imaging and a voxel-based morphometry approach. Psychological and cognitive functioning were assessed using validated questionnaires and clinical severity was assessed using the Cushing's syndrome severity index.

Results

Compared with controls, patients had smaller grey matter volumes of areas in the ACC (on average 14%, $P<0.05$) and greater volume of the left posterior lobe of the cerebellum (on average 34%, $P<0.05$). As expected, patients with remitted CD reported more depressive symptoms ($P=0.005$), more anxiety ($P=0.003$), more social phobia ($P=0.034$), more apathy ($P=0.002$), and more cognitive failure ($P=0.023$) compared with controls, but the differences in grey matter volumes were not associated with psychological or cognitive measures, nor with clinical severity.

Conclusion

Patients with predominantly long-term remission of CD showed specific structural brain abnormalities, in the presence of psychological dysfunction. Our data form a basis for future work aimed at elucidating the relation of the structural brain abnormalities and the sustained psychological deficits after long-term exposure to high cortisol levels.

Introduction

Cushing's disease (CD) is caused by excessive endogenous cortisol exposure (Newell-Price et al., 2006). After successful surgical correction of hypercortisolism, the physical, psychological, and cognitive symptoms improve substantially (Starkman et al., 1986; Dorn et al., 1997). However, despite curative treatment of the adenomas per se, multiple physical, psychological, and cognitive complaints may persist and morbidity and mortality remain increased even in the case of long-term remission (Pereira et al., 2010; Feelders et al., 2012).

Cortisol is the main hormonal mediator of the stress response and acts via stimulation of both the mineralocorticoid receptor (MR) and glucocorticoid receptor (GR) in the CNS. Hypothalamic-pituitary-adrenal (HPA)-axis activity is regulated by limbic structures such as the hippocampus and amygdala and the anterior cingulate cortex (ACC; (de Kloet et al., 2005). These areas are also important target areas for glucocorticoid hormones via activation of MR and GR. In accordance, long-term exposure to elevated cortisol levels has been linked to functional and structural changes of these limbic structures both in humans and preclinical studies (Cerqueira et al., 2005; McEwen et al., 2012). For example, prolonged cortisol elevations predict memory dysfunction and reduced volume of the hippocampus and ACC during aging (Lupien et al., 1998; MacLulich et al., 2006). Moreover, in patients with Cushing's syndrome, hypercortisolism was associated with smaller hippocampal volumes and overall brain atrophy (Starkman et al., 1992; Simmons et al., 2000; Bourdeau et al., 2002), with increasing hippocampal volumes and improving emotional and cognitive functioning after correction of hypercortisolism (Starkman et al., 1999; Bourdeau et al., 2002; Starkman et al., 2003; Hook et al., 2007; Starkman et al., 2007; Toffanin et al., 2011).

To date, the long-term effects of chronic overexposure to cortisol, such as in CD, on the brain has been evaluated in only one study (Resmini et al., 2012). In that study, focusing on memory function and hippocampal volume in 33 patients with Cushing's syndrome and 34 matched healthy controls, no overall differences in hippocampal volume between patients and controls were found. However, there was a considerable heterogeneity within the patient group in terms of disease status and treatment. Both patients with active CD and patients with CD in remission, with either pituitary or adrenal disease, were included and analyzed as one group, precluding definite conclusions (Resmini et al., 2012). Furthermore, volumetric

analyses were limited to the hippocampus and did not include other brain regions known to be important in emotional and cognitive functioning.

Recently, we performed a large cross-sectional study in a well-characterized cohort of patients with long-term biochemical remission, i.e. successful treatment for CD. We found a decreased quality of life (van Aken et al., 2005; Tiemensma et al., 2011), a higher prevalence of psychopathology (e.g. depression, anxiety, and apathy) (Tiemensma et al., 2010a), maladaptive personality traits (Tiemensma et al., 2010a), and subtle cognitive impairments (Tiemensma et al., 2010b), despite long-term cure. The results of these studies suggest irreversible effects of longer periods with glucocorticoid excess on brain function and possibly brain structure. These findings were associated with clinical characteristics (e.g. hydrocortisone dependency).

The primary aim of the present cross-sectional study was to investigate whether this cohort of patients with predominantly long-term biochemical remission of pituitary-dependent CD shows structural brain abnormalities, using a voxel-based morphometry approach. In particular, given the results of our previous study, we aimed to evaluate structural changes in important cerebral regions of the limbic system, i.e. the hippocampus, the amygdala, and also in a cerebral key region for both cognitive and emotional functioning: the ACC. Furthermore, we performed an explorative whole brain analysis to detect possible structural changes in areas outside these a priori defined regions of interest (ROI). In addition, we aimed to explore associations between structural changes and measures of psychological and cognitive dysfunction and to take clinical characteristics, such as hydrocortisone dependency, into account.

Methods

Subjects

All patients in long-term remission of CD of pituitary origin, monitored at our institute (n=49) and between 18 and 60 years of age, were invited by letter and those who did not respond were contacted by phone. The response rate was 96% and 31 patients were screened for eligibility. Exclusion criteria were (history of) drug or alcohol abuse, neurological problems, contraindications for undergoing a magnetic resonance imaging (MRI) scan, and left-handedness. A total of 25 CD patients and 25 matched healthy controls were included in this study. All CD patients had been treated by transsphenoidal surgery, two patients (8%) additionally underwent

bilateral adrenalectomy, whereas six patients (24%) had received additional radiotherapy. One patient (4%) used antidepressants. Healthy controls were pair-wise matched for gender, age, and education and recruited by advertisements in grocery stores and via Internet. Inclusion criteria for healthy controls were aged between 18 and 60 years, right-handedness, no current or prior drug or alcohol abuse, no present and past history of psychiatric or neurological disorders, no use of psychotropic medication, and no contraindications for MRI scanning.

The diagnosis of CD had been confirmed in all patients. Adrenocorticotrophic hormone (ACTH)-dependent Cushing's syndrome had been diagnosed based on internationally agreed guidelines, with clinical manifestations and positive biochemical tests, including increased urinary excretion rates of free cortisol, decreased overnight suppression by dexamethasone (1 mg), and elevated midnight salivary cortisol values. Cure of CD had been achieved by transsphenoidal surgery and, if necessary, followed by repeated surgery and/or postoperative radiotherapy. Cure of CD was defined by normal overnight suppression of plasma cortisol levels (<50 nmol/l) after administration of dexamethasone (1 mg) and normal 24-h urinary excretion rates of cortisol (<220 nmol/24 h). Hydrocortisone independency was defined as a normal cortisol response to corticotrophin-releasing hormone (CRH) or insulin tolerance test (>500 nmol/l). Patients were followed at our department with yearly intervals, and pituitary hormone substitution was prescribed in accordance with the results of the yearly evaluation. In patients who were glucocorticoid dependent after treatment, recovery of the pituitary–adrenal axis was tested twice a year. The dose of hydrocortisone was on average 20 mg/day divided into two to three dosages. After withdrawal of hydrocortisone replacement for 24 h, a fasting morning blood sample was taken for the measurement of serum cortisol concentrations. Patients with serum cortisol concentration <120 nmol/l were considered to have ongoing glucocorticoid dependency, and hydrocortisone treatment was restarted. Patients with serum cortisol levels of 120–500 nmol/l were tested by ACTH stimulation tests (250 μ g). A normal response to ACTH stimulation was defined as a stimulated cortisol >550 nmol/l. When the cortisol response to ACTH was normal, patients were tested by insulin tolerance test (ITT) or CRH stimulation test. When cortisol responses to these tests were <550 nmol/l, hydrocortisone treatment was restarted. Evaluation of growth hormone (GH) deficiency was done by insulin-tolerance test or arginine–GHRH test only in patients under the age of 70 years and only after at least 2 years of remission. Patients with an inadequate stimulation of GH by one of these tests were treated with recombinant human GH, aiming at insulin-like growth factor 1 levels between 0 and +2 S.D. values. In addition, the twice-

yearly evaluation consisted of measurement of free thyroxine and testosterone levels (in male patients). If results were below the lower limit of the respective reference ranges, L-thyroxine and/or testosterone substitution was started. In the case of amenorrhea and low estradiol levels in premenopausal women, estrogen replacement was provided. Persistent cure of CD was documented by normal values of a dexamethasone (1 mg) suppression test, urinary cortisol excretion rates, and midnight salivary cortisol levels before participation in the current study.

The estimated duration of disease was determined through patients' history by looking for the earliest physical/somatic signs. Duration of remission was calculated from the date of curative transsphenoidal surgery, or in case of persistent disease, from the date of normalization of biochemical tests after postoperative radiotherapy. Patient and treatment characteristics were collected from the patient records. Written informed consent was obtained from all participants before the clinical assessment and the MRI-scan session. Our institutional review board approved the study protocol. This study was in accordance with the principles of the declaration of Helsinki.

Study design

We scheduled a single study visit of 2 h for MRI scanning (60 min) and an interview for the evaluation of the clinical data and the assessment of psychological and cognitive functioning. Scan sessions took place between 0900 and 1200 h. After the examination, participants were asked to complete several self-rating questionnaires at home for the assessment of psychopathology and cognitive functioning and to return them within a week.

Assessment of psychopathology and cognitive functioning

Presence and severity of depressive symptoms were evaluated using the Montgomery-Åsberg Depression Rating Scale (MADRS; (Montgomery and Asberg, 1979; Snaith et al., 1986), which was the only scale that was assessed by the interviewer, and the Inventory of Depression Symptomatology (IDS; (Rush et al., 1996). Anxiety was evaluated using the Beck Anxiety Inventory (BAI; (Beck et al., 1988) and the Fear Questionnaire (FQ; (Marks and Mathews, 1979). Apathy and irritability were assessed using the Apathy Scale (AS) and the Irritability Scale (IS) respectively (Starkstein et al., 2001; Chatterjee et al., 2005). The Cognitive Failures Questionnaire (CFQ) was used to assess failures in perception, memory, and motor function (Broadbent et al., 1982).

Cushing's syndrome severity index

The Cushing's syndrome severity index (CSI; (Sonino et al., 2000) was used to assess current severity of symptoms and to retrospectively estimate (clinical) severity at the time of active disease. The CSI contains eight clinical features and can be scored on a 3-point scale, ranging from 0 to 2. A higher total score on the CSI indicates greater severity, with a range of 0–16. The information necessary for completing this index was derived from clinical history and medical files. Two raters, who reached consensus on each feature in case of discrepancy, scored the CSI. For the active phase, the CSI was scored retrospectively. The current score was evaluated based on the last yearly evaluation. The total score of the active phase and the total score of the remission phase were used in the analyses.

MRI data acquisition

Images were acquired on a Philips 3T MRI system (Philips Healthcare, Best, The Netherlands; software version 3.2.1). A SENSE-32 channel head coil was used for radio frequency transmission and reception. For each subject, anatomical images were obtained using a sagittal three-dimensional gradient-echo T1-weighted sequence (repetition time=9.8 ms, echo time=4.6 ms, matrix size 256×256, voxel size 1.17×1.17×1.2 mm, 140 slices, scan duration 4:56 min) as part of a larger imaging protocol. A neuroradiologist, blinded for the clinical details of the subjects, examined all anatomical images. Apart from incidental age-related white matter hyperintensities and effects of the post-transsphenoidal surgery in the perisellar area, no other macroscopic abnormalities were observed in the patients and controls.

Statistical analyses and data preprocessing

The first analysis comprised the voxel-based comparison of grey matter volumes in the ROI (i.e. hippocampus, amygdala, and ACC) and across the whole brain between patients with predominantly long-term remission of CD and their matched healthy controls. Structural data were analyzed with FSL-VBM, a voxel-based morphometry style analysis (FMRIB's Software Library; (Smith et al., 2004). First, structural images were brain-extracted and grey matter-segmented (Zhang et al., 2001). The resulting grey matter partial volume images were then aligned to MNI-152 (T1 standard brain average over 152 subjects; Montreal Neurological Institute, Montreal, QC, Canada) standard space, using affine registration (Jenkinson et al., 2002), followed by nonlinear registration. The resulting images of all participants were averaged to create a study-specific template, to which the native grey matter images were then nonlinearly reregistered.

The Jacobian of the warp field obtained in this registration reflects the voxel-wise relative volume change between the original and the study-specific template. In order to correct for local expansion or contraction, the registered partial volume images were then modulated by dividing by the Jacobian of the warp field. The modulated segmented images were then smoothed with an isotropic Gaussian kernel with a sigma of 3 mm. The Gaussian outputs a weighted average of each voxel's neighborhood, with the average weighted more toward the value of the centrally located voxels. The application of this type of smoothing reduces the noise in the data substantially.

The Harvard–Oxford Cortical and Subcortical Structural Atlases implemented in FSL were used to create masks for our ROI: the bilateral hippocampus, the bilateral amygdala, and the ACC. Probability range was set to 50–100% for all three structures. The study-specific template was then applied to this mask to create a study-specific template of the grey matter values in the ROI only. Finally, groups were compared using a general linear model (GLM) including age, gender, and level of education as confound regressors. A voxel-wise GLM was applied using permutation-based (5000 permutations) non-parametric testing, correcting for multiple comparisons across space. First, groups were compared in our ROI, using the created mask. Second, an exploratory whole brain VBM analysis was done using the study-specific grey matter image as a mask to investigate whether any unpredicted differences existed between CD patients and controls. To explore possible differences between patients with hydrocortisone substitution ($n=13$) and patients without substitution ($n=12$), these two steps were repeated contrasting these two groups. Threshold-free Cluster Enhancement was used for finding clusters in the data (Smith and Nichols, 2009), with thresholds for both the ROI comparison as well as the whole brain analysis set on $P<0.05$ corrected. In addition to the VBM analysis, we used FMRIB's integrated registration and segmentation tool (FIRST) to perform an automated segmentation of the amygdala and the hippocampus, allowing both shape and volume analyses.

The second analysis compared patients with predominantly long-term remission of CD and their matched healthy controls on measures of psychological and cognitive functioning. Data from questionnaires were analyzed using SPSS for Windows version 20.0 (SPSS, Inc.). All data are presented as numbers and percentages, means and S.D.s, or median and interquartile range (IQR). The assumption of normal distribution was tested using the Kolmogorov–Smirnov test and the assumption of equal variances with a Levene's test. With respect to psychological and cognitive functioning, normally distributed continuous variables between patients and

matched controls were compared using t-tests, and non-normally distributed continuous variables (MADRS, IDS, BAI, FQ, AS, and CFQ) using Mann–Whitney U tests. Considering the overlap in phenomenology assessed by the questionnaires, a strict correction for multiple testing might be too conservative, therefore all tests were two-sided with $P < 0.05$ uncorrected.

A third analysis was conducted in the patient group. In this analysis, we examined voxel-wise correlations of behavioural and clinical characteristics with grey matter volume in the areas resulting from the ROI analysis and the whole brain analysis. The possible influence of radiotherapy could not be properly examined, considering the small number of patients that had received radiotherapy. The level of significance was set at $P < 0.05$.

Results

Patient characteristics

As expected, patients and matched healthy controls did not differ in age, gender, or education. The mean estimated duration of active disease was 7.9 ± 7.9 years (range 0.8–37.0). The mean duration of remission was 11.2 ± 8.2 years (range 0.8–29.4). Hydrocortisone replacement therapy was given to 13 patients (52%). The mean CSI score during active disease was 8.1 ± 2.0 and 2.5 ± 1.5 at the time of evaluation (i.e. long-term remission; Table 1).

Table 1. Clinical characteristics of patients with predominantly long-term remission of Cushing's disease (n=25). Data are presented as mean±S.D. or number (%) or by median IQR.

	CD patients (n=25)	Matched controls (n=25)	P value
Gender (male/female)	4/21	4/21	1.000 ^a
Age (years)	45 ± 8	47±7	0.471 ^b
Education			0.946 ^a
Low	6 (24%)	6 (24%)	
Medium	12 (48%)	11 (44%)	
High	7 (28%)	8 (32%)	
Surgery			
Transsphenoidal adenomectomy	25 (100%)		
Bilateral adrenalectomy	2 (8%)		
Radiotherapy	6 (24%)		
Disease duration (years)	7.9 ± 7.9		
Duration of remission (years)	11.2 ± 8.2		
Hypopituitarism			
Any axis	14 (56%)		
GH	10 (40%)		
LH/FSH	9 (36%)		
TSH	10 (40%)		
ADH	3 (12%)		
Hydrocortisone substitution	13 (52%)		
Hydrocortisone dose (mg/d)	20.0 (0.0 – 20.0)		
Clinical severity index			
Active phase, total	8.1 ± 2.0		
Remission phase, total	2.5 ± 1.5		

P values were tested with: ^aChi-square test and ^bindependent-sample t-test.

ROI analyses

The VBM analysis, in patients in with predominantly long-term remission of CD, showed smaller grey matter volumes in a large part of the bilateral ACC in comparison with controls. Closer examination of the data revealed that the patients had an average of 14% smaller grey matter volumes in the ACC compared with matched healthy controls. There were no grey matter volume differences in the bilateral hippocampus and amygdala (Fig. 1A). We observed no greater grey matter volumes in any of the ROIs in CD patients compared with controls. Furthermore, within the patient group no differences were found in grey matter volumes between patients with hydrocortisone substitution and patients without substitution. The FIRST analysis showed similar results, with no differences in both shape and volume of the bilateral amygdala and bilateral hippocampus, between patients and controls.

Figure 1. VBM analysis results



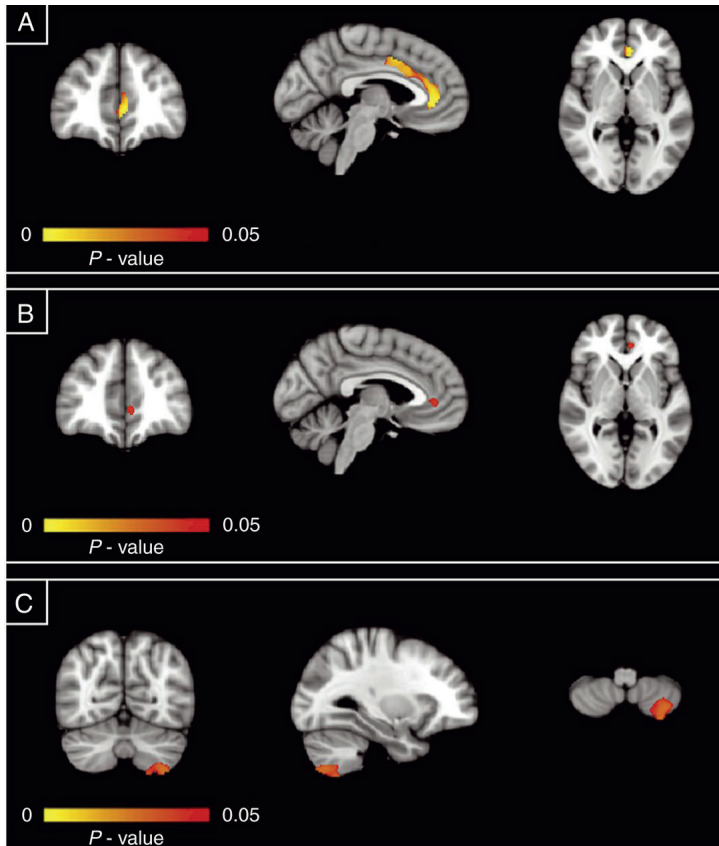

(A) Results of regions of interest analysis, with lesser grey matter volumes in patients than that in controls ($P < 0.05$; 617 voxels, 2mm isotropic). (B) Results of whole brain analysis with lesser grey matter volumes in patients than that in controls ($P < 0.05$; 37 voxels, 2mm isotropic). (C) Results of whole brain analysis with lesser grey matter volumes in patients than that in controls ($P < 0.05$; 323 voxels, 2mm isotropic). Effects are presented on the MNI-152 1mm standard brain at a threshold of $P < 0.05$. Coordinates are $x = -4$, $y = 42$, and $z = 0$ for (A and B) and $x = -29$, $y = -66$, and $z = -56$ for (C). The left hemisphere corresponds with the right side of the image.

Whole brain analysis

Patients with predominantly long-term remission of CD showed smaller grey matter volumes in the left perigenual region (Brodmann's area between BA 32 and BA 12) of the ACC, compared with controls (Fig. 1B). Greater grey matter volumes were found in the posterior lobe of the left cerebellum in CD patients compared with controls (Fig. 1C). On average patients showed 34% larger grey matter volumes in

the left posterior lobe of the cerebellum compared with controls ($P<0.05$). When the threshold was lowered to $P<0.10$, an additional similar effect was observed in grey matter volumes of the right posterior lobe of the cerebellum. Within the patient group, no differences were found in grey matter volumes between patients with hydrocortisone substitution and patients without substitution.

Psychopathology and cognitive functioning among patients and controls

Table 2 shows that patients with predominantly long-term remission of CD had more depressive symptoms ($P<0.005$) compared with controls, as assessed with the MADRS and the IDS. The mean total score on the MADRS was 6.3, indicating mild depressive symptoms. Furthermore, CD patients experienced more anxiety ($P=0.003$), more social phobia ($P=0.034$), and a greater degree of apathy ($P=0.002$), with 44% of patients having a score of 14 or higher, which is indicative of clinically relevant apathy. On the IS, 36% of the patients had a score of 14 or higher, which is indicative of clinically relevant irritability. In addition, CD patients reported more cognitive failure ($P=0.023$) compared with controls. No other significant between-group differences were found. Within the patient group, no significant differences were found in psychopathology and cognitive functioning between patients with hydrocortisone substitution and patients without substitution.

Table 2. Psychopathology and cognitive failure questionnaires: patients with predominantly long-term remission of Cushing’s disease vs. matched controls. Data are presented as mean ± SD or number (%).			
	Cushing’s disease (n = 25)	Matched controls (n = 25)	P value
MADRS	6.3 ± 5.5	1.4 ± 1.8	0.000^b
Inventory depression scale (IDS)	46.8 ± 13.0	36.3 ± 5.8	0.005^b
Beck Anxiety inventory (BAI)	28.4 ± 5.7	24.0 ± 3.1	0.003^b
Fear Questionnaire (FQ)	24.5 ± 17.4	14.2 ± 10.0	0.051 ^b
agoraphobia subscale	6.1 ± 7.9	3.4 ± 4.7	0.477 ^b
blood injury phobia subscale	6.2 ± 8.3	3.2 ± 4.1	0.118 ^a
social phobia subscale	12.2 ± 8.0	7.6 ± 4.9	0.034^b
Irritability scale (IS)	12.1 ± 8.7	8.0 ± 6.1	0.066 ^a
Total score > 14	9 (36%)	6 (24%)	
Apathy scale (AS)	13.6 ± 6.6	7.8 ± 3.8	0.002^b
Total score > 14	11 (44%)	2 (8%)	
Cognitive failure questionnaire (CFQ)	38.0 ± 16.5	27.6 ± 9.7	0.023^b
<i>P</i> values were tested with: ^a independent-sample t-test and ^b Mann-Whitney U test. Level of significance was set at $P<0.05$.			

Furthermore, in the patient group no significant associations between grey matter volumes in the ACC and cerebellum, and scores on the distinguishing psychometric

instruments (MADRS, IDS, BAI, AS, and CFQ), were found using a voxel-wise correlation approach. Also, no significant associations between grey matter volumes of the areas of effect and clinical characteristics (i.e. estimated disease duration, duration of remission, clinical severity indexes, active and remission subscale, data not shown) were found.

Discussion

This study demonstrates that structural abnormalities in the brain are present in patients cured from CD, despite long-term remission. The data indicate that in comparison with matched healthy controls, volumes of areas in the ACC were smaller, whereas grey matter volumes of the left posterior lobe of the cerebellum were larger in patients. There were no significant differences in grey matter volumes in the hippocampus or amygdala between the two groups. These findings may support the hypothesis that the increased prevalence of depressive symptoms, anxiety, apathy, and cognitive impairments observed in patients with long-term cured CD (Tiemensma et al., 2010a; Tiemensma et al., 2010b) is associated with structural brain changes. However, in these patients no significant correlations were found between psychological dysfunction and clinical characteristics on the one hand and the grey matter volumes of the ACC and left posterior lobe of the cerebellum on the other hand.

We confirmed our hypothesis that the ACC would be affected in cured CD. The amygdala and hippocampus are connected to the anterior regions of the ACC and constitute a neural circuitry for stress reactivity and modulation (Shin and Liberzon, 2010). Dysfunction of this circuitry is implicated in mood and anxiety disorders (Bremner, 2007). In addition, patients with stress-related psychopathology show a reduced volume of the ACC (Woodward et al., 2006; van Tol et al., 2010). In accordance, reduction of ACC volume is also found in animals exposed to hypercortisolism (Cerqueira et al., 2005) and in elderly humans with dysregulation of the HPA-axis (MacLulich et al., 2006). Importantly, the ACC is involved in cognitive-affective processes, such as assessing the projection of emotional and motivational stimuli and the regulation of emotional responses (Bush et al., 2000), and mediates ongoing behavioral adaptation (Sheth et al., 2012). Therefore, the identified abnormalities of the ACC may be involved in disturbances of cognitive and emotional functioning identified in CD (Starkman and Schteingart, 1981) and in patients after long-term remission of CD (Pereira et al., 2010; Tiemensma et al., 2010a; Tiemensma et al., 2010b). However, in the current study we were not able

to demonstrate a correlation between the observed brain changes and quantitative estimates of psychopathology. This may be due to power problems or limitations of the clinical rating scales for psychopathology. An alternative hypothesis could be that the identified structural abnormalities may also underlie or reflect abnormalities in functional or structural connectivity.

In the exploratory whole brain analysis, we found an enlarged volume of the left cerebellum in patients with predominantly long-term remission of CD. When we lowered the threshold, grey matter volumes of the right cerebellum were also found to be enlarged in patients with predominantly long-term remission of CD, indicating that this effect might be bilateral. Interestingly, the cerebellum is susceptible to increased cortisol levels (Teicher et al., 2003) and it is involved in motor functioning, as well as cognitive and emotional functioning (Baumann and Mattingley, 2012). Intriguingly, a study by Spinelli et al. reported that individuals exposed to an extremely stressful environment developed a larger cerebellum (Spinelli et al., 2009). Another research group investigated the effect of chronic stress on cortical and striatal circuits (required for goal-directed behavior and habits) in rats. They found global hypertrophy of the dorsolateral striatum and atrophy of the dorsomedial striatum and suggested that the reorganization of the corticostriatal circuits after chronic stress is bidirectional, based on hypertrophy and atrophy of neuronal dendritic trees (Dias-Ferreira et al., 2009). This mechanism of bidirectional reorganization could also provide an explanation for the larger volume of the cerebellum in our patients treated for CD.

Contrary to our hypotheses, we did not find alterations in the hippocampus and amygdala. However, it might be that these brain structures were affected during active disease (Starkman et al., 1992; Simmons et al., 2000; Bourdeau et al., 2002), but that grey matter volumes increased after biochemical cure. This would be in accordance with the previously found increase in hippocampal volume in CD patients after correction of hypercortisolism (Starkman et al., 1999; Bourdeau et al., 2002; Hook et al., 2007; Toffanin et al., 2011) and the well-documented plasticity of hippocampal neurons in animal models (Schubert et al., 2008). Nevertheless, children experienced cognitive decline despite reversal of brain atrophy 1 year after surgical remission (Merke et al., 2005) and adult patients with long-term remission of CD still demonstrated impaired memory function (Tiemensma et al., 2010b). Recently, a potential mechanism was provided for this persisted memory impairment, by demonstrating that in comparison with healthy matched controls, patients in remission of CD show biochemical abnormalities in the hippocampus,

without reduction in hippocampal volume (Resmini et al., 2013). Studies on animals have documented that other brain areas also show structural changes in response to increased cortisol levels (Dias-Ferreira et al., 2009). However, the plasticity (in this case the extent of reversibility) of these non-hippocampal structures in CD is still unknown. As there are no studies that have focused on other brain structures in patients with active CD, like the ACC or amygdala, it is not clear when these structural changes occur or how they develop over time.

For direct effects of glucocorticoids on a brain area, either the MR or GR has to be present in this area. Using data on human brain tissue arrays available from The Allen Institute for Brain Science, a high expression was demonstrated of both MR and/or GR, not only in the hippocampus, ACC, and amygdala but also in the cerebellum (Hawrylycz et al., 2012). Taking into account the effects found in our study, which were limited to the ACC and cerebellum, one can conclude that expression of MR and/or GR in a brain area is necessary, but not predictive of structural changes following chronic overexposure to glucocorticoids. A possible alternative explanation is that structural changes may also occur via transsynaptic mechanisms. Such mechanisms have been suggested for (transient) morphological changes in the hippocampal CA3 area, which itself expresses very low numbers of GRs, but receives input from the cortisol-sensitive dentate gyrus (Fuchs et al., 2006).

To our knowledge, our study is the first to show that structural abnormalities in the brain are present in patients cured from CD, despite long-term remission. Strengths of our study are the homogeneity of our patient cohort with regard to treatment (i.e. all patients had been treated with transsphenoidal surgery) and the careful selection of controls. Nevertheless, heterogeneity still existed in the patient group with regard to disease duration and duration of remission, which may have decreased the power of this study. Although a sample size of 25 in both groups is appropriate for the evaluation of structural changes with MRI (Pell et al., 2008), our study might have been underpowered to detect possible correlations between clinical data, psychological and cognitive measures, and grey matter volumes within the patient group, and to detect grey matter differences between patients with or without hydrocortisone substitution. In addition, cognitive functions were assessed using a questionnaire (i.e. CFQ), and although this questionnaire has been validated repeatedly, it is no substitute for extensive neuropsychological testing, which gives a more accurate representation of cognitive functioning. Furthermore, because of our cross-sectional design it cannot be excluded that structural abnormalities were already present in patients before onset of CD. The use of a longitudinal

design in future research could provide more insight into the course of the found abnormalities.

In general, alterations in grey matter volume in adults with pathology have been found to be associated with dysfunctions of specific areas or related circuitry. However, the absence of volumetric differences does not exclude functional alterations in brain areas and circuits. It should also be acknowledged that a volumetric VBM approach does not reveal the underlying changes or pathology in grey matter microstructure, i.e. at the level of neurons or glia cells. Subsequently, at present there are no data available on abnormalities at the level of neurons or glia cells after chronic overexposure to glucocorticoids that may shed more light on the nature of the observed structural abnormalities. Therefore, conclusions about functional alterations in the specific brain areas cannot be drawn based solely on our findings. Exploring functional brain characteristics in our sample would be an important next step to further elucidate the neurobiological basis of psychological dysfunction in patients with remitted CD.

The data presented in this study provide a further perspective toward detailed phenotyping of patients after treatment of CD, who have always been considered cured after long-term remission of hypercortisolism. In agreement with others, CD and possibly Cushing's syndrome as well, could be a unique model to study the apparently prolonged, or even irreversible, effects of increased cortisol exposure on the brain. It is tempting to speculate that these findings, to a certain extent, could also apply to patients with chronic or recurrent forms of highly prevalent stress-related disorders and, in addition, to patients chronically treated with exogenous corticosteroids that are commonly prescribed to suppress the immune system (54).

In summary, this study demonstrates that patients with long-term cure after treatment for CD have profound structural alterations in the brain, with smaller volumes of an area in the ACC and greater volumes of the left posterior lobe of the cerebellum, and report more depressive symptoms, anxiety, social phobia, apathy, and cognitive failure, compared with healthy controls. The findings suggest possible structural substrates for long-term psychological effects of hypercortisolism in CD. Clearly, more research is needed to increase our insight into the underlying mechanisms and the trajectory of changes, which may also lead to the identification of 'critical time windows' or potential targets for prevention.

References

- Baumann, O., and Mattingley, J.B. (2012). Functional topography of primary emotion processing in the human cerebellum. *NeuroImage* 61, 805-811.
- Beck, A.T., Epstein, N., Brown, G., and Steer, R.A. (1988). An inventory for measuring clinical anxiety: psychometric properties. *Journal of consulting and clinical psychology* 56, 893-897.
- Bourdeau, I., Bard, C., Noel, B., Leclerc, I., Cordeau, M.P., Belair, M., Lesage, J., Lafontaine, L., and Lacroix, A. (2002). Loss of brain volume in endogenous Cushing's syndrome and its reversibility after correction of hypercortisolism. *The Journal of clinical endocrinology and metabolism* 87, 1949-1954.
- Bremner, J.D. (2007). Neuroimaging in posttraumatic stress disorder and other stress-related disorders. *Neuroimaging clinics of North America* 17, 523-538, ix.
- Broadbent, D.E., Cooper, P.F., Fitzgerald, P., and Parkes, K.R. (1982). The Cognitive Failures Questionnaire (CFQ) and its correlates. *The British journal of clinical psychology / the British Psychological Society* 21 (Pt 1), 1-16.
- Bush, G., Luu, P., and Posner, M.I. (2000). Cognitive and emotional influences in anterior cingulate cortex. *Trends in cognitive sciences* 4, 215-222.
- Cerqueira, J.J., Catania, C., Sotiropoulos, I., Schubert, M., Kalisch, R., Almeida, O.F., Auer, D.P., and Sousa, N. (2005). Corticosteroid status influences the volume of the rat cingulate cortex - a magnetic resonance imaging study. *Journal of psychiatric research* 39, 451-460.
- Chatterjee, A., Anderson, K.E., Moskowitz, C.B., Hauser, W.A., and Marder, K.S. (2005). A comparison of self-report and caregiver assessment of depression, apathy, and irritability in Huntington's disease. *The Journal of neuropsychiatry and clinical neurosciences* 17, 378-383.
- De Kloet, E.R., Joels, M., and Holsboer, F. (2005). Stress and the brain: from adaptation to disease. *Nature reviews. Neuroscience* 6, 463-475.
- Dias-Ferreira, E., Sousa, J.C., Melo, I., Morgado, P., Mesquita, A.R., Cerqueira, J.J., Costa, R.M., and Sousa, N. (2009). Chronic stress causes frontostriatal reorganization and affects decision-making. *Science* 325, 621-625.
- Dorn, L.D., Burgess, E.S., Friedman, T.C., Dubbert, B., Gold, P.W., and Chrousos, G.P. (1997). The longitudinal course of psychopathology in Cushing's syndrome after correction of hypercortisolism. *The Journal of clinical endocrinology and metabolism* 82, 912-919.
- Feelders, R.A., Pulgar, S.J., Kempel, A., and Pereira, A.M. (2012). The burden of Cushing's disease: clinical and health-related quality of life aspects. *European journal of endocrinology / European Federation of Endocrine Societies* 167, 311-326.
- Fuchs, E., Flugge, G., and Czeh, B. (2006). Remodeling of neuronal networks by stress. *Frontiers in bioscience: a journal and virtual library* 11, 2746-2758.

Hawrylycz, M.J., Lein, E.S. & Guillozet-Bongaarts, et al., (2012). An anatomically comprehensive atlas of the adult human brain transcriptome. *Nature* 489, 391-399.

Hook, J.N., Giordani, B., Schteingart, D.E., Guire, K., Giles, J., Ryan, K., Gebarski, S.S., Langenecker, S.A., and Starkman, M.N. (2007). Patterns of cognitive change over time and relationship to age following successful treatment of Cushing's disease. *Journal of the International Neuropsychological Society: JINS* 13, 21-29.

Jenkinson, M., Bannister, P., Brady, M., and Smith, S. (2002). Improved optimization for the robust and accurate linear registration and motion correction of brain images. *NeuroImage* 17, 825-841.

Lupien, S.J., De Leon, M., De Santi, S., Convit, A., Tarshish, C., Nair, N.P., Thakur, M., McEwen, B.S., Hauger, R.L., and Meaney, M.J. (1998). Cortisol levels during human aging predict hippocampal atrophy and memory deficits. *Nature neuroscience* 1, 69-73.

MacLulich, A.M., Ferguson, K.J., Wardlaw, J.M., Starr, J.M., Deary, I.J., and Seckl, J.R. (2006). Smaller left anterior cingulate cortex volumes are associated with impaired hypothalamic-pituitary-adrenal axis regulation in healthy elderly men. *The Journal of clinical endocrinology and metabolism* 91, 1591-1594.

Marks, I.M., and Mathews, A.M. (1979). Brief standard self-rating for phobic patients. *Behaviour research and therapy* 17, 263-267.

McEwen, B.S., Eiland, L., Hunter, R.G., and Miller, M.M. (2012). Stress and anxiety: structural plasticity and epigenetic regulation as a consequence of stress. *Neuropharmacology* 62, 3-12.

Merke, D.P., Giedd, J.N., Keil, M.F., Mehlinger, S.L., Wiggs, E.A., Holzer, S., Rawson, E., Vaituzis, A.C., Stratakis, C.A., and Chrousos, G.P. (2005). Children experience cognitive decline despite reversal of brain atrophy one year after resolution of Cushing syndrome. *The Journal of clinical endocrinology and metabolism* 90, 2531-2536.

Montgomery, S.A., and Asberg, M. (1979). A new depression scale designed to be sensitive to change. *The British journal of psychiatry: the journal of mental science* 134, 382-389.

Newell-Price, J., Bertagna, X., Grossman, A.B., and Nieman, L.K. (2006). Cushing's syndrome. *Lancet* 367, 1605-1617.

Pell, G.S., Briellmann, R.S., Chan, C.H., Pardoe, H., Abbott, D.F., and Jackson, G.D. (2008). Selection of the control group for VBM analysis: influence of covariates, matching and sample size. *NeuroImage* 41, 1324-1335.

Pereira, A.M., Tiemensma, J., and Romijn, J.A. (2010). Neuropsychiatric disorders in Cushing's syndrome. *Neuroendocrinology* 92 Suppl 1, 65-70.

Resmini, E., Santos, A., Gomez-Anson, B., Lopez-Mourello, O., Pires, P., Vives-Gilabert, Y., Crespo, I., Portella, M.J., De Juan-Delago, M., and Webb, S.M. (2013). Hippocampal dysfunction in cured Cushing's syndrome patients, detected by (1) H-MR-spectroscopy. *Clinical endocrinology* 79, 700-707.

- Resmini, E., Santos, A., Gomez-Anson, B., Vives, Y., Pires, P., Crespo, I., Portella, M.J., De Juan-Delago, M., Barahona, M.J., and Webb, S.M. (2012). Verbal and visual memory performance and hippocampal volumes, measured by 3-Tesla magnetic resonance imaging, in patients with Cushing's syndrome. *J Clin Endocrinol Metab* 97, 663-671.
- Rush, A.J., Gullion, C.M., Basco, M.R., Jarrett, R.B., and Trivedi, M.H. (1996). The Inventory of Depressive Symptomatology (IDS): psychometric properties. *Psychological medicine* 26, 477-486.
- Schubert, M.I., Kalisch, R., Sotiropoulos, I., Catania, C., Sousa, N., Almeida, O.F., and Auer, D.P. (2008). Effects of altered corticosteroid milieu on rat hippocampal neurochemistry and structure-an in vivo magnetic resonance spectroscopy and imaging study. *Journal of psychiatric research* 42, 902-912.
- Sheth, S.A., Mian, M.K., Patel, S.R., Asaad, W.F., Williams, Z.M., Dougherty, D.D., Bush, G., and Eskandar, E.N. (2012). Human dorsal anterior cingulate cortex neurons mediate ongoing behavioural adaptation. *Nature* 488, 218-221.
- Shin, L.M., and Liberzon, I. (2010). The neurocircuitry of fear, stress, and anxiety disorders. *Neuropsychopharmacology: official publication of the American College of Neuropsychopharmacology* 35, 169-191.
- Simmons, N.E., Do, H.M., Lipper, M.H., and Laws, E.R., Jr. (2000). Cerebral atrophy in Cushing's disease. *Surgical neurology* 53, 72-76.
- Smith, S.M., Jenkinson, M., Woolrich, M.W., Beckmann, C.F., Behrens, T.E., Johansen-Berg, H., Bannister, P.R., De Luca, M., Drobnjak, I., Flitney, D.E., Niazy, R.K., Saunders, J., Vickers, J., Zhang, Y., De Stefano, N., Brady, J.M., and Matthews, P.M. (2004). Advances in functional and structural MR image analysis and implementation as FSL. *NeuroImage* 23 Suppl 1, S208-219.
- Smith, S.M., and Nichols, T.E. (2009). Threshold-free cluster enhancement: addressing problems of smoothing, threshold dependence and localisation in cluster inference. *NeuroImage* 44, 83-98.
- Snaith, R.P., Harrop, F.M., Newby, D.A., and Teale, C. (1986). Grade scores of the Montgomery-Asberg Depression and the Clinical Anxiety Scales. *The British journal of psychiatry: the journal of mental science* 148, 599-601.
- Sonino, N., Boscaro, M., Fallo, F., and Fava, G.A. (2000). A clinical index for rating severity in Cushing's syndrome. *Psychotherapy and psychosomatics* 69, 216-220.
- Spinelli, S., Chefer, S., Suomi, S.J., Higley, J.D., Barr, C.S., and Stein, E. (2009). Early-life stress induces long-term morphologic changes in primate brain. *Archives of general psychiatry* 66, 658-665.
- Starkman, M.N., Gebarski, S.S., Berent, S., and Schteingart, D.E. (1992). Hippocampal formation volume, memory dysfunction, and cortisol levels in patients with Cushing's syndrome. *Biological psychiatry* 32, 756-765.

Starkman, M.N., Giordani, B., Gebarski, S.S., Berent, S., Schork, M.A., and Schteingart, D.E. (1999). Decrease in cortisol reverses human hippocampal atrophy following treatment of Cushing's disease. *Biological psychiatry* 46, 1595-1602.

Starkman, M.N., Giordani, B., Gebarski, S.S., and Schteingart, D.E. (2003). Improvement in learning associated with increase in hippocampal formation volume. *Biological psychiatry* 53, 233-238.

Starkman, M.N., Giordani, B., Gebarski, S.S., and Schteingart, D.E. (2007). Improvement in mood and ideation associated with increase in right caudate volume. *Journal of affective disorders* 101, 139-147.

Starkman, M.N., and Schteingart, D.E. (1981). Neuropsychiatric manifestations of patients with Cushing's syndrome. Relationship to cortisol and adrenocorticotrophic hormone levels. *Archives of internal medicine* 141, 215-219.

Starkman, M.N., Schteingart, D.E., and Schork, M.A. (1986). Cushing's syndrome after treatment: changes in cortisol and ACTH levels, and amelioration of the depressive syndrome. *Psychiatry research* 19, 177-188.

Starkstein, S.E., Petracca, G., Chernerinski, E., and Kremer, J. (2001). Syndromic validity of apathy in Alzheimer's disease. *The American journal of psychiatry* 158, 872-877.

Teicher, M.H., Andersen, S.L., Polcari, A., Anderson, C.M., Navalta, C.P., and Kim, D.M. (2003). The neurobiological consequences of early stress and childhood maltreatment. *Neuroscience and biobehavioral reviews* 27, 33-44.

Tiemensma, J., Biermasz, N.R., Middelkoop, H.A., Van Der Mast, R.C., Romijn, J.A., and Pereira, A.M. (2010a). Increased prevalence of psychopathology and maladaptive personality traits after long-term cure of Cushing's disease. *J Clin Endocrinol Metab* 95, E129-141.

Tiemensma, J., Kaptein, A.A., Pereira, A.M., Smit, J.W., Romijn, J.A., and Biermasz, N.R. (2011). Negative illness perceptions are associated with impaired quality of life in patients after long-term remission of Cushing's syndrome. *European journal of endocrinology / European Federation of Endocrine Societies* 165, 527-535.

Tiemensma, J., Kokshoorn, N.E., Biermasz, N.R., Keijser, B.J., Wassenaar, M.J., Middelkoop, H.A., Pereira, A.M., and Romijn, J.A. (2010b). Subtle cognitive impairments in patients with long-term cure of Cushing's disease. *J Clin Endocrinol Metab* 95, 2699-2714.

Toffanin, T., Nifosi, F., Follador, H., Passamani, A., Zonta, F., Ferri, G., Scanarini, M., Amista, P., Pigato, G., Scaroni, C., Mantero, F., Carollo, C., and Perini, G.I. (2011). Volumetric MRI analysis of hippocampal subregions in Cushing's disease: a model for glucocorticoid neural modulation. *European psychiatry: the journal of the Association of European Psychiatrists* 26, 64-67.

Van Aken, M.O., Pereira, A.M., Biermasz, N.R., Van Thiel, S.W., Hoftijzer, H.C., Smit, J.W., Roelfsema, F., Lamberts, S.W., and Romijn, J.A. (2005). Quality of life in patients after long-term biochemical cure of Cushing's disease. *The Journal of clinical endocrinology and metabolism* 90, 3279-3286.

Van Tol, M.J., Van Der Wee, N.J., Van Den Heuvel, O.A., Nielen, M.M., Demenescu, L.R., Aleman, A., Renken, R., Van Buchem, M.A., Zitman, F.G., and Veltman, D.J. (2010). Regional brain volume in depression and anxiety disorders. *Archives of general psychiatry* 67, 1002-1011.

Woodward, S.H., Kaloupek, D.G., Streeter, C.C., Martinez, C., Schaer, M., and Eliez, S. (2006). Decreased anterior cingulate volume in combat-related PTSD. *Biological psychiatry* 59, 582-587.

Zhang, Y., Brady, M., and Smith, S. (2001). Segmentation of brain MR images through a hidden Markov random field model and the expectation-maximization algorithm. *IEEE transactions on medical imaging* 20, 45-57.