



Universiteit  
Leiden  
The Netherlands

## **The natural history of human atherosclerosis : a histopathological approach**

Dijk, R.A. van

### **Citation**

Dijk, R. A. van. (2017, May 18). *The natural history of human atherosclerosis : a histopathological approach*. Retrieved from <https://hdl.handle.net/1887/48859>

Version: Not Applicable (or Unknown)

License: [Licence agreement concerning inclusion of doctoral thesis in the Institutional Repository of the University of Leiden](#)

Downloaded from: <https://hdl.handle.net/1887/48859>

**Note:** To cite this publication please use the final published version (if applicable).

Cover Page



Universiteit Leiden

The handle <http://hdl.handle.net/1887/48859> holds various files of this Leiden University dissertation

**Author:** Dijk, Rogier A. van

**Title:** The natural history of human atherosclerosis : a histopathological approach

**Issue Date:** 2017-05-18



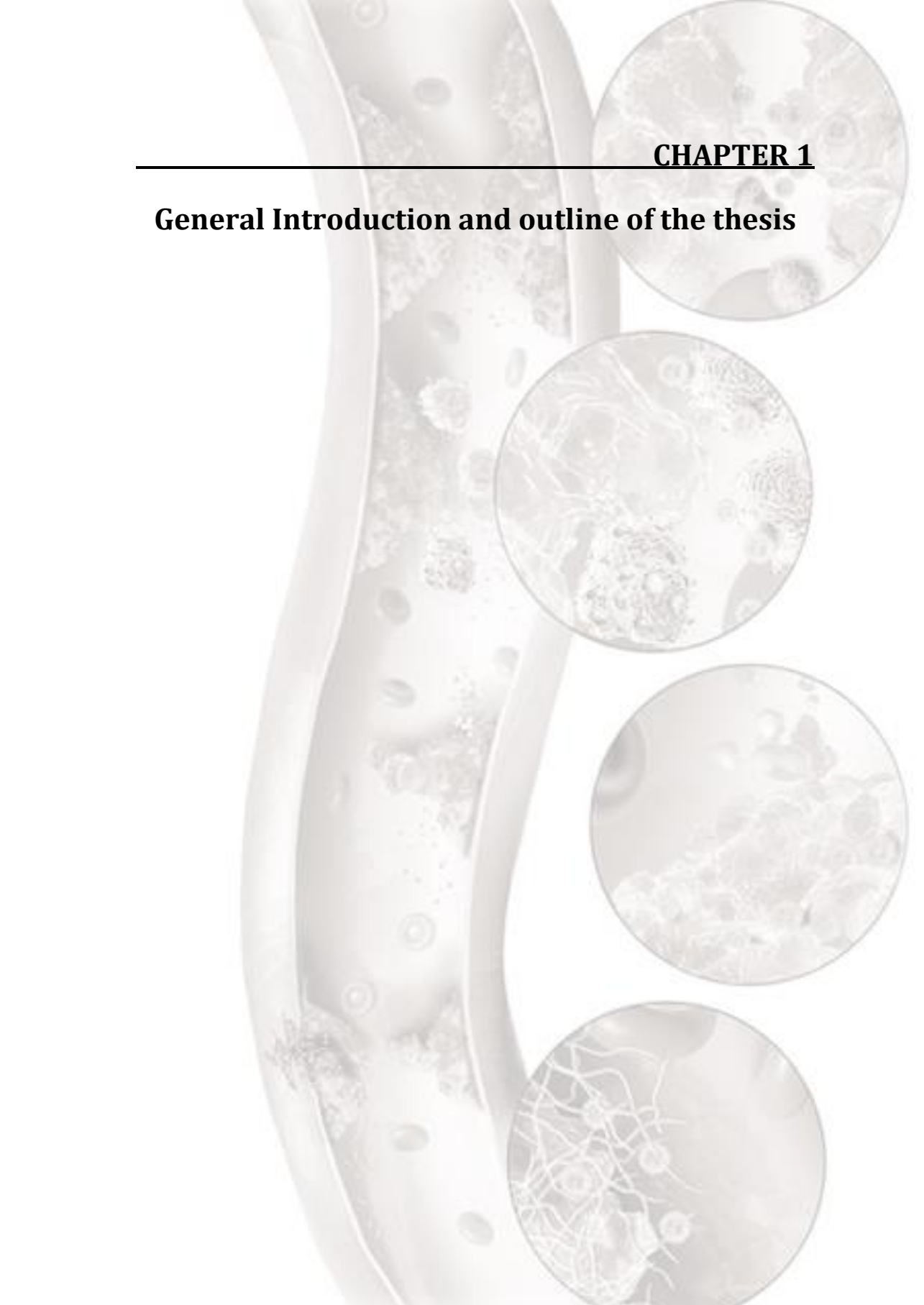

## **CHAPTER 1**

### **General Introduction and outline of the thesis**



## GENERAL INTRODUCTION

Atherosclerosis is a complex pathology of large and medium-sized arteries that constitutes the principle cause of cardiovascular disease<sup>1,2</sup>. Despite major clinical successes, complications of atherosclerosis remain the most common cause of death in Westernized societies<sup>3</sup>. Consequently there is a persistent need for better pharmaceutical strategies and improved risk stratification.

The atherosclerotic process reflects a complex interplay of metabolic, environmental, inflammatory and physical factors<sup>1</sup>; aspects that are extensively reviewed and continuously updated in state-of-the art reviews<sup>4,5,6</sup>. It is becoming more and more apparent that the clinical manifestations of atherosclerosis (*i.e.* myocardial infarction, stroke and peripheral arterial disease) relate to qualitative changes in plaque structure (*i.e.* plaque rupture) rather than to a mass (quantitative) effect. As such insight in the qualitative changes is crucial for understanding the chain of events underlying the clinical manifestations of this disease.

The qualitative changes in atherosclerotic process proceed through distinct, histological stages. These consecutive stages were first outlined by an American Heart Association (AHA) working group. This initial classification scheme from the mid-1990s was later updated in 2000<sup>7,8,9,10</sup> (figure 1). This AHA consensus scheme has been criticized for ignoring aspects of plaque destabilization (*viz.* vulnerable lesions) that predispose to clinical events<sup>11</sup>. Based on the morphology of coronary atherosclerotic lesions, Virmani *et al.*<sup>11</sup> proposed a more comprehensive classification scheme that incorporates both the various aspects of vulnerable lesion development as well as plaque destabilization (Table 1). An open question remains whether and how this classification based on observations from coronary arteries, translates to other vascular beds with different risk factor profiles<sup>12,13</sup>.

Current mechanistic insight into the atherosclerotic process is largely based on static information from epidemiological studies and on (histological) evaluation of surgical specimens (*viz.* late stage and sudden coronary death victims). Dynamic insight in the disease processes essentially relies on animal (murine) studies. Although mice are indispensable tools for atherosclerosis research, mice are naturally protected from atherosclerosis by their atheroprotective lipoprotein profile<sup>14</sup>. As such atherosclerosis development in mice critically depends on interference with the lipoprotein metabolism along with specific dietary interventions. Consequently, atherosclerosis in these models is essentially lipid (cholesterol) driven.

The ideal animal model of atherosclerosis will mimic the pathophysiological chain of events leading to human disease, and will develop lesions and complications similar to those found in humans<sup>15</sup>. Available data indicate overlap

between disease development in murine atherosclerosis models and human disease<sup>16</sup>. However, it is acknowledged that full translation is hampered by fundamental physiologic, anatomical, inflammatory, immunologic and metabolic differences between men and mice, as well as differences between mice strains<sup>17,18</sup>. A further major limitation is the fact that atherosclerotic lesions in mice fail to progress to advanced unstable culprit lesions that give rise to the clinical manifestations of atherosclerosis (Figure 2). As such specific information on the sequence of events leading to plaque destabilization is missing from these models.

Experimental atherosclerosis in murine models of atherosclerosis provides an important research tool. However, the leap from experimental animal findings to human atherosclerosis and clinical application yet still presents many challenges.

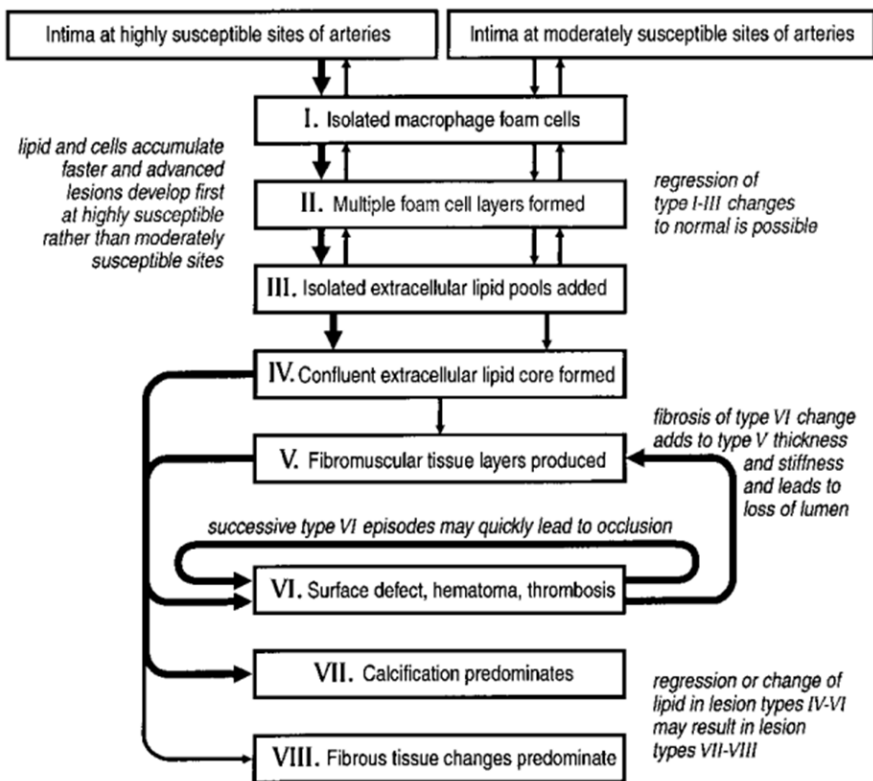

**Figure 1.** Outline of the sequence in the evolution of atherosclerotic lesions from type I to type IV and of the various possible subsequent pathways of progression to lesion types beyond type IV. The diagram lists the main histological characteristics of each sequential step (lesion type). Adapted from reference 10.

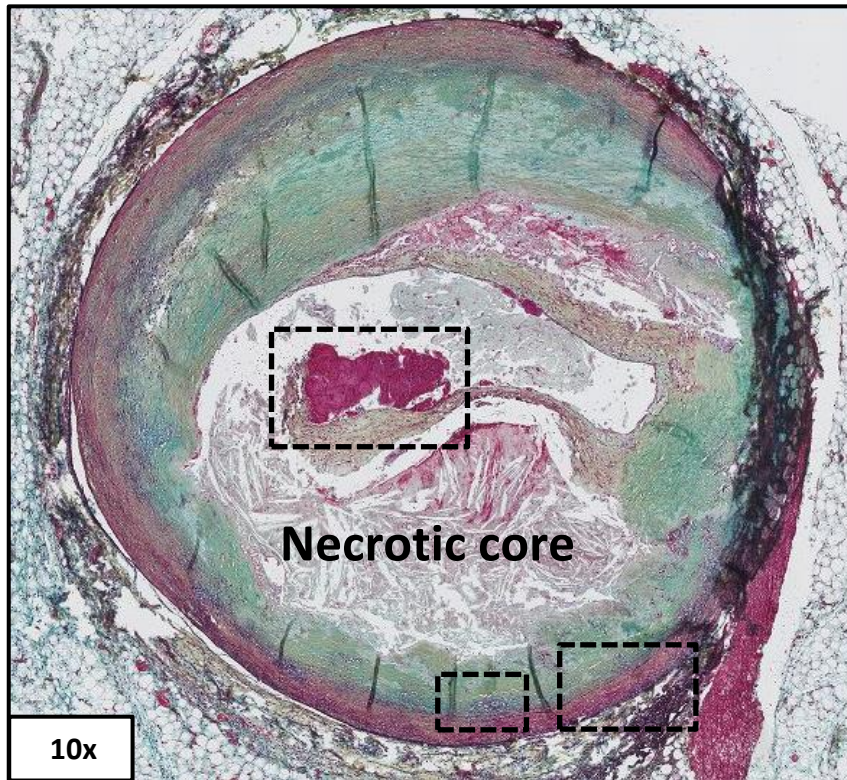

**Figure 2.** A typical example of an unstable culprit coronary lesion that gives rise to the clinical manifestations of atherosclerosis due to cap rupture hence exposing the large thromboembolic necrotic core.

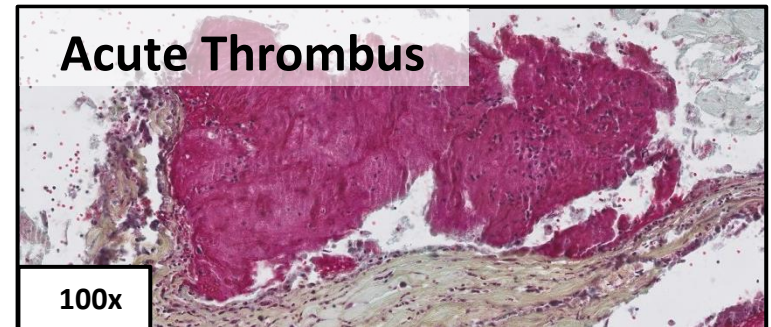

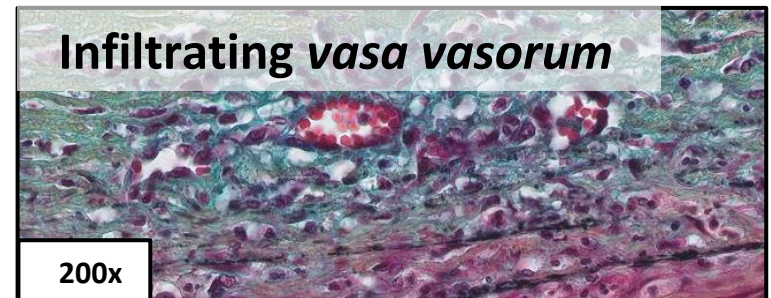

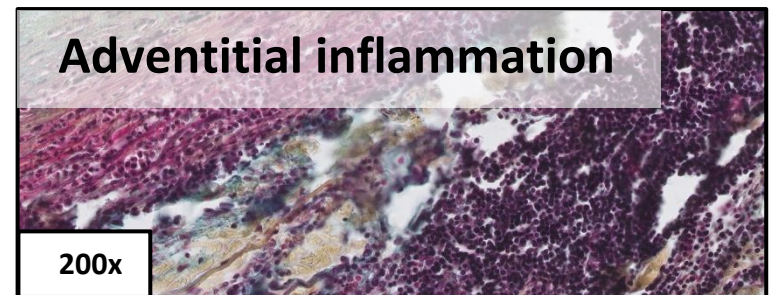

**Table 1** Modified AHA Classification Based on Morphological Description. Adapted from reference 11.

|                                            | Description                                                                                                                                               | Thrombosis                                        |
|--------------------------------------------|-----------------------------------------------------------------------------------------------------------------------------------------------------------|---------------------------------------------------|
| <b>Nonatherosclerotic intimal lesions</b>  |                                                                                                                                                           |                                                   |
| Intimal thickening                         | The normal accumulation of smooth muscle cells (SMCs) in the intima in the absence of lipid or macrophage foam cells                                      | Absent                                            |
| Intimal xanthoma, or “fatty streak”        | Luminal accumulation of foam cells without a necrotic core or fibrous cap. Based on animal and human data, such lesions usually regress.                  | Absent                                            |
| <b>Progressive atherosclerotic lesions</b> |                                                                                                                                                           |                                                   |
| Pathological intimal thickening            | SMCs in a proteoglycan-rich matrix with areas of extracellular lipid accumulation without necrosis                                                        | Absent                                            |
| Erosion                                    | Luminal thrombosis; plaque same as above                                                                                                                  | Thrombus mostly mural and infrequently occlusive  |
| Fibrous cap atheroma                       | Well-formed necrotic core with an overlying fibrous cap                                                                                                   | Absent                                            |
| Erosion                                    | Luminal thrombosis; plaque same as above; no communication of thrombus with necrotic core                                                                 | Thrombus mostly mural and infrequently occlusive  |
| Thin fibrous cap atheroma                  | A thin fibrous cap infiltrated by macrophages and lymphocytes with rare SMCs and an underlying necrotic core                                              | Absent; may contain intraplaque hemorrhage/fibrin |
| Plaque rupture                             | Fibroatheroma with cap disruption; luminal thrombus communicates with the underlying necrotic core                                                        | Thrombus usually occlusive                        |
| Calcified nodule                           | Eruptive nodular calcification with underlying fibrocalcific plaque                                                                                       | Thrombus usually non-occlusive                    |
| Fibrocalcific plaque                       | Collagen-rich plaque with significant stenosis usually contains large areas of calcification with few inflammatory cells; a necrotic core may be present. | Absent                                            |

Despite all the progress we still lack definitive evidence to show that processes such as lipoprotein oxidation, inflammation and immunity have a crucial involvement in human atherosclerosis and its complications. A systematic evaluation of the human atherosclerotic process, especially regarding plaque vulnerability is highly relevant.

This thesis systematically evaluates the critical morphological, pathophysiological and immunological aspects of the human atherosclerotic process using a unique biobank containing over 500 individual peri-renal abdominal aortic wall patches and over 600 coronary artery segments of the left coronary artery. The aortic patches were obtained during liver, kidney or pancreas transplantation and the coronary artery segments were collected from healthy human hearts that were retrieved from Dutch post-mortem donors within 24 hours after circulatory stop and brought to the National Heart Valve for heart valve donation. Contrary to other histological studies investigating mechanistic insight into the atherosclerotic process, we used tissue from a group of apparently healthy individuals with an equal age and sex distribution, thereby avoiding potential bias introduced by the use of autopsy material from coronary death victims (mostly either young or old patients) or by the use of material from patients undergoing vascular surgery (generally end-stage atherosclerotic disease).

## AIM AND OUTLINE OF THIS THESIS

Of the primary locations, *i.e.* coronaries, carotids and aorta, surprisingly little is known about how atherosclerosis in the aorta, the second largest manifestation of atherosclerosis, progresses from early to more advanced, complicated lesions<sup>19,20,21</sup>. This lack of information is remarkable, especially considering the fact that the aorta is the reference vessel in mouse atherosclerosis models.

The primary aim of this thesis was to explore the natural history of human aortic atherosclerosis in order to gain more insight in the pathophysiology of plaque development and unstable culprit lesion formation that potentially gives rise to the clinical manifestations of atherosclerosis.

The first part of this thesis focusses on the general morphology of aortic atherosclerosis. **Chapter 2** evaluates the comprehensive morphological classification scheme as proposed by Virmani<sup>11</sup> using a well-documented large tissue bank of human peri-renal aortic tissue that covers the whole spectrum of atherosclerotic disease. Aortic atherosclerotic lesions follow a similar pattern of progression as seen in coronaries but grow far beyond the size of coronary

atherosclerotic lesions. Yet presumably owing to the aortic diameter plaque rupture, remains clinically silent<sup>22</sup>.

In order to improve atherosclerosis risk prediction and to detect clinically relevant lesions, the intimal media thickness (IMT) along with coronary calcium scores (CCS) have been brought forward as epidemiological measures of atherosclerosis burden<sup>23,24</sup>. In **Chapter 3** we look into IMT and the coronary calcium scores and their relation to disease progression in order to assess their value as individual risk prediction tools. There is a moderate correlation between age and IMT but the influence is minimal and hardly affects the estimates.

As mentioned above, the aorta is the reference vessel in mouse atherosclerosis models. However, to what extent the available mouse models of atherosclerosis mimic the spectrum of lesions present in humans is unclear and a direct translation from the findings in mice models to the situation seen in humans is still missing. **Chapter 4** presents a morphological overview and a 1 to 1 comparison of the human coronary and aortic atherosclerotic lesions and their murine counterpart. By doing so, we aim at a detailed classification scheme for atherosclerosis in mice based on the Virmani classification that parallels the human situation since a uniform classification system for mouse lesions is missing<sup>25,26,27</sup>.

The second part of this thesis focusses on key players in the process of human atherosclerosis. A primordial event in atherogenesis is LDL accumulation in intimal layer of the vessel wall and extensive experimental data exists defining the role of oxidation of LDL cholesterol in both progression and regression of atherosclerosis<sup>1</sup>. **Chapter 5** systematically describes the relationship of several oxidation specific neoepitopes and human atherosclerosis and their relationship to early atherosclerotic lesions and clinically relevant advanced, unstable, or ruptured plaques. Understanding this relationship may have significant clinical implications with the emergence in the clinical and translational arenas of oxidative biomarkers, molecular imaging, and therapeutic approaches including immune modulation.

Information on the immune response in initiation, progression and complications of atherosclerotic disease is largely based on experimental studies. It is unclear how these observations translate to the human situation. **Chapter 6** systematically evaluates the cellular components of the innate immune system (macrophages and their subtypes, dendritic cells, mast cells, natural killer cells, neutrophils and eosinophils) throughout the process of human atherosclerosis.

**Chapter 7** further explores the inflammatory component that drives atherosclerosis by evaluating the adaptive immune response within the process of atherosclerotic lesion formation, progression, destabilization and stabilization. These explorative studies confirm extensive and dynamic presence of cellular

components of the innate and adaptive immunity in the human atherosclerotic process, and reveal profound changes in the inflammatory foot print immediately prior to and during the process of plaque destabilization.

Since inflammation is a canonical factor in the progression and complications of atherosclerotic disease, strategies aimed at the 'central hub' of inflammation have been brought forward as a target in limiting vascular inflammation. In **Chapter 8** we first of all histologically evaluate and acknowledge abundant activation of the proinflammatory transcription factor AP-1 (activator protein-1) in early and advanced atherosclerotic disease. This is followed by an interventional study to test whether quenching AP-1 activation improves vascular function in high-risk patients (*viz.* patients with peripheral artery disease).

The regulation of plaque and matrix homeostasis is evaluated in **Chapter 9**. Members of the TGF- $\beta$  superfamily have been proposed as critical regulators of the atherosclerotic process but their role in human disease remains controversial<sup>28,29</sup>. By using Smad phosphorylation as a read out for TGF- $\beta$  and BMP signaling and immunostaining against T-cells, monocytes and macrophages (CD68) we explore the putative association between TGF- $\beta$  and BMP signaling and vascular inflammation during the initiation, progression and (de)stabilization of human atherosclerotic disease.

Finally, this thesis is completed with a summary and future perspectives in **Chapter 10**, samenvatting (Dutch summary) **Chapter 11**, list of publications and a *Curriculum Vitae* of the author.

## REFERENCES

- 1 Ross R. Atherosclerosis—an inflammatory disease. *The New England Journal of Medicine*. 1999;340(2):115–126.
- 2 Glass CK, Witztum JL. Atherosclerosis the road ahead. *Cell*. 2001;104:503–516.
- 3 <http://www.who.int/mediacentre/factsheets/fs310/en/index1.html>.
- 4 Hansson, G. K., Libby, P., Schönbeck, U., & Yan, Z. Q. Innate and adaptive immunity in the pathogenesis of atherosclerosis. *Circulation research*. 2002; 91(4), 281-291.
- 5 Libby, P., Ridker, P. M., & Hansson, G. K. Progress and challenges in translating the biology of atherosclerosis. *Nature*. 2011; 317-325.
- 6 Hansson, G. K., & Libby, P. The immune response in atherosclerosis: a double-edged sword. *Nature Reviews Immunology*, 2006; 508-519.
- 7 STARY, H. C., *et al*. A definition of the intima of human arteries and of its atherosclerosis-prone regions. A report from the Committee on Vascular Lesions of the Council on Arteriosclerosis, American Heart Association. *Circulation*. 1992; 391-405.
- 8 Stary, Herbert C., *et al*. A definition of initial, fatty streak, and intermediate lesions of atherosclerosis. A report from the Committee on Vascular Lesions of the Council on Arteriosclerosis, American Heart Association. *Arteriosclerosis, Thrombosis, and Vascular Biology*, 1994, 14.5: 840-856.
- 9 Stary, Herbert C., *et al*. A definition of advanced types of atherosclerotic lesions and a histological classification of atherosclerosis A report from the Committee on Vascular Lesions of the Council on Arteriosclerosis, American Heart Association. *Circulation*, 1995, 92.5: 1355-1374.
- 10 Stary, Herbert C. Natural history and histological classification of atherosclerotic lesions an update. *Arteriosclerosis, thrombosis, and vascular biology*, 2000, 20.5: 1177-1178.
- 11 Virmani, R., Kolodgie, F. D., Burke, A. P., Farb, A. & Schwartz, S. M. Lessons from sudden coronary death: a comprehensive morphological classification scheme for atherosclerotic lesions. *Arteriosclerosis, Thrombosis, and Vascular Biology*. 2000, 1262–1275.
- 12 Chambless LE, Folsom AR, Davis V, *et al*. Risk factors for progression of common carotid atherosclerosis: the Atherosclerosis Risk in Communities Study, 1987–1998. *American Journal of Epidemiology* 2002;155:38–47.
- 13 Bauer M, Möhlenkamp S, Lehmann N, *et al*. The effect of age and risk factors on coronary and carotid artery atherosclerotic burden in males—Results of the Heinz Nixdorf Recall Study. *Atherosclerosis*. 2009;205:595–602.
- 14 Kleemann, R., Zadelaar, S., & Kooistra, T. Editor's Choice: Cytokines and atherosclerosis: a comprehensive review of studies in mice. *Cardiovascular Research* 2008. 79(3), 360.
- 15 Zadelaar, S., Kleemann, R., Verschuren, L., de Vries-Van der Weij, J., van der Hoorn, J., Princen, H. M., & Kooistra, T. Mouse models for atherosclerosis and pharmaceutical modifiers. *Arteriosclerosis, thrombosis, and vascular biology*. 2007, 27(8), 1706-1721.
- 16 Hansson GK, Libby P, Schönbeck U, Yan ZQ. Innate and adaptive immunity in the pathogenesis of atherosclerosis. *Circulation Research*. 2002;91(4):281-291.
- 17 Haley, P. J. Species differences in the structure and function of the immune system. *Toxicology*. 2003. 188:49-71.

- 18 Seok J, Warren HS, Cuenca AG, Mindrinos MN, Baker HV, Xu W, Richards DR, McDonald-Smith GP, Gao H, Hennessy L, Finnerty CC, López CM, Honari S, Moore EE, Minei JP, Cuschieri J, Bankey PE, Johnson JL, Sperry J, Nathens AB, Billiar TR, West MA, Jeschke MG, Klein MB, Gamelli RL, Gibrán NS, Brownstein BH, Miller-Graziano C, Calvano SE, Mason PH, Cobb JP, Rahme LG, Lowry SF, Maier RV, Moldawer LL, Herndon DN, Davis RW, Xiao W, Tompkins RG. Genomic responses in mouse models poorly mimic human inflammatory diseases. *Proceedings of the National Academy of Sciences U S A*. 2013;110(9):3507-3512.
- 19 Virmani R, Avolio AP, Mergner WJ, *et al*. Effect of aging on aortic morphology in populations with high and low prevalence of hypertension and atherosclerosis. Comparison between occidental and Chinese communities. *American Journal of Pathology* 1991;139:1119–1129.
- 20 Natural history of aortic and coronary atherosclerotic lesions in youth. Findings from the PDAY Study. *Pathobiological Determinants of Atherosclerosis in Youth (PDAY) Research Group. Arteriosclerosis, Thrombosis, and Vascular Biology* 1993;13:1291–1298.
- 21 Kolodgie FD, Burke AP, Farb A, *et al*. Differential accumulation of proteoglycans and hyaluronan in culprit lesions insights into plaque erosion. *Arteriosclerosis, Thrombosis, and Vascular Biology*. 2002;22:1642–1648.
- 22 Burke AP, Kolodgie FD, Farb A, *et al*. Healed plaque ruptures and sudden coronary death evidence that subclinical rupture has a role in plaque progression. *Circulation*, 2001;103:934–940.
- 23 Greenland P, Alpert JS, Beller GA, *et al*. American College of Cardiology Foundation; American Heart Association. 2010 ACCF/AHA guideline for assessment of cardiovascular risk in asymptomatic adults: a report of the American College of Cardiology Foundation/American Heart Association Task Force on Practice Guidelines. *Journal of American College of Cardiology*. 2010; 56 :e50-103.
- 24 Greenland P, Bonow RO, Brundage BH, *et al*. American College of Cardiology Foundation Clinical Expert Consensus Task Force (ACCF/AHA Writing Committee to Update the 2000 Expert Consensus Document on Electron Beam Computed Tomography); Society of Atherosclerosis Imaging and Prevention; Society of Cardiovascular Computed Tomography. ACCF/AHA 2007 clinical expert consensus document on coronary artery calcium scoring by computed tomography in global cardiovascular risk assessment and in evaluation of patients with chest pain: a report of the American College of Cardiology Foundation Clinical Expert Consensus Task Force (ACCF/AHA Writing Committee to Update the 2000 Expert Consensus Document on Electron Beam Computed Tomography) developed in collaboration with the Society of Atherosclerosis Imaging and Prevention and the Society of Cardiovascular Computed Tomography. *Journal of American College of Cardiology*. 2007; 49: 378-402.
- 25 Hartwig, H., Silvestre-Roig, C., Hendrikse, J., Beckers, L., Paulin, N., Van der Heiden, K.,... & Soehnlein, O. Atherosclerotic Plaque Destabilization in Mice: A Comparative Study. *PloS one*. 2015. 10(10), e0141019.
- 26 Lutgens, E., Daemen, M., Kockx, M., Doevendans, P., Hofker, M., Havekes L, Wellens H, de Muinck ED. Atherosclerosis in APOE\* 3-Leiden transgenic mice: from proliferative to atheromatous stage. *Circulation*. 1999; 99(2), 276-283.
- 27 van der Hoorn, J. W., Kleemann, R., Havekes, L. M., Kooistra, T., Princen, H. M., & Jukema, J. W. Olmesartan and pravastatin additionally reduce development of atherosclerosis in APOE\* 3Leiden transgenic mice. *Journal of hypertension*, 2007. 25(12), 2454-2462.
- 28 Mallat Z, Gojova A, Marchiol-Fournigault C, Esposito B, Kamate C., Merval R, Fradelizi D. and Tedgui A. Inhibition of transforming growth factor- $\beta$  signaling accelerates atherosclerosis and induces an unstable plaque phenotype in mice. *Circulation Research*. 2001. 89, 930-934.
- 29 Lutgens E., Gijbels M., Smook M., Heeringa P., Gotwals P., Koteliensky V.E. and Daemen E.J. Transforming growth factor- $\beta$  mediates balance between inflammation and fibrosis during plaque progression. *Arteriosclerosis, Thrombosis, and Vascular Biology*. 2002. 22, 975-982.

