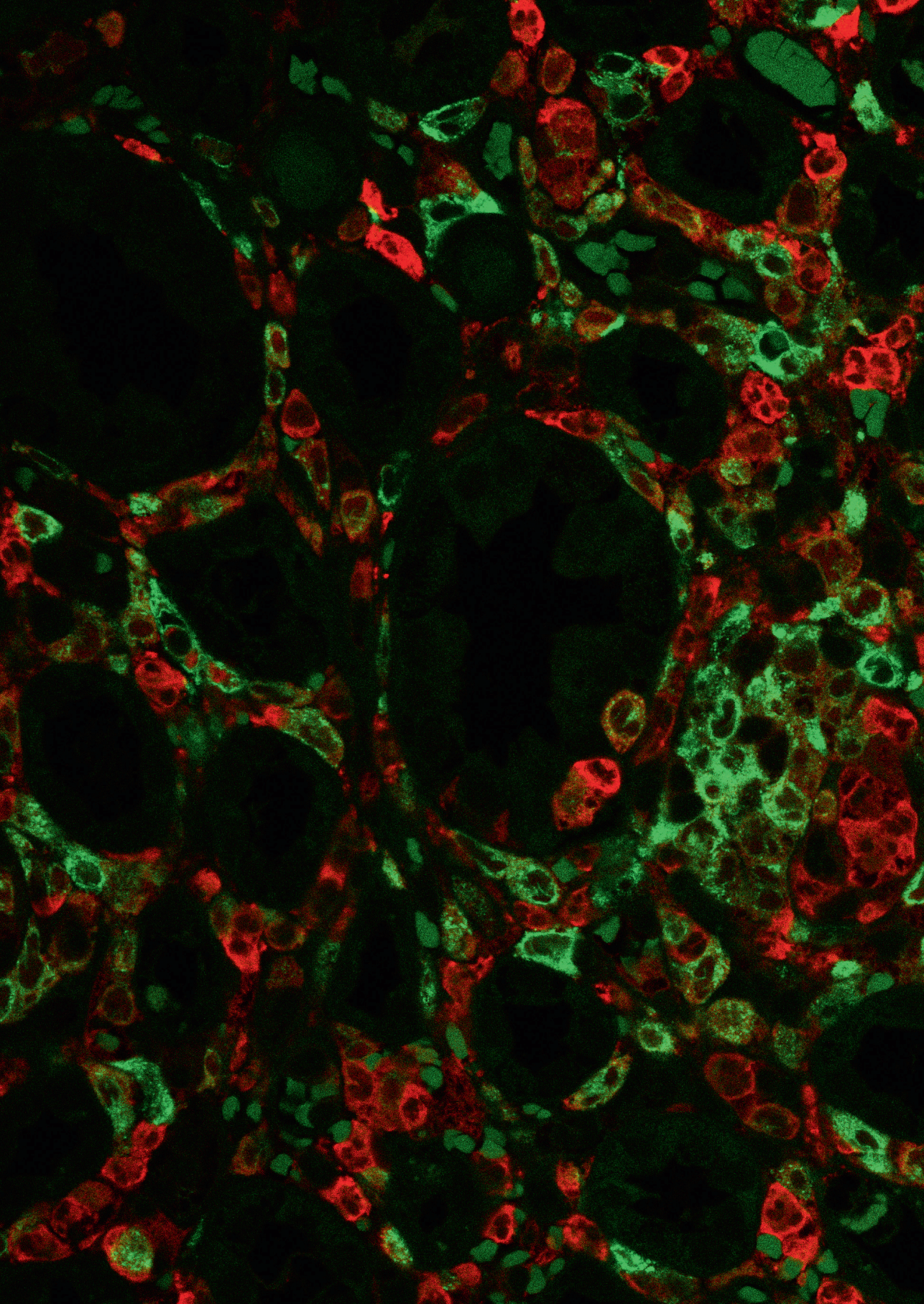
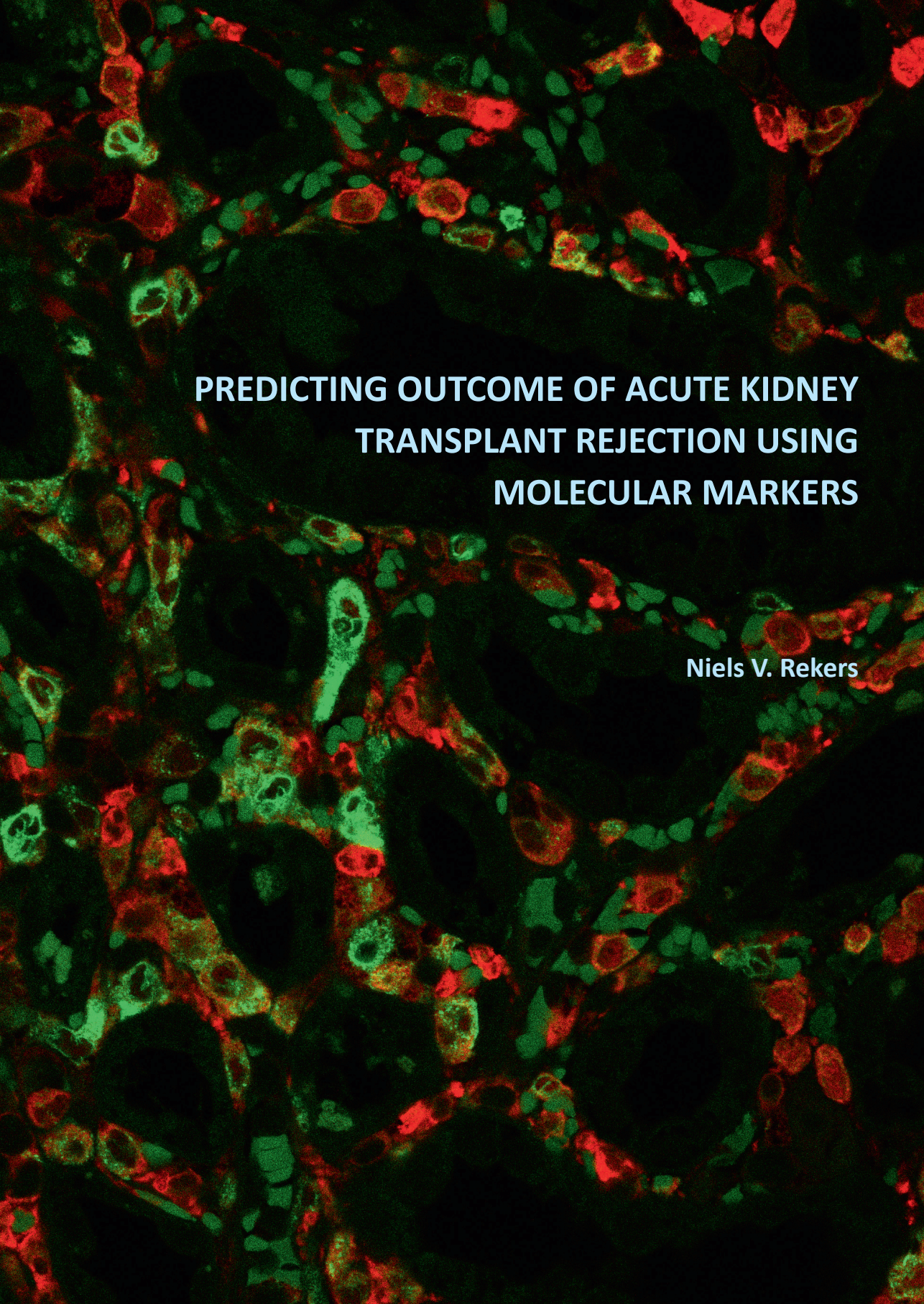




A fluorescence microscopy image of kidney tissue. The image shows a complex network of cells and structures. Some cells are stained red, while others are stained green. The background is dark, making the stained cells stand out. The overall appearance is that of a histological section of a kidney, possibly showing glomeruli and tubules.

PREDICTING OUTCOME OF ACUTE KIDNEY TRANSPLANT REJECTION USING MOLECULAR MARKERS

Niels V. Rekers