



Universiteit
Leiden
The Netherlands

Neonatal management and outcome in red cell alloimmunization

Smits-Wintjens, V.E.H.J.

Citation

Smits-Wintjens, V. E. H. J. (2012, February 15). *Neonatal management and outcome in red cell alloimmunization*. Retrieved from <https://hdl.handle.net/1887/18485>

Version: Corrected Publisher's Version

License: [Licence agreement concerning inclusion of doctoral thesis in the Institutional Repository of the University of Leiden](#)

Downloaded from: <https://hdl.handle.net/1887/18485>

Note: To cite this publication please use the final published version (if applicable).

1

General introduction and outline of the thesis



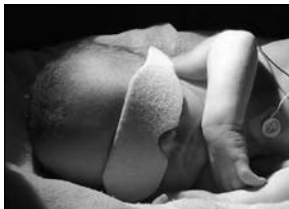

Introduction

Hemolytic disease of the fetus and newborn (HDFN) due to red cell alloimmunization has been a fascinating clinical picture for many centuries. The first report of a condition called hydrops fetalis dates back to 1609,^{1,2} when a French midwife described the delivery of twins. The first twin was hydropic and stillborn and the second suffered from jaundice and subsequently died of kernicterus. These two conditions were not linked until 1932, when Diamond et al. described that hydrops and kernicterus were manifestations of the same disease, which they called erythroblastosis fetalis.³ However, the exact cause was still unknown. Since 1940, the analyses of Landsteiner and Wiener contributed largely to a better understanding of the pathogenesis of HDFN.⁴⁻⁷ In their studies with rhesus monkeys Landsteiner and Wiener observed that agglutination of human red blood cells occurred in the presence of rhesus monkey red cell antiserum, whereas subjects who lacked the antigen on their red cells did not show agglutination.^{4,7} The authors called this antigen 'Rhesus' (Rh) and consequently the Rh-blood group system was born. Since then it has become clear that the most common cause of severe HDFN is 'Rhesus disease', resulting from maternal immunization to the Rhesus D (Rh D) antigen.⁸ However, more than 50 other red cell antigens associated with hemolytic disease have been described. Not only anti-Rh D, but also anti-Rh c and anti-Kell antibodies are associated with severe fetal and neonatal disease.⁹

Untreated HDFN is a major cause of perinatal mortality. In HDFN due to red cell alloimmunization, maternal immunoglobulin (IgG) antibodies directed against fetal red blood cells, pass the placenta into the fetal circulation and cause destruction of fetal red cells. The resulting progressive fetal anemia will then lead to fetal hydrops and perinatal death.¹⁰

During the last few decades prenatal care for patients with red cell alloimmunization has improved significantly. The introduction of Rh D prophylaxis in the late 1960s,^{11,12} the use of Doppler ultrasound to detect fetal anemia since the early 1970s¹³ and treatment with intra-uterine intravascular red cell transfusions (IUT) since the 1980s¹⁴⁻¹⁶ have led to a remarkable reduction in perinatal mortality. Before the introduction of Rh D prophylaxis and IUTs, perinatal mortality was approximately 50% and the rate of perinatal morbidity was extremely high.^{1,17} The current most successful treatment, the use of IUTs, contributed largely to perinatal survival rates exceeding 95% in experienced centers.^{10,18} As a result of improving prenatal care strategies and consequently increased perinatal survival, attention is now shifting towards postnatal short-term and long-term management and morbidity.

Neonatal red cell alloimmunization may lead to excessive hyperbilirubinemia and permanent brain damage due to kernicterus. Postnatal management is based mainly on the treatment of hyperbilirubinemia and consists of intensive phototherapy and exchange

transfusion (ET).¹⁸ Despite improvement in neonatal intensive care, ET remains a high risk invasive procedure requiring the use of central lines and is associated with a significant rate of adverse reactions.¹⁹⁻²⁶ Neonatal treatment with intravenous immunoglobulins (IVIg) has been suggested and used as an alternative therapy for ET.²⁷ In a few small randomized controlled trials IVIg reduced the need for ET and duration of phototherapy. However, these studies were restricted by several important methodological limitations.²⁸⁻³¹ In 2002 a Cochrane review suggested that more well-designed trials were needed before routine use of IVIg could be recommended for treatment of HDN due to red cell alloimmunization.³²

Postnatal management also consists of treatment of early and late anemia using top-up red blood cell transfusions.³³ Several risk factors for neonatal anemia secondary to red cell alloimmunization have been reported, including IUT³⁴, severity of HDN^{35,36}, type of alloimmunization (including Kell versus Rh D)³⁷ and the use of ET.^{18,38} However, only a limited number of studies (mostly case reports) have been published on differences in type of alloimmunization related to severity of neonatal anemia.^{37,39-41} In addition, the protective role of ET for neonatal anemia has only been demonstrated in one small study.³⁸ Therefore, further research on anemia secondary to red cell alloimmunization is needed.

In the past, various other postnatal complications in neonatal red cell alloimmunization have been reported, including cholestatic liver disease and thrombocytopenia. The etiology of cholestasis in neonates with HDN due to red cell alloimmunization has been attributed to iron overload due to IUT.⁴²⁻⁴⁵ However, data on incidence, potential risk factors, neonatal management and outcome of cholestasis in red cell alloimmunization is scarce. Simultaneously, only a few small studies have been published on incidence and severity of thrombocytopenia in neonates with red cell alloimmunization.^{36,46-48} Therefore, more studies are needed to investigate these and other associated complications of neonatal red cell alloimmunization.

As perinatal survival improves, attention is shifting towards long-term outcome in survivors. One of the concerns of the successful use of IUTs is that a decrease in perinatal mortality may lead to an increase in children with long-term handicaps. Moreover, not much is known about the relation between the severity of fetal anemia and long-term neurodevelopmental outcome.¹⁸ To date, only a few studies with small patient numbers have reported long-term neurodevelopmental outcome after IUT.⁴⁹⁻⁵⁶ Further research on this topic is needed to determine incidence of and risk factors for adverse neurodevelopmental outcome after IUT.

The aim of this thesis was to investigate various management options and to describe complications and outcome of neonatal red cell alloimmune hemolytic disease.

Outline of the thesis

During this study period several study projects on management, complications and outcome in hemolytic disease of the newborn (HDN) due to red cell alloimmunization were performed, including the Leiden's **IVIg** trial in Rhesus disease of the **Neonate (LIVIN study)** and the **Long-Term** follow-up after intra**U**terine transfusion**S (LOTUS)** study. The LIVIN study is a randomized controlled trial (RCT) designed in collaboration with Sanquin Blood Bank (Southwest Region, Amsterdam) to determine whether the prophylactic use of IVIg reduces the need for ET in neonates with Rh D or c hemolytic disease. The LOTUS study is a large national cohort study designed in close collaboration with the Department of Obstetrics and the Department of ImmunoHematology and Blood Transfusion of the Leiden University Medical Center (LUMC). One of the aims of the LOTUS study was to evaluate the long-term neurodevelopmental outcome of children treated with IUT. The aims and outcomes of these and other studies are described in the following chapters:

Chapter 2

Review of the literature on HDN due to red cell alloimmunization. This review focuses on postnatal management, associated morbidity and long-term outcome.

Chapter 3

Randomized controlled trial on the use of IVIg in neonates with Rhesus HDN (LIVIN study), investigating the effect of IVIg on number of ETs.

Chapter 4

Case report describing a term neonate with Rhesus hemolytic disease treated with ET and developing a rare but severe cerebral infection after umbilical cord catheterization.

Chapter 5

Study on morbidity associated with ETs in neonatal red cell alloimmune hemolytic disease.

Chapter 6

Study on cholestasis in neonates with red cell alloimmune hemolytic disease, describing incidence, risk factors and outcome.

Chapter 7

Study on thrombocytopenia at birth in neonates with red cell alloimmune hemolytic disease, focusing on incidence and severity of and risk factors for thrombocytopenia at birth.

Chapter 8

Study on top-up red blood cell transfusions in neonates with Rhesus hemolytic disease in relation to ETs.

Chapter 9

Study on neonates with Kell hemolytic disease, focusing on ETs and top-up red blood cell transfusions.

Chapter 10

Study on long-term neurodevelopmental outcome after IUT for fetal alloimmune anemia (LOTUS study), to determine the incidence of and risk factors for neurodevelopmental impairment (NDI).

Chapter 11

General discussion and future perspectives

Chapter 12

Summary

Chapter 13

Samenvatting

References

1. Stockman JA, III. Overview of the state of the art of Rh disease: history, current clinical management, and recent progress. *J Pediatr Hematol Oncol*. 2001;23:385-393.
2. Dunn PM. Louise Bourgeois (1563-1636): royal midwife of France. *Arch Dis Child Fetal Neonatal Ed*. 2004;89:F185-F187.
3. Diamond LK, Blackfan KD, Baty JM. Erythroblastosis fetalis and its association with universal edema of the fetus, icterus gravis neonatorum and anemia of the newborn. *J Pediatr*. 1932;1:269-309.
4. Landsteiner K, Wiener AS. An agglutinable factor in human blood recognized by immune sera for rhesus blood. *Proc Soc Exp Biol Med*. 1940;43:223.
5. Urbaniak SJ, Greiss MA. Rh D haemolytic disease of the fetus and the newborn. *Blood Rev*. 2000;14:44-61.
6. Liumbruno GM, D'Alessandro A, Rea F, Piccinini V, Catalano L, Calizzani G, et al. The role of antenatal immunoprophylaxis in the prevention of maternal-foetal anti-Rh(D) alloimmunisation. *Blood Transfus*. 2010;8:8-16.
7. landsteiner K, Wiener AS. Studies on an agglutinin (Rh) in human blood reacting with anti-rhesus sera and with human isoantibodies. *J Exp Med*. 1941;74:309-320.
8. Levine P, Katzin EM, Burnham M. Alloimmunization in pregnancy: its possible bearing on the etiology of erythroblastosis foetalis. *JAMA*. 1941;116:825-827.
9. Moise KJ. Fetal anemia due to non-Rhesus-D red-cell alloimmunization. *Semin Fetal Neonatal Med*. 2008;13:207-214.
10. Moise KJ, Jr. Management of rhesus alloimmunization in pregnancy. *Obstet Gynecol*. 2008;112:164-176.
11. Ascari WQ, Allen AE, Baker WJ, Pollack W. Rh-o (D) immune globulin (human). Evaluation in women at risk of Rh immunization. *JAMA*. 1968;205:71-74.
12. Prevention of Rh-haemolytic disease: final results of the "high-risk" clinical trial. A combined study from centres in England and Baltimore. *Br Med J*. 1971;2:607-609.
13. Jones MR. Ultrasonic B-scanning in rhesus incompatibility. *J Clin Ultrasound*. 1974;2:185-190.
14. Liley AW. Intrauterine transfusion of foetus in haemolytic disease. *Br Med J*. 1963;2:1107-1109.
15. Rodeck CH, Kemp JR, Holman CA, Whitmore DN, Karnicki J, Austin MA. Direct intravascular fetal blood transfusion by fetoscopy in severe Rhesus isoimmunisation. *Lancet*. 1981;1:625-627.
16. Rodeck CH, Nicolaides KH, Warsof SL, Fysh WJ, Gamsu HR, Kemp JR. The management of severe rhesus isoimmunization by fetoscopic intravascular transfusions. *Am J Obstet Gynecol*. 1984;150:769-774.
17. Bowman J. Thirty-five years of Rh prophylaxis. *Transfusion*. 2003;43:1661-1666.
18. Smits-Wintjens VE, Walther FJ, Lopriore E. Rhesus haemolytic disease of the newborn: Postnatal management, associated morbidity and long-term outcome. *Semin Fetal Neonatal Med*. 2008;13:265-271.
19. Jackson JC. Adverse events associated with exchange transfusion in healthy and ill newborns. *Pediatrics*. 1997;99:E7.
20. Patra K, Storfer-Isser A, Siner B, Moore J, Hack M. Adverse events associated with neonatal exchange transfusion in the 1990s. *J Pediatr*. 2004;144:626-631.
21. Steiner LA, Bizzarro MJ, Ehrenkranz RA, Gallagher PG. A decline in the frequency of neonatal exchange transfusions and its effect on exchange-related morbidity and mortality. *Pediatrics*. 2007;120:27-32.
22. Badiie Z. Exchange transfusion in neonatal hyperbilirubinaemia: experience in Isfahan, Iran. *Singapore Med J*. 2007;48:421-423.
23. Keenan WJ, Novak KK, Sutherland JM, Bryla DA, Fetterly KL. Morbidity and mortality associated with exchange transfusion. *Pediatrics*. 1985;75:417-421.
24. Ip S, Chung M, Kulig J, O'Brien R, Sege R, Glick S, et al. An evidence-based review of important issues concerning neonatal hyperbilirubinemia. *Pediatrics*. 2004;114:e130-e153.

25. Hosseinpour SS, Gharehbaghi MM. Exchange transfusion in severe hyperbilirubinemia: an experience in northwest Iran. *Turk J Pediatr*. 2010;52:367-371.
26. Davutoglu M, Garipardic M, Guler E, Karabiber H, Erhan D. The etiology of severe neonatal hyperbilirubinemia and complications of exchange transfusion. *Turk J Pediatr*. 2010;52:163-166.
27. Management of hyperbilirubinemia in the newborn infant 35 or more weeks of gestation. *Pediatrics*. 2004;114:297-316.
28. Rubo J, Albrecht K, Lasch P, Laufkotter E, Leititis J, Marsan D, et al. High-dose intravenous immune globulin therapy for hyperbilirubinemia caused by Rh hemolytic disease. *J Pediatr*. 1992;121:93-97.
29. Gottstein R, Cooke RW. Systematic review of intravenous immunoglobulin in haemolytic disease of the newborn. *Arch Dis Child Fetal Neonatal Ed*. 2003;88:F6-10.
30. Alpay F, Sarici SU, Okutan V, Erdem G, Ozcan O, Gokcay E. High-dose intravenous immunoglobulin therapy in neonatal immune haemolytic jaundice. *Acta Paediatr*. 1999;88:216-219.
31. Dagoglu T, Ovali F, Samanci N, Bengisu E. High-dose intravenous immunoglobulin therapy for rhesus haemolytic disease. *J Int Med Res*. 1995;23:264-271.
32. Alcock GS, Liley H. Immunoglobulin infusion for isoimmune haemolytic jaundice in neonates. *Cochrane Database Syst Rev*. 2002;CD003313.
33. Rath ME, Smits-Wintjens VE, Walther FJ, Lopriore E. Hematological morbidity and management in neonates with hemolytic disease due to red cell alloimmunization. *Early Hum Dev*. 2011;87:583-588.
34. De Boer I, Zeestraten EC, Lopriore E, Van K, I, Kanhai HH, Walther FJ. Pediatric outcome in Rhesus hemolytic disease treated with and without intrauterine transfusion. *Am J Obstet Gynecol*. 2008;198:54.e1-54.e4.
35. Pessler F, Hart D. Hyporegenerative anemia associated with Rh hemolytic disease: treatment failure of recombinant erythropoietin. *J Pediatr Hematol Oncol*. 2002;24:689-693.
36. Koenig JM, Ashton RD, De Vore GR, Christensen RD. Late hyporegenerative anemia in Rh hemolytic disease. *J Pediatr*. 1989;115:315-318.
37. Babinszki A, Lapinski RH, Berkowitz RL. Prognostic factors and management in pregnancies complicated with severe kell alloimmunization: experiences of the last 13 years. *Am J Perinatol*. 1998;15:695-701.
38. Al-Alaiyan S, al OA. Late hyporegenerative anemia in neonates with rhesus hemolytic disease. *J Perinat Med*. 1999;27:112-115.
39. Wenk RE, Goldstein P, Felix JK. Kell alloimmunization, hemolytic disease of the newborn, and perinatal management. *Obstet Gynecol*. 1985;66:473-476.
40. Dhodapkar KM, Blei F. Treatment of hemolytic disease of the newborn caused by anti-Kell antibody with recombinant erythropoietin. *J Pediatr Hematol Oncol*. 2001;23:69-70.
41. Manoura A, Korakaki E, Hatzidaki E, Saitakis E, Maraka S, Papamastoraki I, et al. Use of recombinant erythropoietin for the management of severe hemolytic disease of the newborn of a K0 phenotype mother. *Pediatr Hematol Oncol*. 2007;24:69-73.
42. Lasker MR, Eddleman K, Toor AH. Neonatal hepatitis and excessive hepatic iron deposition following intrauterine blood transfusion. *Am J Perinatol*. 1995;12:14-17.
43. Aygun C, Tekinalp G, Gurgey A. Increased fetal iron load in rhesus hemolytic disease. *Pediatr Hematol Oncol*. 2004;21:329-333.
44. Berger HM, Lindeman JH, van Zoeren-Grobbe D, Houdkamp E, Schrijver J, Kanhai HH. Iron overload, free radical damage, and rhesus haemolytic disease. *Lancet*. 1990;335:933-936.
45. Nasrat HA, Nicolini U, Nicolaides P, Letsky EA, Gau G, Rodeck CH. The effect of intrauterine intravascular blood transfusion on iron metabolism in fetuses with Rh alloimmunization. *Obstet Gynecol*. 1991;77:558-562.
46. Saade GR, Moise KJ, Jr., Copel JA, Belfort MA, Carpenter RJ, Jr. Fetal platelet counts correlate with the severity of the anemia in red-cell alloimmunization. *Obstet Gynecol*. 1993;82:987-991.

47. Van den Akker ES, de Haan TR, Lopriore E, Brand A, Kanhai HH, Oepkes D. Severe fetal thrombocytopenia in Rhesus D alloimmunized pregnancies. *Am J Obstet Gynecol.* 2008;199:387-4.
48. Van den Akker ES, Klumper FJ, Brand A, Kanhai HH, Oepkes D. Kell alloimmunization in pregnancy: associated with fetal thrombocytopenia? *Vox Sang.* 2008;95:66-69.
49. Janssens HM, de Haan MJ, Van Kamp IL, Brand R, Kanhai HH, Veen S. Outcome for children treated with fetal intravascular transfusions because of severe blood group antagonism. *J Pediatr.* 1997;131:373-380.
50. Doyle LW, Kelly EA, Rickards AL, Ford GW, Callanan C. Sensorineural outcome at 2 years for survivors of erythroblastosis treated with fetal intravascular transfusions. *Obstet Gynecol.* 1993;81:931-935.
51. Hudon L, Moise KJ, Jr, Hegemier SE, Hill RM, Moise AA, Smith EO, et al. Long-term neurodevelopmental outcome after intrauterine transfusion for the treatment of fetal hemolytic disease. *Am J Obstet Gynecol.* 1998;179:858-863.
52. Harper DC, Swingle HM, Weiner CP, Bonthius DJ, Aylward GP, Widness JA. Long-term neurodevelopmental outcome and brain volume after treatment for hydrops fetalis by in utero intravascular transfusion. *Am J Obstet Gynecol.* 2006;195:192-200.
53. Grab D, Paulus WE, Bommer A, Buck G, Terinde R. Treatment of fetal erythroblastosis by intravascular transfusions: outcome at 6 years. *Obstet Gynecol.* 1999;93:165-168.
54. Farrant B, Battin M, Roberts A. Outcome of infants receiving in-utero transfusions for haemolytic disease. *N Z Med J.* 2001;114:400-403.
55. Stewart G, Day RE, Del PC, Whittle MJ, Turner TL, Holland BM. Developmental outcome after intravascular intrauterine transfusion for rhesus haemolytic disease. *Arch Dis Child Fetal Neonatal Ed.* 1994;70:F52-F53.
56. Weisz B, Rosenbaum O, Chayen B, Peltz R, Feldman B, Lipitz S. Outcome of severely anaemic fetuses treated by intrauterine transfusions. *Arch Dis Child Fetal Neonatal Ed.* 2009;94:F201-F204.

