



Universiteit
Leiden
The Netherlands

Clinicopathologic and genetic features of primary cutaneous B-cell lymphoma

Hoefnagel, J.J.

Citation

Hoefnagel, J. J. (2007, January 11). *Clinicopathologic and genetic features of primary cutaneous B-cell lymphoma*. Retrieved from <https://hdl.handle.net/1887/8769>

Version: Corrected Publisher's Version

License: [Licence agreement concerning inclusion of doctoral thesis in the Institutional Repository of the University of Leiden](#)

Downloaded from: <https://hdl.handle.net/1887/8769>

Note: To cite this publication please use the final published version (if applicable).

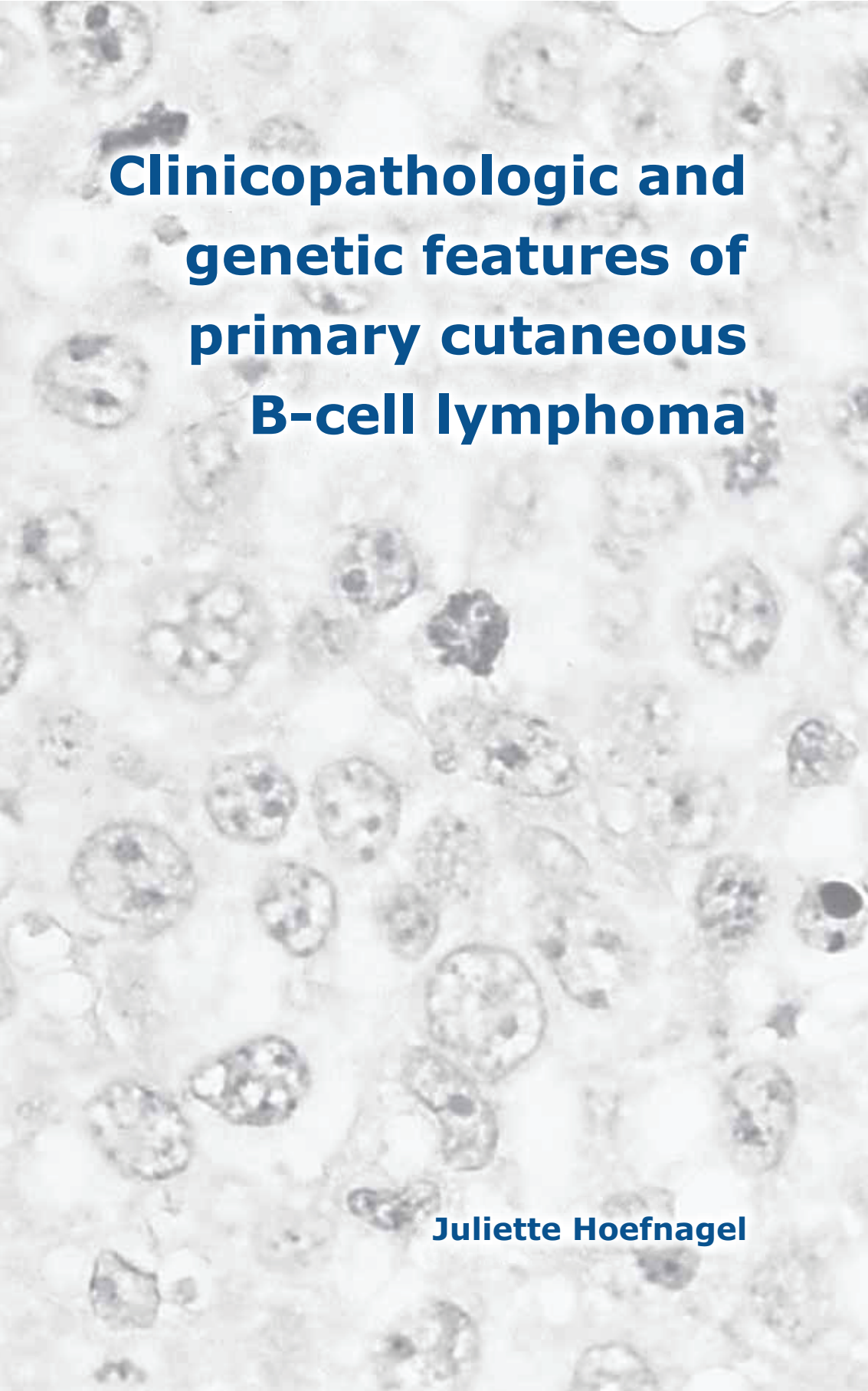

A microscopic image showing numerous large, atypical lymphoid cells with prominent nuclei and some nucleoli, characteristic of B-cell lymphoma. The cells are distributed across the field of view, with some showing more pronounced nuclear irregularities.

Clinicopathologic and genetic features of primary cutaneous B-cell lymphoma

Juliette Hoefnagel